

Chan May (Orcid ID: 0000-0002-0650-1266)
Miedema Jayson (Orcid ID: 0000-0002-9204-1429)
Chan May (Orcid ID: 0000-0002-0650-1266)

Incidental diagnosis of blastic plasmacytoid dendritic cell neoplasm in skin excision for basal cell carcinoma

Jayson Miedema¹, Shane R. Starr², May P. Chan^{1,3}

¹Department of Pathology, University of Michigan, Ann Arbor, MI

²McLaren Bay Region Hospital, Bay City, MI

³Department of Dermatology, University of Michigan, Ann Arbor, MI

Correspondence:

May P. Chan, MD
University of Michigan Department of Pathology
Medical Science I, M3261
1301 Catherine Street
Ann Arbor, MI 48109
Tel: (734)764-4460
Fax: (734)764-4690
Email: mpchan@med.umich.edu

Keywords:

Blastic plasmacytoid dendritic cell neoplasm, basal cell carcinoma, CD123

This is the author manuscript accepted for publication and has undergone full peer review but has not been through the copyediting, typesetting, pagination and proofreading process, which may lead to differences between this version and the [Version of Record](#). Please cite this article as doi: [10.1111/cup.13338](https://doi.org/10.1111/cup.13338)

To the Editor,

Blastic plasmacytoid dendritic cell neoplasm (BPDCN) is a rare entity with initial descriptions in the mid 1990's.¹ It typically affects elderly patients with a slight male predominance (M:F ratio 2-3:1).^{2,3} Clinically, BPDCN is characterized by abrupt onset of rapidly progressive nodules or ecchymotic plaques with concurrent or subsequent involvement of the bone marrow and peripheral blood.³ Prognosis is dismal.² Histopathologically, the neoplastic infiltrate is composed of monomorphous medium-sized to large cells expressing CD4, CD56, CD123, and TCL1.^{2,4}

The association of non-melanoma skin cancer (NMSC) with hematolymphoid malignancy is well documented, most frequently involving chronic lymphocytic leukemia (CLL) seen incidentally in biopsy or excision specimen of squamous cell carcinoma or basal cell carcinoma (BCC).⁵ Occasionally such observations may lead to the initial diagnosis of the hematolymphoid malignancy.^{6,7}

We recently encountered the case of a 74-year-old man without any history of hematolymphoid malignancy, who underwent excision of a skin tumor on his left forearm. Clinical impression was BCC. Histopathologic examination confirmed a BCC with nodular and focally infiltrative growth patterns. In addition, there was a dense multinodular hematolymphoid infiltrate in the surrounding dermis and superficial subcutis with accentuation around adnexal

structures and blood vessels (Figure 1A). The majority of these cells were medium-sized with scant to moderate amount of cytoplasm, oval to irregular nuclei, and mostly fine chromatin. Some of these cells contain eccentrically located nuclei imparting a plasmacytoid morphology (Figure 1B).

By immunohistochemistry, the atypical hematolymphoid cells were diffusely and strongly positive for CD45, CD4 (Figure 1C), CD56 (Figure 1D), CD123 (Figure 1E), TCL1, and Bcl-2, and were weakly positive for CD2. These cells were diffusely negative for CD3, CD5, CD8, CD20, CD13, CD15, CD117, and myeloperoxidase (MPO) (Figure 1F). Ki-67 revealed a proliferation index of approximately 30% within the infiltrate.

A diagnosis of BCC with concomitant BPDCN was rendered. This diagnosis was unexpected, and the patient was subsequently referred to Oncology for further work-up and treatment.

Although cutaneous epithelial neoplasms are commonly associated with at least mild inflammation, a hematolymphoid malignancy should be suspected when the infiltrate is unusually dense or extensive, and should prompt clinical correlation and immunohistochemical workup. As mentioned above, CLL represents the most common leukemic infiltrate seen in conjunction with NMSC. In our case, the presence of medium-sized cells, their fine rather than condensed chromatin, and the CD20- CD5- immunophenotype excluded a diagnosis of CLL. While CD56 expression may raise the possibility of an extranodal NK/T cell lymphoma, the coexpression of CD4 and CD123 as well as the negative staining for CD3 would speak against

this entity. Lastly, the lack of staining for myeloid markers (CD13, CD15, CD117, MPO) speaks against a myeloid leukemic infiltrate. It should be noted, however, that some cases of acute myeloid leukemia (AML), especially those with monocytic differentiation, may share a similar immunophenotype with BPDCN (CD4+ CD56+ CD123+ MPO-), which will require additional immunohistochemical markers and potentially molecular analysis for distinction.⁸⁻¹⁰ Two studies have concluded that coexpression of all four plasmacytoid dendritic cell markers: CD4, CD56, CD123, and TCL1, as seen in our case, would effectively confirm a diagnosis of BPDCN and distinguish it from most cases of MPO- myeloid leukemia cutis.^{3,8} Another study has shown a similar utility of TCF4 in this differential diagnosis.¹¹

To the best of our knowledge, this is the first reported case of coexisting NMSC and BPDCN. Given its rarity, we favor that this phenomenon is purely coincidental (“collision tumor”). While most dermatopathologists are aware of the occasional finding of CLL infiltrate in excision specimens for NMSC, our case highlights the importance of keeping a broad differential diagnosis and performing immunohistochemical workup to rule out other hematolymphoid neoplasms. Correct identification of an aggressive hematolymphoid malignancy such as BPDCN, especially as an initial diagnosis, carries enormous clinical implications.

References

1. Adachi M, Maeda K, Takekawa M, et al. High expression of CD56 (N-CAM) in a patient with cutaneous CD4-positive lymphoma. *Am J Hematol.* 1994;47(4):278-82.
2. Herling M, Jones D. CD4+/CD56+ hematodermic tumor: the features of an evolving entity and its relationship to dendritic cells. *Am J Clin Pathol.* 2007;127(5):687-700.

3. Julia F, Dalle S, Duru G, et al. Blastic plasmacytoid dendritic cell neoplasms: clinico-immunohistochemical correlations in a series of 91 patients. *Am J Surg Pathol*. 2014;38(5):673-680.
4. Shi Y, Wang E. Blastic plasmacytoid dendritic cell neoplasm: a clinicopathologic review. *Arch Pathol Lab Med*. 2014;138(4):564-569.
5. Mehrany K, Byrd DR, Roenigk RK, et al. Lymphocytic infiltrates and subclinical epithelial tumor extension in patients with chronic leukemia and solid-organ transplantation. *Dermatol Surg*. 2003;29(2):129-134.
6. Wilson ML, Elston DM, Tyler WB, Marks VJ, Ferringer T. Dense lymphocytic infiltrates associated with non-melanoma skin cancer in patients with chronic lymphocytic leukemia. *Dermatol Online J*. 2010 15;16(3):4.
7. Padgett JK, Parlette HL 3rd, English JC 3rd. A diagnosis of chronic lymphocytic leukemia prompted by cutaneous lymphocytic infiltrates present in mohs micrographic surgery frozen sections. *Dermatol Surg*. 2003;29(7):769-771.
8. Cronin DM, George TI, Reichard KK, Sundram UN. Immunophenotypic analysis of myeloperoxidase-negative leukemia cutis and blastic plasmacytoid dendritic cell neoplasm. *Am J Clin Pathol*. 2012;137(3):367-376.
9. Lee JM, Kim IS, Lee JN, et al. Acute myeloid leukemia with MLL rearrangement and CD4+/CD56+ expression can be misdiagnosed as blastic plasmacytoid dendritic cell neoplasm: two case reports. *Ann Lab Med*. 2016;36(5):494-497.

10. Szablewski V, Costes V, Bret C, et al. Cutaneous presentation preceding acute myeloid leukemia with CD4+/CD56+ expression misdiagnosed as a blastic plasmacytoid dendritic cell neoplasm: A case report. *J Cutan Pathol*. 2018 Apr 16. doi: 10.1111/cup.13257.
[Epub ahead of print]
11. Ceribelli M, Hou ZE, Kelly PN, et al. A druggable TCF4- and BRD4-dependent transcriptional network sustains malignancy in blastic plasmacytoid dendritic cell neoplasm. *Cancer Cell*. 2016;30(5):764-778.

Figure Legend

Figure 1. Skin excision from the left forearm. (A) An ulcerated nodule of basal cell carcinoma infiltrates the superficial to mid dermis (yellow circle). The tumor is associated with a brisk hematolymphoid infiltrate accentuated around blood vessels and adnexal structures in the surrounding dermis and superficial subcutis (H&E $\times 20$). (B) High magnification of the hematolymphoid infiltrate reveals a predominance of medium-sized cells with scant to moderate amount of amphophilic cytoplasm, oval to irregular nuclei, and mostly fine chromatin. Some of these cells contain eccentric nuclei imparting a plasmacytoid morphology (H&E $\times 600$). (C) CD4 is diffusely positive in the infiltrate ($\times 20$). (D) CD56 also shows diffuse positivity in the infiltrate, as well as patchy staining in the basal cell carcinoma ($\times 20$). (E) CD123 similarly shows diffuse staining ($\times 20$). (F) The infiltrate is negative for myeloperoxidase ($\times 20$).

Incidental diagnosis of blastic plasmacytoid dendritic cell neoplasm in skin excision for basal cell carcinoma

Jayson Miedema¹, Shane R. Starr², May P. Chan^{1,3}

¹Department of Pathology, University of Michigan, Ann Arbor, MI

²McLaren Bay Region Hospital, Bay City, MI

³Department of Dermatology, University of Michigan, Ann Arbor, MI

Correspondence:

May P. Chan, MD
University of Michigan Department of Pathology
Medical Science I, M3261
1301 Catherine Street
Ann Arbor, MI 48109
Tel: (734)764-4460
Fax: (734)764-4690
Email: mpchan@med.umich.edu

Keywords:

Blastic plasmacytoid dendritic cell neoplasm, basal cell carcinoma, CD123

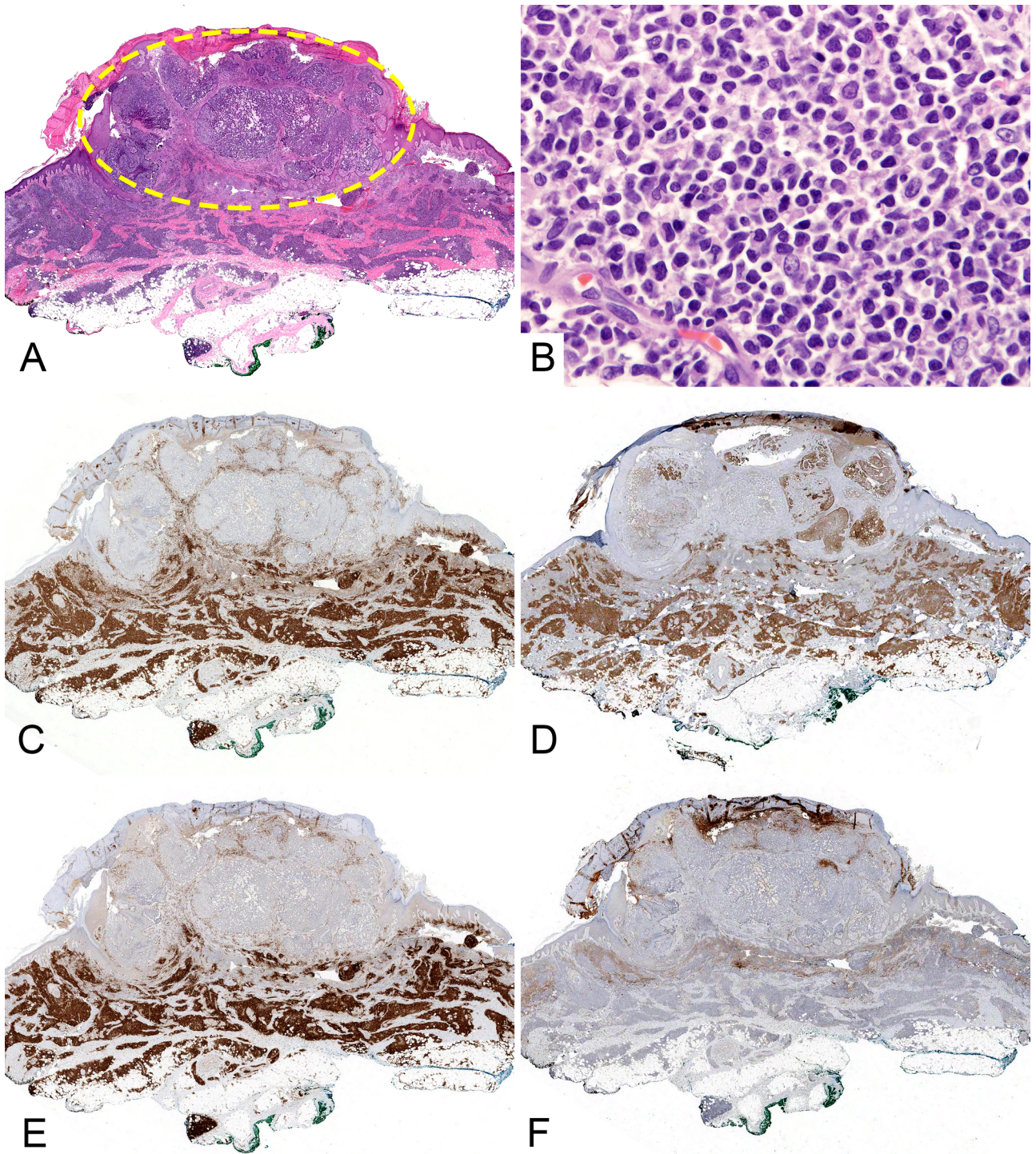

Fig1.tif