DOI: 10.1002/pbc.26392

### LETTER TO THE EDITOR



### Lymphoblasts with Auer rod – like inclusions in a case of paediatric B lymphoblastic leukemia

#### To The Editor:

A 5 year old male on treatment with steroids and methotrexate for idiopathic rheumatoid arthritis was determined to have anaemia and thrombocytopenia without organomegaly or lymphadenopathy. Peripheral blood (PB) smear revealed 43% blasts with <1% blasts showing presence of Auer-rod-like intracytoplasmic inclusions (ARLI) (Fig. 1). Myeloperoxidase cytochemistry was negative. Flow cytometry was consistent with B-lymphoblastic leukemia with blasts expressing CD34, CD19, CD10, CD22, CD38, CD79a, and HLA-DR and negative for CD45, CD20, CD2, cytoplasmic CD3, CD5, CD7, CD13, CD33, CD117 and myeloperoxidase. Cytogenetics revealed hyperdiploidy with karyotype reported as 56,XY,+X,+4,+5,der(5)t(5;5)(q22;q13),+6,+8,+10,+14,+17,+18,+21 [2]/57,idem,+21[13]/58,+X,+4,+5,+5,+6,+8,+10,+14,+17,+18,+21,+ 21[4]/46,XY[1]. The patient was treated on a good risk Berlin-Frankfurt-Münster (BFM) protocol. Day 35 bone marrow showed complete morphological remission. The patient is alive and currently under follow-up.

Auer rods, first described by John Auer, are rod-shaped peroxidasepositive intracytoplasmic structures formed by aggregation and concentration of the peroxidase granules in the leukemic blasts and are diagnostic of myeloid differentiation.<sup>1–3</sup> Auer rods are seen in M1 to M6 French-American-British classification of acute myeloid leukemia (AML), most commonly associated with AML-M3.<sup>4</sup> These have also been reported in immature myeloid cells from PB of normal human foetuses.<sup>5</sup>

ARLI in lymphoid cells have been described rarely in chronic lymphocytic leukemia, prolymphocytic leukemia, multiple myeloma, follicular lymphoma and peripheral marginal zone lymphoma. These inclusions on electron microscopy were found to be swollen mitochondria or immunoglobulins.<sup>6-9</sup>

Round to oval intracytoplasmic inclusions resembling microtubules, lysosomes, ribosomal-lamellar complexes, viral particles, and mitochondria have been reported in acute lymphoblastic leukemia (ALL).<sup>10</sup> However, ARLI in B-lymphoblasts have been reported only in two cases of adult ALL<sup>11,12</sup>: a 28 year old female with 80% blasts in bone marrow and a 27 year old male with 83% blasts in PB. Rare blasts showed ARLI in both cases, which were peroxidase and Sudan black-B positive in former and negative in the latter.<sup>11,12</sup> Except for terminal deoxynucleotidyl transferase (TdT), immunophenotyping was not available for the former case<sup>11</sup>; hence the possibility of myeloid phenotype cannot be ruled out. TdT positivity is well known in AML with t(8;21) and t(6;9).<sup>4</sup> In the second case, blasts expressed CD19, CD10, CD24, CD34, HLA-DR, TdT and CD20 while CD13 and CD33 were negative, with no information available on CD117 or myeloperoxidase.

In the present case, the possibility of mixed phenotype acute leukemia was ruled out using extensive set of antibodies including myeloid lineage defining antibodies - myeloperoxidase. Electron microscopy performed in the second case revealed the inclusions to be composed of nuclear membrane material; however, this could not be ascertained in our case.<sup>12</sup>

This case highlights a rare scenario of the presence of ARLI in lymphoblasts, indicating that the presence of such inclusions does not preclude the diagnosis of ALL. In places where resources are limited and vital clinical decisions are taken based on morphology alone, one should be aware of such variations which may lead to an erroneous diagnosis. The significance of flow cytometric evaluation with a combination of antibodies is essential to rule out a possibility of underlying mixed phenotype acute leukemia or ALL, thus helping patients make judicious well informed decisions for the use of limited resources.

# CONFLICT OF INTEREST AND FINANCIAL DISCLOSURES

Authors declare that there are no conflicts of interest nor any financial support for this work.

#### PREVIOUS PUBLICATIONS

There are no prior publications or submissions with any overlapping information, including studies and patients.

#### AUTHOR CONTRIBUTIONS

Dr. Anurag Gupta and Dr. Manu Goyal both performed microscopic analysis, flowcytometric immunophenotyping studies, capturing and processing of the image. Dr. Anurag Gupta and Mr. Nagaraju Nalla performed cytogenetic analysis and interpretation of results while the clinical management is under the care of Dr. Krishna Reddy and clinical inputs are provided by him. All the authors drafted, reviewed and edited the manuscript and take full responsibility of the manuscript. No honorarium, grant, or other form of payment was given to anyone to produce the manuscript.

Anurag Gupta Department of Hematopathology and Molecular Genetics, AMPATH, Nallagandla, Serilingampally, Hyderabad, 500019

Abbreviations: ALL, acute lymphoblastic leukemia; AML, acute myeloid leukemia; ARLI, auer rod - like intracytoplasmic inclusions; PB, peripheral blood; TdT, terminal deoxynucleotidyl transferase

# wiley

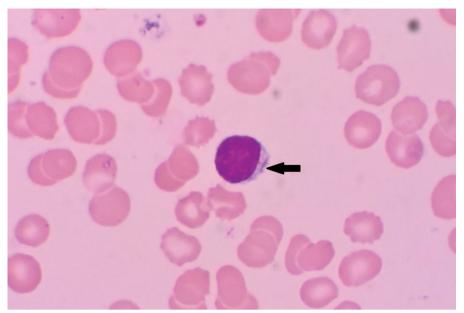

FIGURE 1 Lymphoblast showing intracytoplasmic Auer rod - like inclusion - arrow mark (Leishman stain, original magnification × 100 oil immersion)

G. Krishna Reddy Manipal Super specialty Hospital, Vijaywada, Andhra Pradesh, 521001

Nagaraju Nalla

Department of Hematopathology and Molecular Genetics, AMPATH, Nallagandla, Serilingampally, Hyderabad, 500019

#### Manu Goyal

Department of Hematopathology and Genetics, AMPATH, Nallagandla, Serilingampally, Hyderabad, 500019

#### Correspondence

Anurag Gupta, Department of Hematopathology and Molecular Genetics, AMPATH, Nallagandla, Serilingampally, Hyderabad, 500019. Email: dranuraggupta30@gmail.com

#### REFERENCES

- 1. Freeman JA. Origin of Auer bodies. Blood. 1966;27:499-510.
- 2. Bainton DF, Friedlander LM, Shohet SB. Abnormalities in granule formation in acute myelogenous leukemia. *Blood*. 1977;49:693–704.
- Auer J. Some hitherto undescribed structures found in the large lymphocytes of a case of acute leukemia. Am J Med Sci. 1906;(131):1002– 1015.
- Arber DA, Brunning RD, Le Beau MM, Falini B. Acute myeloid leukemia with recurrent cytogenetic abnormalities. In: Swerdlow SH, Campo E, Harris NL, Jaffe ES, Pileri SA, Stein H et al, eds. WHO Classification of Tumours of Haematopoietic and Lymphoid Tissues. Fourth ed. Lyon: International agency for research on cancer; 2008:109– 23.
- 5. Newburger PE, Novak TJ, McCaffrey RP. Eosinophilic cytoplasmic

inclusions in fetal leukocytes: are Auer bodies a recapitulation of fetal morphology? *Blood*. 1983;61:593–595.

- Qiufan Z, Shumei X, Xifeng D, Shuwen D, Huaquan W, Zonghong S. Auer Rod-Like Inclusions in Prolymphocytic Leukemia. *Clin Lab.* 2015;61:831–834.
- Dorion RP, Shaw JH. Intracytoplasmic filamentous inclusions in the peripheral blood of a patient with chronic lymphocytic leukemia. A bright-field, electron microscopic, immunofluorescent, and flow cytometric study. *Arch Pathol Lab Med.* 2003;127:618–620.
- Clark C, Rydell RE, Kaplan ME. Frequent association of IgMlambda with crystalline inclusions in chronic lymphatic leukemic lymphocytes. *N Engl J Med.* 1973;289:113–117.
- Ralfkiaer E, Hou-Jensen K, Geisler C, Plesner T, Henschel A, Hansen MM. Cytoplasmic inclusions in lymphocytes of chronic lymphocytic leukaemia. A report of 10 cases. Virchows Arch A Pathol Anat Histol. 1982;395:227–236.
- Groom DA, Wong D, Brynes RK, Macaulay LK. Auer rod-like inclusions in circulating lymphoma cells. *Am J Clin Pathol.* 1991;96:111–115.
- Stass SA, Veach S, Pasquale SM, Schumacher HR, Keneklis TP, Bollum FJ. Terminal-deoxynucleotidyl-transferase positive acute lymphoblastic leukaemia with Auer rods. *Lancet Lond Engl.* 1978;1:1042–1043.
- Dunphy CH, Chung D, Dunphy FR. Auer rod-like inclusions in adult common acute lymphoblastic leukemia. *Hum Pathol.* 1994;25:211– 214.

How to cite this article: Gupta A, Reddy GK, Nalla N, Goyal M. Lymphoblasts with Auer rod – like inclusions in a case of paediatric B lymphoblastic leukemia. *Pediatr Blood Cancer*. 2017;64:e26392. DOI: 10.1002/pbc.26392