# Incidence and Management of Pleural Effusions in Patients with Wilms Tumor: A Pediatric Surgical Oncology Research Collaborative Study

Pleural Effusions in Patients with Wilms Tumor

## Author list:

Ameer Al-Hadidi, MD<sup>1</sup>; Hannah N. Rinehardt, MD<sup>2</sup>; Pattamon Sutthatarn, MD<sup>3</sup>; Lindsay J. Talbot, MD<sup>3</sup>; Andrew J. Murphy, MD<sup>3</sup>; Richard Whitlock, MD<sup>4</sup>; Sienna Condon<sup>4</sup>; Bindi Naik-Mathuria, MD, MPH<sup>4</sup>; Alan F. Utria, MD<sup>5</sup>; David H. Rothstein, MD, MS<sup>5</sup>; Stephanie Y. Chen, MD<sup>6</sup>; Shannon Wong-Michalak, BS<sup>6</sup>; Eugene S. Kim, MD<sup>6</sup>; Scott S. Short, MD<sup>7</sup>; Rebecka L. Meyers, MD<sup>7</sup>; Zachary J. Kastenberg, MD<sup>7</sup>; Michael E. Johnston II, MD<sup>8</sup>; Tiffany Zens, MD<sup>8</sup>; Roshni Dasgupta, MD<sup>8</sup>; Marcus M. Malek, MD<sup>2</sup>; Kristen Calabro, MD<sup>9</sup>; Nelson Piché, MD<sup>9</sup>; Hannah Callas, BS<sup>10</sup>; Timothy B. Lautz, MD<sup>10</sup>; Katlyn McKay<sup>11</sup>; Harold N. Lovvorn, 3rd, MD<sup>11</sup>; Sarah Jane Commander, MD<sup>12</sup>; Elisabeth T. Tracy, MD<sup>12</sup>; Sarah B. Lund, MD<sup>13</sup>; Stephanie F. Polites, MD<sup>13</sup>; Jacob Davidson<sup>14</sup>; Janel Dhooma<sup>14</sup>; Natashia M. Seemann, MD<sup>14</sup>; John P. Marquart, MD<sup>15</sup>; Haley Gainer, BS<sup>15</sup>; Dave R. Lal, MD, MPH<sup>15</sup>; Barrie S. Rich, MD<sup>16</sup>; Richard D. Glick, MD<sup>16</sup>; Lauren Maloney<sup>17</sup>; Stephani Radu<sup>17</sup>; Elizabeth A. Fialkowski, MD<sup>17</sup>; Pei En Kwok<sup>18</sup>; Rodrigo LP Romao, MD<sup>18</sup>; Nathan Rubalcava, MD<sup>19</sup>; Peter F. Ehrlich, MD<sup>19</sup>; Erika Newman, MD<sup>19</sup>; Thomas Diehl, MD<sup>20</sup>; Hau D. Le, MD<sup>20</sup>; Valerie Polcz, MD<sup>21</sup>; Robin T. Petroze, MD<sup>21</sup>; Joseph Stanek<sup>1</sup>; Jennifer H. Aldrink, MD<sup>1</sup>

- 1. Department of Surgery, Division of Pediatric Surgery, The Ohio State University College of Medicine, Nationwide Children's Hospital, Columbus, OH
- 2. Division of Pediatric General and Thoracic Surgery, University of Pittsburgh School of Medicine, Pittsburgh, PA
- 3. Department of Surgery, St. Jude Children's Research Hospital, Memphis, TN
- 4. Division of Pediatric Surgery, Baylor College of Medicine and Texas Children's Hospital, Houston, TX
- 5. Seattle Children's Hospital, University of Washington, Seattle, WA
- 6. Division of Pediatric Surgery, Department of Surgery, Children's Hospital Los Angeles, Keck School of Medicine, University of Southern California
- 7. Primary Children's Hospital, University of Utah, Salt Lake City, UT
- 8. Division of Pediatric General and Thoracic Surgery Cincinnati Children's Hospital Medical Center, University of Cincinnati, OH;
- 9. Centre Hospitalier Universitaire Ste-Justine, Université de Montréal, Montréal, Qc, Canada

This is the author manuscript accepted for publication and has undergone full peer review but has not been through the copyediting, typesetting, pagination and proofreading process, which may lead to differences between this version and the Version of Record. Please cite this article as doi: 10.1002/ijc.34188

This article is protected by copyright. All rights reserved.

- 10. Ann & Robert H Lurie Children's Hospital of Chicago, Northwestern University, Chicago IL
- 11. Department of Pediatric Surgery, Vanderbilt University Medical Center, Nashville, TN
- 12. Department of Surgery, Division of Pediatric Surgery, Duke University Medical Center, Durham, NC
- 13. Department of Surgery, Mayo Clinic, Rochester, MN
- 14. Department of Surgery, Division of Paediatric Surgery, Schulich School of Medicine & Dentistry, Western University, London, ON, Canada
- 15. Division of Pediatric Surgery, Department of Surgery, Medical College of Wisconsin, Milwaukee, WI
- 16. Division of Pediatric Surgery, Cohen Children's Medical Center, Northwell Health, New Hyde Park, NY
- 17. Department of Surgery, Division of Pediatric Surgery, Oregon Health and Science University, Portland, OR
- 18. Departments of Surgery and Urology, IWK Health, Dalhousie University, Halifax, NS, Canada
- 19. University of Michigan Section of Pediatric Surgery, Ann Arbor MI
- 20. American Family Children's Hospital, University of Wisconsin-Madison, Madison, WI
- 21. Division of Pediatric Surgery, University of Florida, Gainesville, FL

Corresponding Author: Jennifer H. Aldrink, MD Nationwide Children's Hospital FB Suite 6B.1 700 Children's Drive Columbus, OH 43205 Phone: (614) 722-0440 Fax: (614) 722-3903 Email: jennifer.aldrink@nationwidechildrens.org

Key Words: Wilms tumor, pediatric renal tumor, pleural effusion, malignant effusion

#### Abbreviations:

FHWT – favorable histology Wilms tumor PSORC – Pediatric Surgical Oncology Research Collaborative WT – Wilms tumor

**Type of Study:** Research Article – Cancer Epidemiology

**Novelty and Impact:** The impact of pleural effusions on the treatment strategies and outcomes of patients with Wilms tumor is currently unclear. Our study helps shed light on the incidence of pleural effusions, the variation in management among North American pediatric institutions, and the resulting outcomes, using a large cohort of patients.

Abstract: Wilms tumor (WT) is the most common renal malignancy in children. Children with favorable histology WT achieve survival rates of over 90%. Twelve percent of patients present with metastatic disease, most commonly to the lungs. The presence of a pleural effusion at the time of diagnosis of WT may be noted on staging imaging; however, minimal data exist regarding the significance and prognostic importance of this finding. The objectives of this study are to identify the incidence of pleural effusions in patients with WT, and to determine the potential impact on oncologic outcomes. A multi-institutional retrospective review was performed from January 2009 to December 2019, including children with WT and a pleural effusion on diagnostic imaging treated at Pediatric Surgical Oncology Research Collaborative (PSORC) participating institutions. Of 1,259 children with a new WT diagnosis, 94 (7.5%) had a pleural effusion. Patients with a pleural effusion were older than those without (median 4.3 vs 3.5 years; p=0.004), and advanced stages were more common (local stage III 85.9% vs 51.9%; p<0.0001). Only 14 patients underwent a thoracentesis for fluid evaluation; 3 had cytopathologic evidence of malignant cells. Event-free and overall survival of all children with WT and pleural effusions was 86.2% and 91.5%, respectively. The rate and significance of malignant cells present in pleural fluid is unknown due to low incidence of cytopathologic analysis in our cohort; therefore, the presence of an effusion does not appear to necessitate a change in therapy. Excellent survival can be expected with current stage-specific treatment regimens

### **1.0 INTRODUCTION**

Wilms tumor (WT) is the most common primary renal tumor and the second most common intraabdominal tumor in children.<sup>1,2</sup> Advancements in therapy have resulted in survival rates over 90% for children with favorable histology Wilms tumor (FHWT).<sup>3</sup> Treatment in North America typically includes upfront surgical resection followed by adjuvant chemotherapy, with or without the addition of radiotherapy. Management is dependent upon patient and tumor characteristics, including age at diagnosis, initial tumor size, tumor weight, margin status, histologic factors, genetic and chromosomal abnormalities, lymph node involvement, the presence of tumor rupture or spill, and the presence of metastatic disease. Metastatic disease is evident in 12% of patients with WT at diagnosis, with the majority of distant disease found in the lung parenchyma (80%); less commonly in the liver (15%).<sup>4–6</sup>

The presence of a pleural effusion at the time of diagnosis has been previously reported in approximately 4% of patients with WT.<sup>7</sup> Given the rarity of this occurrence, its significance and prognostic implications remain unclear, leading to an inconsistent approach to patients with WT and pleural effusions, as some patients may be observed, while others may undergo a thoracentesis for cytopathologic analysis of the fluid.

Pleural metastases have been identified in a subset of patients with WT and pleural effusions, though the literature regarding malignant pleural effusions in the setting of WT is currently limited to case reports.<sup>8–11</sup> Malignant pleural effusions in WT have been successfully managed with either chemotherapy alone or chemotherapy with radiotherapy, resulting in resolution of the effusion without recurrence. These reports raise the question of whether pleural effusions in patients with WT should undergo cytologic evaluation, and how confirmed malignant effusions are optimally managed. The objectives of this study were to describe the incidence of pleural effusions in the setting of WT, and to identify the factors that indicate a malignant effusion. We hypothesize that pleural effusions are present more commonly than previously reported and that larger effusions may have oncologic significance.

#### 2.0 MATERIALS AND METHODS

### 2.1 Data source

Patients from 21 hospitals participating in the Pediatric Surgical Oncology Research Collaborative (PSORC) were included in this retrospective study. PSORC is a multi-institutional consortium of North American pediatric surgeons dedicated to advancing the surgical care of children with cancer. Study data were collected and managed using REDCap<sup>TM</sup> electronic data capture tools hosted at Cincinnati Children's Hospital Medical Center.<sup>12</sup>

## 2.2 Study population

Patients who were 0-18 years of age with a new diagnosis of WT between January 2009 -December 2019 and who had available diagnostic computed tomography (CT) of the chest and abdomen at initial staging were included in this study. Patients older than 18 years of age and those without CT imaging of the chest and abdomen at initial staging were excluded from the study. All participating institutions provided retrospectively obtained data on the total number of patients with WT, the presence of a pleural effusion on initial diagnostic imaging as interpreted by the radiologist at the time of the scan, and the management of the pleural effusion when present. Additionally, participating institutions provided supplementary data on patient demographics, age at diagnosis, tumor size, weight, laterality, local and overall staging, histologic and chromosomal abnormalities, presence and location of metastatic disease, chemotherapy regimen, radiotherapy, and tumor recurrence for all patients with a pleural effusion. Supplementary data for patients without a pleural effusion were only provided by some of the participating institutions. Chemotherapy regimens were used based on the Children's Oncology Group (COG) recommendations for tumor stage and tumor genetics. However, given the participation of numerous institutions across the United States and Canada, institutional variation in management may have been a factor.

Results are reported as proportions for categorical variables and medians with interquartile ranges for quantitative variables. Univariate comparisons between those with and without pleural effusions were completed using nonparametric methods: chi-square or Fisher's exact tests for categorical variables and Wilcoxon rank sum tests for quantitative variables. Event-free and overall survival were summarized using the Kaplan-Meier method. All *p*-values were two-sided and those < 0.05 were considered statistically significant. All statistical analyses were conducted using SAS 9.4 (SAS Institute Inc., Cary, NC, USA).

#### **3.0 RESULTS**

1,259 children with a new diagnosis of WT were evaluated, and 94 (7.5%) had a pleural effusion on initial diagnostic CT imaging (**Figure 1**). Of the children presenting with a pleural effusion, 79 also had a chest x-ray, only 29 (36.7%) of which demonstrated a pleural effusion. Effusions were identified ipsilateral to the tumor in 68.5% of patients and bilateral in 27.2% of patients.

Compared to children without an effusion, patients presenting with an effusion were significantly older (median age 4.3 years [0.3-18.0] vs 3.5 years [0.1-22.4]; p = 0.004), more likely to present with advanced staged tumors (local stage III 83.0% vs 51.6%; p < 0.0001; overall stage III 43.6% vs 26.6%; p < 0.0001; overall stage IV 38.3% vs 25.5%; p < 0.0001), and to have preoperative tumor rupture (36.2% vs 9.0%; p < 0.0001) (**Table 1**). There were no significant differences seen in biological sex (female 55.3% vs 57.9%), race, histology (FHWT 83.3% vs 89.4%), or presence of loss of heterozygosity at 1p/16q (LOH) or 1q gain (all p > 0.05).

Of the 94 patients with an effusion, only 14 patients (14.9%) underwent diagnostic thoracentesis, 12 of whom had effusions large enough to be seen on chest x-ray (Figure 2). It is unknown if these patients had symptoms related to the effusion. From the sampled effusions, only 3 had cytopathologic evidence of malignant cells. All 3 of these patients presented with pleural effusions large enough to be seen on chest x-ray and had pulmonary parenchymal metastatic disease at the time of diagnosis. 30 patients (31.9%) with a pleural effusion received chest radiotherapy as part of their therapeutic course, 29 of whom had pulmonary or mediastinal metastases. The single patient without pulmonary parenchymal metastatic disease who received chest radiotherapy presented with a local stage III (preoperative tumor rupture), overall stage IV (liver metastases) FH tumor, 1q gain and LOH 1p and 16q, and bilateral pleural effusions on initial CT that were not sampled. This patient received radiotherapy to the chest, abdomen, and flank, and remained free of disease after 60 months of follow-up. 64 patients (68.1%) with a pleural effusion did not receive chest radiotherapy, 59 (62.8%) of which had no associated pulmonary disease at the time of diagnosis. Only 3 patients (5.1%) with a pleural effusion and no history of pulmonary disease later relapsed with thoracic disease. All 3 had FHWT, none had their pleural effusions sampled, and only one patient obtained a chest x-ray at initial diagnosis, which did not appreciate an effusion. Event-free and overall survival in the cohort with pleural effusions was 86.2% and 91.5%, respectively, at a median follow-up of 56 months (range 1-219) (Figure 3).

The most common chemotherapy regimen given to WT patients with a pleural effusion was DD-4A (66.0%) (**Table 2**). For the 3 patients with confirmed cytopathologic evidence of a malignant effusion, 3 different regimens were utilized (DDA-4, I, and M). Two patients were female, and two patients had anaplastic histology. All patients had local stage III disease without evidence of

preoperative rupture and overall stage IV disease with metastatic disease to the lungs on presentation. Age at diagnosis was 2.2, 6.9, and 18 years. All 3 patients received chest and flank radiotherapy. All developed recurrent disease, one patient with new metastatic disease to the bone and brain (deceased) and two patients with recurrent pulmonary disease (alive at last follow-up at 23 and 95 months from initial diagnosis).

### **4.0 DISCUSSION**

Limited data exist regarding the significance and prognostic indications of pleural effusions in patients with WT. This cohort of 1,259 patients represents a large analysis of 21 children's hospitals in North America investigating the incidence of pleural effusions in WT. In this multi-institutional cohort, we identified pleural effusions in 7.5% of patients, which is higher than the previously reported rate of 4.3% in a similar retrospective study of 233 patients.<sup>7</sup> As described in the prior report, CT was significantly more sensitive at identifying pleural effusions, as chest x-ray only revealed 36.7% of the pleural effusions seen on CT.<sup>7</sup>

We demonstrated that the presence of a pleural effusion at the time of WT diagnosis is more frequently seen with older patients, advanced stage disease, and in the setting of preoperative tumor rupture. These characteristics are also associated with an increased risk of relapse and mortality.<sup>13–16</sup> Despite patients with pleural effusions having these worse prognostic features, their outcomes (EFS and OS) in this cohort were not different from those patients without effusions. The etiology of pleural effusions in patients with WT is unknown but could be due to various mechanisms. A reactive transudative effusion can develop from irritation of the diaphragm from the primary tumor, diffusion of ascites from the abdominal cavity, or low

oncotic pressures due to hypoalbuminemia, though most patients with WT are not significantly malnourished.<sup>8</sup> A malignant exudative effusion can develop due to inflammation and increased capillary permeability associated with tumor in the chest, thereby increasing pleural fluid production and/or lymphatic blockage, though extensive thoracic tumor burden is also uncommon in patients with WT.<sup>17</sup> In patients with a reactive transudative effusion, the effusion would be expected to resolve post-nephrectomy, while patients with a malignant exudative effusion require systemic therapy aimed at treating underlying pulmonary or pleural metastases. In our cohort, all 3 patients diagnosed with a malignant effusion had concomitant pulmonary metastases. Furthermore, all 3 patients had pleural effusions large enough to be detected on chest x-ray. The question of whether larger effusions have a higher likelihood of harboring malignant cells, however, cannot be clearly determined from our dataset. Practice patterns from the participating institutions seem to favor sampling of larger effusions, perhaps due to symptoms, as 12 of the 14 sampled pleural effusions were visualized on chest x-ray.

The added benefit of chest radiotherapy in WT patients with pleural effusions in the absence of known thoracic metastatic disease remains unclear, given a rarity of pleural effusions that were cytopathologically evaluated in our cohort. Our cohort consisted of 3 patients with pleural effusions at initial diagnosis without any associated pulmonary disease who later relapsed with pulmonary disease. All patients had FHWT with ages ranging from 5 - 73 months. Unfortunately, none underwent thoracentesis and only one patient had a chest x-ray at the time of diagnosis, which did not detect the pleural effusion, indicating a smaller size of the effusion. Existing literature on the management of WT patients with known malignant effusions without concomitant metastatic pulmonary disease is limited to case reports. Patients with resolution of

pleural effusions following treatment with either systemic chemotherapy alone or systemic chemotherapy in combination with chest radiation both had favorable outcomes, with no recurrence of disease after years of follow-up.<sup>8–10</sup> The added benefit of chest radiotherapy is unclear, whereas it may add significant morbidity, given that approximately 60% of pediatric cancer survivors suffer from chronic health issues as young adults.<sup>3</sup> Specifically, chest irradiation can result in restrictive spinal growth, scoliosis, cardiomyopathy, interstitial pneumonitis, restrictive lung disease, and secondary malignancies, including a 30% risk of female breast cancer by the age of 50 years.<sup>3,18–24</sup> The substantial potential morbidity of these additional therapies obligates physicians to be more directive in their prescription, with cytology of pleural effusions guiding such decisions.

By pooling data from multiple institutions participating in PSORC, a larger and more diverse cohort of patients was evaluated. However, the implications of our study remain limited. Due to the retrospective nature of the study, there is a risk for inherent biases, including selection bias, as the patient outcomes are already known, as well as reporting biases, with multiple institutions contributing a large amount of data that was collected from a period that spanned many years. Furthermore, a relatively low incidence of pleural effusions underwent cytopathologic evaluation. Thus, we were unable to determine the utility of thoracentesis or make strong recommendations on the management of patients with WT who present with suspected malignant pleural effusion.

Thoracentesis may be beneficial in the setting of large, symptomatic, or recurrent effusions, or when there is diagnostic utility for suspected metastatic disease. Unfortunately, we did not have knowledge of symptoms in the setting of pleural effusions or indications for why thoracentesis was performed in this retrospective study. Although pleural effusions are not currently a component of the COG staging for WT, we have found them to be a marker of more advanced stage disease. Thoracentesis at the time of surgical resection or central line placement may be considered to better understand the true incidence of malignant pleural effusions and how that may impact therapy and patient outcomes. However, the excellent outcomes we report despite the presence of an effusion need to be considered against the morbidity of an additional invasive procedure, therefore definitive recommendations to sample pleural effusions cannot be made based upon this review. Clinical judgement should dictate the need for thoracentesis in specific scenarios, such as the presence of symptoms, a large effusion visible by chest x-ray, a persistent effusion following initial therapy, or if the cytology would result in treatment modification.

Given the low incidence of known malignant pleural effusions, there is currently no evidence to support a change in the management of children with WT who present with suspected benign pleural effusions. Furthermore, excellent survival can be expected with current stage-specific WT treatment regimens. We believe consideration should be given to thoracentesis for select indications at the time of initial intervention for WT, specifically if the results of the procedure would potentially modify therapy, but routine thoracentesis for all patients with WT and a pleural effusion is not currently recommended.

### Author Contributions

Conceptualization, A.A. and J.H.A.; Methodology, A.A., J.S., B.N.M, D.H.R., J.H.A.; Investigation, A.A., H.N.R., P.S, L.J.T., R.W., S.C., A.F.U., S.Y.C., S.W.M., S.S.S., R.L.M., M.E.J., T.Z., K.C., H.C., K.M., S.J.C., S.B.L., J.Da., J.Dh., J.P.M., H.G., L.M., S.R., P.E.K., N.R., T.D., V.P.; Writing - Original Draft, A.A., J.S., J.H.A.; Writing - Review & Editing, M.M.M, A.J.M., B.N.M., D.H.R., E.S.K., Z.J.K., R.D., N.P., T.B.L., H.N.L., E.T.T., S.F.P., N.M.S., D.R.L., B.S.R., R.D.G., E.A.F., R.L.R., P.F.E., E.N., H.D.L., R.T.P., J.H.A.; Supervision, J.H.A. The work reported in the paper has been performed by the authors, unless clearly specified in the text.

### **Conflict of Interest**

The authors have no conflicts of interest to declare.

#### **Data Availability Statement**

The data that support the findings of this work are available from the corresponding author upon reasonable request.

#### **Ethics Statement**

Central Institutional Review Board (IRB) approval was obtained at Cincinnati Children's Hospital Medical Center (IRB#2020-0488) and each institution obtained IRB approval, either individually or through reliance on the central IRB. The need to obtain consent for collecting, analyzing, and publication of the retrospectively obtained and anonymized data for this non-interventional study was waived.

## References

- Ries LAG, Smith MA., Gurney JG, Linet M, Tamra T, Young JL, Bunin GR. Cancer incidence and survival among children and adolescents: United States SEER Program 1975-1995. NIH Pub No 99-4649. 1999.
- Feuer EJ, Cronin KA. National Cancer Institute SEER Cancer Statistics Review 1975-2012. Natl Cancer Inst. 2015.
- Wright KD, Green DM, Daw NC. Late effects of treatment for Wilms tumor. *Pediatr Hematol Oncol.* 2009; 26: 407-413.
- 4. Davidoff AM. Wilms Tumor. Adv Pediatr. 2012; 59: 247-267.
- 5. Davidoff AM. Wilms' tumor. Curr Opin Pediatr. 2009; 21: 357-364.
- 6. Ehrlich PF, Ferrer FA, Ritchey ML, Anderson JR, Green DM, Grundy PE, Dome JS, Kalapurakal JA, Perlman EJ, Shamberger RC. Hepatic metastasis at diagnosis in patients with wilms tumor is not an independent adverse prognostic factor for stage IV wilms tumor: A report from the children's oncology group/national wilms tumor study group. *Ann Surg.* 2009; 250: 642-648.
- Corey B, Yang C-H, Wilimas JA, Davidoff A, Dome JS. Significance of pleural effusion at diagnosis of Wilms tumor. *Pediatr Blood Cancer*. 2004; 42: 145-148.
- Betkerur U, Lanzkowsky P. Pleural effusion in Wilms' tumor. *J Pediatr Surgery1*. 1977;12(4): 523-525.
- 9. Canpolat C, Jaffe N. Wilms' tumor: Cure of malignant pleural effusion exclusively with chemotherapy. *Med Pediatr Oncol.* 1995; 24: 274-277.

- Jaffe N, Jockin H, Tefft ME, Traggis D, Filler R. Wilms Tumor: Diagnosis by Thoracentesis. *Chest.* 1973; 64(1):130-132.
- 11. Al-Hadidi A, Lapkus M, Novotny NM, Gowans LK, Chen PY, Stallion A. Wilms Tumor with Pleural Metastasis. *Glob Pediatr Heal*. 2020; 7:1-5.
- Harris PA, Taylor R, Minor BL, Elliot V, Fernandez M, O'Neal L, McLeod L, Delacqua G, Delacqua F, Kirby J, Duda SN, REDCap Consortium. The REDCap Consortium: Building an international community of software partners. *J Biomed Inform*. 2019.
- 13. Pritchard-Jones K, Kelsey A, Vujanic G, Imeson J, Hutton C, Mitchell C. Older age is an adverse prognostic factor in stage I, favorable histology Wilms' tumor treated with vincristine monochemotherapy: A study by the United Kingdom Children's Cancer Study Group, Wilm's Tumor Working Group. *J Clin Oncol.* 2003; 21: 3269-3275.
- 14. Irtan S, Jitlal M, Bate J, Powis M, Vujanic G, Kelsey A, Walker J, Mitchell C, Machin D, Pritchard-Jones K. Risk factors for local recurrence in Wilms tumour and the potential influence of biopsy - The United Kingdom experience. *Eur J Cancer*. 2015; 51: 225-232.
- Brisse HJ, Schleiermacher G, Sarnacki S, Helfre S, Philippe-Chomette P, Boccon-Gibod L, Peuchmaur M, Mosseri V, Aigrain Y, Neuenschwander S. Preoperative Wilms tumor rupture: A retrospective study of 57 patients. *Cancer*. 2008; 113: 202-213.
- Shamberger RC, Guthrie KA, Ritchey ML, Haase GM, Takashima J, Beckwith JB, D'Angio GJ, Green DM, Breslow NE. Surgery-related factors and local recurrence of Wilms tumor in National Wilms Tumor Study 4. *Ann Surg.* 1999; 229: 292-297.
- 17. Light RW. Pleural effusions. Med Clin North Am. 2011; 95(6): 1055-1070.
- 18. Breslow NE, Takashima JR, Whitton JA, Moksness J, D'Angio GJ, Green DM. Second malignant neoplasms following treatment for Wilms' tumor: A report from the National

Wilms' Tumor Study Group. J Clin Oncol. 1995; 13: 1851-1859.

- Wallace WHB, Shalet SM, Morris-Jones PH, Swindell R, Gattamaneni HR. Effect of abdominal irradiation on growth in boys treated for a wilms' tumor. *Med Pediatr Oncol*. 1990; 18: 441-446.
- Mäkipernaa A, Heikkilä JT, Merikanto J, Marttinen E, Siimes MA. Spinal deformity induced by radiotherapy for solid tumours in childhood: A long-term follow up study. *Eur J Pediatr*. 1993; 152: 197-200.
- Green DM, Breslow NE, Evans I, Moksness J, D'Angio GJ. Treatment of children with stage IV favorable histology Wilms tumor: A Report from the National Wilms Tumor Study Group. *Med Pediatr Oncol.* 1996; 26: 147-152.
- 22. Green DM, Finklestein JZ, Tefft ME, Norkool P. Diffuse interstitial pneumonitis after pulmonary irradiation for metastatic Wilms' tumor. A report from the National Wilms' tumor study. *Cancer*. 1989; 63: 450-453.
- Green DM, Grigoriev YA, Nan B, Takashima JR, Norkool PA, D'Angio GJ, Breslow NE. Congestive heart failure after treatment for Wilms' tumor: A report from the National Wilms' Tumor Study Group. *J Clin Oncol.* 2001; 19: 1926-1934.
- Moskowitz CS, Chou JF, Wolden SL, Bernstein JL, Malhotra J, Friedman DN, Mubdi NZ, Leisenring WM, Stovall M, Hammond S, Smith SA, Henderson TO, Boice JD, Hudson MM, Diller LR, Bhatia S, Kenney LB, Neglia JP, Begg CB, Robison LL, Oeffinger KC. Breast cancer after chest radiation therapy for childhood cancer. *J Clin Oncol.* 2014; 32: 2217-2223.

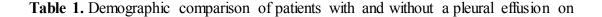

presentation.

Table 2. Chemotherapy regimens for patients with pleural effusion diagnosed on presentation.

**Figure 1.** Flow diagram of children with Wilms tumor who presented with a pleural effusion on initial diagnostic CT and chest x-ray.

Figure 2. Flow diagram of children with Wilms tumor who underwent a thoracentesis with the presence of malignant cytology.

Figure 3. Kaplan Meier Survival curves for patients with a pleural effusion.

Some Wilms tumor patients have fluid around the lungs, or pleural effusion, at diagnosis, but its effect on outcomes is not well known. Here, the authors evaluated data from 1259 children with WT from 21 hospitals in North America. Pleural effusion was present in 7.5% of patients, higher than the previously reported rate of 4.3%, and management was not standardized among different hospitals. The authors also report that patients with pleural effusion were more likely to present with advanced stage tumors and to have their preoperative tumor rupture, but their outcomes were not significantly worse than other patients.

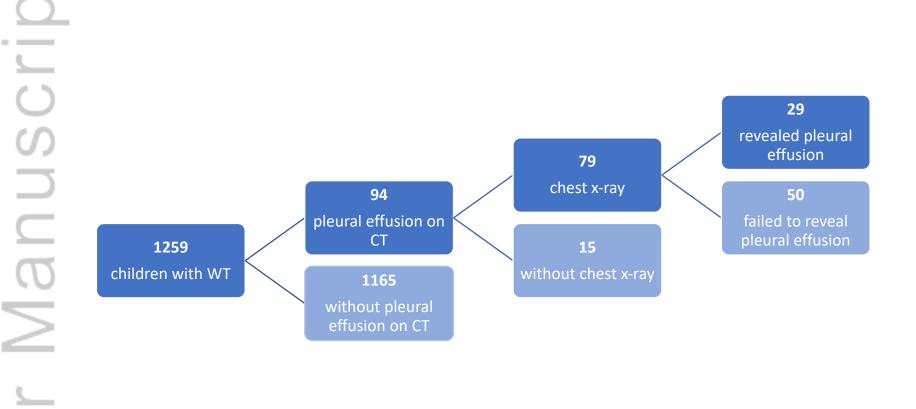

\_

Autho

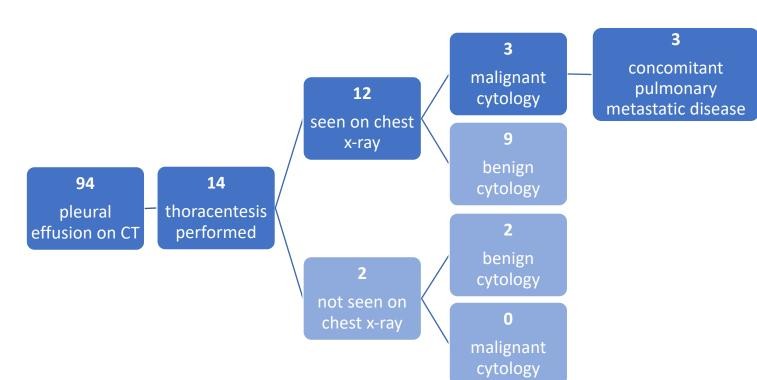

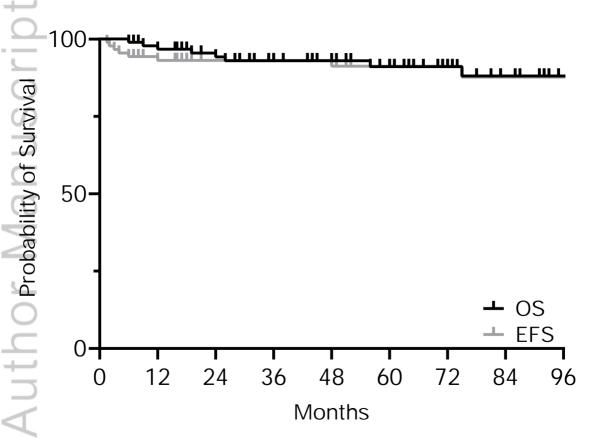

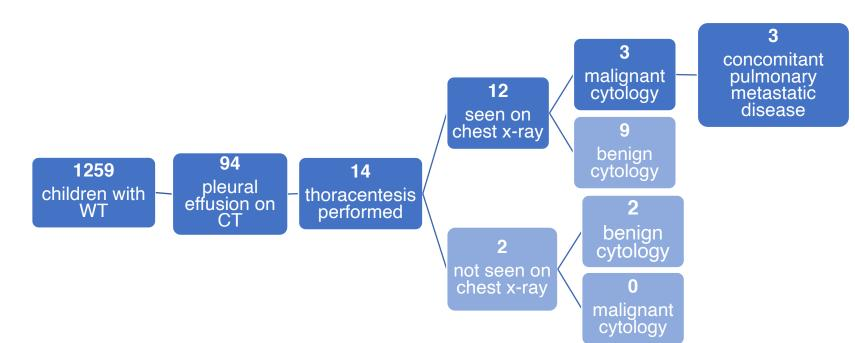

	Pleural	No Pleural	p-value
	Effusion	Effusion	
Number of patients	94	612*	
Age at diagnosis, months	52 (3-216)	42 (<1-269)	0.0042
median (range)			
Histology			0.15
Favorable	74 (78.7%)	518 (84.7%)	
Anaplastic/Unfavorable	14 (14.9%)	62 (10.1%)	
Unknown	6 (6.4%)	32 (5.2%)	
Local stage			<.0001
Stage I	4 (4.3%)	116 (19.0%)	
Stage II	8 (8.4%)	164 (26.8%)	
Stage III	78 (83.0%)	316 (51.6%)	
Unknown	4 (4.3)	16 (2.6%)	
Overall stage			< .0001
Stage I	3 (3.2%)	104 (17.0%)	
Stage II	7 (7.5%)	134 (21.9%)	
Stage III	41 (43.6%)	163 (26.6%)	
Stage IV	36 (38.3%)	156 (25.5%)	
Stage V	5 (5.3%)	53 (8.7%)	
Unknown	2 (2.1%)	2 (0.3%)	
Tumor size, cm	11.5 (1.2-25)	11.1 (1.3-28)	0.76
median (range)			
Preoperative tumor rupture	34 (36.2%)	55 (9.0%)	<.0001

 Table 1. Demographic comparison of patients with and without a pleural effusion on

presentation.

\*Statistics for patients without a pleural effusion based on 612 (out of 1165) patients. P-values result from chi-square or Fisher's exact tests for categorical variables and Wilcoxon rank sum tests for quantitative variables. Supplementary data on patients without pleural effusions only provided by some participating institutions.

Table 2. Chemotherapy regimens for patients with pleural effusion diagnosed on presentation.

Regimen		%
DD-4A [102] VCR, dactinomycin, doxorubicin x24 wks; baseline nephrectomy or		66.0
biopsy with subsequent nephrectomy		
EE-4A [102] VCR, dactinomycin x 18 weeks post nephrectomy		6.4
I [154] VCR, doxorubicin, cyclophosphamide, etoposide x 24 weeks post		1.1
nephrectomy		
M [223] VCR, dactinomycin, doxorubicin, cyclophosphamide, and etoposide with	7	7.4
subsequent radiation therapy		
UH1 [224] VCR, doxorubicin, cyclophosphamide, carboplatin, and etoposide x 30	8	8.5
weeks with radiation therapy		
UH2 [224] VCR, doxorubicin, cyclophosphamide, carboplatin, etoposide,	2	2.1
vincristine, and irinotecan x 36 weeks with radiation therapy		
Other regimen	8	8.5