# Pheochromocytoma, Polycythemia, and Venous Thrombosis

BARRY L. SHULKIN, M.D. BRAHM SHAPIRO, M.B., Ch.B., Ph.D. JAMES C. SISSON, M.D. Ann Arbor, Michigan

From the Division of Nuclear Medicine, University of Michigan Medical Center, Ann Arbor, Michigan. This work was supported in part by Department of Health, Education, and Welfare Grant 3 MO1 RR 00042-22-CLR and National Institute of Arthritis, Metabolism, and Digestive Diseases Grant RO1 AM 21477. Requests for reprints should be addressed to Dr. Barry L. Shulkin, University of Michigan Medical Center, Division of Nuclear Medicine, B1G412 Box 0028, Ann Arbor, Michigan 48109-0028. Manuscript submitted February 16, 1987, and accepted April 23, 1987. Polycythemia is rarely associated with pheochromocytoma. A patient with a 22-year history of malignant pheochromocytoma is presented in whom major complications developed as a result of long-standing polycythemia, apparently due to secretion of erythropoletin by the tumors. Despite attempts to reduce tumor burden by surgery, chemotherapy, and large doses of I-131-metaiodobenzylguanidine, polycythemia persisted. Extensive venous thrombosis developed requiring hospitalization and anticoagulation. Thus, polycythemia itself may be a cause of major morbidity in patients with pheochromocytoma, and prophylactic measures may be warranted. Review of the 130 patients with benign and malignant pheochromocytoma studied since the introduction of I-131-metaiodobenzylguanidine in 1980 revealed another six patients with hematocrits over 50 but only one had a hematocrit greater than 55 and required regular phlebotomy. In contrast, anemia (hematocrit less than 35) due to variety of causes was present in 18 cases.

The deleterious effects of pheochromocytoma are usually directly attributable to the excessive secretion of catecholamines [1,2]. More rarely, pheochromocytomas may secrete other hormones including ACTH, growth hormone-releasing hormone, somatostatin, vasoactive intestinal polypeptide, and possibly substance P and motilin, which may themselves cause additional syndromes [3–8]. We present a patient with malignant, widespread pheochromocytoma in whom major complications developed as a result of long-standing polycythemia, apparently caused by erythropoietin produced by the tumor.

## CASE REPORT

A 32-year-old black man experienced palpitations, diaphoresis, hypertension, and epistaxis at the age of 10 in 1964. The hemoglobin level was 21.8 g/liter (Table I). Multiple abdominal pheochromocytomas were excised and further excisions were attempted two years later. Hemoglobin and hematocrit subsequently declined. Pulmonary metastases developed, followed by skull lesions five years later. In 1975, the patient underwent a chemotherapeutic trial of streptozotocin, carmustine (1,3-bis-[2-chloroethyl]-1-nitrosourea), and vincristine. In 1977, polycythemia was again noted. In 1980, his hematocrit rose to 73. Arterial blood gases on room air at pH 7.42 were as follows: oxygen partial pressure of 80 mm Hg, carbon dioxide partial pressure of 40 mm Hg, and oxygen saturation of 95 percent. Bone marrow examination showed increased cellularity, of which 58 percent was erythropoietic, 41 percent was granulopoietic, and 1 percent was lymphoid (myeloid: erthyroid ratio 0.7, normal 3:1 to 4:1) [9], indicating marked expansion of the erythron. Megakaryocytes were normal and trace amounts of iron were found in the bone marrow. Hemoglobin electrophore-

Clinical Course		Age	Hemoglobin	Hematocrit	White Blood Cell Count	Platelet Count	Erythropoletin
Presentation	1964	10	21.8		5.5		
Repeat abdominal surgery	1966	. 12	15.4	51	8.1		_
Repeat abdominal surgery	1967	13	12.2	39	5.5		
Repeat abdominal surgery	1969	15	11.9	36		<del></del> -	
Chemotherapy	1977	23	19	58	3.2	265	
131-I-MIBG	1981	27	22	70	2.5	136	<u> </u>
131-I-MIBG	1982	28	22.6	70	2.3	117	
				68			56
				70			50
131-I-MIBG	1984	29	21.2	66.5	2.5	135	
Edema, venous thrombosis (Discharge)	1986	31	19.1	60 46*	4.2	126	

### TABLE I Hematologic Profile

MIBG = metaiodobenzylguanidine.

\* Following therapeutic phlebotomy.

sis was normal (hemoglobin A1 97.5 percent and hemoglobin A<sub>2</sub> 2.2 percent); the oxygen dissociation curve showed a P50 of 29.2 mm Hg (normal, 27.2  $\pm$  1.8 mm Hg,  $\pm$  2 SD) [10], which was believed to be normal. Red blood cell mass, determined by chromium-labeled red blood cells, was 4,054 ml (normal, 1,673 to 2,045 ml), plasma volume by radioiodinated albumin was 2,900 ml (normal, 2,048 to 2,944 ml), and whole blood volume was 6,950 ml (normal, 4,082 to 4,990). The patient subsequently received highdose I-131-metaiodobenzylguanidine in an attempt to reduce the tumor burden and catecholamine production [11]. Figure 1 shows the multiple sites of metastatic involvement detected following the second therapeutic dose. A total of 606 mCi of I-131-metaiodobenzylguanidine was administered in four treatments from 1980 to 1984. Plasma and urine catecholamine levels were very high (Table II). In 1982, the erythropoietin level was 56  $\mu$ U/ml (normal, 7 to 33 µU/ml; Bioscience, Van Nuys, California) at which time the hematocrit was 68. The repeat erythropoietin level was 50  $\mu$ U/ml, while the hematocrit was 70. Blood pressure was controlled with 100 mg of phenoxybenzamine daily. The patient irregularly presented for follow-up but maintained two jobs. However, frequent calls from pharmacists questioning the dose of phenoxybenzamine and the frequent prescription refills suggested compliance with the antihypertensive regimen.

At age 31, the patient experienced right lower quadrant pain and returned for follow-up. Blood pressure was 120/74 mm Hg, and the pulse was 70 beats/minute. Nodules were palpable over the right and left parietal regions of the scalp. The abdomen was tender to palpation of the right lower quadrant, but guarding and rebound were absent. The spleen was not enlarged. The extremities were not edematous. Chest radiographs showed multiple pulmonary nodules consistent with metastatic pheochromocytoma. The admission hematocrit was 60. The following day, edema of the right lower extremity developed. Ultrasonography showed extensive venous thrombosis including the infrarenal inferior vena cava, right common femoral, and right inferior epigastric veins. Computed tomography showed bilateral parietal skull metastases. The patient was treated with intravenous heparin, phlebotomy, and subsequently warfarin. The hospital course was unremarkable. Discharge hematocrit was 46. He returned to the emergency services area five days later complaining of lower extremity edema after standing several hours at work. His legs were

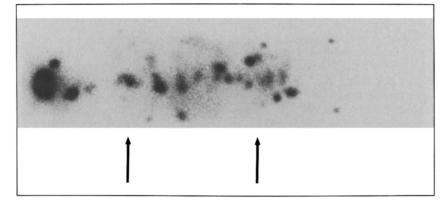

Figure 1. Total body image obtained two days after the intravenous administration of 98 mCi of I-131-metaiodobenzylguanidine. Arrows indicate the location of the right shoulder and right iliac crest. Each of the focal areas of uptake represents a metastatic deposit. Multiple lesions are seen in the skull, including the very large area superiorly with intense uptake, the thoracic and lumbar spine, ribs, pelvis, and femurs, indicating extensive disease. nontender and the results of pulmonary examination were unremarkable. These findings were attributed to venous insufficiency. The patient has not kept subsequent appointments and serial phlebotomies have not been performed as planned.

## COMMENTS

The association of polycythemia and pheochromocytoma is rare. Of 130 patients with benign and malignant pheochromocytomas evaluated at this institution since the introduction of I-131-metaiodobenzylguanidine in 1980, for whom hematologic data are available, only six patients have had hematocrits greater than 50; all, however, except for the patient described herein, have had hematocrits less than 55. This includes a 25-year-old man whose polycythemia was discovered eight years prior to the diagnosis of pheochromocytoma. His hematocrit at age 8 was 73 and has been controlled for the past 13 years by periodic phlebotomy. As with the previous patient, results of pulmonary function, blood gases, hemoglobin electrophoresis, and oxygen dissociation studies were all normal. Erythropoietin levels were not, however, measured.

The observed increases in hematocrit may be more commonly due to reduction in plasma volume [12] and less frequently to expansion of red cell mass. Pheochromocytoma has been found in association with von Hippel-Landau disease [13], in which case the cerebellar hemangioblastomas that may occur appear to secrete an erythropoietin-like substance. Erythropoietin-like activity has been extracted from the pheochromocytomas of patients with polycythemia [14], and resolution of the polycythemia occurs when the tumor is totally removed [12, 14, 15]. The syndrome differs from polycythemia vera by the lack of splenomegaly, or increases in leukocyte or platelet counts, and, as in this case, by the demonstration of excessive and inappropriate circulating erythropoletin immunoactivity. Other causes of polycythemia with elevated erythropoletin activity, such as chronic hypoxia and hemoglobinopathies, are not present.

In patients with pheochromocytoma, anemia occurs much more commonly than polycythemia. We observed 18 patients with pheochromocytoma in whom at least one hematocrit determination was less than 35. There are multiple causes, including prior chemotherapy and probable tumor-induced iron reutilization effects, but the most

TABLE II Levels of Plasma and Urinary Catecholamines and Derivatives\*

· · · · · · · · · · · · · · · · · · ·	1980	1982	1984	1986
Plasma				
Norepinephrine (<500 pg/ml)	25,314	28,920	16,758	5,594
Epinephrine (<100 pg/ml)	618	406	269	261
Urine				
Norepinephrine (<110 μg/24 hr)	2,956	2,467	1,570	
Epinephrine $(<30 \ \mu g/24 \ hr)$	102	230	4	
Normetanephrine $(<165 \ \mu g/24 \ hr)$	1,628	1,937	467	
Metanephrine (<85 $\mu$ g/24 hr)	782	22	6	<u>.</u>
Vanillylmandelic acid $(<7 \text{ mg/24 hr})$	96	92	22	

\* Normal values are listed in parentheses.

common cause appears to be extensive phlebotomy during evaluation.

The low leukocyte count in our patient and the decline in circulating platelets were likely due to prior chemotherapy and to the effects of high doses of I-131-metaiodobenzylguanidine upon the bone marrow. Despite this patient's large tumor burden and massive catecholamine production, his blood pressure is controlled and he continues to work. To our knowledge, however, this is the first demonstration of excessive erythropoietin immunoactivity in the circulation of a patient with pheochromocytoma and polycythemia. The levels of erythropoietin immunoreactivity, most likely secreted by the tumors, were moderately elevated and, given the elevated hematocrit and the normal oxygen delivery, strikingly inappropriate and autonomous. Complications from the polycythemia can occur [16] and, thus, the polycythemia of pheochromocytoma may require prophylactic measures to prevent untoward events.

### ACKNOWLEDGMENT

Special thanks to Katie Workman for secretarial expertise, Shirley Mallette for clinical assistance, and Carl Dmuchowski for data management.

#### REFERENCES

- Van Heerden JA, Sheps SG, Hamberger B, Sheedy PF, Poston JG, Remine WH: Pheochromocytoma: current status and changing trends. Surgery 1982; 91: 367–373.
- Cryer PE: Physiology and pathophysiology of the human sympatho-adrenal neuroendocrine system. N Engl J Med 1980; 303: 436–444.
- 3. Luton JP, Thiebolt P, Bricaire H: Association syndrome de

cushing-pheochromocytome. Nouv Presse Med 1977; 6: 4053-4057.

- Roth K, Wilson D, Eberwine J, et al: Acromegaly and pheochromocytoma: a multiple endocrine syndrome caused by a plurihormonal adrenal medullary tumor. J Clin Endocrine Metab 1986; 63: 1421–1425.
- 5. Viale G, Dell'orto O, Moro E, Cozzaglio L, Coggi G: Vasoac-

tive intestinal polypeptide, somatostatin and calcitoninproducing adrenal pheochromocytoma associated with the watery diarrhea (WDHH) syndrome—first case report with immunohistochemical findings. Cancer 1985; 55: 1099-1106.

- Trump DL, Livingston JN, Baylin SB: Watery diarrhea syndrome in an adult with ganglioneuroma-pheochromocytoma: identification of vasoactive intestinal peptide, calcitonin, and catecholamines and assessment of their biologic activity. Cancer 1977; 40: 1526–1532.
- Lundberg JM, Hamberger B, Schyltzberg M, et al: Enkephalin and somatostatin-like immunoreactivities in human adrenal medulla pheochromocytomas. Proc Natl Acad Sci USA 1979; 76: 4079–4083.
- Vinik A, Shapiro B, Thompson N: Plasma gut hormone levels in 37 patients with pheochromocytomas. World J Surg 1986; 10: 593–604.
- 9. Wintrobe MM: Clinical hematology, 6th ed. Philadelphia: Lea and Febiger, 1967; 38–39.
- Mitchell TR, Pegrum GD: The oxygen affinity of haemoglobin in chronic renal failure. Br J Haematol 1971; 21: 463-

471

- Sisson JC, Shapiro B, Beierwaltes WH, et al: Radiopharmaceutical treatment of malignant pheochromocytoma. J Nucl Med 1984; 25: 197–206.
- Sjoerdsma A, Engelman K, Waldmann T, et al: Pheochromocytoma: current concepts of diagnosis and treatment; combined clinical staff conference at the National Institute of Health. Ann Intern Med 1966; 65: 1302–1325.
- Horton WA, Wong V, Eldridge K: Von Hippel-Lindau disease. Clinical and pathological manifestations in nine families with 50 affected members. Arch Intern Med 1976; 136: 769–772.
- Waldmann T, Bradley J: Polycythemia secondary to a pheochromocytoma with production of an erythropoietin-stimulating factor by the tumor. Proc Soc Exp Biol Med 1961; 108: 425–427.
- Battle J, Alfidi R, Straffon R: Polycythemia secondary to pheochromocytoma. Report of a case. Cleve Clin Q 1971; 38: 121–124.
- 16. Ramsay J, Langlands J: Pheochromocytoma with hypotension and polycythemia. Lancet 1962; II: 126-128.