#### RESEARCH ARTICLE

# Huntington's Disease (HD): Degeneration of Select Nuclei, Widespread Occurrence of Neuronal Nuclear and Axonal Inclusions in the Brainstem

Udo Rüb¹; Matthias Hentschel¹; Katharina Stratmann¹; Ewout Brunt²; Helmut Heinsen³; Kay Seidel¹; Mohamed Bouzrou¹; Georg Auburger⁴; Henry Paulson⁵; Jean-Paul Vonsattel⁶; Herwig Lange⁷; Horst-Werner Korf¹; Wilfred den Dunnen<sup>8</sup>

- <sup>1</sup> Dr. Senckenberg Chronomedical Institute, Goethe-University, Frankfurt/Main, Germany.
- <sup>2</sup> Department of Neurology, University Medical Center Groningen, Groningen, The Netherlands.
- <sup>3</sup> Morphological Brain Research Unit, Psychiatric Clinic, Julius Maximilians University Würzburg, Würzburg, Germany.
- <sup>4</sup> Department of Neurology, Goethe-University, Frankfurt/Main, Germany.
- <sup>5</sup> Department of Neurology, University of Michigan, Ann Arbor, MI.
- <sup>6</sup> The New York Brain Bank/Taub Institute, The Presbyterian Hospital and Columbia University, New York, NY.
- <sup>7</sup> Chorea Center, Department of Neurology, University of Muenster, Münster Germany.
- <sup>8</sup> Department of Pathology and Medical Biology, University of Groningen, Groningen, The Netherlands.

#### Kevwords

axonal inclusions, brainstem, Huntington's disease, neurodegeneration, pathoanatomy, polyglutamine diseases.

#### Corresponding author:

Udo Rüb, MD, Dr. Senckenberg Chronomedical Institute, Goethe-University, Theodor-Stern-Kai 7, Frankfurt/Main D-60590, Germany (E-mail: drueb@gmx.de)

Received 30 October 2013 Accepted 9 December 2013 Published Online Article Accepted 13 December 2013

#### Disclosure statement

All authors have no actual or potential conflicts of interest to disclose, including financial, personal or other relationships with other people or organizations, within 3 years of beginning the work submitted.

doi:10.1111/bpa.12115

### **Abstract**

Huntington's disease (HD) is a progressive polyglutamine disease that leads to a severe striatal and layer-specific neuronal loss in the cerebral neo-and allocortex. As some of the clinical symptoms (eg, oculomotor dysfunctions) suggested a degeneration of select brainstem nuclei, we performed a systematic investigation of the brainstem of eight clinically diagnosed and genetically confirmed HD patients. This post-mortem investigation revealed a consistent neuronal loss in the substantia nigra, pontine nuclei, reticulotegmental nucleus of the pons, superior and inferior olives, in the area of the excitatory burst neurons for horizontal saccades, raphe interpositus nucleus and vestibular nuclei. Immunoreactive intranuclear neuronal inclusions were present in all degenerated and apparently spared brainstem nuclei and immunoreactive axonal inclusions were observed in all brainstem fiber tracts of the HD patients. Degeneration of brainstem nuclei can account for a number of less well-understood clinical HD symptoms (ie, cerebellar, oculomotor and vestibular symptoms), while the formation of axonal aggregates may represent a crucial event in the cascades of pathological events leading to neurodegeneration in HD.

# INTRODUCTION

Huntington's disease (HD) is an autosomal dominantly inherited, progressive and currently untreatable polyglutamine or CAGrepeat disease (10, 16, 17, 24, 31, 46, 49, 56, 62, 72, 76, 77, 81, 82, 85, 86). Clinically, HD presents with somatomotor (ie, chorea, bradykinesia, dystonia, rigidity, dysarthria, dysphagia), oculomotor and psychiatric symptoms, cognitive decline and often with a severe weight loss (5, 16, 25–27, 34, 42, 44, 49, 51, 62, 63, 72, 76, 83, 85, 86). Macroscopic brain alterations in HD commonly include atrophy of all cerebral lobes, reduction of cerebral white matter, atrophy of the striatum and enlarged lateral ventricles

(3, 5, 15, 25–27, 39–41, 62, 63, 72, 73, 81–83). Although the degenerative process of the HD brain is widespread, to date, the severe neuronal loss in the striatum and the layer-specific neurodegeneration in distinct areas of the cerebral neo- and allocortex is considered as generally the hallmark of the neuropathological changes (3, 5, 15, 25–27, 31, 35, 39–41, 47, 52, 62, 63, 72, 73, 81–83). Based on the worsening and topographical spread of the degenerative process of the striatum, a neuropathological HD grading system has been developed (81–83). Some of the unexplained HD symptoms (eg, oculomotor dysfunctions) as well as the previous, but widely forgotten assumptions have suggested additional degeneration of select brainstem nuclei

**Table 1.** Overview of the Huntington's disease (HD) patients studied.

Abbreviations: CAG = number of expanded CAG-repeats in the mutated HD allele; F = female; HD = Huntington's disease; M = male; TI = time interval between the last neurological investigation and death.

HD Patient	Age	Gender	CAG	TI	Vonsattel grade	Onset of initial HD symptoms	Initial HD symtpoms	Duration of HD		
1	51	М	49	60	4	33	Personality changes	18		
2	61	F	45	6	3	35	Chorea	26		
3	64	Μ	41	3	2	55	Chorea	9		
4	65	Μ	45	36	4	53	Ataxia	12		
5	68	F	46	18	3	40	Cognitive decline	28		
6	68	Μ	40	29	3	60	Cognitive decline	8		
7	70	F	44	4	2	50	Chorea	20		
8	91	M	42	72	2	55	Chorea	36		

Patient number, age at death (years), gender, number of expanded CAG-repeats in the mutated HD allele, time interval between the last neurological investigation and death (TI, months), Vonsattel grade of striatal atrophy, age at onset of initial HD symptoms (years), initial HD symptoms, duration of HD (years).

in HD and pointed to the necessity of detailed brainstem studies in HD (5, 32, 34, 35, 41, 42, 44, 45, 62, 64, 81–83).

Located on chromosome 4p16.3, the HD gene harbors meiotically unstable CAG-repeats which encode the pathogenic mutated protein huntingtin (16, 17, 31, 46, 49, 51, 72, 73, 76, 78, 81, 85, 86). In symptomatic HD patients and asymptomatic gene carriers, these CAG-repeats are expanded and lead to a polyglutamine expansion in mutant huntingtin. The normal physiological CAG-repeat sequences comprise six to 35 CAG triplets, whereby sequences of 28 and more already behave instable during meiosis and may be prone to potentially symptomatic mutations. CAG-repeat sequences longer than 35 are considered pathologically expanded, 36 to 40 CAG-repeats lead to an incomplete penetrance and expansions of 41 or more CAG-repeats to the fully developed clinical picture of HD (16, 31, 46, 49, 51, 66, 72, 76, 81, 85, 86).

The subcellular neuronal localization of huntingtin is complex and dynamic. It is normally associated with the Golgi complex and mitochondria, localizes to microtubules and synaptic vesicles, is believed to play an important role in embryogenic development, gene transcription, regulation of axonal transport mechanisms, anterograde and retrograde trafficking of vesicles and organelles, as well as in transport of signaling and trophic factors (1, 17, 21, 31, 46, 66, 79, 81). As with other polyglutamine disease proteins, mutant huntingtin tends to aggregate into insoluble neuronal intranuclear inclusions (NI), which also contain components of the intracellular machinery responsible for protein handling and degrading of misfolded proteins (eg, ubiquitin, proteasome subunits, chaperones) (2, 10, 14, 17, 19, 31, 36, 46–48, 65, 66, 73, 74, 77, 80, 81, 85, 86). Although these NI may be present in the cerebral cortex and striatum of HD patients, their pathogenic role in the demise of neurons still is uncertain (1, 2, 14, 17, 19, 22, 31, 36, 47, 48, 56, 72-74, 80, 81). Recently, we described the brain distribution, neuronal localization and composition of neuropil protein aggregates in another polyglutamine disease, the spinocerebellar ataxia type 3 (SCA3 or Machado-Joseph disease) (69). Inspired by the enigmatic pathogenic role of NI in HD and our recent SCA3 findings, we performed a systematic immunohistochemical study of the brainstem of eight clinically diagnosed and genetically confirmed HD patients and analyzed the presence, distribution and localization of NI and neuropil aggregates in brainstem nuclei or fiber tracts. The results of these analyses were correlated with the pathoanatomical findings obtained upon investigation of unconventional thick tissue sections through the brainstem of these HD patients.

# **PATIENTS AND METHODS**

#### **Patients**

We investigated the brainstem of eight clinically diagnosed and genetically confirmed HD patients (age at death:  $67.3 \pm 11.3$  years; Tables 1 and 2) and of 14 control individuals without histories of neurological or psychiatric diseases in their medical records and no diagnostic abnormalities recognized on neuropathological examination of their brain (eight females, six males; age at death:  $61.6 \pm 16.5$  years) (Table 3). All of our HD patients suffered from involuntary choreatic movements and progressive cognitive decline (patients 1–8; Table 1). Seven showed a severe weight loss (patients 1, 2, 4–8; Table 1), five had dysphagia (patients 1, 2, 4, 5,

**Table 2.** Disease symptoms of the Huntington's disease (HD) patients studied possibly related to brainstem damage.

Patient	Disease symptoms
1	Broad-based gait, dysphagia, slowed horizontal saccades, slowed and saccadic smooth pursuits
2	Broad-based gait, dysphagia
3	Broad-based gait, inability to start horizontal saccades without initial head thrust
4	Ataxia, dysphagia
5	Dysphagia
6	Gait imbalance
7	Broad-based gait, gait imbalance, dysphagia, slowed and saccadic smooth pursuits
8	<del>-</del>

Patient number, disease symptoms possibly related to brainstem damage.

Table 3. Overview of the control individuals studied.

Control individual	Age	Gender	Cause of death	Post-mortem delay
1	39	F	Ulcerative colitis	12
2	39	F	Arrhythmia	21
3	39	F	Thrombotic embolism	16
4	52	F	Cachexia	24
5	54	Μ	Cardiac arrest	24
6	57	F	Arrhythmia	8
7	59	Μ	Arrhythmia	12
8	63	F	Lymphoproliferative disease	18
9	65	F	Cardiac arrest	24
10	66	Μ	Lymphoma, Sepsis	20
11	76	Μ	Urosepsis	19
12	84	Μ	Myocardial infarction	20
13	84	Μ	Myocardial infarction	17
14	86	F	Bronchopneumonia	18

Number of control individual, age at death (years), gender (F = female; M = male), cause of death, post-mortem delay (hours).

7; Tables 1 and 2) and four had dysarthria (patients 1, 4, 3, 7; Table 1). Oculomotor dysfunctions noticed in the medical records of the HD patients included slowed horizontal saccades (patient 1; Tables 1 and 2), saccadic smooth pursuits (patients 1 and 7; Tables 1 and 2) and inability to start horizontal saccades without an initial head thrust (patient 3; Tables 1 and 2). Symptoms indicating dysfunction of the cerebellum and/or the precerebellar brainstem nuclei included unsteady and broad-based gait (patients 1, 2, 3, 7; Tables 1 and 2), dysarthria (patients 1, 3, 7; Table 1), slowed smooth pursuits (patients 1, 7; Tables 1 and 2), ataxia (patient 4, Tables 1 and 2), gait imbalance (patients 6 and 7; Tables 1 and 2) and impaired gait coordination (patient 6, Tables 1 and 2).

Genetical examination revealed the presence of pathologically expanded CAG-repeats in the mutated HD allele of all HD patients (Table 1) (16, 49, 51, 76).

The primary causes of death of our HD patients included cachexia (patients 1, 2, 4, 8; Table 1), subdural hematoma (patient

3; Table 1), aspiration pneumonia (patients 5 and 7; Table 1), ruptured aortic aneurysm (patient 6; Table 1) and pneumonia (patient 7; Table 1).

#### Tissue preparation and treatment

The HD patients' time interval between the last neurological examination and death was  $28.5 \pm 26.2$  months (Table 1). Autopsy of the HD patients was performed within  $10.9 \pm 5.2$  h and that of the control individuals within  $18.1 \pm 4.8$  h post-mortem (Table 3). Neuropathological investigation of the brains of the HD patients and control individuals was performed by an experienced neuropathologist (WF den Dunnen). Along with macroscopical investigations, routine neuropathological examination also included assessment of thin brain tissue sections. After fixation in a 4% agueous formaldehyde solution, the 22 brains (eight HD patients, 14 controls) were assessed macroscopically. A grade of neuropathological severity of striatal degeneration was assigned to the HD brains according to the Vonsattel grading system (Table 1) (81-83). Tissue blocks of the lower brainstem were embedded in polyethylene glycol (PEG 1000, Merck, Darmstadt, Germany) (75) and cut into seven equidistant series of 100 µm thick horizontal sections.

In each instance the first set of serial brainstem tissue sections was stained for lipofuscin pigment (aldehyde-fuchsin) and Nissl material (Darrow red) (3, 4, 61–64) and applied for neuroanatomical orientation and pathoanatomical assessment of nerve cell loss in the HD patients (Table 4).

The pathoanatomical approach complements the routine neuropathological examination of thin brain tissue sections in the field of basic neuropathological research. Its application to unconventionally thick serial brain tissue sections allows the recognition of subtle pathological changes and reveals more detailed information with respect to the extent and severity of the pathological processes of neurodegenerative diseases (57, 59, 62, 64). Pathoanatomical examination of neuronal loss in the HD brainstems was performed twice by U. Rüb and its extent was scored as not discernible (–), marked (+) or severe (++) (Table 4). The second assessment of neuronal loss was performed 6 months after the first one and blinded to its results.

**Table 4.** Distribution and extent of neuronal loss in the lower brainstem of Huntington's disease (HD) patients.

Abbreviations: EBR = area of the excitatory burst neurons for horizontal saccades; IO = inferior olive; LV = lateral vestibular nucleus; MV = medial vestibular nucleus; PCRT = parvocellular reticular nucleus; PN = pontine nuclei; RIP = raphe interpositus nucleus; RTTG = reticulotegmental nucleus of the pons; SNC = substantia nigra, compact part; SNR = substantia nigra, reticulate part; SO = superior olive; SUV = superior vestibular nucleus; VII = facial nucleus.

Patient	SNC	SNR	PN	RTTG	SUV	EBR	RIP	SO	VII	PCRT	LV	MV	10
1	+	+	+	+	_	++	++	++	+	+	+	+	+
2	+	+	+	+	+	++	+	++	+	+	+	+	+
3	+	+	+	+	+	+	+	++	_	_	+	+	+
4	+	+	+	+	+	++	++	++	_	-	+	+	+
5	+	+	+	+	-	+	++	+	_	_	+	+	+
6	+	+	+	+	-	+	++	+	_	_	+	+	+
7	+	+	+	+	-	++	++	++	_	_	+	+	+
8	+	+	+	+	-	++	+	++	_	+	+	+	+

In all HD patients and control individuals, the second set of serial brainstem tissue sections was immunolabeled with an antibody directed against the protein aggregation marker p62 (1:100, Santa Cruz, Dallas, TX, USA). The multifunctional protein p62 participates in the intracellular trafficking, aggregation and degradation of various neurodegenerative disease proteins and is known to bind to abnormal nuclear and/or cytoplasmic neuronal accumulations of the disease-specific proteins of various neurodegenerative diseases (35, 36, 67-69). Pretreatment for antigen retrieval before the application of the p62 antibody was performed with 10 mM citrate buffer (pH 6.0) at 90°C for 30 minutes. Positive immunoreactions were visualized with a 3,3diaminobenzidine-tetra-HCl/H<sub>2</sub>O<sub>2</sub> reaction (DAB, D5637 Sigma, Taufkirchen, Germany) resulting in a brown staining. The p62immunolabeled tissue sections were counterstained for lipofuscin pigment (aldehyde-fuchsin) and Nissl material (Darrow red) (3, 4, 61-64) and used for the detection of NI bodies. The evaluation of NI in the HD brainstem nuclei was performed twice by U. Rüb and scored as follows: NI not detectable and this after confirmative, sequential assessments of a given brainstem nucleus (-), rare (+) or many (++). The second assessment of the presence of NI was performed 6 months after the first investigation and blinded to the results of the first assessment.

In each instance the third set of serial brainstem tissue sections was immunostained for GFAP to reveal reactive astrocytes.

Double immunostaining procedures were performed to identify and examine the topographical and intra-axonal localization, as well as composition of neuropil aggregates. The AT270 antibody (1:4000, Thermo Scientific, Rockford, IL; USA), directed against the neuronal cytoskeletal protein tau was used as axonal marker (18, 71) and the anti-p62 antibody applied as marker for axonal protein aggregates (37, 38, 67–69). Pretreatment for antigen retrieval prior to the application of the p62 antibody was performed with 10 mM citrate buffer (pH 6.0) at 90°C for 30 minutes. Positive axonal immunostaining was visualized with SK4700 (Linaris, D-97877 Wertheim, Germany), resulting in a blue-grey staining, and the p62 immunolabeling with 3,3-diaminobenzidine-tetra-HCl/H<sub>2</sub>O<sub>2</sub> (DAB, D5637 Sigma) resulting in a brown staining. The presence of p62-immunopositive axonal inclusions was semi-quantitatively assessed by U. Rüb and M. Hentschel and

categorized as follows: axonal inclusions not detectable even after a time period of 3 minutes of careful investigation of a given fiber tract (–), or rare, or detectable after a time period of 3 minutes of examination (+), many (++) (Table 5). The assessments of U. Rüb and M. Hentschel were performed independently and blinded to the results of each other.

Double immunofluorescence was also applied to investigate the colocalization of the p62 shuttle protein with (i) the pathologically altered disease protein huntingtin harboring an elongated polyglutamin tract or (ii) ubiquitin in axonal aggregates. We applied the 1C2 antibody (1:3000, Millipore, Billerica, CA, USA) to confirm the presence of huntingtin with an expanded polyglutamine sequence of more than 37 repeats in the axonal aggregates and used an ubiquitin antibody (1:1000, Cell Signaling, Danvers, MA, USA) to investigate their additional association with the small degradation-related protein ubiquitin. Select brainstem tissue sections of all HD patients were (i) incubated with both the monoclonal mouse and polyclonal rabbit primary antibodies for 20 h at room temperature; (ii) followed by secondary incubation for 90 minutes with Alexa 488 (1:1000, Invitrogen, Carlsbad, CA, USA) and CY3 conjugated secondary antibodies (1:500, Jackson ImmunoResearch, West Grove, PA, USA); and (iii) treated for 10 minutes with 0.06% sudan-black for quenching of autofluorescence. The primary and secondary antibodies were applied simultaneously (69, 78). Antigen retrieval for p62/ ubiquitin double immunostainings was performed as described above. Retrieval for 1C2/p62 was performed with Tris/HCl pH 9 at 90-05°C for 30 minutes, followed by incubation in 100% formic acid for 3 minutes at room temperature.

We investigated the reproducibility of the examination of the presence of NI, occurrence of axonal p62 immunoreactive aggregates in brainstem fiber tracts, and of brainstem neurodegeneration in the HD patients by means of inter-rater and intra-rater reliabilities and calculated the weighted kappa coefficient  $K_{\rm w}$  (BiAS for Windows, version 9.14, Epsilon, Darmstadt, Germany). In the case of disagreement of the investigators, the final assessment of neuronal loss, presence of NI and intra-axonal aggregates was decided during a final consensus meeting. Kendall's rank correlation coefficient tau  $(\tau)$  was applied to examine the correlation between neuronal loss in brainstem nuclei of the HD patients and

**Table 5.** Distribution of p62-immunopositive protein aggregates in axons of brainstem fiber tracts of Huntington's (HD) patients. Abbreviations: CCT = central tegmental tract; CU = cuneate fascicle; DST = dorsal spinocerebellar tract; GR = gracile fascicle; ICP = inferior cerebellar peduncle; LL = lateral lemniscus; MCP = medial cerebellar peduncle; ML = medial lemniscus; MLF = medial longitudinal fascicle; NSP = nigrostriatal pathway; OCF = olivocerebellar fibers; PCF = pontocerebellar fibers; PYR = pyramidal tract; SCP = superior cerebellar peduncle; SOL = solitary tract; SPV = spinal trigeminal tract; TZ = trapezoid body; VST = ventral spinocerebellar tract; III = oculomotor nerve; IV = trochlear nerve; V = trigeminal nerve; VI = abducens nerve; VII = facial nerve; VIII = vestibulocochlear nerve; IX/X = vagal nerve; XII = hypoglossal nerve.

Patient	111	IV	NSP	MLF	LL	ML	SCP	V	MCP	PCF	VI	VII	ΤZ	CTT	VIII	ICP	PYR	SPV	IX/X	SOL	OCF	CU	GR	DST	VST	XII
1	+	+	++	+	+	+	++	+	+	+	+	+	+	+	++	+	+	+	+	Х	+	+	+	++	++	+
2	+	+	++	+	+	+	++	+	+	+	+	+	+	++	++	+	+	+	+	+	+	+	+	+	+	+
3	+	+	++	+	+	+	+	+	+	+	+	+	+	+	+	+	+	+	+	+	+	+	+	+	+	+
4	+	+	++	+	+	+	+	+	+	++	+	+	+	++	+	+	+	+	+	+	+	+	+	+	+	+
5	+	+	++	+	+	+	+	+	+	++	+	+	+	++	+	+	+	++	+	++	++	+	+	+	+	_
6	+	+	++	+	++	+	++	+	+	+	+	+	+	+	+	+	+	+	+	+	+	+	+	++	++	+
7	+	+	++	++	++	+	+	+	+	+	+	+	+	++	+	+	+	+	+	+	+	++	++	+	+	+
8	+	+	++	+	+	+	++	++	+	+	+	++	+	++	++	+	+	++	+	+	++	+	+	+	+	+

the length of the CAG-repeats in the mutated HD allele, age of HD onset, duration of HD, age at death and the Vonsattel grade of striatal atrophy (BiAS for Windows, version 9.14, Epsilon). The  $\tau$  coefficient was also used to describe the correlation between the extent of neuronal loss in the brainstem nuclei of the HD patients and the presence of p62 immunoreactive axonal inclusions in associated brainstem fiber tracts (BiAS for Windows, version 9.14, Epsilon).

Examination of the HD and control brainstems was approved by the Ethical board of the Faculty of Medicine at the Goethe University of Frankfurt/Main.

## **RESULTS**

The lower brainstem of all HD patients along with a flattened pons showed no macroscopic signs of degeneration (Figure 1).

In contrast to the routine neuropathological examination performed on thin tissue sections, our pathoanatomical study of thick tissue sections revealed neurodegeneration of select brainstem nuclei in all HD patients (Table 4).

A consistent neuronal loss was present in the dopaminergic compact part and GABAergic reticulate part of the substantia nigra, precerebellar pontine nuclei, reticulotegmental nucleus of the pons (Figure 2A,B), inferior olive (Figure 3E,F), in the premotor oculomotor area of the excitatory burst neurons for horizontal saccades (Figure 2C,D), raphe interpositus nucleus (Figure 2E,F), auditory superior olive (Figure 3C,D), lateral and medial vestibular nuclei (Figure 3A,B) Table 4). In addition, in a subset of our HD patients, a mild neuronal loss was also present in the superior vestibular nucleus, as well as in the ingestion-related facial and parvocellular reticular nuclei (Table 4).

Calculation of Kendall's rank correlation coefficient tau  $(\tau)$  revealed no significant correlation between neuronal loss in brainstem nuclei and the length of the CAG-repeats in the mutated

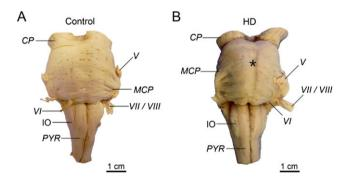

**Figure 1.** The lower brainstem in Huntington's disease (HD). **A.** Ventral aspect of the lower brainstem of a typical 76-year-old male control individual (control individual 11; Table 3). **B.** The lower brainstem with a flattened pons (asterisk) of a clinically diagnosed and genetically confirmed female HD patient (onset of HD symptoms: 40 years; age at death: 68 years; CAG-repeats in the mutated HD allele: 46; Vonsattel grade of striatal atrophy: 3) (HD patient 5; Tables 1 and 2) (81–83). Abbreviations: CP = cerebral peduncle; IO = inferior olive; MCP = medial cerebellar peduncle; PYR = pyramidal tract; V = trigeminal nerve; VI = abducens nerve; VII = facial nerve; VIII = Vestibulocochlear nerve.

HD allele, age of HD onset, duration of HD, age at death and Vonsattel grade of striatal atrophy (all P-values > 0.10). Calculation of the weighted kappa coefficient revealed a nearly perfect intrarater reliability for the semi-quantitative assessment of neuronal loss in the brainstem nuclei of the HD patients ( $K_w = 0.83$ ; P < 0.0001).

No p62 immunoreactive nuclear inclusions (NI) were detected within the brainstem of control brains. However, NI were found within the brainstem of the eight HD patients. They involved both the brainstem nuclei with or without documented neuronal loss. The nucleus of a few neurons had two or even three NI (Figure 4). Calculation of the weighted kappa coefficient revealed a nearly perfect intrarater reliability for the semi-quantitative assessment of p62 immunoreactive NI in brainstem nuclei of the HD patients  $(K_w = 0.90; P < 0.0001)$ .

Unlike in the control individuals studied, p62 immunoreactive axonal inclusions were ubiquitous throughout the brainstem of all HD patients (pyramidal tract, all cerebellar peduncles, medial and lateral lemnisci, medial longitudinal fascicle, trapezoid body, pontocerebellar and olivocerebellar fibers, pontine reticular formation, spinocerebellar tracts, cuneate and gracile fascicles) (Figure 5; Table 5). Axonal inclusions were present in the axonal hillock (Figure 5B) or in more distal parts of the axon (Figure 5A,C-I,K,L,O,P) and in some instances occurred at multiple sites of an affected axon (Figure 5J,M,N). Their shape varied from round (Figure 5H,O), ovoid (Figure 5A,F,P), club-shaped (Figure 5B, E,K,L), irregular (Figure 5C,D,J,M), ramified (Figure 5N), to torpedo-like (Figure 5G,I). Their diameter was either nearly identical to that of the affected axon (Figure 5F,J,N) or larger than the normal axonal diameter (Figure 5A-E,G-I,K-M,O,P). Calculation of weighted kappa revealed a substantial interrater reliability for the semi-quantitative assessment of p62 immunoreactive axonal inclusions in brainstem fiber tracts ( $K_w = 0.74$ ; P < 0.0001).

In contrast to the control cases studied, GFAP immunopositive astroctyes were present in all degenerated and spared brainstem nuclei of all HD patients (data not shown).

Additional double immunostainings of brainstem tissue sections of our HD patients confirmed the presence of a protein with an expanded polyglutamine stretch (ie, detection of mutant huntingtin with the 1C2 antibody) in the p62-immunopositive axonal protein aggregates (Figure 6) and also demonstrated their ubiquitination (Figure 7).

#### **DISCUSSION**

#### Degeneration of the brainstem in HD

The degeneration of the brainstem and its possible clinical relevance in HD has been controversially discussed in neuropathological research for many decades (5, 32, 45, 52, 62, 82, 83). Neuropathological conjectures from years ago indicate that some brainstem nuclei may undergo neuronal loss in HD (ie, dopaminergic and GABAergic substantia nigra, auditory superior olive, lateral vestibular nucleus, precerebellar inferior olive), but these earlier findings have not been revisited or taken into account by current researchers. Thus, the involvement of the brainstem in HD is not among the established degenerative features of HD (5, 32, 41, 52, 82, 83). Our present pathoanatomical study, performed on serial thick tissue sections through the brainstem of eight

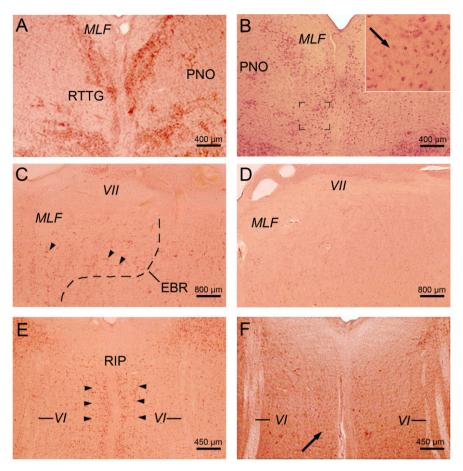

**Figure 2.** Neuronal loss in mid-pontine and pontomedullary nuclei in Huntington's disease (HD). **A.** Horizontal section through the mid-pons of a representative 66-year-old male control individual depicting the oculomotor reticulotegmental nucleus of the pons (RTTG) (control individual 10; Table 3). **B.** Considerable neuronal loss in the RTTG of a 64-year-old male HD patient (CAG-repeats in the mutated HD allele: 41; age at HD onset: 55 years; duration of HD: 9 years; Vonsattel grade of striatal atrophy: 2; patient 3; Tables 1, 2 and 4). Inset shows remaining RTTG nerve cells and lipofuscin deposits in the neuropil (arrow). **C.** Horizontal section through the caudal pons of a typical 54-year-old male control individual depicting the area of the excitatory burst neurons (arrowheads) for horizontal saccades (EBR) with its typical horizontally oriented nerve cells (control individual 5; Table 3). **D.** Complete neuronal loss in the EBR of a 51-year-old male HD patient (CAG-repeats in the

mutated HD allele: 49; age at HD onset: 33 years; duration of HD: 18 years; Vonsattel grade of striatal atrophy: 4; patient 1; Tables 1, 2 and 4). **E.** Horizontal section through the pontomedullary junction of a 39-year-old woman without any medical histories of neuropsychiatric diseases showing the RIP with its typical omnipause neurons for saccades in all directions (arrowheads) (control individual 3; Table 3). **F.** Severe loss of RIP omnipause neurons of a 70-year-old female HD patient. Arrow points to a surviving RIP nerve cell (CAG-repeats in the mutated HD allele: 44; age at HD onset: 50 years; duration of HD: 20 years; Vonsattel grade of striatal atrophy: 2; patient 7; Tables 1, 2 and 4) (A–F: aldehydefuchsin Darrow red staining; 100 μm PEG sections).

Abbreviations: MLF = medial longitudinal fascicle; PNO = pontine reticular nucleus, oral subnucleus; RIP = raphe interpositus nucleus; VI = abducens nerve; VII = facial nerve.

clinically diagnosed and genetically confirmed HD patients, confirms and extends the earlier assumptions regarding brainstem involvement in HD. Based on our findings, damage to the brainstem in HD proved to be more widespread than documented so far in the published literature and included additional nuclei of the precerebellar, vestibular, oculomotor and ingestion-related systems. As degeneration of brainstem nuclei did not correlate with the Vonsattel HD grade of striatal atrophy, it is likely that damage to these nuclei does not develop simultaneously with, but independently from the well-known pathognomonic lesions in the striatum. Taken together, damage to the brainstem again shows that neurodegeneration during HD is not restricted to the striatum

and cerebral neo- and allocortex. We conclude that HD is a multisystem neurodegenerative disease (3, 5, 15, 25–27, 39–41, 73, 81–83) characterized by a distribution of brain damage that shows more overlap with that of the polyglutamine ataxias (eg, spinocerebellar ataxias types 1, 2, 3 and 7) than has been believed (43, 54, 57–61, 70).

# Clinicopathological correlation of brainstem degeneration in HD

The human brainstem is integrated into various brain neurotransmitter systems, as well as into circuits subserving auditory,

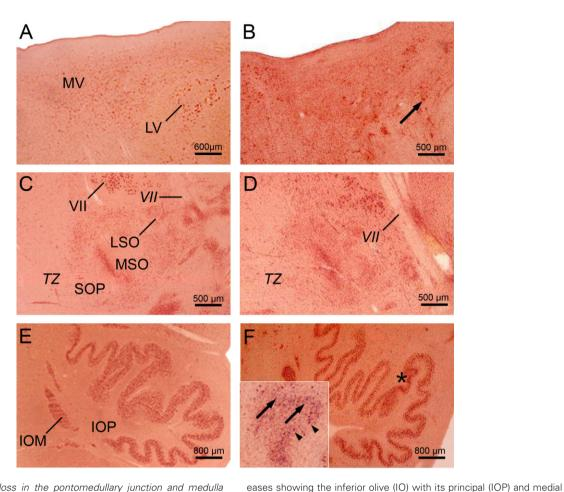

Figure 3. Neuronal loss in the pontomedullary junction and medulla oblongata in Huntington's disease (HD). A. Horizontal section through the pontomedullary junction of a typical 54-year-old male control individual depicting the lateral (LV) and magnocellular portion of the medial (MV) vestibular nuclei (control individual 5; Table 3). B. Severe loss of LV and MV nerve cells of a 61-year-old female HD patient (CAG-repeats in the mutated HD allele: 45; age at HD onset: 35 years; duration of HD: 26 years; Vonsattel grade of striatal atrophy: 3; patient 2; Tables 1, 2 and 4). Arrow points to a remaining giant LV nerve cell. C. Horizontal section through the mid-pons of a representative 54-year-old male control individual depicting the auditory superior olive (SO) with its medial (MSO) and lateral subnuclei (LSO) as well as its periolivary group (SOP) (control individual 5; Table 3). D. SO neuronal loss of a 61-year-old female HD patient (CAG-repeats in the mutated HD allele: 45; age at HD onset: 35 years; duration of HD: 26 years; Vonsattel grade of striatal atrophy: 3; patient 2; Tables 1, 2 and 4) predominantly affecting the LSO and SOP. E. Horizontal section through the medulla oblongata a 84-year-old male control individual without any medical histories of neuropsychiatric dis-

scribed severe neuronal loss in the IOP (asterisk) of an 91-year-old male HD patient (CAG-repeats in the mutated HD allele: 42; age at HD onset: 55 years; duration of HD: 36 years; Vonsattel grade of striatal atrophy: 2; patient 8; Tables 1, 2 and 4). Inset shows devastated area of the IOP (marked in  $\boldsymbol{F}$  by an asterisk) with severe neuronal loss and the presence of extraneuronal lipofuscin deposits. Arrowheads point to remaining IOP nerve cells and arrows to extraneuronal lipofuscin deposits which can serve as reliable marker for neurodegeneration (A–F: aldehyde-fuchsin Darrow red staining; 100  $\mu m$  PEG sections). Abbreviations: IO = inferior olive; IOM = inferior olive, medial accessory

accessory subnuclei (IOM) (control individual 13; Table 3). F. Circum-

Abbreviations: IO = inferior olive; IOM = inferior olive, medial accessory subnucleus; IOP = inferior olive, principal subnucleus; LSO = lateral superior olive; LV = lateral vestibular nucleus; MSO = medial superior olive; MV = medial vestibular nucleus, magnocellular portion; SO = superior olive; SOP = superior olive, periolivary group; TZ = trapezoid body; VII = facial nerve.

precerebellar, ingestion-related, and oculomotor functions, and regulation of posture and balance (7, 9, 28, 29, 33, 58, 60, 64, 84). Although a wide spectrum of oculomotor symptoms typically emerge in HD patients (ie, slowed and saccadic smooth pursuits, reduced gain of the vestibulo-ocular reflex and optokinetic nystagmus, initiating deficits of saccades, slowing, restricted range or loss of horizontally and/or vertical saccades; impaired steady fixation) and may also occur in preclinical HD gene carriers (42, 44, 62), nearly all past attempts to decipher the morphological

counterparts of these oculomotor dysfunctions have failed (32, 45, 62). Progress in the field of the functional neuroanatomy of the human oculomotor networks made over the last two decades led to the identification and characterization of important premotor oculomotor brainstem nuclei. As a result, a detailed and reliable basis for precise structure-function relationships became available which enabled the establishment of clinicopathological correlations in various neurodegenerative diseases (7, 9, 29, 58, 60, 62, 64).

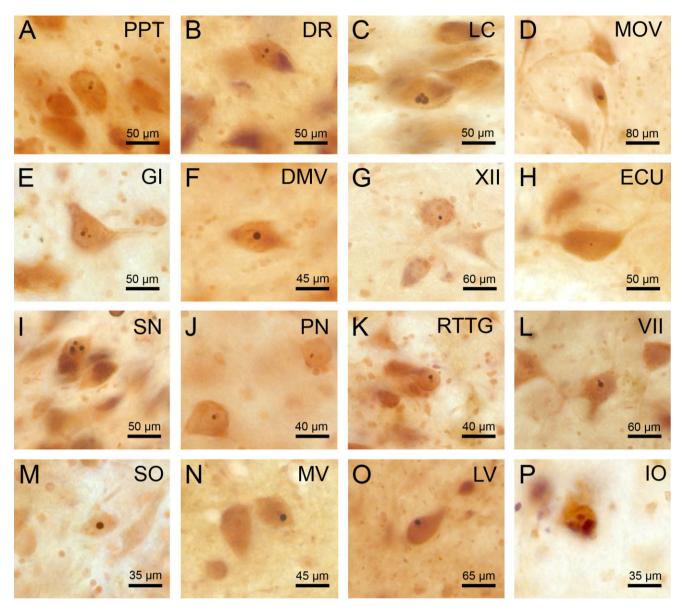

Figure 4. p62 immunoreactive neuronal intranuclear inclusions in spared and degenerated brainstem nuclei in Huntington's disease (HD). P62 immumopositive neuronal intranuclear inclusions (NI) in well-preserved brainstem nuclei in HD: A. pedunculopontine nucleus (PPT), B. dorsal raphe nucleus (DR), C. locus coeruleus (LC), D. motor trigeminal nucleus (MOV), E. gigantocellular reticular nucleus (GI), F. dorsal motor vagal nucleus (DMV), G. hypoglossal nucleus (XII), H. external cuneate nucleus (ECU). NI in degenerated brainstem nuclei in HD: I. substantia nigra (SN), J. pontine nuclei (PN), K. reticulotegmental nucleus of the pons (RTTG), L. facial nucleus (VII), M. superior olive (SO), N. medial vestibular nucleus (MV), O. lateral vestibular nucleus (LV), P. inferior olive (IO) (A, B, F, L, N, O: HD patient 1—Table 1, CAG-repeats

in the mutated HD allele: 49; age at HD onset: 33 years; duration of HD: 18 years; Vonsattel grade of striatal atrophy: 4; C, G, H, M: HD patient 7—Table 1, CAG-repeats in the mutated HD allele: 44; age at HD onset: 50 years; duration of HD: 20 years; Vonsattel grade of striatal atrophy 2: D, I: HD patient 4—Table 1, CAG-repeats in the mutated HD allele: 45; age at HD onset: 53 years; duration of HD: 12 years; Vonsattel grade of striatal atrophy: 4; E, J, K, P: HD patient 6—Table 1, CAG-repeats in the mutated HD allele: 40; age at HD onset: 60 years; duration of HD: 8 years; Vonsattel grade of striatal atrophy: 3) (A–P: p62 immunohistochemistry, counterstaining with aldehyde-fuchsin Darrow red; 100  $\mu$ m PEG sections).

The *raphe interpositus nucleus (RIP)* (Figure 2E) was identified and described in non-human primates and in humans 25 years ago. This small nucleus at the midline of the pontomedullary junction is located between the rootlets of the abducens nerve. The hori-

zontally oriented nerve cells of the RIP are linearly arranged in a narrow band of only two or three nerve cells and represent omnipause neurons that trigger the initiation of vertical and horizontal saccades (7, 9, 29, 58, 62, 64). As the loss of omnipause

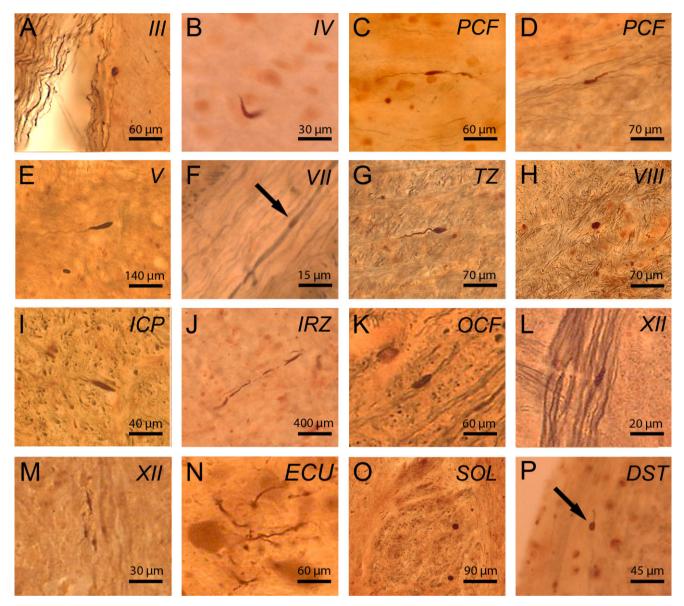

Figure 5. p62 immunoreactive axonal neuronal inclusions in brainstem fiber tracts in Huntington's disease (HD). P62 immumopositive axonal neuronal inclusions in HD: (A) oculomotor nerve (III), (B) trochlear nerve (IV), (C) pontocerebellar fibers (PCF), (D) PCF), (E) trigeminal nerve (V), (F) facial nerve (VIII), (G) trapezoid body (TZ), (H) vestibulocochlear nerve (VIII), (I) inferior cerebellar peduncle (ICP), (J) intermediate reticular zone (IRZ), (K) olivocerebellar fibers (OCF), (L) hypoglossal nerve (XII), (M) hypoglossal nerve (XII), (M) cuneate fascicle (ECU), (O) solitary tract (SOL), (P) dorsal spinocerebellar tract (DST). (A–P: p62/AT270 double immunohistochemistry; 100 μm PEG sections) (A, E, K, N: HD patient 4—Table 1, CAG-repeats in the mutated HD allele: 45; age at HD onset: 53 years; duration of HD: 12 years; Vonsattel grade of striatal atrophy: 4;

B, L, P: HD patient 8—Table 1, CAG-repeats in the mutated HD allele: 42; age at HD onset: 55 years; duration of HD: 36 years; Vonsattel grade of striatal atrophy: 2; C, D, F, G, H: HD patient 2—Table 1, CAG-repeats in the mutated HD allele: 45; age at HD onset: 35 years; duration of HD: 26 years; Vonsattel grade of striatal atrophy 3; I: HD patient 5—Table 1, CAG-repeats in the mutated HD allele: 46; age at HD onset: 40 years; duration of HD: 28 years; Vonsattel grade of striatal atrophy 3; J, O: HD patient 6—Table 1, CAG-repeats in the mutated HD allele: 40; age at HD onset: 60 years; duration of HD: 8 years; Vonsattel grade of striatal atrophy: 3; M: HD patient 1—Table 1, CAG-repeats in the mutated HD allele: 49; age at HD onset: 33 years; duration of HD: 18 years; Vonsattel grade of striatal atrophy: 4).

neurons in the RIP has recently been shown to correlate with slowing of saccades (7, 9, 29, 58, 62, 64), the severe damage to the RIP of our HD patients most likely contributed to the slowing of horizontal saccades observed in our and other HD patients

(Table 2) (42, 44, 45, 62, 64). The human premotor *area of the excitatory burst neurons for horizontal saccades (EBR)* (Figure 2C) was described only some years after the RIP. The EBR is only of about 2.5 mm in width and 2 mm in height and is located

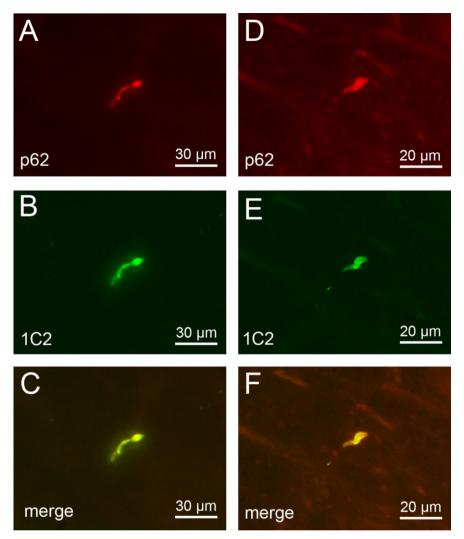

Figure 6. p62 and 1C2 double immunofluorescence of axonal inclusions in brainstem fiber tracts in Huntington's disease (HD). Double immunofluorescence of intra-axonal neuronal inclusions in the nigrostriatal pathway (A-C) and (D-F) pontocerebellar fibers of a representative 51-year-old male HD patient (CAG-repeats in the mutated HD allele: 49: age at HD onset: 33 years; duration of HD: 18 years; Vonsattel grade of striatal atrophy: 4; patient 1; Tables 1, 2 and 5). Immunolabeling with (A,D) an antibody against the proteasomal shuttle protein p62 (red) and (B,E) the anti-polyglutamine marker 1C2 (green). The positive immunoreactions for the anti-polyglutamine marker 1C2 point to the recruitment of the pathologically altered form of the disease protein huntingtin with an elongated polyglutamine stretch into the p62 immunoreactive axonal inclusions (A, D: p62 immunostaining-Cv3; B, E: antipolyglutamine 1C2 immunostaining—Alexa 488; 100 µm PEG sections).

in the pontine reticular formation underneath the medial longitudinal fascicle and the internal genu of the facial nerve (7, 9, 29, 62, 64). The neurons of the EBR are essential for the initiation and generation of horizontal saccades (7, 9, 29, 62, 64). Accordingly, damage to the EBR most likely can account for the initiation deficits of horizontal saccades of our and other HD patients (Table 2) (42, 44, 45, 62).

The *medial*, *lateral and superior vestibular nuclei* (Figure 3A) via their descending spinal projections are crucial for the maintenance of truncal and postural stability (8, 60, 64). Their involvement in our HD patients may explain as to why our and other HD patients suffered from gait, truncal and postural instability with a tendency to fall (Table 2) (6, 20). Because these vestibular nuclei are important building blocks of the oculomotor circuits subserving the optokinetic nystagmus and vestibulo-ocular reaction (8, 62, 64), damage to these nuclei contributes to the occurrence of this type of impaired eye movements in HD (42, 44, 45).

The reticulotegmental nucleus of the pons (RTTG) (Figure 2A) is a crucial component of the brain neural circuit engaged in the regulation and control of smooth pursuit eye movements (62–64). Thus, together with the lesions in the interconnected fastigial

nucleus of the cerebellum (63), damage to the RTTG is well suited to explain why slowed and saccadic smooth pursuits occurred in our and other HD patients (Table 2) (42, 44, 45, 62).

The pontine nuclei and the inferior olive (Figure 3E) represent important building blocks in the precerebellar neuronal circuits and are intimately connected with the cerebellar hemispheres (neo- or pontocerebellum: pontine nuclei and inferior olive), vermal and paravermal regions of the cerebellum (vestibulo- or archicerebellum, spino- or paleocerebellum: inferior olive), as well as associated deep nuclei (ie, fastigial, globose, emboliform and dentate nuclei) (4, 84). Loss of Purkinje cells in the cerebellar cortex and degeneration of nerve cells in all four deep cerebellar nuclei of HD patients (63) in combination with neuronal loss in the precerebellar pontine nuclei and inferior olive are detrimental to the functions accomplished by the precerebellar and cerebellar neural circuits and most likely contributed substantially to the cerebellar disease symtoms observed in our and other HD patients (ie, impairments of rapid alternating movements and fine motor skills, dysarthria, hypotonia, postural instability and ataxia, impaired gait balance, broad-based gait and stance) (Table 2) (34, 49, 63, 85, 86).

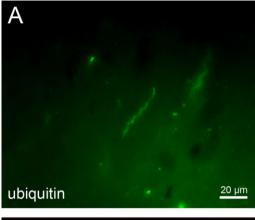



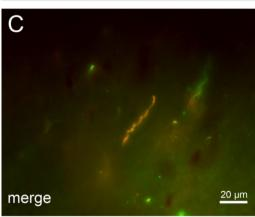

**Figure 7.** *p62* and anti-ubiquitin double immunofluorescence of axonal inclusions in brainstem fiber tracts in Huntington's disease (HD). (**A-C**) Double immunofluorescence of intra-axonal neuronal inclusions in the nigrostriatal pathway of a representative 64-year-old male HD patient (CAG-repeats in the mutated HD allele: 41; age at HD onset: 55 years; duration of HD: 9 years; Vonsattel grade of striatal atrophy: 2; patient 3; Tables 1, 2 and 5) immunolabeled with (**A**) an antibody against the ubiquitin protein (green) and (**B**) the proteasomale shuttle protein p62 (red). The presence of ubiquitin and p62 in intra-axonal aggregates (i) suggests an involvement of the ubiquitin-proteasome pathway in the HD pathogenesis and; (ii) points to defense mechanisms of affected nerve cells that attempt to reduce levels of mutant huntingtin; but (iii) may also reflect a decreased or compromised activity of the ubiquitin-proteasome pathway or its overload in HD (A: p62 immunostaining—Alexa 488; B: anti-ubiquitin immunostaining—Cy3; 100 μm PEG sections).

The *superior olive* is located in the caudal pontine tegmentum, embedded into the trapezoid body and involved in the performance of auditory functions, such as perception of the temporal patterns of sounds and analysis of the spatial attributes of sound sources (ie, location, distance and movement) (Figure 3C) (28, 50). Accordingly, the severe and consistent involvement of the superior olive in our HD patients suggests that impairment of these auditory functions may be among the disease symptoms of HD patients. In view of the striking discrepancy between the involvement of the superior olive in this study and missing clinical reports of auditory impairments in our and other HD patients, additional clinicopathological HD studies are required.

Degeneration of the dopaminergic compact part of the *substantia nigra* is a characteristic and unifying neuropathological hallmark of all clinical syndromes associated with parkinsonian features (eg, Parkinson's disease, progressive supranuclear palsy, multiple system atrophy, corticobasal degeneration) (13, 23). Although our study confirms a consistent loss of nerve cells of the compact and reticulate parts of substantia nigra in HD (39, 41, 52), the severity and extent of the neuronal loss in the compact part of the substantia nigra may not suffice to provoke clinically relevant parkinsonian features in adult HD patients (12, 53). This point of view is in agreement with the clinical experience that parkinsonian extrapyramidal motor features (eg, rigidity) only emerge in juvenile onset HD patients (82, 85, 86).

# Neuronal intranuclear and axonal inclusions and their possible significance to the neurodegenerative process of HD

The aggregation of the disease protein huntingtin into NI bodies is a well-known neuropathological feature of HD (3, 17, 19, 21, 22, 31, 36, 47, 48). NI are most frequent in the degenerated striatum and cerebral neo- and allocortex and may contain components of the cellular protein quality control machinery responsible for removing and degrading structurally abnormal, misfolded and ubiquitin-tagged proteins (ie, ubiquitin, chaperones, proteasome subunits) (2, 17, 19, 21, 22, 30, 31, 47, 48, 55, 65, 74, 80). It is still an open question whether NI are toxic to or protective for affected nerve cells or merely represent pathognomonic morphological hallmarks of HD and currently no idea is in existence with respect to the possible mechanisms in which way they may contribute to damage of affected nerve cells or facilitate their survival (17, 19, 31, 36, 65, 74, 80). In this study, we observed NI in neurons of all brainstem nuclei of HD patients investigated, irrespective of whether they showed signs of degeneration or appeared unaffected, and failed to establish a correlation between the distribution of NI and the pattern of neuronal loss in the brainstem. Evidently, our correlative post-mortem approach cannot provide a conclusive answer to the question whether the NI play a causal role in the cascades of pathological events leading to nerve cell loss. However, our study indicates that NI are to be considered as pathognomonic morphological hallmarks of HD.

In addition, NI neuropathological studies also described the occurrence of neuropil (ie, neuritic or axonal aggregates or swellings) in select brain gray and white matters of HD patients (eg, striatum, cerebral neocortex, internal capsule, cerebral peduncle) (17, 22, 31, 36, 47, 65, 74). Our study represents the first systematic analysis of axonal protein aggregates in fiber tracts of a

coherent brain region of HD patients (ie, brainstem) and for the first time demonstrates that axonal protein aggregations are a consistent and widespread feature of brainstem pathology in HD. Accordingly, together with SCA3, HD has now been recognized as the second polyglutamine disease associated with the presence of axonal protein aggregates (69, 70).

The composition of the intra-axonal inclusions observed here shares many biological similarities with that of the NI. Axonal inclusions in HD can be immunostained with the antipolyglutamine antibody 1C2 and along with the pathologically altered form of the disease protein huntingtin with elongated polyglutamin tract axonal inclusions in HD also contain the degradation-related proteins p62 and ubiquitin. Together with ubiquitin, p62 plays a central role in the highly dynamic pathways that remove and degrade short-lived or aberrantly structured proteins, thus preventing their aggregation (30, 55). Their presence in intra-axonal aggregates of HD patients suggests an involvement of the ubiquitin-proteasome pathway in the HD pathogenesis (10, 30, 84) and points to defense mechanisms of affected nerve cells that attempt to reduce levels of mutant and misfolded huntingtin (10, 17). The presence of ubiquitin and p62 in axonal aggregates also reflects a decreased or compromised activity of the ubiquitinproteasome pathway or its overload in HD causing aggregate formation (10, 30, 64, 80). Upregulation and enhancement of proteasome activity with drugs is considered as a promising therapeutical strategy to reduce the pathological levels of the polyglutamine protein huntingtin and the pathological consequences associated with this aggregation in affected nerve cells (10, 30, 55).

Several disease models have proposed the occurrence and a causative feature of axonal transport deficits in HD (11, 21). Although the pathological mechanisms leading to axonal transport deficits in HD remain unclear, it has been suggested that intraaxonal transport deficits in HD may result from a physical block caused by intra-axonal protein aggregation formation (11, 21). In the present study, we could indeed observe intra-axonal protein aggregates in the brainstem fiber tracts of the HD patients studied, irrespective of the length, caliber or myelinization of the affected axons. In view of their size, diameter and insolubility, these intraaxonal aggregations are likely to physically block and to pertubate anterograde and retrograde axonal transport processes (17, 21, 22, 31, 46, 65). The failure of anterograde transport mechanisms can impair movement of protein complexes, synaptic vesicles and neuronal organelles, can lead to structural changes in axons and accumulations of vesicles and organelles (eg, mitochondria), and can result in synaptic and mitochondrial dysfunction which are detrimental to ATP production and energy metabolism further impairing axonal transport processes (11, 17, 21, 31, 46, 63, 65). In view of the current uncertainties regarding the mechanisms of nerve cell death in HD and the possible consequences of intraaxonal aggregates for neuronal viability or demise, we think it is justified and worthwhile to perform additional HD studies aimed to (i) reconstruct the spatial and temporal evolution of these axonal aggregates and their association with the development of neurodegeneration; and (ii) to investigate the presence of axonal accumulations of cellular organelles, vesicles and proteins in affected axons. These future studies may help to decipher the pathophysiological and pathobiochemical mechanisms of the neurodegenerative process of HD and represent a step forward on the road to a

causative and disease modifying therapy for this severe and disabling human neuropsychiatric disease.

#### **ACKNOWLEDGMENTS**

This study was supported by grants from the Dr. Senckenbergische Stiftung (Frankfurt/Main, Germany), the Deutsche Huntington Hilfe e.V. and NIH R01NS038712 to HLP. The skillful assistance of D. von Meltzer (secretary) is thankfully acknowledged.

#### REFERENCES

- Arrasate M, Finkbeiner S (2012) Protein aggregates in Huntington's disease. Exp Neurol 238:1–11.
- Becher MW, Kotzuk JA, Sharp AH, Davies SW, Bates GP, Price DL, Ross CA (1998) Intranuclear neuronal inclusions in Huntington's disease and dentatorubral and pallidoluysian atrophy: correlation between the density of inclusions and IT15 CAG triplet repeat length. *Neurobiol Dis* 4:387–397.
- Braak H, Braak E (1992) Allocortical involvement in Huntington's disease. Neuropathol Appl Neurobiol 18:539–547.
- Braak H, Rüb U, Del Tredici K (2003) Involvement of precerebellar nuclei in multiple system atrophy. *Neuropathol Appl Neurobiol* 29:60–76.
- Bruyn GW, Bots GTAM, Dom R (1979) Huntington's chorea: current neuropathological status. Adv Neurol 23:83–93.
- Busse ME, Wiles CM, Rosser AE (2009) Mobility and falls in people with Huntington's disease. *J Neurol Neurosurg Psychiatry* 80:88–90.
- Büttner-Ennever JA (2006) The extraocular motor nuclei: organization and functional neuroanatomy. *Prog Brain Res* 151:95–125.
- 8. Büttner-Ennever JA, Gerrits NM (2004) Vestibular system. In: *The Human Nervous System*, 2nd edn. G Paxinos, JK Mai (eds), pp. 1213–1240. Elsevier: San Diego.
- Büttner-Ennever JA, Horn AKE (2004) Reticular formation: eye movements, gaze, and blinks. In: *The Human Nervous System*, 2nd edn. G Paxinos, JK Mai (eds), pp. 479–510. Elsevier: San Diego.
- Davies JE, Sarkar S, Rubinsztein DC (2007) The ubiquitin proteasome system in Huntington's disease and the spinocerebellar ataxias. BMC Biochem 8(Suppl. 1):S2.
- De Vos KJ, Grierson AJ, Ackerley S, Miller CC (2008) Role of axonal transport in neurodegenerative diseases. *Annu Rev Neurosci* 31:151–173
- 12. Den Dunnen WF (2013) Neuropathological diagnostic considerations in hyperkinetic movement disorders. *Front Neurol* **4**:7.
- Dickson DW, Braak H, Duda JE, Duyckaerts C, Gasser T, Halliday GM et al (2009) Neuropathological assessment of Parkinson's disease: refining the diagnostic criteria. Lancet Neurol 8:1150–1157.
- Difiglia M, Sapp E, Chase KO, Davies SW, Bates GP, Vonsattel JP, Aronin N (1997) Aggregation of huntingtin in neuronal intranuclear inclusions and dystrophic neurites in brain. Science 277:1990–1993.
- Dom R, Malfroid M, Baro F (1976) Neuropathology of Huntington's chorea. Studies of the ventrobasal complex of the thalamus. *Neurology* 26:64–68.
- Duyao M, Ambrose C, Myers R, Novelletto A, Persichetti F, Frontali M et al (1993) Trinucleotide repeat length instability and age of onset in Huntington's disease. Nat Genet 4:387–392.
- Gil JM, Rego AC (2008) Mechanisms of neurodegeneration in Huntington's disease. Eur J Neurosci 27:2803–2820.
- 18. Goedert M, Jakes R, Crowther RA, Cohen P, Vanmechelen E, Vandermeeren M, Cras P (1994) Epitope mapping of monoclonal antibodies to the paired helical filaments of Alzheimer's disease:

- identification of phosphorylation sites in tau protein. *Biochem J* **301**(Pt 3):871–877.
- Gourfinkel-An I, Cancel G, Duyckaerts C, Faucheux B, Hauw JJ, Trottier Y et al (1998) Neuronal distribution of intranuclear inclusions in Huntington's disease with adult onset. Neuroreport 9:1823–1826
- Grimbergen YA, Knol MJ, Bloem BR, Kremer BP, Roos RA, Munneke M (2008) Falls and gait disturbances in Huntington's disease. *Mov Disord* 23:970–976.
- Gunawardena S, Goldstein LS (2005) Polyglutamine diseases and transport problems: deadly traffic jams on neuronal highways. *Arch Neurol* 62:46–51.
- Gutekunst CA, Li SH, Yi H, Mulroy JS, Kuemmerle S, Jones R et al (1999) Nuclear and neuropil aggregates in Huntington's disease: relationship to neuropathology. J Neurosci 19:2522–2534.
- Halliday G (2004) Substantia nigra and locus coeruleus. In: *The Human Nervous System*, 2nd edn. G Paxinos, JK Mai (eds), pp. 449–463. Elsevier: San Diego.
- Harper PS (1992) The epidemiology of Huntington's disease. Hum Genet 89:365–376.
- Heinsen H, Rüb U, Bauer M, Ulmar G, Bethke B, Schüler M et al (1999) Nerve cell loss in the thalamic mediodorsal nucleus in Huntington's disease. Acta Neuropathol 97:613–622.
- Heinsen H, Rüb U, Gangnus D, Jungkunz G, Bauer M, Ulmar G et al (1996) Nerve cell loss in the thalamic centromedianparafascicular complex in patients with Huntington's disease. Acta Neuropathol 91:161–168.
- Heinsen H, Strik M, Bauer M, Luther K, Ulmar G, Gangnus D et al (1994) Cortical and striatal neurone number in Huntington's disease. Acta Neuropathol 88:320–333.
- 28. Hoche F, Seidel K, Brunt ER, Auburger G, Schöls L, Bürk K et al (2008) Involvement of the auditory brainstem system in spinocerebellar ataxia type 2 (SCA2), type 3 (SCA3) and type 7 (SCA7). Neuropathol Appl Neurobiol 34:479–491.
- Horn AK (2006) The reticular formation. *Prog Brain Res* 151:127–155.
- Huang Q, Figueiredo-Pereira ME (2010) Ubiquitin/proteasome pathway impairment in neurodegeneration: therapeutic implications. *Apoptosis* 15:1292–1311.
- Imarisio S, Carmichael J, Korolchuk V, Chen CW, Saiki S, Rose C et al (2008) Huntington's disease: from pathology and genetics to potential therapies. Biochem J 412:191–209.
- 32. Koeppen AH (1989) The nucleus pontis centralis caudalis in Huntington's disease. *J Neurol Sci* **91**:129–141.
- 33. Koutcherov Y, Huang XF, Halliday G, Paxinos G (2004)
  Organization of human brain stem nuclei. In: *The Human Nervous System*, 2nd edn. G Paxinos, JK Mai (eds), pp. 267–320. Elsevier: San Diego.
- Kremer B, Weber B, Hayden MR (1992) New insights into the clinical features, pathogenesis and molecular genetics of Huntington disease. *Brain Pathol* 2:321–335.
- Kremer HP, Roos RA, Dingjan GM, Bots GT, Bruyn GW, Hofman MA (1991) The hypothalamic lateral tuberal nucleus and the characteristics of neuronal loss in Huntington's disease. *Neurosci Lett* 132:101–104.
- Kuemmerle S, Gutekunst CA, Klein AM, Li XJ, Li SH, Beal MF et al (1999) Huntington aggregates may not predict neuronal death in Huntington's disease. Ann Neurol 46:842–849.
- Kuusisto E, Kauppinen T, Alafuzoff I (2008) Use of p62/SQSTM1 antibodies for neuropathological diagnosis. *Neuropathol Appl Neurobiol* 34:169–180.
- Kuusisto E, Salminen A, Alafuzoff I (2001) Ubiquitin-binding protein p62 is present in neuronal and glial inclusions in human tauopathies and synucleinopathies. *Neuroreport* 12:2085–2090.

- Lange H, Thorner G, Hopf A, Schroder KF (1976) Morphometric studies of the neuropathological changes in choreatic diseases. *J Neurol Sci* 28:401–425.
- Lange HW (1981) Quantitative changes of telencephalon, diencephalon, and mesencephalon in Huntington's chorea, postencephalitic, and idiopathic Parkinsonism. *Verh Anat Ges* 73:923–925.
- Lange HW, Aulich A (1986) Die Hirnatrophie bei der Huntingtonschen Krankheit. In: *Die Huntingtonsche Krankheit*, 1st edn. H Oepen (ed.), pp. 25–41. Hippokrates Verlag: Stuttgart.
- 42. Lasker AG, Zee DS (1997) Ocular motor abnormalities in Huntington's disease. *Vision Res* **37**:3639–3645.
- 43. Lastres-Becker I, Rüb U, Auburger G (2008) Spinocerebellar ataxia 2 (SCA2). *Cerebellum* 7:115–124.
- Leigh RJ, Newman SA, Folstein SE, Lasker AG, Jensen BA (1983)
   Abnormal ocular motor control in Huntington's disease. *Neurology* 33:1268–1275
- Leigh RJ, Parhad IM, Clark AW, Buettner-Ennever JA, Folstein SE (1985) Brainstem findings in Huntington's disease. Possible mechanisms for slow vertical saccades. *J Neurol Sci* 71:247–256.
- Li JY, Conforti L (2012) Axonopathy in Huntington's disease. *Exp Neurol* 246:62–72.
- Maat-Schieman M, Roos R, Losekoot M, Dorsman J, Welling-Graafland C, Hegeman-Kleinn I et al (2007) Neuronal intranuclear and neuropil inclusions for pathological assessment of Huntington's disease. Brain Pathol 17:31–37.
- 48. Maat-Schieman ML, Dorsman JC, Smoor MA, Siesling S, van Duinen SG, Verschuuren JJ et al (1999) Distribution of inclusions in neuronal nuclei and dystrophic neurites in Huntington disease brain. J Neuropathol Exp Neurol 58:129–137.
- Margolis RL, Ross CA (2003) Diagnosis of Huntington disease. Clin Chem 49:1726–1732.
- Moore JK, Linthicum FH (2004) Auditory system. In: *The Human Nervous System*, 2nd edn. G Paxinos, JK Mai (eds), pp. 1241–1279.
   Elsevier: San Diego.
- 51. Myers RH (2004) Huntington's disease genetics. *NeuroRx* 1:255–262.
- Oyanagi K, Takeda S, Takahashi H, Ohama E, Ikuta F (1989) A quantitative investigation of the substantia nigra in Huntington's disease. *Ann Neurol* 26:13–19.
- Paulus W, Jellinger K (1991) The neuropathologic basis of different clinical subgroups of Parkinson's disease. *J Neuropathol Exp Neurol* 50:743–755.
- Riess O, Rüb U, Pastore A, Bauer P, Schöls L (2008) SCA3: neurological features, pathogenesis and animal models. Cerebellum 7:125–137.
- Rubinsztein DC (2006) The roles of intracellular protein-degradation pathways in neurodegeneration. *Nature* 443:780–786.
- Rubinsztein DC, Carmichael J (2003) Huntington's disease: molecular basis of neurodegeneration. Expert Rev Mol Med 5:1–21.
- Rüb U, Brunt ER, Deller T (2008) New insights into the pathoanatomy of spinocerebellar ataxia type 3 (Machado-Joseph disease). Curr Opin Neurol 21:111–116.
- Rüb U, Brunt ER, Gierga K, Schultz C, Paulson H, de Vos RA, Braak H (2003) The nucleus raphe interpositus in spinocerebellar ataxia type 3 (Machado-Joseph disease). *J Chem Neuroanat* 25:115–127.
- 59. Rüb U, Brunt ER, Gierga K, Seidel K, Schultz C, Schöls L et al (2005) Spinocerebellar ataxia type 7 (SCA7): first report of a systematic neuropathological study of the brain of a patient with a very short expanded CAG-repeat. Brain Pathol 15:287–295.
- 60. Rüb U, Brunt ER, de Vos RA, Del Turco D, Del Tredici K, Gierga K *et al* (2004) Degeneration of the central vestibular system in

- spinocerebellar ataxia type 3 (SCA3) patients and its possible clinical significance. *Neuropathol Appl Neurobiol* **30**:402–414.
- Rüb U, Bürk K, Timmann D, den Dunnen W, Seidel K, Brunt E et al (2012) Spinocerebellar ataxia type 1 (SCA1): new pathoanatomical and clinico-pathological insights. Neuropathol Appl Neurobiol 38:665–680.
- Rüb U, Heinsen H, Brunt ER, Landwehrmeyer B, Den Dunnen WF, Gierga K, Deller T (2009) The human premotor oculomotor brainstem system—can it help to understand oculomotor symptoms in Huntington's disease? *Neuropathol Appl Neurobiol* 35:4–15.
- 63. Rüb U, Hoche F, Brunt ER, Heinsen H, Seidel K, Del Turco D et al (2013) Degeneration of the cerebellum in Huntington's Disease (HD): possible relevance for the clinical picture and potential gateway to pathological mechanisms of the disease process. Brain Pathol 23:165–177.
- Rüb U, Jen JC, Braak H, Deller T (2008) Functional neuroanatomy of the human premotor oculomotor brainstem nuclei: insights from postmortem and advanced in vivo imaging studies. *Exp Brain Res* 187:167–180.
- Sapp E, Penney J, Young A, Aronin N, Vonsattel JP, Difiglia M (1999) Axonal transport of N-terminal huntingtin suggests early pathology of corticostriatal projections in Huntington disease.
   J Neuropathol Exp Neurol 58:165–173.
- Schulte J, Littleton JT (2011) The biological function of the Huntingtin protein and its relevance to Huntington's disease pathology. *Curr Trends Neurol* 5:65–78.
- Seibenhener ML, Babu JR, Geetha T, Wong HC, Krishna NR, Wooten MW (2004) Sequestosome 1/p62 is a polyubiquitin chain binding protein involved in ubiquitin proteasome degradation. *Mol Cell Biol* 24:8055–8068.
- 68. Seidel K, Brunt ER, de Vos RA, Dijk F, van der Want HJ, Rüb U, Den Dunnen WF (2009) The p62 antibody reveals various cytoplasmic protein aggregates in spinocerebellar ataxia type 6. Clin Neuropathol 28:344–349.
- Seidel K, Den Dunnen WF, Schultz C, Paulson H, Frank S, de Vos RA et al (2010) Axonal inclusions in spinocerebellar ataxia type 3. Acta Neuropathol 120:449–460.
- Seidel K, Siswanto S, Brunt ER, den Dunnen W, Korf HW, Rüb U (2012) Brain pathology of spinocerebellar ataxias. *Acta Neuropathol* 124:1–21.
- Shaw G, Osborn M, Weber K (1981) An immunofluorescence microscopical study of the neurofilament triplet proteins, vimentin and glial fibrillary acidic protein within the adult rat brain. *Eur J Cell Biol* 26:68–82.

- Shoulson I, Young AB (2011) Milestones in Huntington disease. *Mov Disord* 26:1127–1133.
- Sieradzan KA, Mann DM (2001) The selective vulnerability of nerve cells in Huntington's disease. *Neuropathol Appl Neurobiol* 27:1–21.
- Sieradzan KA, Mechan AO, Jones L, Wanker EE, Nukina N, Mann DM (1999) Huntington's disease intranuclear inclusions contain truncated, ubiquitinated huntingtin protein. *Exp Neurol* 156:92–99.
- Smithson KG, MacVicar BA, Hatton GI (1983) Polyethylene glycol embedding: a technique compatible with immunocytochemistry, enzyme histochemistry, histofluorescence and intracellular staining. J Neurosci Methods 7:27–41.
- The Huntington's disease Collaborative Research Group (1993) A novel gene containing a trinucleotide repeat that is expanded and unstable on Huntington's disease chromosomes. *Cell* 72:971–983.
- Trottier Y, Devys D, Imbert G, Saudou F, An I, Lutz Y et al (1995) Cellular localization of the Huntington's disease protein and discrimination of the normal and mutated form. Nat Genet 10:104–110.
- Trottier Y, Lutz Y, Stevanin G, Imbert G, Devys D, Cancel G et al (1995) Polyglutamine expansion as a pathological epitope in Huntington's disease and four dominant cerebellar ataxias. *Nature* 378:403–406.
- Truant R, Atwal R, Burtnik A (2006) Hypothesis: Huntingtin may function in membrane association and vesicular trafficking. *Biochem Cell Biol* 84:912–917.
- Valera AG, Diaz-Hernandez M, Hernandez F, Ortega Z, Lucas JJ (2005) The ubiquitin-proteasome system in Huntington's disease. Neuroscientist 11:583–594.
- Vonsattel JP (2008) Huntington disease models and human neuropathology: similarities and differences. *Acta Neuropathol* 115:55–69.
- Vonsattel JP, Difiglia M (1998) Huntington disease. J Neuropathol Exp Neurol 57:369–384.
- Vonsattel JP, Myers RH, Stevens TJ, Ferrante RJ, Bird ED, Richardson EP Jr (1985) Neuropathological classification of Huntington's disease. J Neuropathol Exp Neurol 44:559–577.
- Voogd J (2004) Cerebellum and precerebellar nuclei. In: *The Human Nervous System*, 2nd edn. G Paxinos, JK Mai (eds), pp. 321–392.
   Elsevier: San Diego.
- 85. Walker FO (2007a) Huntington's disease. *Semin Neurol* **27**:143–150.
- 86. Walker FO (2007b) Huntington's disease. Lancet 369:218–228.