

Abstract

BACKGROUND: Expression of p16 is frequently evaluated in melanocytic lesions. Expression of p16 in cutaneous histiocytic, fibrohistiocytic, and undifferentiated lesions has not been well characterized.

METHODS: We evaluated p16 expression in a cohort of histiocytic (reticulohistiocytoma, Langerhans cell histiocytosis, xanthogranuloma, Rosai Dorfman disease, xanthoma), fibrohistiocytic (dermatofibroma, epithelioid fibrous histiocytoma, dermatofibrosarcoma protuberans), and undifferentiated (atypical fibroxanthoma, pleomorphic undifferentiated sarcoma) lesions. A group of melanocytic lesions (Spitz nevus, ordinary nevus, spitzoid melanoma, non-spitzoid melanoma) were also evaluated as reference. Each case was scored by the proportion of p16-positive cells and by staining intensity.

RESULTS: Immunoreactivity for p16 was found in almost all histiocytic (28/30, 93%) and fibrohistiocytic (22/24, 92%) lesions. About half of the undifferentiated lesions also exhibited p16 staining (9/17, 53%). Most of the melanocytic cases examined in this study expressed p16. A wide range of staining intensity and proportion of p16-positive cells was observed in most groups.

CONCLUSION: Expression of p16 is common, albeit variable in proportion and intensity, amongst a wide variety of cutaneous histiocytic, fibrohistiocytic, and undifferentiated lesions.

This is the author manuscript accepted for publication and has undergone full peer review but has not been through the copyediting, typesetting, pagination and proofreading process, which may lead to differences between this version and the Version of Record. Please cite this article as doi: [10.1111/cup.12730](https://doi.org/10.1111/cup.12730)

Further studies are required to determine if p16 expression is useful in distinguishing benign from malignant neoplasms of these types.

Introduction

The p16 protein is one of the two major products of the cyclin-dependent kinase inhibitor 2A (*CDKN2A*) gene located on chromosome 9p21(1, 2). As a tumor suppressor, p16 halts tumorigenesis by inhibiting the cyclin D-cyclin dependent kinase 4 (CDK4) complex, which normally phosphorylates the retinoblastoma (Rb) protein and promotes transition from G1 to S phase(3). Interestingly, cells harboring oncogenic mutations often respond in a compensatory manner by activating expression of p16 to halt excessive proliferation in a phenomenon known as oncogene-induced senescence. This has been shown to occur in melanocytic nevi with BRAF mutations, neurofibromas from neurofibromatosis type I patients, and many other benign and premalignant lesions. To this end, increased expression of p16 generally correlates with clinically indolent behavior, earlier tumor stage, and better prognosis(4, 5).

In melanocytes, p16 is essential for triggering cellular senescence and is expressed in benign melanocytic nevi including Spitz nevi(6, 7), whereas decreased or absent p16 expression is frequently observed in melanoma(8-15). Differential expression of p16 in Spitz nevi and spitzoid melanomas has led to the use of this marker to aid in the distinction of the two(16, 17); however, this must be evaluated in conjunction with clinical and histomorphologic features as loss of p16

has been reported in exceptional Spitz nevi, and many cases of melanoma may retain p16 expression(18).

Expression of p16 has also been reported in the vast majority of Langerhans cell histiocytosis (LCH) cases involving skin and/or visceral organs(19, 20). Chilosi et al concluded that oncogene-induced senescence, as evidenced by high p16 expression, distinguishes indolent from aggressive forms of LCH(21). Literature regarding p16 expression in other forms of cutaneous histiocytoses is sparse. Similarly, little is known about p16 expression in fibrohistiocytic and undifferentiated lesions of the skin.

Index Case

We encountered a case of a 24 year-old female with a history of melanoma who presented with a 3 mm pink papule with surrounding tan patch on her buttock. Histologic examination showed a dome-shaped papule composed of large epithelioid to polygonal cells in the superficial dermis with mild fibrosis, increased blood vessels, and scattered lymphocytes. The lesional cells contain abundant densely eosinophilic cytoplasm and mildly pleomorphic nuclei without nuclear grooves. Immunohistochemistry revealed these cells to be positive for S100, p16 and CD68, and negative for Melan-A and tyrosinase (Figure 1). SOX10, CD1a and HMB45 immunostains were also performed, however the lesional cells were no longer present on these deeper sections. The histologic differential diagnosis rested between an angiomatoid Spitz nevus with nonspecific

CD68 positivity and a reticulohistiocytoma with S100 and p16 staining. Langerhans cell histiocytosis was considered less likely in the absence of characteristic nuclear features.

In working up this case, we performed a literature search and found little data on p16 expression in histiocytic cutaneous lesions. This case prompted us to better characterize p16 expression in a spectrum of non-melanocytic cutaneous lesions of histiocytic, fibrohistiocytic, and undifferentiated lineage.

Materials and Methods

This study is approved by the Institutional Review Board at our institution. Tissue microarrays were previously constructed from 1 mm cores of formalin-fixed, paraffin-embedded tissue obtained from cutaneous histiocytic, fibrohistiocytic, and undifferentiated lesions including reticulohistiocytoma, LCH, xanthogranuloma, Rosai Dorfman disease, xanthoma, dermatofibroma, epithelioid fibrous histiocytoma, dermatofibrosarcoma protuberans (DFSP), pleomorphic undifferentiated sarcoma, and atypical fibroxanthoma (AFX). Melanocytic lesions including Spitz nevus, ordinary nevus, spitzoid melanoma, and non-spitzoid melanoma, as well as additional cases of reticulohistiocytoma, LCH, xanthogranuloma, Rosai Dorfman disease, and xanthoma were obtained from the pathology archive. Sections of 4- μ m thickness were deparaffinized and heat-induced epitope retrieval was performed on the Ventana Benchmark Ultra immunostainer using a proprietary Tris-EDTA buffer pH from Ventana Medical Systems (CC1, Cell Conditioning solution). After blocking endogenous peroxidase activity, the slides

were incubated for 16 min at 37°C with a mouse monoclonal p16 antibody (E6H4, predilute; Ventana Medical Systems, Tucson, AZ) and subsequently detected by using the Ultraview DAB detection system (Ventana medical Systems).

All cases were evaluated by three of the authors (E.H.S., D.R.F., and M.P.C.) and consensus was achieved. Each lesion was scored by the proportion of p16-positive lesional cells (“proportion score”: 0=0%; 1=1-25%; 2=26-75%; 3=76-100%) and staining intensity (“intensity score”: 0=negative, 1=mild, 2=moderate, 3=strong). Mean proportion score and intensity score were then calculated for each entity. The cellular compartments demonstrating p16 staining (cytoplasmic, nuclear, or both) were also documented for each case.

Results

The final cohort consisted of 30 cases of histiocytic, 24 cases of fibrohistiocytic, and 17 cases of undifferentiated lesions. Twenty cases of melanocytic lesions were also evaluated. The mean p16 staining scores for all entities are summarized in Table 1. The majority of histiocytic lesions (28/30; 93%) showed p16 positivity, with the greatest degree of staining observed in reticulohistiocytoma (mean proportion score/mean intensity score of 2.4/2.5), followed by LCH (2.0/2.2), xanthogranuloma (2.0/2.1), Rosai Dorfman disease (2.0/1.6), and xanthoma (1.0/1.0). Expression of p16 was also common in fibrohistiocytic lesions (22/24; 92%) but with generally lower mean proportion and intensity scores (dermatofibroma, 1.8/1.9; epithelioid fibrous histiocytoma, 1.6/2.0; DFSP, 1.0/0.8). Undifferentiated lesions exhibited the least frequent

staining of all groups (9/17; 53%), with low mean proportion and intensity scores observed in both pleomorphic undifferentiated sarcoma (1.3/1.3) and AFX (0.7/0.4). Of note, each examined entity displayed a wide range of proportion scores and intensity scores. For reference, p16 was expressed in most of the melanocytic cases (18/20; 90%) including Spitz nevus (3.0/3.0), ordinary nevus (2.5/3.0), spitzoid melanoma (2.6/3.0), and non-spitzoid melanoma (1.4/1.4). All positive cases displayed either a diffuse or “checkerboard/mosaic” staining pattern as commonly described in melanocytic lesions. Representative cases of each entity are shown in Figure 2.

No specific trend was identified with respect to the staining cellular compartments. The majority of p16-positive cases showed both nuclear and cytoplasmic staining (70/77; 91%). The remaining cases including AFX (2/77; 3%), pleomorphic undifferentiated sarcoma (2/77; 3%), DFSP (1/77; 1%), xanthogranuloma (1/77; 1%), and non-spitzoid melanoma (1/77; 1%) showed p16 localization to the cytoplasmic compartment exclusively. All of these cases with cytoplasm-only staining had proportion and intensity scores of 1 and 1, respectively.

Discussion

The p16 immunostain has gained widespread use in the evaluation of melanocytic lesions owing to its differential expression in benign nevi and melanomas as demonstrated in various previous studies (9, 16, 17, 22). Our small reference set of melanocytic lesions supports these previous observations, in which p16 was consistently positive in ordinary and Spitz nevi but variably diminished in melanomas. Our study also demonstrates a high prevalence of p16 expression in a

cohort of histiocytic, fibrohistiocytic, and undifferentiated proliferations of the skin. These observations reinforce that p16 immunoreactivity should not be regarded as evidence of melanocytic differentiation, especially when faced with a differential diagnosis that includes histiocytic, fibrohistiocytic, or undifferentiated proliferations.

As illustrated in our index case and in a previous report(23), reticulohistiocytoma readily enters the histomorphologic differential diagnosis of Spitz nevus as both entities frequently form a dermal papule consisting of epithelioid cells with abundant eosinophilic cytoplasm. To add to this diagnostic challenge, S100 staining has been reported in a subset of reticulohistiocytoma cases (24, 25). Other melanocytic markers such as Melan-A, HMB45, SOX10, and/or tyrosinase are therefore required to distinguish these lesions in challenging cases. In our index case, unfortunately, additional stains including SOX10, CD1a, and HMB45 were inconclusive as the lesional cells were no longer present on deeper sections. Although reticulohistiocytoma was slightly favored based on the negative staining for Melan-A and tyrosinase, the final diagnosis remained uncertain as the additional stains were non-contributory. Our study has proven p16 unhelpful in the differential diagnosis of reticulohistiocytoma and Spitz nevus due to its frequent expression in both. Nevertheless, based on the known function of p16 as a tumor suppressor, its retention perhaps at least provides indirect support to our morphologic impression of a benign lesion.

Concordant with previous reports(19-21), p16 was found to be frequently expressed in LCH, and the staining was rather diffuse and intense in our cases. As LCH may sometimes simulate an

atypical melanocytic lesion given its epithelioid cell morphology and S100 immunoreactivity, additional melanocytic markers and CD1a may be needed to distinguish the two. **Given the common finding of p16 expression in both LCH and melanocytic lesions, p16 has no discriminatory role in this differential diagnosis.** Interestingly, both LCH and melanocytic nevi share the frequent occurrence of BRAF mutation(26, 27). In melanocytic nevi it has been shown that the initial growth phase triggered by oncogenic BRAF mutation is typically followed by a near-complete arrest of proliferative activity in conjunction with upregulation of p16 expression(28). On the other hand, loss of p16 expression is expected to release this senescence barrier and allow for malignant progression. Such p16-dependent oncogene-induced senescence is similarly hypothesized in LCH, in which p16-positive cases have been associated with a more indolent course compared to the p16-negative cases(21).

Frequent p16 expression was also found in other non-Langerhans cell histiocytoses including xanthogranuloma and Rosai Dorfman disease. As the histiocytic nature of these lesions is usually readily discerned on routine histomorphologic examination, p16 is seldom used in the diagnostic workup. Of all histiocytoses examined in this study, xanthoma showed the lowest degree of p16 expression which is likely a reflection of its depositional as opposed to proliferative nature.

Occasionally, a spindle cell melanocytic proliferation may mimic a fibrohistiocytic lesion and vice versa. This typically occurs when the proliferation is associated with a sclerotic or desmoplastic stroma, as seen in sclerosing nevus and desmoplastic melanoma. Although

sclerosing nevi and desmoplastic melanomas were not evaluated in our cohort, previous studies have demonstrated p16 expression in virtually all desmoplastic Spitz nevi and in up to 72% of desmoplastic melanomas(22, 29). Given the similarly common expression of p16 in both dermatofibroma and DFSP in our study, p16 should not be used to discriminate these entities from desmoplastic melanocytic lesions. Between dermatofibroma and DFSP, we noted a trend towards lower p16 expression in the latter. This is in keeping with our understanding of the effect of p16 loss in promoting malignant transformation. In fact, loss of p16 was noted in over 20% of DFSP in one study and may have heralded fibrosarcomatous progression in one lesion(30).

Of all entities examined in our study, AFX was found to have the lowest degree of p16 expression, both in terms of staining intensity and proportion of cells staining. Pleomorphic undifferentiated sarcoma—another undifferentiated lesion characterized by additional adverse histomorphologic features (e.g., deep invasion, lymphovascular invasion, perineural invasion, and necrosis) and a higher risk of recurrence compared to AFX(31)—appeared to show a greater degree of p16 expression. While these results may seem counterintuitive and could be a reflection of our small sample size, they remain in concordance with the findings of Knosel et al where 70% of pleomorphic undifferentiated sarcomas retained p16 expression, and this expression did not correlate with survival(32). The authors hypothesized that undifferentiated tumors harbored complex karyotypes and deranged cellular signaling pathways upon which cellular senescence via p16 expression was unable to exert its effect. Diagnostically, the

potential role of p16 in discriminating melanoma and these undifferentiated lesions remains elusive. Future studies examining sarcomatoid or spindle cell melanoma may be helpful in better defining the utility of p16 in this setting.

As p16 is expressed in both the cytoplasmic and nuclear compartments(33), it is not surprising that most of the lesions in our cohort displayed mixed compartmental staining. Only rare cases of AFX, pleomorphic undifferentiated sarcoma, xanthogranuloma, DFSP, and non-spitzoid melanoma displayed cytoplasmic staining in the absence of nuclear staining. Cytoplasmic staining alone is considered by some to be non-specific, as it has been shown in formalin-fixed paraffin-embedded pellets of cell lines with negative p16 status(34). It is therefore possible that cytoplasmic p16 staining alone equates to no expression. In fact, all cases in our cohort with cytoplasm-only staining had proportion and intensity scores of 1 and 1, respectively, further supporting the notion that such staining is non-specific. Although there has been some discussion of variances in the pattern of compartmental expression of p16 amongst melanocytic lesions, we did not observe any specific trend in our cases.

Our study is limited by the small sample size, which precludes comparative analysis of p16 expression between entities. However, to our knowledge, this is the first comprehensive survey of p16 expression in cutaneous histiocytic, fibrohistiocytic, and undifferentiated lesions. **By showing the rather ubiquitous p16 expression across a variety of benign and malignant non-melanocytic lesions, our study reinforces that p16 has virtually no role in confirming melanocytic differentiation; other melanocytic markers such as S100, Melan-A, HMB45, MiTF,**

SOX10, and tyrosinase should be utilized for this purpose. Further studies including a larger cohort of cases, including malignant histiocytoses such as Langerhans cell sarcoma and histiocytic sarcoma, are required to determine if p16 expression is useful in distinguishing benign from malignant neoplasms of these types.

Author Manuscript

References

1. Nobori T, Miura K, Wu DJ, Lois A, Takabayashi K, Carson DA. Deletions of the cyclin-dependent kinase-4 inhibitor gene in multiple human cancers. *Nature* 1994; 368: 753.
2. Online Mendelian Inheritance in Man, OMIM: Johns Hopkins University, Baltimore, MD; January 7, 2016. Available from: World Wide Web URL: <http://omim.org/>.
3. Liggett WH, Jr., Sidransky D. Role of the p16 tumor suppressor gene in cancer. *J Clin Oncol* 1998; 16: 1197.
4. Collado M, Blasco MA, Serrano M. Cellular senescence in cancer and aging. *Cell* 2007; 130: 223.
5. Courtois-Cox S, Jones SL, Cichowski K. Many roads lead to oncogene-induced senescence. *Oncogene* 2008; 27: 2801.
6. Maldonado JL, Timmerman L, Fridlyand J, Bastian BC. Mechanisms of cell-cycle arrest in Spitz nevi with constitutive activation of the MAP-kinase pathway. *Am J Pathol* 2004; 164: 1783.
7. Sparrow LE, Eldon MJ, English DR, Heenan PJ. p16 and p21WAF1 protein expression in melanocytic tumors by immunohistochemistry. *Am J Dermatopathol* 1998; 20: 255.
8. Reed JA, Loganzo F, Jr., Shea CR, et al. Loss of expression of the p16/cyclin-dependent kinase inhibitor 2 tumor suppressor gene in melanocytic lesions correlates with invasive stage of tumor progression. *Cancer Res* 1995; 55: 2713.

9. Funk JO, Schiller PI, Barrett MT, Wong DJ, Kind P, Sander CA. p16INK4a expression is frequently decreased and associated with 9p21 loss of heterozygosity in sporadic melanoma. *J of Cutan Pathol* 1998; 25: 291.
10. Richmond-Sinclair NM, Lee E, Cummings MC, et al. Histologic and epidemiologic correlates of P-MAPK, Brn-2, pRb, p53, and p16 immunostaining in cutaneous melanomas. *Melanoma Res* 2008; 18: 336.
11. Hussussian CJ, Struewing JP, Goldstein AM, et al. Germline p16 mutations in familial melanoma. *Nat Genet* 1994; 8: 15.
12. Goldstein AM. Familial melanoma, pancreatic cancer and germline CDKN2A mutations. *Hum Mutat* 2004; 23: 630.
13. Kannengiesser C, Brookes S, del Arroyo AG, et al. Functional, structural, and genetic evaluation of 20 CDKN2A germ line mutations identified in melanoma-prone families or patients. *Hum Mutat* 2009; 30: 564.
14. Della Torre G, Pasini B, Frigerio S, et al. CDKN2A and CDK4 mutation analysis in Italian melanoma-prone families: functional characterization of a novel CDKN2A germ line mutation. *Br J Cancer* 2001; 85 :836.
15. FitzGerald MG, Harkin DP, Silva-Arrieta S, et al. Prevalence of germ-line mutations in p16, p19ARF, and CDK4 in familial melanoma: analysis of a clinic-based population. *Proc Natl Acad Sci U S A* 1996; 93: 8541.

16. George E, Polissar NL, Wick M. Immunohistochemical evaluation of p16INK4A, E-cadherin, and cyclin D1 expression in melanoma and Spitz tumors. *Am J Clin Pathol* 2010; 133: 370.
17. Al Dhaybi R, Agoumi M, Gagne I, McCuaig C, Powell J, Kokta V. p16 expression: a marker of differentiation between childhood malignant melanomas and Spitz nevi. *J Am Acad Dermatol* 2011; 65: 357.
18. Mason A, Wititsuwannakul J, Klump VR, Lott J, Lazova R. Expression of p16 alone does not differentiate between Spitz nevi and Spitzoid melanoma. *J Cutan Pathol* 2012; 39: 1062.
19. Schouten B, Egeler RM, Leenen PJ, Taminiou AH, van den Broek LJ, Hogendoorn PC. Expression of cell cycle-related gene products in Langerhans cell histiocytosis. *J Pediatr Hematol Oncol* 2002; 24: 727.
20. Kim SY, Kim HJ, Kim HJ, et al. Role of p16 in the pathogenesis of Langerhans cell histiocytosis. *Korean J Hematol* 2010; 45: 247.
21. Chilosi M, Facchetti F, Calio A, et al. Oncogene-induced senescence distinguishes indolent from aggressive forms of pulmonary and non-pulmonary Langerhans cell histiocytosis. *Leuk Lymphoma* 2014; 55: 2620.
22. Hilliard NJ, Krahl D, Sellheyer K. p16 expression differentiates between desmoplastic Spitz nevus and desmoplastic melanoma. *J Cutan Pathol* 2009; 36: 753.
23. Kato N, Ueno H. Intradermal Spitz nevus differentiated from reticulohistiocytic granuloma by immunoreactivity to S-100 protein. *J Dermatol* 1990; 17: 569.

24. Miettinen M, Fetsch JF. Reticulohistiocytoma (solitary epithelioid histiocytoma): a clinicopathologic and immunohistochemical study of 44 cases. *Am J Surg Pathol* 2006; 30: 521.
25. Cohen PR, Lee RA. Adult-onset reticulohistiocytoma presenting as a solitary asymptomatic red knee nodule: report and review of clinical presentations and immunohistochemistry staining features of reticulohistiocytosis. *Dermatol Online J.* 2014; 20.
26. Badalian-Very G, Vergilio JA, Degar BA, et al. Recurrent BRAF mutations in Langerhans cell histiocytosis. *Blood* 2010; 116: 1919.
27. Pollock PM, Harper UL, Hansen KS, et al. High frequency of BRAF mutations in nevi. *Nat Genet* 2003; 33: 19.
28. Michaloglou C, Vredeveld LC, Soengas MS, et al. BRAF^{V600E}-associated senescence-like cell cycle arrest of human naevi. *Nature* 2005; 436: 720.
29. Blokhin E, Pulitzer M, Busam KJ. Immunohistochemical expression of p16 in desmoplastic melanoma. *J Cutan Pathol* 2013; 40: 796.
30. Eilers G, Czaplinski JT, Mayeda M, et al. CDKN2A/p16 Loss Implicates CDK4 as a Therapeutic Target in Imatinib-Resistant Dermatofibrosarcoma Protuberans. *Mol Cancer Ther* 2015; 14: 1346.
31. Miller K, Goodlad JR, Brenn T. Pleomorphic dermal sarcoma: adverse histologic features predict aggressive behavior and allow distinction from atypical fibroxanthoma. *Am J Surg Pathol* 2012; 36: 1317.

32. Knosel T, Altendorf-Hofmann A, Lindner L, et al. Loss of p16(INK4a) is associated with reduced patient survival in soft tissue tumours, and indicates a senescence barrier. *J Clin Pathol* 2014; 67: 592.
33. Reynisdottir I, Massague J. The subcellular locations of p15(Ink4b) and p27(Kip1) coordinate their inhibitory interactions with cdk4 and cdk2. *Genes Dev* 1997; 11: 492.
34. Geradts J, Kratzke RA, Niehans GA, Lincoln CE. Immunohistochemical detection of the cyclin-dependent kinase inhibitor 2/multiple tumor suppressor gene 1 (CDKN2/MTS1) product p16INK4A in archival human solid tumors: correlation with retinoblastoma protein expression. *Cancer Res* 1995; 55: 6006.

Tables

Table 1. Expression of p16 in cutaneous histiocytic, fibrohistiocytic, undifferentiated and melanocytic lesions

Lesion	Number (%) of cases with p16 staining	Mean proportion score* (range)	Mean intensity score** (range)
HISTIOCYTIC (N=30)			
Reticulohistiocytoma (n=9)	9 (100)	2.4 (1-3)	2.5 (1-3)
Xanthogranuloma (n=7)	7 (100)	2.0 (1-3)	2.1 (1-3)

Rosai Dorfman disease (n=5)	5 (100)	2.0 (1-3)	1.6 (1-2)
Langerhans cell histiocytosis (n=6)	5 (83)	2.0 (0-3)	2.2 (0-3)
Xanthoma (n=3)	2 (66)	1.0 (0-2)	1.0 (0-2)
FIBROHISTIOCYTIC (N=24)			
Dermatofibroma (n=12)	11 (92)	1.8 (0-3)	1.9 (0-3)
Epithelioid fibrous histiocytoma (n=7)	7 (100)	1.6 (1-3)	2.0 (1-3)
Dermatofibrosarcoma protuberans (n=5)	4 (80)	1.0 (0-2)	0.8 (0-2)
UNDIFFERENTIATED (N=17)			
Pleomorphic undifferentiated sarcoma (n=8)	5 (63)	1.3 (0-3)	1.3 (0-3)
Atypical fibroxanthoma (n=9)	5 (56)	0.7 (0-3)	0.4 (0-1)
MELANOCYTIC (N=20)			
Spitz nevus (n=6)	6 (100)	3.0 (3)	3.0 (3)
Ordinary nevus (n=4)	4 (100)	2.5 (2-3)	3.0 (3)
Spitzoid melanoma (n=5)	5 (100)	2.6 (1-3)	3.0 (3)
Non-spitzoid melanoma (n=5)	3 (60)	1.4 (0-3)	1.4 (0-3)

*Proportion score: 0=0%, 1=1-25%, 2=26-75%, 3=76-100% positive cells.

**Intensity score: 0=negative, 1=mild, 2=moderate, 3=strong.

Figures

Figure 1. Index case. A) The lesion is a dome-shaped papule composed of a dermal cellular infiltrate. The overlying epidermis is acanthotic and hyperkeratotic suggestive of irritation [H&E, ×40]. B) High magnification reveals scattered epithelioid to polygonal cells with abundant eosinophilic cytoplasm and ovoid nuclei. The background stroma shows an increase in small blood vessels and scattered lymphocytes [H&E, ×400]. The epithelioid cells stain positive for C) CD68, D) S100, and E) p16 immunostains [×400]. F) These cells are negative for Melan-A [×400].

Figure 2. Expression of p16 in histiocytic, fibrohistiocytic, undifferentiated, and melanocytic lesions. A) Reticulohistiocytoma. B) Langerhans cell histiocytosis. C) Xanthogranuloma. D) Rosai Dorfman disease. E) Xanthoma. F) Dermatofibroma. G) Epithelioid fibrous histiocytoma. H) Dermatofibrosarcoma protuberans. I) Atypical fibroxanthoma. J) Pleomorphic undifferentiated sarcoma. K) Ordinary nevus. L) Spitz nevus. M) Spitzoid melanoma. N) Non-spitzoid melanoma. [p16 immunostain, ×400]



May P. Chan, M.D.
Assistant Professor of Pathology and
Dermatology

University of Michigan Health System
Department of Pathology
Medical Science 1 Bldg. M3261
1301 Catherine Road
Ann Arbor, MI 48109-0602

T: (734) 764-4460

F: (734) 764-4690

mpchan@med.umich.edu

January 19, 2016

Dear Dr. McCalmont,

Please find attached our manuscript entitled “Immunohistochemical evaluation of p16 expression in cutaneous histiocytic, fibrohistiocytic and undifferentiated lesions.” Our study has demonstrated p16 expression in a wide variety of cutaneous histiocytic, fibrohistiocytic, and undifferentiated lesions. Our findings convey that pathologists should not regard p16 immunoreactivity alone as evidence of melanocytic differentiation. All contributing authors have no conflicts of interest.

We thank you for considering our work for publication in the Journal of Cutaneous Pathology. In case of questions please do not hesitate to contact me.

Sincerely,

May P. Chan, MD

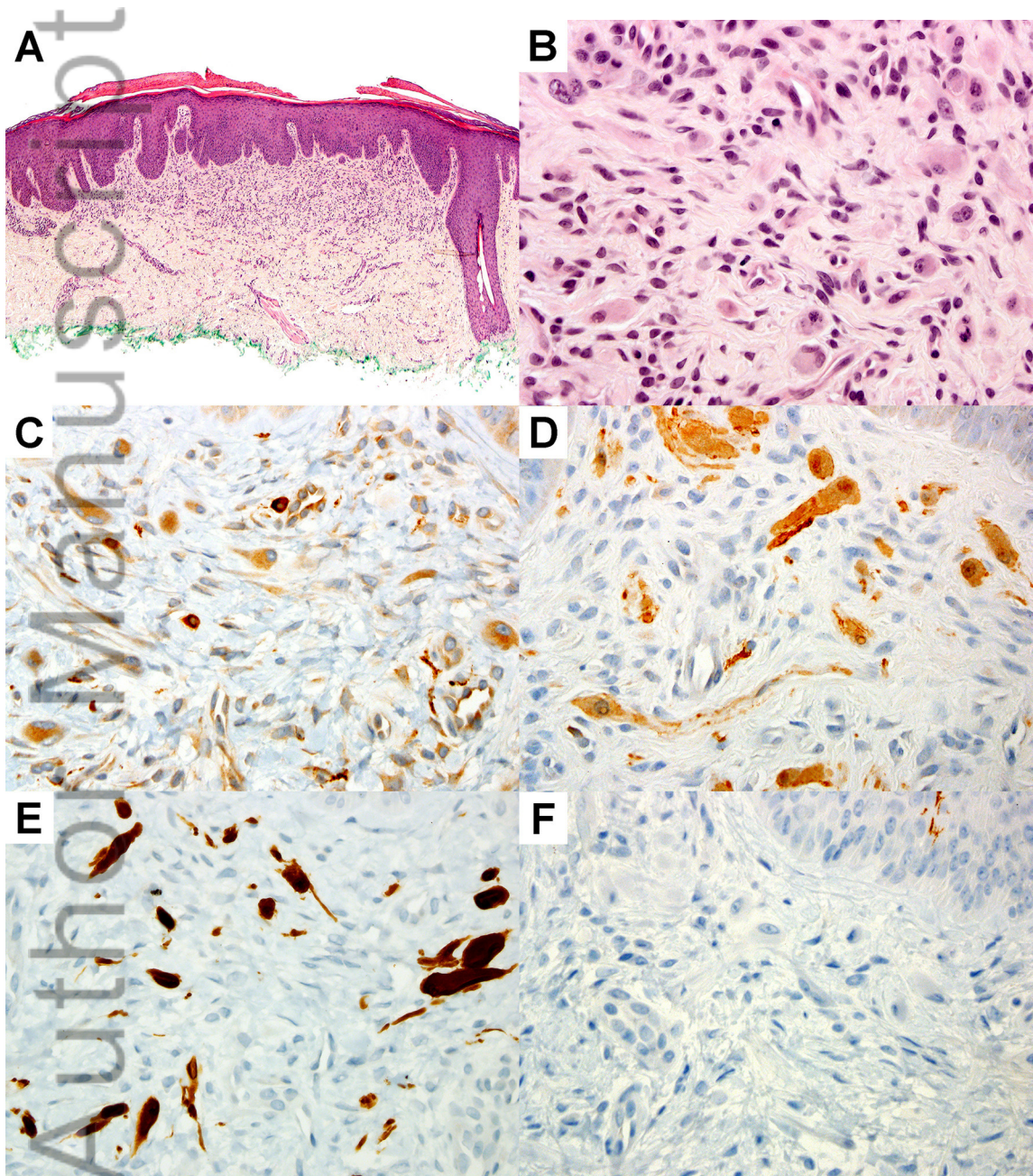

Fig1(comp).jpg

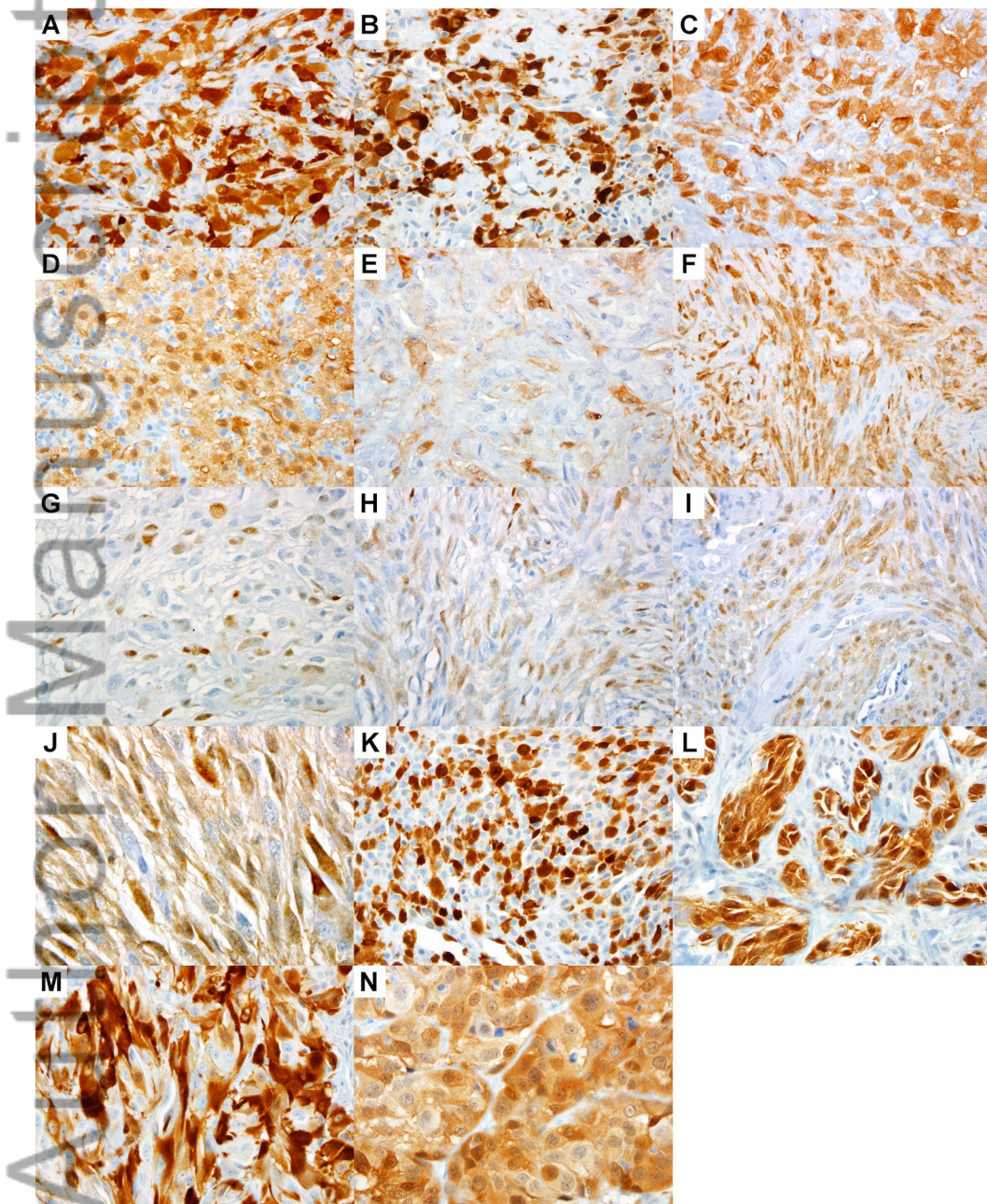

Fig2(comp).jpg

Immunohistochemical evaluation of p16 expression in cutaneous histiocytic, fibrohistiocytic, and undifferentiated lesions

Emily H. Smith, MD¹, Lori Lowe, MD^{1,2}, Paul W. Harms, MD, PhD,^{1,2} Douglas R. Fullen, MD^{1,2}, May P. Chan, MD^{1,2}

¹Department of Dermatology, University of Michigan, Ann Arbor, MI

²Department of Pathology, University of Michigan, Ann Arbor, MI

Corresponding Author: May P. Chan, MD

1301 Catherine Street

Medical Science I, M3261

Ann Arbor, MI 48109

mpchan@med.umich.edu

Phone: 734-764-4460

Fax: 734-764-4690

Word Count: 2111

Key Words: p16 protein; Immunohistochemistry; Melanocytic lesions; Histiocytosis, Non-Langerhans-Cell

Acknowledgements:

The authors would like to thank Tina Fields for her help with immunohistochemistry.