Kids, Colds and Complement: Paroxysmal Cold Hemoglobinuria

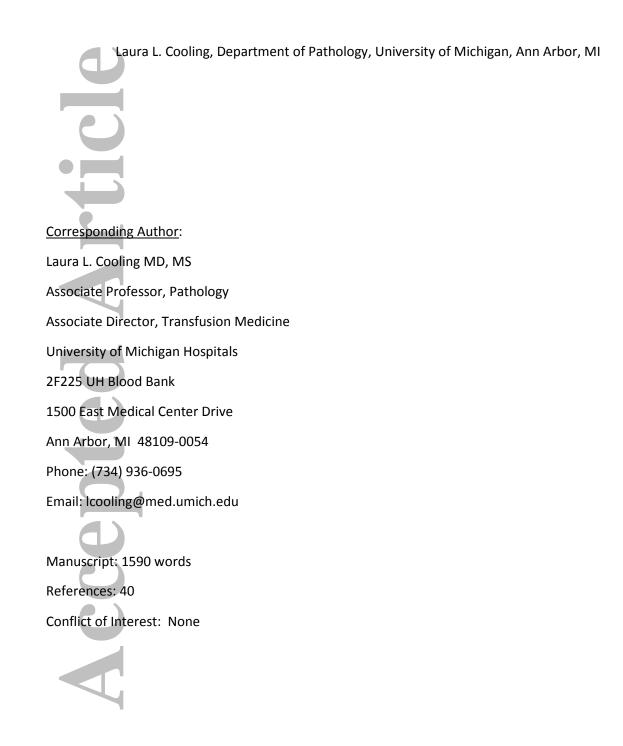

This is the author manuscript accepted for publication and has undergone full peer review but has not been through the copyediting, typesetting, pagination and proofreading process, which may lead to differences between this version and the Version record. Please cite this article as doi:10.1111/trf.14128.

Paroxysmal cold hemoglolinuria (PCH) is a relatively rare autoimmune hemolytic anemia (AIHA).^{1,2} It is characterized by a weak affinity, 'biphasic' autoantibody that only binds red cells at low temperatures with recruitment and binding of early complement components. Although the antibody dissociates at higher temperatures, complement remains bound with complement activation and hemolysis. It has been proposed that the repetitive association/dissociation of antibody during normal circulation is a key element in the pathophysiology of the disease.³

Historically, PCH was a chronic condition associated with advanced syphilis. The first published case of PCH is generally attributed to Dr. Dressler in 1854, who described intermittent hemoglobinuria in a 10-year old child with congenital syphilis.⁴ Over the next 50 years, several more cases of intermittent hemoglobinuria in syphilitic patients were documented, with episodes often precipitated by cold exposure. This observation led to two clinical tests --the Rosenbach test and the Ehrlich test.⁴ In the Rosenbach test, an attack was precipitated by submerging the patient's feet in cold water for 10 minutes and close observation for the development of hemoglobinuria. In the Ehrlich test, a ligature was placed around one finger and the patient's hand was immersed in ice water. The presence of hemoglobinemia in the ligated finger was considered a positive test.

These two clinical tests informed the development of the Donath-Landsteiner (DL) test (1904), which remains the definitive test for PCH even today. In their assay, Donath and Landsteiner attempted to recapitulate the disease in vitro, by first incubating patient serum and red cells at 4C, followed by warming at 37C. Their findings clarified that PCH was caused by "a circulating hemolysin present in plasma, that the hemolysin was only able to bind red cells at low temperatures and that complement (alexin) was necessary for hemolysis or the 'second phase' of the disease".⁴ Using the DL-test, and the newly developed Wasserman assay for syphilis (1906), Landsteiner and others were able to confirm the strong correlation between PCH and syphilis during the early 20th century. It is interesting to note that multiple authors observed that children appeared to be particularly susceptible and often presented

with more severe hemolysis than their adult counterparts.⁴ Another clinical observation made by an early investigator was a paroxysmal enlargement of the spleen and sometimes the liver following a PCH attack, consistent with an element of extravascular hemolysis.⁴

As public health measures and antibiotics eliminated advanced syphilis, it became clear that PCH could occur in other conditions. By the 1950s, PCH was categorized as 1) chronic syphilitic, 2) chronic non-syphilitic and 3) acute, transient non-syphilitic.¹ In 1963, Phillip Levine provided the first evidence that the antibody in PCH was directed against an antigen of the P-blood group system after testing six PCH samples against P₁, P₂ and p RBC.⁵ This specificity was refined by Worlledge and Rousso in 1965, who identified an anti-P IgG after testing against P-positive and P^k red cells.⁶ Following the identification of the glycosphingolipid (GSL) globoside as the P-antigen, Marcus and colleagues used purified globoside and Forssmann antigen to inhibit antibody-mediated hemolysis.⁷ A more recent paper demonstrated direct binding of PCH-serum to purified globoside and red cell neutral GSLs by thin layer chromatography.⁸ Although anti-P IgG is the most common antibody encountered in PCH, there are PCH cases with biphasic IgM and IgA antibodies.⁹⁻¹² and other carbohydrate specificities (I, i, HI, Pr).^{1,11-15}

Today, PCH is predominantly a pediatric disease, accounting for 6-30% of all pediatric AIHAs.^{3,16} It is almost always a post-infectious complication following an upper respiratory tract infection (URI, >70% cases) or gastrointestinal illness: other causes include vaccination, autoimmune disorders and hematopoietic malignancies.¹⁻³ Pediatric PCH patients tend to be quite young (median age, 5 years) and male with a history of infection 1-3 weeks prior to presentation.¹⁻³ Hemolysis isoften sudden and severe, with hemoglobin values often falling below 6 gm/dL.^{1-3,17-19} Diagnostic findings are a C3+ DAT, the absence of warm autoantibodies and a detectable biphasic DL- hemolysin early in the disease.^{2,3} On occasion, PCH can present with a negative DAT and positive DL-test.^{16,17} Despite recent infection, PCH is not associated with an increase in cold agglutinin titers.³ Peripheral blood findings include spherocytosis and autoagglutination/rouleaux in 50% and 17-25% of cases, respectively.^{1,9,17} Red cell-neutrophil

rosettes and erythrophagocytosis by neutrophils, which are usually cited as pathognomonic findings for PCH,² are encountered infrequently (9%).¹

In this issue of TRANSFUSION, Prince et al describe a textbook-perfect case of PCH, and its workup, in a young male pediatric patient.¹⁹ Unlike most cases of pediatric PCH, this patient had two documented episodes of PCH almost 2 years apart. In both episodes, the patient had a prior URI, followed by hemolysis a few weeks later. While many laboratories (including my own) confine DL-testing to P-positive red cells,^{9,18} the authors performed the DL-test with a 5 cell panel that included I-negative and P-negative (p) red cells. In both episodes, they were able to demonstrate an autoanti-P. During both admissions, the patient developed significant anemia with hemoglobin levels below 5 gm/dL; however, his second episode of PCH was unusually severe with high output cardiac failure, resistance to early oral steroid treatment and circulating red cell-neutrophil rosettes and neutrophil erythrophagocytosis. He did recover but required aggressive RBC transfusion support (27 mL/kg in 24 hours), IV steroids, and IVIG, followed by oral steroids for many weeks. It is interesting to speculate whether his autoanti-P titer might have been higher upon re-stimulation.

It should also be noted that both PCH episodes were accompanied by reticulocytopenia during the first 2-4 days.¹⁹ Severe anemia with a low or normal reticulocyte count has been documented in many PCH cases.^{1,9,17-19} In one study, a third of children (8/25) under 6 years of age had low or normal reticulocyte counts despite a mean hemoglobin of 6.3 gm/dL (range, 4-9 gm/dL).¹ This incidence of reticulocytopenia was twice the apparent rate in adult patients (1/7, 14%). In adult AIHA, a poor reticulocyte response is considered a bad prognostic sign, with mortality rates as high as 80% in older studies.^{20,21} This level of clinical severity is not observed in pediatric patients with PCH, who typically experience a complete recovery within 1-4 weeks.^{1,2} The relative reticulocytopenia observed in early PCH likely reflects the suddenness and severity of hemolysis, with depletion of the available reticulocyte pool in the marrow.²¹ In addition, reticulocytes may be a target for autoantibodies in PCH¹⁹: globoside,

Ii, and Pr antigens are present on reticulocytes.²²⁻²⁴ Erythrophagocytosis is not a major contributor to anemia or reticulocytopenia, with only one known case of marrow hemophagocytosis attributed to

PCH.²⁵

One puzzle in PCH is the prevalence of anti-P in the disease. Proposed theories for the origin of autoanti-P have included viral modification of the red cell membrane with production of cross-reactive antibodies and/or altered immune regulation.¹⁸ Many viruses and bacterial toxins bind glycoconjugates that are expressed on RBCs, including influenza, parainfluenza, HIV, parvovirus B19 and some strains of adenovirus.^{26,27} At least one study has reported structural alterations of the red cell membrane following influenza binding to glycophorin and sialylated glycolipids.²⁸ Somewhat surprisingly, PCH is rarely, if ever, associated with parvovirus B19--a common febrile illness in children. A non-enveloped erythrovirus, parvovirus B19 recognizes RBC, erythroblasts and other tissues via initial binding to globoside.²⁶

A third hypothesis by which viral infection might induce an autoanti-P is stimulation of cross-reactive antibodies against the virus lipid envelope and/or viral glycoproteins.⁷ Upon review, most of the viral infections associated with PCH are enveloped viruses belonging to the orthomyxovirus (influenza), paramyxovirus (mumps, measles, respiratory synctial virus, parainfluenza), and herpes families (chicken pox, Epstein Barr, cytomegalovirus).^{1,2,19} These viruses infect tissues of the respiratory tract, which are rich in globo-family GSLs including globoside.²⁹ Furthermore, many enveloped viruses require lipid rafts—membrane microdomains enriched in cholesterol and GSLs – for viral entry, assembly and budding.³⁰⁻³² As a consequence, there is co-expression of viral antigens and host lipids on infected cells and secreted viral particles, which obtain their lipid envelope from the host cell membrane. In addition, viruses utilize host glycosyltransferases with expression of host-type glycosylation on viral glycoproteins.^{33,34} Nor is the possibility of cross-reactive antibodies limited to viruses. Blood group-like epitopes have been described on many bacterial species,²⁶ including *H. influenzae* – a common cause of

upper respiratory tract infections that has also been linked with PCH.^{1,35} Cross-reactive antibodies to bacterial polysaccharides may account for PCH following pneumococcal vaccination.¹⁰

Another puzzle is why complement-mediated cell damage is limited to RBC despite widespread expression of globoside on other tissues and plasma.²⁹ In one respect, red cells may be uniquely susceptible to autoanti-P due to the sheer quantity of globoside expressed on their membrane. Overall, globoside constitutes 60-70% of the total red cell glycolipid and 6% of the total lipid.²⁶ This level is 2-3 fold higher than most other human tissues.^{26,29} Moreover, globoside is irregularly distributed in large, confluent patches,³⁶ resulting in a high density, multivalent epitope for antibody binding and complement activation. Finally, globoside expression is enhanced on red cells in very young children due to immaturity of N-glycans on band 3 and other red cell glycoproteins.^{24,37}

Treatment for PCH is supportive, including keeping the patient warm and blood transfusion as needed. RBC selected for transfusion should be leukoreduced, ABO and crossmatch-compatible as appropriate. Because the PCH hemolysin only reacts at low temperatures, it does not interfere with compatibility testing. It is not necessary to wash RBC or provide rare P-negative RBC in these patients.³ Given the binding characteristics of the antibody and the need to avoid chilling, it is common practice to use a blood warmer.

Many patients also receive steroid immunosuppression, although the efficacy and appropriateness of steroids in PCH is not clear.^{1,3} Unusually severe hemolysis and/or recurrent chronic PCH has been treated with IVIG, azathioprine or rituximab.^{11,12,19,38} Surprisingly, eculizumab which blocks complement at the C5 stage may not be effective based on one case report.³⁹ Patients with severe, ongoing hemolysis requiring massive transfusion support and steroids are at risk for hypertension and volume overload. In these rare patients, it may be worthwhile to consider manual whole blood

exchange, which would permit isovolemic red cell transfusion and removal of plasma and complement-

coated red cells.40

References:

- 1. Sokol RJ, Booker DJ, Stamp R. Paroxysmal cold haemoglobinuria: A clinic-pathological study of patients with a positive Donath-Landsteiner Test. Hematology 1999;4:137-164.
- 2. Shanbhag S, Spivak J. Paroxysmal cold hemoglobinuria. Hematol Oncol Clin N Am 2015;29:473-478.
- 3. Gottsche B, Salama A, Mueller-Eckhardt C. Donath-Landsteiner autoimmune hemolytic anemia in children. Vox Sang 1990;58:281-286.
- 4. Mackenzie GM. Paroxysmal hemoglobinuria. Medicine 1925;8:159-191.
- 5. Levine P, Celano MJ, Falkowski F. The specificity of the antibody in paroxysmal cold hemoglobinuria (P.C.H.). Transfusion 1963;3:278-280.
- 6. Worlledge SM, Rousso C. Studies on the serology of paroxsymal cold haemoglobinuria (P.C.H.), with special reference to its relationship with the P blood group system. Vox Sang 1965;10:293-298.
- 7. Schwarting GA, Kundu SK, Marcus DM. Reaction of antibodies that cause paroxysmal cold hemoglobinuria (PCH) with globoside and forssman glycosphingolipids. Blood 1979;53:186-192.
- Cooling L, Dake LR, Haverty D, et al. A hemolytic anti-LKE associated with a rare LKE-negative, "weak P" red blood cell phenotype: alloanti-LKE and alloanti-P recognize galactosylgloboside and monosialogalactosylgloboside (LKE) antigens. Transfusion 2015;55:115-128.
- Whipple NS, Moreau DAB, Moulds JM, Hankins JS, Wang WC, Nottage KA. Paroxysmal cold hemoglobinuria due to an IgA Donath-Lansteiner antibody. Pediatr Blood Cancer 2015;62:2044-2046.
- 10. Hayashi H, Yasutomi M, Hayashi T, et al. Paroxysmal cold hemoglobinuria caused by an IgM-class Donath-Landsteiner antibody. Pediatrics Internatl 2013;55:664-666.
- 11. Karafin MS, Shirey RS, Ness PM, King KE, Keefer J. A case study of a child with chronic hemolytic anemia due to a Donath-Landsteiner positive, IgM anti-I autoantibody. Pediatr Blood Cancer 2012;59:953-955.
- 12. Nakamura H, Watanabe T, Hayashida T, Ichimaru M. Donath-Landsteiner antibody of IgM class with anti-I specificity and possible efficacy of azathioprine therapy in paroxysmal cold hemoglobinuria: a case report. Rinsho Ketsueki-Jap J Clin Hematol 1990;31:1548-52.
- 13. Shirey RS, Park K, Ness PM, et al. An anti-i biphasic hemolysin in chronic paroxysmal cold hemoglobinuria. Transfusion 1986;26:62-64.
- 14. Ciruzzi J, Carreras Vescio LA, Rey JA, Teruya J, Marletta J. Paroxysmal cold hemoglobinuria caused by biphasic anti-IH-specific hemolysin. Sangre 1983;28:775-781.

- 5. Judd WJ, Wilkinson SL, Issit PD, Johnson TL, Keren DF, Steiner EA. Donath-Landsteiner hemolytic anemia due to an anti-Pr-like biphasic hemolysin. Transfusion 1986;26:423-425.
- 6. Vaglio S, Arista MC, Perrone MP, et al. Autoimmune hemolytic anemia in childhood: serologic features in 100 cases. Transfusion 2007;47:50-54.
- Wynn RF, Stevens RF, Bolton-Maggs PHB, Sche K, Will AM. Paroxysmal cold haemoglobinuria: A review of the management and unusual presenting features of six cases. Clin Lab Haem 1998;20:373-375.
- 8. Slemp SN, Davisson SM, Slayten J, Cipkala DA, Waxman DA. Two case studies and a review of paroxysmal cold hemoglobinuria. Lab Medicine 2014;45:253-58.
- 9. Prince SD, Winestone LE, Nance SJ, Friedman DF. Recurrent donath-landsteiner hemolytic anemia: A pediatric case report. Transfusion 2017, in press.
- 0. Conley CL, Lippman SM, Ness P. Autoimmune hemolytic anemia with reticulocytopenia. JAMA 1980 244:1688-90.
- 1. Crosby WH, Rappaport H. Reticulocytopenia in autoimmune hemolytic anemia. Blood 1956;11:929-36.
- 2. Von dem Borne AE, Bos MJ, Joustra-Maas J, et al. A murine monoclonal IgM antibody specific for blood group P antigen (globoside). Br J Haematol 1986;63:35-46.
- 3. Andersson LC, Gahmberg CG, Teerenhouvi L, Vuopio P. Glycophorin A as a cell surface marker of early erythroid differentiation in acute leukemia. Int J Can 1979;24:717-720.
- 4. Cooling L. Polylactosamines, there's more than meets the "li": a review of the I system. Immunohematology 2010;26:133-155.
- 5. Takeda M, Kolke K, Yoshie H, Hasegawa Y, Ogata H, Komiyama A. Hemophagocytosis in a child with paroxysmal cold hemoglobinuria. Rinsho Ketsuiki Jap J Clin Hematol 1996;37:707-712.
- 6. Cooling L. Blood groups in infection and host susceptibility. Clin Micro Rev 2015;28:801-870.
- 7. Imberty A, Vorrot A. Microbial recognition of human cell surface glycoconjugates. Curr Opin Struc Biology 2008;18:567-576.
- 8. Herrmann A, Groth T, Lassmann G, Ladhoff AM, Hillebrecht B. Structural alterations of the human erythrocyte membrane upon influenza virus attachment. Bioscience Reports 1986;6:45-55.
- 9. Cooling LLW, Koerner TAW, Naides SJ. Multiple glycosphingolipids determine the tissue tropism of parvovirus B19. J Inf Dis 1995;172:1198-205.
- 0. Nayak DP, Hui EK, Barman S. Assembly and budding of influenza virus. Virus Res 2004;106:147-65.
- 1. Vincent S, Gerlier D, Manie SN. Measles virus assembly within membrane rafts. J Virol 2000;74:9911-9915.
- 2. Marty A, Meanger J, Mills J, Shields B, Ghildyal R. Association of matrix protein of respiratory syncytial virus with the host cell membrane of infected cells. Arch Virol 2004;149:199-210.

- 3. Raska M, Takahashi k, Czernekova L, et al. Glycosylation patterns of HIV-1 gp120 depend on the type of expressing cells and affect antibody recognition. J Biol Chem 2010;27:20860-20869.
- Schwarzer J, Rapp E, Hennig R, et al. Glycan analysis in cell culture-based influenza vaccine production: Influence of host cell line and virus strain on the glycosylation pattern of viral hemagglutinin. Vaccine 2009;27:4325-4336.
- 5. Lundstrom SL, Twelkmeyer B, Sagemark MK, et al. Novel globoside-like oligosaccharide expression patterns in nontypeable Haemophilus influenza lipopolysaccharide. FEBS J 2007;274:4886-4903.
- 6. Tillack TW, Allieta M, Moran RE, Young WW. Localization of globside and Forssman glycolipids on erythrocyte membranes. Biochim Biophys Acta 1983;733:15-24.
- 7. Hakomori SI. Differential reactivities of fetal and adult human erythrocytes to antisera directed against glycolipids of human erythrocytes. Vox Sang 1969;16:478-485.
- 8. Koppel A, Lim S, Osby M, Garratty G, Goldfinger D. Rituximab as successful therapy in a patient with refractory paroxysmal cold hemoglobinuria. Transfusion 2007;47:1902-4.
- 9. Gregory GP, Opat S, Quach H, Shortt J, Tran H. Failure of ecluzumab to correct paroxysmal cold hemoglobinuria. Ann Hematol 2011;90:989-90.
- Cooling L, Boxer G, Simon R. Life-threatening autoimmune hemolytic anemia treated with manual whole blood exchange with rapid clinical improvement. J Blood Disord Transfus 2013;4:163. Doi:10.4172/2155-9864.1000163.