

Singer Michael (Orcid ID: 0000-0002-8673-2637)
Stack Brendan (Orcid ID: 0000-0003-2896-1615)

Salivary and Lacrimal Dysfunction After Radioactive Iodine for Differentiated Thyroid Cancer:
An American Head and Neck Society Endocrine Surgery Section and Salivary Gland Section
Joint Multidisciplinary Clinical Consensus Statement of Otolaryngology, Ophthalmology,
Nuclear Medicine and Endocrinology

Michael C. Singer^{*1}, Francis Marchal^{*2}, Peter Angelos³, Vic Bernet⁴, Laura Boucai⁵, Samantha Buchholzer², Brian Burkey⁶, David Eisele⁷, Evren Erkul⁸, Frederic Faure², Suzanne K. Freitag⁹, M. Boyd Gillespie¹⁰, R. Mack Harrell¹¹, Dana Hartl¹², Megan Haymart¹³, Jonathan Leffert¹⁴, Susan Mandel¹⁵, Barbra S. Miller¹⁶, John Morris¹⁷, Elizabeth N. Pearce¹⁸, Rahmatullah Rahmati¹⁹, William R. Ryan²⁰, Barry Schaitkin²¹, Martin Schlumberger²², Brendan C. Stack²³, Doug Van Nostrand²⁴, Ka Kit Wong²⁵, Gregory Randolph²⁶

*Co-first authors of this paper

1. Department of Otolaryngology - Head and Neck Surgery, Henry Ford Health System, Detroit, Michigan.
2. Department of Otolaryngology - Head and Neck Surgery, Geneva University Hospital, Geneva, Switzerland.
3. Department of Surgery, University of Chicago Medical Center, Chicago, Illinois.
4. Department of Endocrinology, Mayo Clinic Jacksonville, Jacksonville, Florida.

This is the author manuscript accepted for publication and has undergone full peer review but has not been through the copyediting, typesetting, pagination and proofreading process, which may lead to differences between this version and the Version of Record. Please cite this article as doi: [10.1002/hed.26417](https://doi.org/10.1002/hed.26417)

5. Department of Endocrinology, Memorial Sloan Kettering Cancer Center, New York, New York.
6. Head and Neck Institute, Cleveland Clinic, Cleveland, Ohio, USA.
7. Department of Otolaryngology - Head and Neck Surgery, Johns Hopkins University School of Medicine, Baltimore, Maryland.
8. Department of Otorhinolaryngology, Gulhane Medical School, University of Health Sciences, Istanbul, Turkey.
9. Department of Ophthalmology, Massachusetts Eye and Ear Infirmary, Harvard Medical School, Boston, Massachusetts, USA.
10. Department of Otolaryngology, The University of Tennessee Health Science Center, Memphis, Tennessee.
11. Memorial Center for Integrative Endocrine Surgery, Memorial Healthcare System, Hollywood, Florida
12. Department of Head and Neck Oncology, Institut de Cancerologie Gustave Roussy, Villejuif, France.
13. Department of Internal Medicine, Division of Metabolism, Endocrinology and Diabetes, University of Michigan, Ann Arbor, Michigan.
14. North Texas Endocrine Center, Dallas, Texas.
15. Department of Endocrinology, University of Pennsylvania, Philadelphia, Pennsylvania.

16. Division of Endocrine Surgery, Department of Surgery, University of Michigan, Ann Arbor, Michigan.
17. Division of Endocrinology, Diabetes, Metabolism, and Nutrition, Mayo Clinic, Rochester, Minnesota.
18. Department of Medicine, Section of Endocrinology, Diabetes, Nutrition & Weight Management, Boston University School of Medicine, Boston, Massachusetts.
19. Division of Otolaryngology, Yale School of Medicine, New Haven, Connecticut.
20. Department of Otolaryngology - Head and Neck Surgery, University of California, San Francisco, San Francisco, California.
21. Department of Otolaryngology-Head and Neck Surgery, University of Pittsburgh Medical Center, Pittsburgh, Pennsylvania.
22. Department of Nuclear Medicine and Endocrine Oncology, Gustave Roussy and University Paris-Saclay, Villejuif, France.
23. Department of Otolaryngology-Head and Neck Surgery, Southern Illinois University School of Medicine, Springfield, Illinois.
24. Division of Nuclear Medicine, MedStar Washington Hospital Center, Washington, District of Columbia.
25. Department of Radiology, Division of Nuclear Medicine, University of Michigan, Ann Arbor, Michigan.

26. Department of Otolaryngology - Head and Neck Surgery, Harvard Medical School,
Boston, Massachusetts.

Corresponding Author:
Michael C. Singer
Department of Otolaryngology – Head and Neck Surgery
Henry Ford Health System
6777 West Maple Road
West Bloomfield, MI 48322
313-587-5581
msinger1@hfhs.org

Running title: Salivary and Lacrimal Dysfunction After Radioactive Iodine for Differentiated
Thyroid Cancer

Keywords: Recommendations, thyroid cancer, radioactive iodine, salivary, lacrimal

Background: Postoperative radioactive iodine (RAI) administration is widely utilized in patients with differentiated thyroid cancer. While beneficial in select patients, it is critical to recognize the potential negative sequelae of this treatment. The prevention, diagnosis, and management of the salivary and lacrimal complications of RAI exposure are addressed in this consensus statement.

Methods: A multidisciplinary panel of experts was convened under the auspices of the American Head and Neck Society Endocrine Surgery and Salivary Gland Sections. Following a

comprehensive literature review to assess the current best evidence, this group developed 6 relevant consensus recommendations.

Results: Consensus recommendations on RAI were made in the areas of patient assessment, optimal utilization, complication prevention, and complication management.

Conclusion: Salivary and lacrimal complications secondary to RAI exposure are common and need to be weighed when considering its use. The recommendations included in this statement provide direction for approaches to minimize and manage these complications.

Introduction

The incidence of thyroid cancer has steadily increased over the last four decades. This has occurred without a similar corresponding rise in mortality rates.¹ Radioactive iodine (RAI) treatment has been employed for patients with thyroid cancer since the 1940s. In the United States, the proportion of patients with differentiated thyroid cancer who received RAI treatment rose from 40% in 1990 to 56% in 2008.² Since then, however, in at least some regions this trend has started to reverse.³ Based upon recent research, the 2015 edition of the American Thyroid Association guidelines on thyroid nodules and cancer recommend remnant ablation with RAI in fewer circumstances and, when utilized, at lower administered activities.⁴ Currently, postoperative RAI administration is recommended for all patients with high-risk differentiated thyroid cancer for whom it may improve survival, and for a subset of patients with intermediate-risk thyroid cancer who may be at higher risk of recurrence. Despite the availability of these evidence-based recommendations on the optimal utilization of RAI, wide variability exists in its usage.²

From an oncologic perspective select patients with thyroid cancer benefit from RAI therapy. However, it is critical to acknowledge the potential negative sequelae of this treatment. While it is widely recognized that RAI can have an adverse impact on the salivary glands, the precise incidence and presentation of salivary gland dysfunction is less clearly understood. Furthermore,

while less common, the lacrimal glands and nasolacrimal system can also be impacted leading to a range of ocular complaints.

Methods

In this clinical consensus statement, we review the potential sequelae of RAI on the salivary and lacrimal glands and lacrimal outflow system. The current state of knowledge regarding the incidence and presentation of RAI-induced salivary gland disease and lacrimal dysfunction as well as risk factors for disease development are discussed. This statement also provides direction regarding how best to mitigate those risks, as well as state-of-the-art recommendations for the optimal management of patients with xerostomia, sialadenitis, or epiphora. We also introduce new innovations in salivary gland management including the emerging field of sialendoscopy.

Reflecting the range of physicians involved in the care of patients undergoing RAI treatment this consensus statement was purposely developed by convening a multidisciplinary group of authors. Experts from the Endocrine Surgery Section and Salivary Gland Section of the American Head and Neck Society (AHNS) were joined by leading physicians invited from ophthalmology, endocrinology, nuclear medicine and general surgery. Additionally, several of the world's authorities on salivary gland diseases and their management (including sialendoscopy) were included in the author panel.

Evidence-based support for the recommendations was drawn from the literature and the authors' expert opinions. Reviews of the literature, performed to provide critical reference material for the author panel, were conducted in August 2018. Computerized and manual searches were performed to identify relevant publications. Computerized searches for studies published between January 1966 to August 2018 were performed using PubMed, Cochrane Library, Cochrane Central Register of Controlled Trials, and Medline. First, a search using the terms radioiodine, RAI, ^{131}I , and thyroid cancer was conducted. These articles were then cross-referenced with those found with the search terms: salivary gland, sialadenitis, salivary gland dysfunction, sialendoscopy, xerostomia, lacrimal gland, lacrimal outflow, and nasolacrimal duct. These studies were limited to those published in English examining humans. Members of the expert panel were also asked to supplement this search by submission of additional references they thought were most relevant and of high quality.

The specific goals of the clinical consensus statement were reviewed with the entire group. Draft statements and relevant text were circulated among these members for commentary. These comments were then were incorporated by the lead author (M.S.) and a final draft of the manuscript and recommendations was distributed to all authors for review. Recommendations were categorized according to the American College of Physicians grading system for evidence-based guidelines.⁵ After the author panel provided its approval, it received final approval from

the AHNS Education Service, and thus has full AHNS organizational support as a statement of the AHNS.

Normal Salivary Glands: Anatomy and Physiology

The primary salivary glands in humans are the paired parotid, submandibular, and sublingual glands.⁶ In addition, distributed throughout the oral cavity and pharynx are numerous minor salivary glands. The parotid glands produce saliva, representing approximately 30% of total daily production, primarily during meals. The submandibular (60%), sublingual (5%) and minor salivary (5%) glands are responsible for the basal production of saliva necessary for continuous upper aerodigestive tract hydration and lubrication.

The fundamental unit for all salivary tissue consists of acini producing saliva that then drains into a progressively widening ductal system. Acinar cells have specialized functions and are classified according to the quality of the saliva that they produce: serous, mucinous, or mixed. These cells are present in the major salivary glands in different distributions: the parotid glands are predominately composed of serous acini, the sublingual glands primarily mucinous acini, and the submandibular glands contain an equal mix mucinous and serous acini.

The 1-2 L of saliva produced daily is made up of approximately 99% water. Saliva also contains a complex blend of organic substances (including proteins, enzymes, mucin, and

immunoglobulins) and inorganic molecules such as iodine, sodium, potassium, and calcium. The saliva can contain iodide levels that are 7-700 times plasma iodide levels.^{7,8}

Saliva has a multitude of functions, including lubrication of food and oral cavity structures (critical for dental health), facilitation of chewing, tasting, and swallowing, initiating digestion, assisting in antimicrobial efforts, and optimizing taste receptor function. The precise role of iodine in these tasks remains unclear, although antioxidant functions have been postulated to play an important role in oral immune defense.⁹ When salivary production is impaired all of these functions can be compromised, resulting in xerostomia, decreased taste, impaired swallowing and digestion, and increased susceptibility to dental and periodontal disease.

Pathophysiology

RAI associated parotitis was first reported by Rigler and Scanlon in 1955.¹⁰ Despite this long known association, no precise understanding of the exact pathophysiology of RAI induced salivary gland dysfunction has been elucidated.

The sodium/iodide symporter, which is highly expressed along the basolateral membrane of epithelial cells of the striated salivary ducts (as opposed to the acini), allow concentration of iodine in the saliva.^{11,12} After uptake and concentration within the cytoplasm of these ductal cells, iodide is later secreted by the intralobular ductal epithelium into the salivary gland ducts.

When RAI is administered and concentrated into salivary gland cells, damage to the ductal epithelium and surrounding tissue (including adjacent vascular endothelial damage) may occur immediately or in a delayed fashion. Ultimately histologic changes associated with RAI exposure include peri-acinoductal inflammation and fibrosis.^{13,14}

In the immediate phase, an increase in capillary permeability results in the leakage of plasma proteins and electrolytes into the surrounding interstitial tissues.⁷ The intralobular ducts lose their ability to filter and prevent plasma proteins from entering the saliva. This results in elevated protein and sodium chloride levels along with decreased phosphate and prostaglandin levels in the saliva.^{7,8,13}

Serous salivary cells concentrate iodide to a greater extent than mucinous acini, and as noted, the parotid glands have the highest concentration of serous cells.¹⁵ Consequently, although all salivary glands are involved in RAI transport into the saliva, the parotid glands are most adversely affected by RAI.¹⁶ Additionally, the sodium iodide symporters located in submandibular glands continuously transport RAI out of the parenchymal cells and into the ducts. This contrasts with the parotid glands in which symporter function is less continuous. Thus transit time in the parotid glands is longer, leading to greater exposure of the parotid parenchyma to RAI.^{17,18} As a result these glands are most susceptible to the adverse effects of RAI.

An early response to irradiation can result in decreased salivary flow rates within the first week following RAI treatment.^{11,19} Narrowing of the duct lumen from inflammation results in the formation of a jelly-like plug consisting of radiation induced inflammatory cells and mucus. If acute sialadenitis results from this obstruction, swelling and pain are most marked during eating and periods of increased salivary production.^{7,20,21} Within a few days, resolution of this acute inflammatory phase occurs and initial symptoms subside. The sensation of oral dryness can occur when a person's normal, unstimulated flow rate is reduced by ~45%-50% and is dependent on the extent of parenchymal RAI damage.¹⁷ The exact etiology for some of the other frequently seen sequelae of RAI, such as distortion or loss of taste, remain unclear.

The lacrimal glands are embryologically related to the major salivary glands and also contain the sodium/iodide symporter. There is a small body of literature evaluating the effect of RAI treatment on lacrimal gland function, manifesting typically as eye dryness, pruritus and other secondary ocular surface abnormalities. Often patients with ocular symptoms demonstrate minimal or no objective findings that correlate with their disease.²²⁻²⁵ Fortunately, in most patients, these ophthalmic symptoms tend to decrease over the first 3 years after treatment.²⁵ Epiphora can also occur after RAI treatment through several mechanisms. In patients with dry eyes, there is a reflexive increase in tear production without an accompanying increase in ocular surface mucous and oil, resulting in tear overflow. In addition frank lacrimal outflow obstruction

may also occur in patients receiving high activity RAI. Both mechanisms are responsible for RAI associated epiphora.²⁶

Nasal symptoms, including dryness, pain, and epistaxis, can also occur after treatment with RAI. Three months after RAI treatment approximately 10% of patients complain of nasal symptoms.²⁷ While cells within the nasolacrimal ducts express the sodium iodine symporter, nasal tissues do not.^{24,28-30} Thus, the mechanism of nasal induced RAI symptoms is still not entirely understood.

The risk of developing a secondary primary malignancy associated with treatment with RAI is one of the primary concerns of physicians and patients.³¹⁻³⁷ Several cancer database epidemiological investigations have analyzed the risk of secondary primary malignancy development. The findings of these studies are divergent. While some have shown no significant increased risks with RAI exposure,^{32,38,39} numerous others have demonstrated a significantly elevated risk, at least of salivary gland malignancies, in selected cohorts.^{31,33-36,40-42}

Given the concentration of RAI in salivary gland tissue, these glands are potentially particularly at risk of developing a secondary primary malignancy. RAI can theoretically induce genetic alterations in salivary gland cells, resulting in tumor development. There have been at least 6 reported cases of mucoepidermoid carcinoma of the salivary glands following RAI exposure.⁴³⁻⁴⁶ However, more generally, the risk of salivary gland malignancy appears to be increased.⁴⁰⁻⁴² Two

Author Manuscript

studies have reported that when compared to similar patients not treated with RAI, those with exposure had an increased standardized incidence ratio of 11.13 to 34.1.^{40,41}

It does appear that there is a correlation between RAI dosing and risk of secondary primary malignancy.^{31,35-37,47,48} Additionally, patients treated with RAI at younger ages have been shown to be those most at risk of development of secondary primary malignancy.^{33,48,49} A number of studies have shown that patients exposed to RAI are at increased risk of leukemia, with reported standardized incidence ratios of between 2.74 to 5.68.^{33,35,41} The risk of hematologic malignancies specifically appears to increase with age, smoking, and radiation exposure.^{41,49} There is retrospective evidence that suggests that increasing activity of RAI may be associated with clonal hematopoiesis, a precursor clonal state that may eventually lead to the development of myeloid malignancies.⁵⁰ These findings must be viewed in the context of other studies that have demonstrated that thyroid cancer patients are at greater risk of developing a secondary primary malignancy irrespective of treatment received.^{51,52} Clearly further research is needed to more comprehensively understand the risks of RAI as it relates to secondary primary malignancy.

Recommendation #1

Given the potential for salivary and lacrimal side effects as well as secondary primary malignancy, patients in whom RAI therapy is being considered should receive pretreatment

education regarding the prevalence and nature of these complications. Xerostomia, sialadenitis, dry eyes, epiphora, nasal symptoms and, in rare instances, secondary primary malignancy should be discussed. [Strong recommendation, moderate-quality evidence]

Recommendation #2

Physicians should be aware that secondary primary malignancies can be associated, rarely, with the use of RAI and relates to RAI activity and patient age. Given this small but possible risk of a secondary malignancy, including of the salivary glands, kidneys and bone marrow, judicious, evidence-based use of RAI is warranted. In addition, these risks should be considered when determining optimal follow-up. [Weak recommendation, low-quality evidence]

Incidence/Risk

The reported incidence of salivary gland dysfunction after treatment with RAI appears quite common but varies significantly between studies because of heterogeneous patient cohorts, variability in administered activity and number of treatments, timing of salivary gland assessment, definition of salivary gland dysfunction, and method of determining dysfunction. In the immediate post-treatment phase, the incidence of acute sialadenitis ranges from 10%-41%.⁵³⁻⁵⁶ One year after RAI exposure sialadenitis is reported in 5%-43% of patients.^{57,58} Sialadenitis affects the parotid glands in 59%-81% of cases and when involved both parotid glands are typically affected. The submandibular glands are affected in 16%-46% of cases.⁵⁹

Xerostomia symptoms appear between 3 months to 1 year after RAI treatment. The reported incidence varies between 15%-54%.^{12,60} Studies show an apparent diminution of prevalence with time: 17%-33% at 1 year, 15% at 3 years, and 13% at 7 years.^{25,57} Importantly, in the general population xerostomia has an overall prevalence ranging from 8%-13%.^{61,62}

Taste alterations also appear to be common following RAI therapy. The prevalence of dysgeusia ranges from 13%-27%.^{7,57} This typically occurs soon after treatment. While in most patients this issue resolves, in some patients the taste change is permanent.

Ocular symptoms appear between 2 months and 1 year after RAI treatment and their prevalence ranges from 8%-25.3%^{23,25} for dryness and between 2.5%-11%^{23,63} for epiphora. Over time, the incidence of both of these symptoms appear to decrease.^{25,64}

A number of risk factors for the development of salivary dysfunction after RAI have been identified (Table 1). The risk of experiencing symptoms of sialadenitis and xerostomia appears to be activity-dependent and cumulative with multiple RAI exposures.^{15,17} Two studies suggest that the inflection point for a marked increase in risk occurs at approximately 100 mCi for xerostomia²⁰ and 150 mCi for sialadenitis.⁵⁶ Importantly, the risk of developing salivary gland related complications is significantly less with administration of a single activity of 30mCi.^{58,65}

Age and gender have also been reported to impact salivary gland function, with women and those over age 45 years old at increased risk of salivary gland dysfunction after RAI exposure.¹⁵

Van Nostrand suggested that the variability of sialadenitis is due to numerous factors, including dosage, intervals between treatments, factors affecting gland uptake, comorbid disease, xerostomic medications and preventive measures.⁵⁹

Several studies have concluded that the use of recombinant TSH to facilitate RAI treatment seems to reduce the risk of developing salivary gland dysfunction. Utilization of recombinant TSH for preparation of RAI ablation as compared to thyroid hormone withdrawal is associated with a lower incidence of salivary gland dysfunction.⁶⁵⁻⁶⁷

Risk factors for nasolacrimal side effects also include higher activity of RAI.²⁸ A single study found an inverse relationship between body mass index and risk of nasolacrimal symptoms.²⁸ Interestingly, in contrast to other symptoms, studies of dry eyes have shown no correlation between complaints and administered activity of RAI.

Recommendation #3a

Given the association between administered activity of RAI, particularly greater than 100 mCi, and the frequency and severity of side effects, the minimum effective, individualized RAI activity should be utilized. Thyroid remnant ablation with 30mCi of RAI has significantly less

risk of inducing complications. Additionally, in thyroid cancer patients whose tumors are considered iodine-refractory, unless efforts at redifferentiation are attempted, RAI use should be avoided. [Strong recommendation, moderate-quality evidence]

Recommendation #3b

The use of recombinant TSH rather than thyroid hormone withdrawal to prepare for RAI therapy appears to reduce both the risk of salivary and lacrimal gland complications. This should be considered when determining the optimal protocol for patient RAI preparation. [Weak recommendation, low-quality evidence]

Recommendation #3c

Other factors such as age, interval between RAI treatments, factors relating to salivary gland uptake, preexisting salivary gland disease, and xerostomic medication impact the risk of RAI related complications. These should be considered when determining the risk-benefit calculation of RAI treatment for individual patients. [Strong recommendation, low-quality evidence]

Prevention

Given the frequency of symptomatic sequelae of treatment with RAI, a range of approaches have been utilized by clinicians in an attempt to reduce their incidence and severity. In addition to

aggressive hydration, interventions that are often recommended include the use of medications, supplements, sialagogues and massage.

Amifostine

Amifostine has been used as a radioprotectant for head and neck cancer patients receiving external beam radiation and has been touted as a promising preventive therapy for sialadenitis in patients receiving RAI treatment. In a comprehensive review of the medical literature in 2010, Ma et al reviewed 92 pertinent studies and found two randomized controlled trials involving the comparative use of amifostine and salivary stimulants to prevent post-RAI sialadenitis.⁶⁸⁻⁷⁰ Their meta-analysis found no significant radioprotective effects on the salivary glands of the 130 patients in these two trials.

Sialagogues

The use of sialagogues, such as sour/lemon candies or lemon juice, which increase salivation appears to have a protective effect on the salivary glands in patients treated with RAI.⁷¹ Greater salivation results in a more rapid transit of the RAI through the salivary glands. Theoretically, a shorter exposure period with less radioactive absorption reduces the risk of salivary gland injury. While sialagogues after RAI exposure are widely recommended, several critical questions regarding their optimal use remain controversial. Significant disagreement exists concerning the

appropriate time to initiate their consumption after exposure. Additionally, once initiated, the ideal frequency of use once started is debated.

One study suggested that lemon candy stimulation should only begin 24 hours after RAI dosing, because early administration actually increases the salivary glands' avidity for RAI accumulation whereas later use increases RAI clearance from the salivary glands.⁷² This cohort of 255 patients treated with an average of 105 mCi of RAI after thyroid hormone withdrawal was divided into two lemon drop treatment groups, one starting on 1-2 lemon drops every 2-3 hours immediately after receiving ¹³¹I and another who started with the candy 24 hours after treatment. Of the group who started the candy immediately, 64% experienced sialadenitis, hypogeusia, taste loss or dry mouth as opposed to only 37% of patients who were started 24 hours after RAI administration. However, other studies have provided data that do not support these results and imply that immediate and repetitive sialagogue administration may be best.⁷³

Van Nostrand et al. demonstrated that the pharmacokinetics of iodine in the parotid glands changes dramatically after administration of sialagogues and that this finding has potential management consequences.⁷⁴ In 23 patients, they demonstrated that after sialagogue administration, the iodine in the parotid gland was rapidly and significantly secreted. Interestingly, the parotid glands re-accumulated iodine back to their pre-sialagogue level in 21 to 40 minutes. However, the same rapid and significant secretion followed repeated administration

of the sialagogues. Van Nostrand et al. calculated that with repeated administration of the sialagogues the absorbed dose of radiation to the parotid gland would be reduced by as much as 37% to 45%, supporting the use of sialagogues continuously during the day and intermittently at night.^{59,74} Nakada et al. subsequently validated the pharmacokinetics of iodine in the salivary glands as reported by Van Nostrand et al.⁷⁵

As noted earlier, debate also exists over the optimal time to start the use of sialagogues following RAI exposure. Nakada et al. assert that due to a “rebound effect” of increased radioiodine accumulation from salivation, avoiding sialagogues during the first 24 hours after therapy would reduce side effects. Kulkarni et al. evaluated whether or not a “rebound” occurs after administration of sialagogues by performing a prospective study in which I-123 scans were performed with and without sialagogues with the patients being their own control.⁷⁶ In this study no “rebound effect” was identified, suggesting that sialagogues use should be initiated immediately.

Supplements

Vitamin E has also been assessed as a possible protectant from the side effects of RAI. One study examined the potential benefit of pretreatment with vitamin E supplement.⁷⁷ The groups receiving vitamin E exhibited statistically better salivary gland function by scintigraphy when compared to the control group. A second smaller study resulted in similar outcomes.⁷⁸

The use of selenium as a protective agent has also been considered. One small study suggested that it might provide a benefit in terms of salivary gland symptoms, particularly at 6 months.⁷⁹ A separate randomized trial on 72 patients receiving vitamin C after RAI did not show any benefit regardless of the timing.⁸⁰

Massage

Massage of the glands, often recommended to any patient with salivary gland issues, potentially appears to be effective in patients receiving RAI as well. A controlled study of 60 patients demonstrated its efficacy, especially in younger patients.⁸¹

Recommendation #4a

The use of lemon candies/juice and massage as RAI protectants should be considered. The exact optimal time to start, frequency, duration, and particular sialagogue and method of massage to use remains unclear. [Weak recommendation, moderate-quality evidence]

Recommendation #4b

There is insufficient data to recommend the use of other interventions, including the use of amifostine, vitamin E, selenium, or vitamin C as RAI protectants. [Weak recommendation, low-quality evidence]

Evaluation and Management

Diagnosis

The use of patient surveys to assess subjective complaints of salivary dysfunction, whether xerostomia or sialadenitis, has been studied extensively. While many of these focus solely on xerostomia,⁸²⁻⁸⁵ others specifically include items focused on sialadenitis.^{27,64,79,86-88}

There are a host of options available to objectively evaluate the function of the salivary glands and determine anatomic causes for related complaints.

Salivary Gland Scintigraphy

Salivary gland scintigraphy can be employed to determine the functionality of the salivary glands.²⁵ A correlation has been demonstrated between measured salivary gland function and sialadenitis⁵⁵ and xerostomia symptoms.^{15,17} After RAI treatment with high activities, the uptake or excretion of the salivary glands is abnormal in approximately 70% of patients at 18-20 months following exposure.^{15,89} Scintigraphy allows early detection of glandular dysfunction, before sialometry becomes abnormal. Importantly, however, scintigraphy has no role in evaluating strictures or sialoliths.

Sialometry/Sialography

Sialometry, a functional exam, and sialography, an anatomical study, were historically used to evaluate patients with salivary disorders. Due to inconsistent results sialometry is no longer employed. Sialography is the classical method to assess salivary ductal pathologies, with excellent sensitivity for detection of sialolithiasis and, to a lesser extent, stenosis.^{90,91} However, because of the associated risks, this imaging modality has been largely abandoned in favor of magnetic resonance (MR) sialogram (see below).

Ultrasound

Ultrasound is a cost-effective and reliable method to image the salivary glands. It is considered a first-line modality in cases of sialadenitis, with good sensitivity for stone detection (71.9 %),⁹⁰ even as small as 2-3 mm (accuracy of 94%),⁹¹ and identification of stenosis.^{92,93} However, ultrasound has limitations for the diagnosis of strictures.^{90,91} Importantly, the changes that occur in the ultrasound features of the major salivary glands after RAI do not have a statistically significant association with the development of xerostomia⁹⁴ or sialadenitis.⁹⁵

Computed Tomography

Computed tomography is a widely used method to assess for the presence and location of salivary stones. However, it has limited sensitivity for identifying salivary strictures such as those present in RAI-related chronic sialadenitis.

MR Sialogram

MR sialogram with its T2-weighted sequences allows for the generation of excellent quality three-dimensional reconstructions of the salivary gland ducts and their pathologies. This is done without any ductal injection of contrast media. MR sialogram is an excellent method to assess ductal stenosis and chronic sialadenitis.^{96,97} However, it is expensive and time consuming.

Sialendoscopy

Sialendoscopy offers both diagnostic and therapeutic functions. First described in the early 1990s, the technique has gained wider adoption among otolaryngologists since the turn of the century.

Initially, salivary probes, specifically designed for this procedure, are introduced through the respective gland's duct ostium. The duct papilla is cannulated and is sequentially dilated. After adequate dilation a sialendoscope (with a diameter of only between 0.89-1.6 mm) can then be introduced to begin the endoscopy. These miniature endoscopes can be used for both diagnostic and interventional purposes (Figure 1).

Sialendoscopy provides 100% sensitivity for the assessment of salivary strictures and represents an excellent first-line diagnostic tool in cases of RAI sialadenitis.⁹⁰ As long as the sialendoscope passes the given stricture, they can be theoretically dilated mechanically or via fluid pressure.

Lacrimal Evaluation

Patients with complaints of dry eye or epiphora should be referred to an ophthalmologist for examination including slit lamp biomicroscopy, to assess the cornea and tear film, as well as Schirmer testing of tear production. In patients with epiphora, the lacrimal outflow system should be probed and irrigated to assess for partial or complete nasolacrimal obstruction. Dacryoscintigraphy or dacryocystography may be useful in determining the specific location of nasolacrimal obstruction if there is uncertainty after clinical evaluation.

Treatment

Xerostomia

Management of xerostomia consists of conservative interventions with adequate hydration, tobacco avoidance and appropriate oral hygiene.⁹⁸ Systemic salivary stimulants such as pilocarpine and cevimeline and several topical medications can also help these patients, although they may be associated with unsatisfactory systemic side effects.⁹⁹ While the use of sour candies, sugar-free chewing gum and lemon juice are widely recommended, there is limited data demonstrating the actual value of these interventions.⁵⁹ Importantly, particular attention should be paid to the possible development of oral candidiasis in patients with xerostomia as its colonization is facilitated by salivary flow reduction.⁷

Acute Sialadenitis

Acute sialadenitis is characterized by the rapid onset of salivary gland inflammation, which can be associated with pain, tenderness, induration, and swelling.

The treatment of acute sialadenitis should consist of non-steroidal anti-inflammatory medications or oral corticosteroid therapy for the symptomatic period. In cases in which there is persistent painful swelling, erythema or pus seen at the papilla, a broad-spectrum antibiotic, such as amoxicillin-clavulanate or clindamycin, should be prescribed as the typical infectious flora includes gram-positive and anaerobic organisms.⁵⁹

To date there is no evidence in the literature regarding the utility of massage or warm compresses for acute sialadenitis. Importantly, sialagogues in the acute phase of sialadenitis are contraindicated as they can worsen the symptoms.

Chronic Sialadenitis

Chronic sialadenitis, typified by repeated episodes of salivary gland swelling and pain (frequently occurring with meals), can either result from recurrent episodes of acute sialadenitis damaging the salivary gland or can be due to a progressive reduction in function of the glands due to ductal strictures.⁷ This second scenario is typical of patients following RAI exposure.

In contrast to acute sialadenitis treatment, an underlying important dynamic in the treatment of chronic sialadenitis is stimulation of the hypofunctional salivary tissue. Therefore, all salivary stimulants are potentially beneficial in these patients. Additionally, due to the predisposition to dental caries in the setting of xerostomia, oral hygiene should be optimized.¹⁰⁰

Sialendoscopy

Sialendoscopy offers a minimally invasive approach to address strictures in a safe and effective manner.¹⁰¹ After diagnostic assessment with a sialendoscope, strictures can be immediately addressed. Repeated sialendoscopies may be offered for persistent or recurrent symptoms.¹⁰²

With a sialendoscope, instillation of a NaCl solution allows dilation of the ductal branches, which can then be visually inspected. When seen, strictures appear white and fibrotic (Figures 2a [normal duct] and 2b [stricture]). At the end of a sialendoscopy procedure, a corticosteroid solution can be infused into the duct system.¹⁰³

In a systematic review from 2017, in patients complaining of sialadenitis symptoms, 89.3% reported improvement after sialendoscopy.¹⁰⁴ In regard to xerostomia, the data has been inconsistent regarding the benefits of sialendoscopy. Some studies have shown no improvement in oral dryness^{87,105} while others have demonstrated that in some patients subjective xerostomia complaints decreased.¹⁰⁶ It does appear that earlier intervention with sialendoscopy provides improved outcomes.¹⁰⁷ This likely is due to the greater ease of dilating less severe strictures.

Several studies have examined the impact of sialendoscopy on RAI induced salivary gland symptoms in patients who have failed medical management.^{105,108,109} These series have reported that sialendoscopy is often effective at reducing and sometimes fully alleviating their symptoms.

Ophthalmologic Treatment

The treatment of patients found to have dry eye is focused on ocular surface lubrication with preservative-free artificial tear replacement drops and gels. Those with epiphora due to nasolacrimal obstruction can be encouraged to undergo dacryocystorhinostomy, in which a surgical bypass is created to allow tear drainage directly from the lacrimal sac into the nasal cavity, in order to improve their symptoms and decrease the risk of dacryocystitis. However, patients should be counseled that previous RAI treatment decreases the success rate of dacryocystorhinostomy.^{110,111}

Recommendation #5

In patients experiencing symptoms after RAI exposure timely referral, to an otolaryngologist for salivary gland and an ophthalmologist for nasolacrimal gland dysfunction, is recommended.

[Strong recommendation, low-quality evidence]

Recommendation #6

Sialendoscopy should be considered in patients with RAI induced salivary gland sialadenitis that has not responded to conservative or medical management or that is recurrent or chronic in nature. [Strong recommendation, low-quality evidence]

Future Work

The recommendations in this statement are based on the best available multidisciplinary evidence related to the adverse sequelae of RAI exposure. To date there are few high-quality, randomized control trials examining these side effects. Due to the variability in study design and at times inconclusive data, there is a need to better understand the true incidence, optimal treatments and importantly prevention of salivary gland and lacrimal dysfunction following RAI use.

References

1. Lim H, Devesa SS, Sosa JA, Check D, Kitahara CM. Trends in thyroid cancer incidence and mortality in the United States, 1974-2013. *JAMA* 2017;317:1338-1348.
2. Haymart MR, Banerjee M, Stewart AK, Koenig RJ, Birkmeyer JD, Griggs JJ. Use of radioactive iodine for thyroid cancer. *JAMA* 2011;306:721-728.
3. Park KW, Wu JX, Du L, Leung AM, Yeh MW, Livhits MJ. Decreasing use of radioactive iodine for low-risk thyroid cancer in California, 1999 to 2015. *J Clin Endocrinol Metab* 2018;103:1095-1101.
4. Haugen BR, Alexander EK, Bible KC, et al. 2015 American Thyroid Association management guidelines for adult patients with thyroid nodules and differentiated thyroid cancer: the American Thyroid Association Guidelines Task Force on Thyroid Nodules and Differentiated Thyroid Cancer. *Thyroid* 2016;26:1-133.
5. Qaseem A, Kansagara D, Lin JS, Mustafa RA, Wilt TJ, Clinical Guidelines Committee of the American College of P. The development of clinical guidelines and guidance statements by the Clinical Guidelines Committee of the American College of Physicians: update of methods. *Ann Intern Med* 2019;170:863-870.
6. Gillespie MB, Walvekar RR, Schaitkin BM, Eisele DW, editors. *Gland-preserving salivary surgery: a problem-based approach*. Cham, Switzerland: Springer International Publishing; 2018.

7. Mandel SJ, Mandel L. Radioactive iodine and the salivary glands. *Thyroid* 2003;13:265-271.
8. Newkirk KA, Ringel MD, Wartofsky L, Burman KD. The role of radioactive iodine in salivary gland dysfunction. *Ear Nose Throat J* 2000;79:460-468.
9. Venturi S, Venturi M. Iodine in evolution of salivary glands and in oral health. *Nutr Health* 2009;20:119-134.
10. Rigler RG, Scanlon PW. Radiation parotitis from radioactive iodine therapy. *Proc Staff Meet Mayo Clin* 1955;30:149-153.
11. La Perle KM, Kim DC, Hall NC, et al. Modulation of sodium/iodide symporter expression in the salivary gland. *Thyroid* 2013;23:1029-1036.
12. Almeida JP, Sanabria AE, Lima EN, Kowalski LP. Late side effects of radioactive iodine on salivary gland function in patients with thyroid cancer. *Head Neck* 2011;33:686-690.
13. Raza H, Khan AU, Hameed A, Khan A. Quantitative evaluation of salivary gland dysfunction after radioiodine therapy using salivary gland scintigraphy. *Nucl Med Commun* 2006;27:495-499.
14. Choi JS, Park IS, Kim SK, Lim JY, Kim YM. Morphometric and functional changes of salivary gland dysfunction after radioactive iodine ablation in a murine model. *Thyroid* 2013;23:1445-1451.
15. Caglar M, Tuncel M, Alpar R. Scintigraphic evaluation of salivary gland dysfunction in patients with thyroid cancer after radioiodine treatment. *Clin Nucl Med* 2002;27:767-771.

16. Kim DW. Ultrasonographic features of the major salivary glands after radioactive iodine ablation in patients with papillary thyroid carcinoma. *Ultrasound Med Biol* 2015;41:2640-2645.
17. Jeong SY, Kim HW, Lee SW, Ahn BC, Lee J. Salivary gland function 5 years after radioactive iodine ablation in patients with differentiated thyroid cancer: direct comparison of pre- and postablation scintigraphies and their relation to xerostomia symptoms. *Thyroid* 2013;23:609-616.
18. Mandel L. Hyposalivation: the roles of radioactive iodine and stapes surgery. *J Oral Maxillofac Surg* 2013;71:e76-80.
19. Choi JS, Lim HG, Kim YM, Lim MK, Lee HY, Lim JY. Usefulness of magnetic resonance sialography for the evaluation of radioactive iodine-induced sialadenitis. *Ann Surg Oncol* 2015;22 Suppl 3:S1007-1013.
20. Mandel SJ, Mandel L. Persistent sialadenitis after radioactive iodine therapy: report of two cases. *J Oral Maxillofac Surg* 1999;57:738-741.
21. Mandel L, Liu F. Salivary gland injury resulting from exposure to radioactive iodine: case reports. *J Am Dent Assoc* 2007;138:1582-1587.
22. Fard-Esfahani A, Mirshekarpour H, Fallahi B, et al. The effect of high-dose radioiodine treatment on lacrimal gland function in patients with differentiated thyroid carcinoma. *Clin Nucl Med* 2007;32:696-699.

23. Zettinig G, Hanselmayer G, Fueger BJ, et al. Long-term impairment of the lacrimal glands after radioiodine therapy: a cross-sectional study. *Eur J Nucl Med Mol Imaging* 2002;29:1428-1432.
24. da Fonseca FL, Yamanaka PK, Mazoti L, Arakawa-Sugueno L, Kato JM, Matayoshi S. Correlation among ocular surface disease, xerostomia, and nasal symptoms in patients with differentiated thyroid carcinoma subjected to radioiodine therapy: a prospective comparative study. *Head Neck* 2017;39:2381-2396.
25. Solans R, Bosch JA, Galofre P, et al. Salivary and lacrimal gland dysfunction (sicca syndrome) after radioiodine therapy. *J Nucl Med* 2001;42:738-743.
26. Morgenstern KE, Vadysirisack DD, Zhang Z, et al. Expression of sodium iodide symporter in the lacrimal drainage system: implication for the mechanism underlying nasolacrimal duct obstruction in I(131)-treated patients. *Ophthalmic Plast Reconstr Surg* 2005;21:337-344.
27. Jonklaas J, Wang H, Esposito G. Salivary function after radioiodine therapy: poor correlation between symptoms and salivary scintigraphy. *Front Endocrinol (Lausanne)* 2015;6:100.
28. Jonklaas J. Nasal symptoms after radioiodine therapy: a rarely described side effect with similar frequency to lacrimal dysfunction. *Thyroid* 2014;24:1806-1814.
29. McCready VR. An unusually high nasal uptake of radioactive iodine during treatment for carcinoma of the thyroid. *Am J Roentgenol Radium Ther Nucl Med* 1966;96:593-595.

30. Norby EH, Neutze J, Van Nostrand D, Burman KD, Warren RW. Nasal radioiodine activity: a prospective study of frequency, intensity, and pattern. *J Nucl Med* 1990;31:52-54.
31. Lang BH, Wong IO, Wong KP, Cowling BJ, Wan KY. Risk of second primary malignancy in differentiated thyroid carcinoma treated with radioactive iodine therapy. *Surgery* 2012;151:844-850.
32. Hirsch D, Shohat T, Gorshtein A, Robenshtok E, Shimon I, Benbassat C. Incidence of nonthyroidal primary malignancy and the association with (131)I treatment in patients with differentiated thyroid cancer. *Thyroid* 2016;26:1110-1116.
33. Sawka AM, Thabane L, Parlea L, et al. Second primary malignancy risk after radioactive iodine treatment for thyroid cancer: a systematic review and meta-analysis. *Thyroid* 2009;19:451-457.
34. Brown AP, Chen J, Hitchcock YJ, Szabo A, Shrieve DC, Tward JD. The risk of second primary malignancies up to three decades after the treatment of differentiated thyroid cancer. *J Clin Endocrinol Metab* 2008;93:504-515.
35. Teng CJ, Hu YW, Chen SC, et al. Use of radioactive iodine for thyroid cancer and risk of second primary malignancy: a nationwide population-based study. *J Natl Cancer Inst* 2015;108:djv314.
36. Silva-Vieira M, Carrilho Vaz S, Esteves S, et al. Second primary cancer in patients with differentiated thyroid cancer: does radioiodine play a role? *Thyroid* 2017;27:1068-1076.

37. Fallahi B, Adabi K, Majidi M, et al. Incidence of second primary malignancies during a long-term surveillance of patients with differentiated thyroid carcinoma in relation to radioiodine treatment. *Clin Nucl Med* 2011;36:277-282.
38. Ko KY, Kao CH, Lin CL, Huang WS, Yen RF. (131)I treatment for thyroid cancer and the risk of developing salivary and lacrimal gland dysfunction and a second primary malignancy: a nationwide population-based cohort study. *Eur J Nucl Med Mol Imaging* 2015;42:1172-1178.
39. Correa NL, de Sa LV, de Mello RC. Estimation of second primary cancer risk after treatment with radioactive iodine for differentiated thyroid carcinoma. *Thyroid* 2017;27:261-270.
40. Marti JL, Jain KS, Morris LG. Increased risk of second primary malignancy in pediatric and young adult patients treated with radioactive iodine for differentiated thyroid cancer. *Thyroid* 2015;25:681-687.
41. Iyer NG, Morris LG, Tuttle RM, Shaha AR, Ganly I. Rising incidence of second cancers in patients with low-risk (T1N0) thyroid cancer who receive radioactive iodine therapy. *Cancer* 2011;117:4439-4446.
42. Clement SC, Peeters RP, Ronckers CM, et al. Intermediate and long-term adverse effects of radioiodine therapy for differentiated thyroid carcinoma--a systematic review. *Cancer Treat Rev* 2015;41:925-934.
43. Henze M, Hittel JP. [Mucoepidermoid carcinoma of the salivary glands after high dosage radiotherapy]. *Laryngorhinootologie* 2001;80:253-256.

44. Rodriguez-Cuevas S, Ocampo LB. A case report of mucoepidermoid carcinoma of the parotid gland developing after radioiodine therapy for thyroid carcinoma. *Eur J Surg Oncol* 1995;21:692.
45. Klubo-Gwiezdzinska J, Van Nostrand D, Burman KD, et al. Salivary gland malignancy and radioiodine therapy for thyroid cancer. *Thyroid* 2010;20:647-651.
46. Saluja K, Butler RT, Pytynia KB, et al. Mucoepidermoid carcinoma post-radioactive iodine treatment of papillary thyroid carcinoma: unique presentation and putative etiologic association. *Hum Pathol* 2017;68:189-192.
47. Khang AR, Cho SW, Choi HS, et al. The risk of second primary malignancy is increased in differentiated thyroid cancer patients with a cumulative (131)I dose over 37 GBq. *Clin Endocrinol (Oxf)* 2015;83:117-123.
48. Rubino C, de Vathaire F, Dottorini ME, et al. Second primary malignancies in thyroid cancer patients. *Br J Cancer* 2003;89:1638-1644.
49. Molenaar RJ, Sidana S, Radivoyevitch T, et al. Risk of hematologic malignancies after radioiodine treatment of well-differentiated thyroid cancer. *J Clin Oncol* 2018;36:1831-1839.
50. Boucai L, Falcone J, Ukena J, et al. Radioactive iodine-related clonal hematopoiesis in thyroid cancer is common and associated with decreased survival. *J Clin Endocrinol Metab* 2018;103:4216-4223.

51. Cho YY, Lim J, Oh CM, et al. Elevated risks of subsequent primary malignancies in patients with thyroid cancer: a nationwide, population-based study in Korea. *Cancer* 2015;121:259-268.
52. Verkooijen RB, Smit JW, Romijn JA, Stokkel MP. The incidence of second primary tumors in thyroid cancer patients is increased, but not related to treatment of thyroid cancer. *Eur J Endocrinol* 2006;155:801-806.
53. Hyer S, Kong A, Pratt B, Harmer C. Salivary gland toxicity after radioiodine therapy for thyroid cancer. *Clin Oncol (R Coll Radiol)* 2007;19:83-86.
54. An YS, Yoon JK, Lee SJ, Song HS, Yoon SH, Jo KS. Symptomatic late-onset sialadenitis after radioiodine therapy in thyroid cancer. *Ann Nucl Med* 2013;27:386-391.
55. Lee SM, Lee JW, Kim SY, Han SW, Bae WK. Prediction of risk for symptomatic sialadenitis by post-therapeutic dual (131)I scintigraphy in patients with differentiated thyroid cancer. *Ann Nucl Med* 2013;27:700-709.
56. Wu JQ, Feng HJ, Ouyang W, et al. Systematic evaluation of salivary gland damage following I-131 therapy in differentiated thyroid cancer patients by quantitative scintigraphy and clinical follow-up. *Nucl Med Commun* 2015;36:819-826.
57. De Luca R, Vicidomini A, Trodella M, Tartaro G, Colella G. Sialoendoscopy: a viable treatment for I(131) induced sialoadenitis. *Br J Oral Maxillofac Surg* 2014;52:641-646.
58. Grewal RK, Larson SM, Pentlow CE, et al. Salivary gland side effects commonly develop several weeks after initial radioactive iodine ablation. *J Nucl Med* 2009;50:1605-1610.

59. Van Nostrand D. Sialoadenitis secondary to ^{131}I therapy for well-differentiated thyroid cancer. *Oral Dis* 2011;17:154-161.
60. Maruoka Y, Baba S, Isoda T, et al. A functional scoring system based on salivary gland scintigraphy for evaluating salivary gland dysfunction secondary to (^{131}I) therapy in patients with differentiated thyroid carcinoma. *J Clin Diagn Res* 2017;11:TC23-TC28.
61. Benn AM, Broadbent JM, Thomson WM. Occurrence and impact of xerostomia among dentate adult New Zealanders: findings from a national survey. *Aust Dent J* 2015;60:362-367.
62. da Silva L, Kupek E, Peres KG. General health influences episodes of xerostomia: a prospective population-based study. *Community Dent Oral Epidemiol* 2017;45:153-159.
63. Kloos RT, Duvuuri V, Jhiang SM, Cahill KV, Foster JA, Burns JA. Nasolacrimal drainage system obstruction from radioactive iodine therapy for thyroid carcinoma. *J Clin Endocrinol Metab* 2002;87:5817-5820.
64. Rosario PW, Calsolari MR. Salivary and lacrimal gland dysfunction after remnant ablation with radioactive iodine in patients with differentiated thyroid carcinoma prepared with recombinant human thyrotropin. *Thyroid* 2013;23:617-619.
65. Schlumberger M, Catargi B, Borget I, et al. Strategies of radioiodine ablation in patients with low-risk thyroid cancer. *N Engl J Med* 2012;366:1663-1673.
66. Iakovou I, Goulis DG, Tsinaslanidou Z, Giannoula E, Katsikaki G, Konstantinidis I. Effect of recombinant human thyroid-stimulating hormone or levothyroxine withdrawal on

salivary gland dysfunction after radioactive iodine administration for thyroid remnant ablation. *Head Neck* 2016;38 Suppl 1:E227-230.

67. Rosario PW, Borges MA, Purisch S. Preparation with recombinant human thyroid-stimulating hormone for thyroid remnant ablation with ¹³¹I is associated with lowered radiotoxicity. *J Nucl Med* 2008;49:1776-1782.

68. Ma C, Xie J, Jiang Z, Wang G, Zuo S. Does amifostine have radioprotective effects on salivary glands in high-dose radioactive iodine-treated differentiated thyroid cancer. *Eur J Nucl Med Mol Imaging* 2010;37:1778-1785.

69. Bohuslavizki KH, Klutmann S, Brenner W, Mester J, Henze E, Clausen M. Salivary gland protection by amifostine in high-dose radioiodine treatment: results of a double-blind placebo-controlled study. *J Clin Oncol* 1998;16:3542-3549.

70. Kim SJ, Choi HY, Kim IJ, et al. Limited cytoprotective effects of amifostine in high-dose radioactive iodine ¹³¹I-treated well-differentiated thyroid cancer patients: analysis of quantitative salivary scan. *Thyroid* 2008;18:325-331.

71. Christou A, Papastavrou E, Merkouris A, Frangos S, Tamana P, Charalambous A. Clinical studies of nonpharmacological methods to minimize salivary gland damage after radioiodine therapy of differentiated thyroid carcinoma: systematic review. *Evid Based Complement Alternat Med* 2016;2016:6795076.

72. Nakada K, Ishibashi T, Takei T, et al. Does lemon candy decrease salivary gland damage after radioiodine therapy for thyroid cancer? *J Nucl Med* 2005;46:261-266.

73. Silberstein EB. Reducing the incidence of ^{131}I -induced sialadenitis: the role of pilocarpine. *J Nucl Med* 2008;49:546-549.
74. Van Nostrand D, Bandaru V, Chennupati S, et al. Radiopharmacokinetics of radioiodine in the parotid glands after the administration of lemon juice. *Thyroid* 2010;20:1113-1119.
75. Nakada K, Satou Y, Tamura M, Tsuruhara R, Sakuma I, Sakurai M. Does lemon candy really reduce total amount of radioactivity passing through salivary glands and ducts? [abstract]. *J Nucl Med* 2013;54:1918.
76. Kulkarni K, Van Nostrand D, Atkins F, Mete M, Wexler J, Wartofsky L. Does lemon juice increase radioiodine reaccumulation within the parotid glands more than if lemon juice is not administered? *Nucl Med Commun* 2014;35:210-216.
77. Upadhyaya A, Zhou P, Meng Z, et al. Radioprotective effect of vitamin E on salivary glands after radioiodine therapy for differentiated thyroid cancer: a randomized-controlled trial. *Nucl Med Commun* 2017;38:891-903.
78. Fallahi B, Beiki D, Abedi SM, et al. Does vitamin E protect salivary glands from ^{131}I radiation damage in patients with thyroid cancer? *Nucl Med Commun* 2013;34:777-786.
79. Son H, Lee SM, Yoon RG, et al. Effect of selenium supplementation for protection of salivary glands from iodine-131 radiation damage in patients with differentiated thyroid cancer. *Hell J Nucl Med* 2017;20:62-70.

80. Liu B, Kuang A, Huang R, et al. Influence of vitamin C on salivary absorbed dose of ¹³¹I in thyroid cancer patients: a prospective, randomized, single-blind, controlled trial. *J Nucl Med* 2010;51:618-623.
81. Kim HW, Ahn BC, Lee SW, Lee J. Effect of parotid gland massage on parotid gland Tc-99m pertechnetate uptake. *Thyroid* 2012;22:611-616.
82. Fox PC, van der Ven PF, Sonies BC, Weiffenbach JM, Baum BJ. Xerostomia: evaluation of a symptom with increasing significance. *J Am Dent Assoc* 1985;110:519-525.
83. Thomson WM, Chalmers JM, Spencer AJ, Williams SM. The Xerostomia Inventory: a multi-item approach to measuring dry mouth. *Community Dent Health* 1999;16:12-17.
84. Cho MA, Ko JY, Kim YK, Kho HS. Salivary flow rate and clinical characteristics of patients with xerostomia according to its aetiology. *J Oral Rehabil* 2010;37:185-193.
85. Pai S, Ghezzi EM, Ship JA. Development of a Visual Analogue Scale questionnaire for subjective assessment of salivary dysfunction. *Oral Surg Oral Med Oral Pathol Oral Radiol Endod* 2001;91:311-316.
86. Aubin-Pouliot A, Delagnes EA, Eisele DW, Chang JL, Ryan WR. The Chronic Obstructive Sialadenitis Symptoms Questionnaire to assess sialendoscopy-assisted surgery. *Laryngoscope* 2016;126:93-99.
87. Kim YM, Choi JS, Hong SB, Hyun IY, Lim JY. Salivary gland function after sialendoscopy for treatment of chronic radioiodine-induced sialadenitis. *Head Neck* 2016;38:51-58.

88. Moreddu E, Baumstarck-Barrau K, Gabriel S, et al. Incidence of salivary side effects after radioiodine treatment using a new specifically-designed questionnaire. *Br J Oral Maxillofac Surg* 2017;55:609-612.
89. Malpani BL, Samuel AM, Ray S. Quantification of salivary gland function in thyroid cancer patients treated with radioiodine. *Int J Radiat Oncol Biol Phys* 1996;35:535-540.
90. Pniak T, Strympl P, Stanikova L, Zelenik K, Matousek P, Kominek P. Sialoendoscopy, sialography, and ultrasound: a comparison of diagnostic methods. *Open Med (Wars)* 2016;11:461-464.
91. Sobrino-Guijarro B, Cascarini L, Lingam RK. Advances in imaging of obstructed salivary glands can improve diagnostic outcomes. *Oral Maxillofac Surg* 2013;17:11-19.
92. Larson AR, Aubin-Pouliot A, Delagnes E, Zheng M, Chang JL, Ryan WR. Surgeon-performed ultrasound for chronic obstructive sialadenitis helps predict sialendoscopic findings and outcomes. *Otolaryngol Head Neck Surg* 2017;157:973-980.
93. Horvath E. Radioiodine-induced salivary gland damage detected by ultrasonography in patients treated for papillary thyroid cancer: RAI activity and risk. *Thyroid* 2019:In Press.
94. Soo Roh S, Wook Kim D, Jin Baek H. Association of xerostomia and ultrasonographic features of the major salivary glands after radioactive iodine ablation for papillary thyroid carcinoma. *AJR Am J Roentgenol* 2016;207:1077-1081.

95. Brozzi F, Rago T, Bencivelli W, et al. Salivary glands ultrasound examination after radioiodine-131 treatment for differentiated thyroid cancer. *J Endocrinol Invest* 2013;36:153-156.
96. Becker M, Marchal F, Becker CD, et al. Sialolithiasis and salivary ductal stenosis: diagnostic accuracy of MR sialography with a three-dimensional extended-phase conjugate-symmetry rapid spin-echo sequence. *Radiology* 2000;217:347-358.
97. Kalinowski M, Heverhagen JT, Rehberg E, Klose KJ, Wagner HJ. Comparative study of MR sialography and digital subtraction sialography for benign salivary gland disorders. *AJNR Am J Neuroradiol* 2002;23:1485-1492.
98. Guggenheimer J, Moore PA. Xerostomia: etiology, recognition and treatment. *J Am Dent Assoc* 2003;134:61-69; quiz 118-119.
99. Villa A, Connell CL, Abati S. Diagnosis and management of xerostomia and hyposalivation. *Ther Clin Risk Manag* 2015;11:45-51.
100. Walter MA, Turtzchi CP, Schindler C, Minnig P, Muller-Brand J, Muller B. The dental safety profile of high-dose radioiodine therapy for thyroid cancer: long-term results of a longitudinal cohort study. *J Nucl Med* 2007;48:1620-1625.
101. Vila PM, Olsen MA, Piccirillo JF, Ogden MA. Rates of sialoendoscopy and sialoadenectomy in 5,111 adults with private insurance. *Laryngoscope* 2019;129:602-606.

102. Delagnes EA, Aubin-Pouliot A, Zheng M, Chang JL, Ryan WR. Sialadenitis without sialolithiasis: prospective outcomes after sialendoscopy-assisted salivary duct surgery. *Laryngoscope* 2017;127:1073-1079.
103. Faure F, Boem A, Taffin C, Badot F, Disant F, Marchal F. [Diagnostic and interventional sialendoscopy]. *Rev Stomatol Chir Maxillofac* 2005;106:250-252.
104. Canzi P, Cacciola S, Capaccio P, et al. Interventional sialendoscopy for radioiodine-induced sialadenitis: quo vadis? *Acta Otorhinolaryngol Ital* 2017;37:155-159.
105. Kim JW, Han GS, Lee SH, Lee DY, Kim YM. Sialoendoscopic treatment for radioiodine induced sialadenitis. *Laryngoscope* 2007;117:133-136.
106. Bhayani MK, Acharya V, Kongkiatkamon S, et al. Sialendoscopy for patients with radioiodine-induced sialadenitis and xerostomia. *Thyroid* 2015;25:834-838.
107. Wu CB, Xi H, Zhou Q, Zhang LM. Sialendoscopy-assisted treatment for radioiodine-induced sialadenitis. *J Oral Maxillofac Surg* 2015;73:475-481.
108. Prendes BL, Orloff LA, Eisele DW. Therapeutic sialendoscopy for the management of radioiodine sialadenitis. *Arch Otolaryngol Head Neck Surg* 2012;138:15-19.
109. Bomeli SR, Schaitkin B, Carrau RL, Walvekar RR. Interventional sialendoscopy for treatment of radioiodine-induced sialadenitis. *Laryngoscope* 2009;119:864-867.
110. Sweeney AR, Davis GE, Chang SH, Amadi AJ. Outcomes of endoscopic dacryocystorhinostomy in secondary acquired nasolacrimal duct obstruction: a case-control study. *Ophthalmic Plast Reconstr Surg* 2018;34:20-25.

111. Jung SK, Kim YC, Cho WK, Paik JS, Yang SW. Surgical outcomes of endoscopic dacryocystorhinostomy: analysis of 1083 consecutive cases. *Can J Ophthalmol* 2015;50:466-470.

Figure Legends

Figure 1. To perform diagnostic and interventional sialendoscopy specialized, miniature sialendoscopes and instruments (as shown) are utilized.

Figure 2a. An endoscopic view of a normal appearing duct.

Figure 2b. An endoscopic view of a strictured duct following radioiodine exposure. The duct is reduced in caliber and exhibits white, fibrotic walls.

Author Manuscript



HED_26417_RAI Figure 1.png



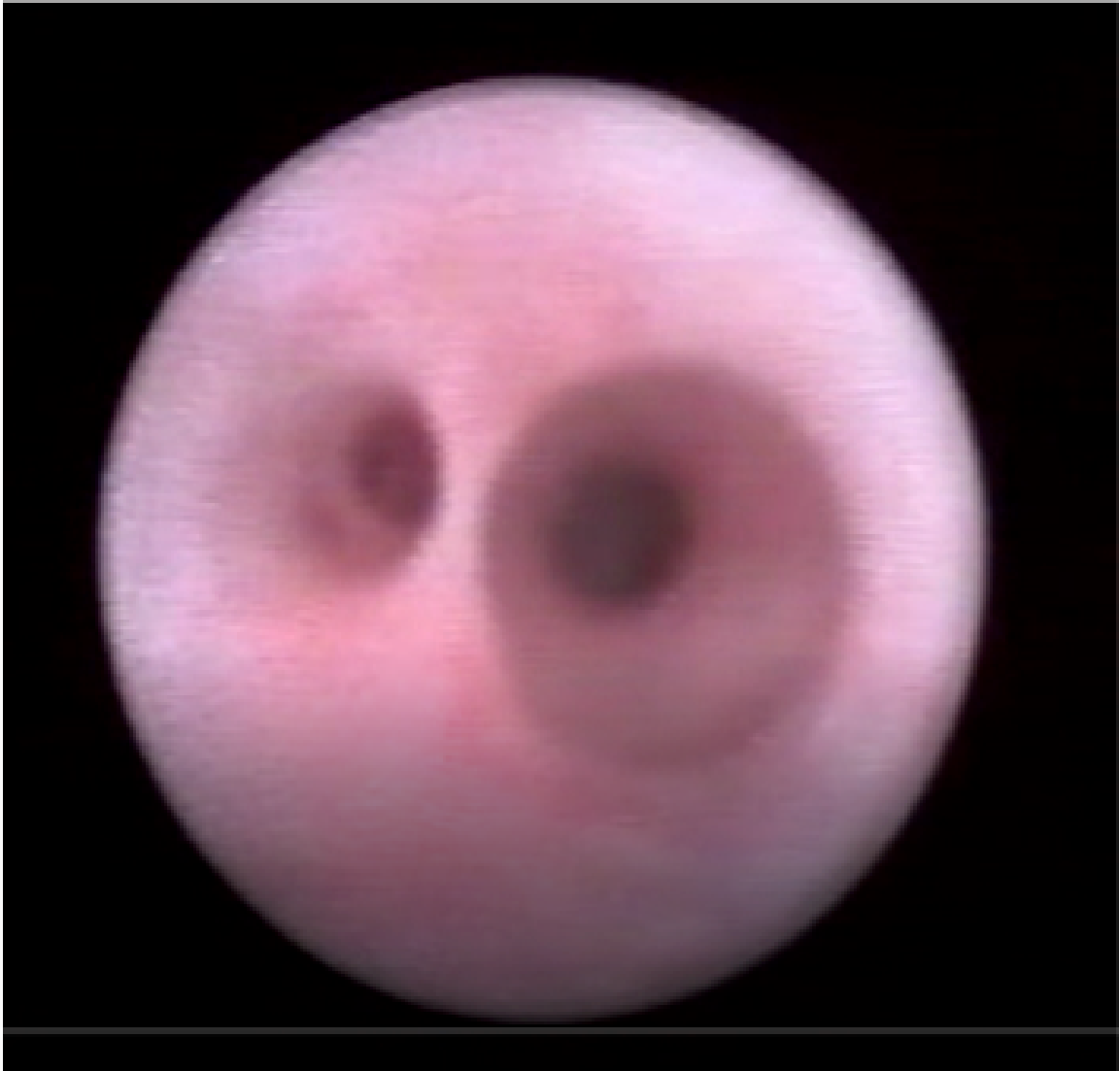

HED_26417_RAI Figure 2a.png



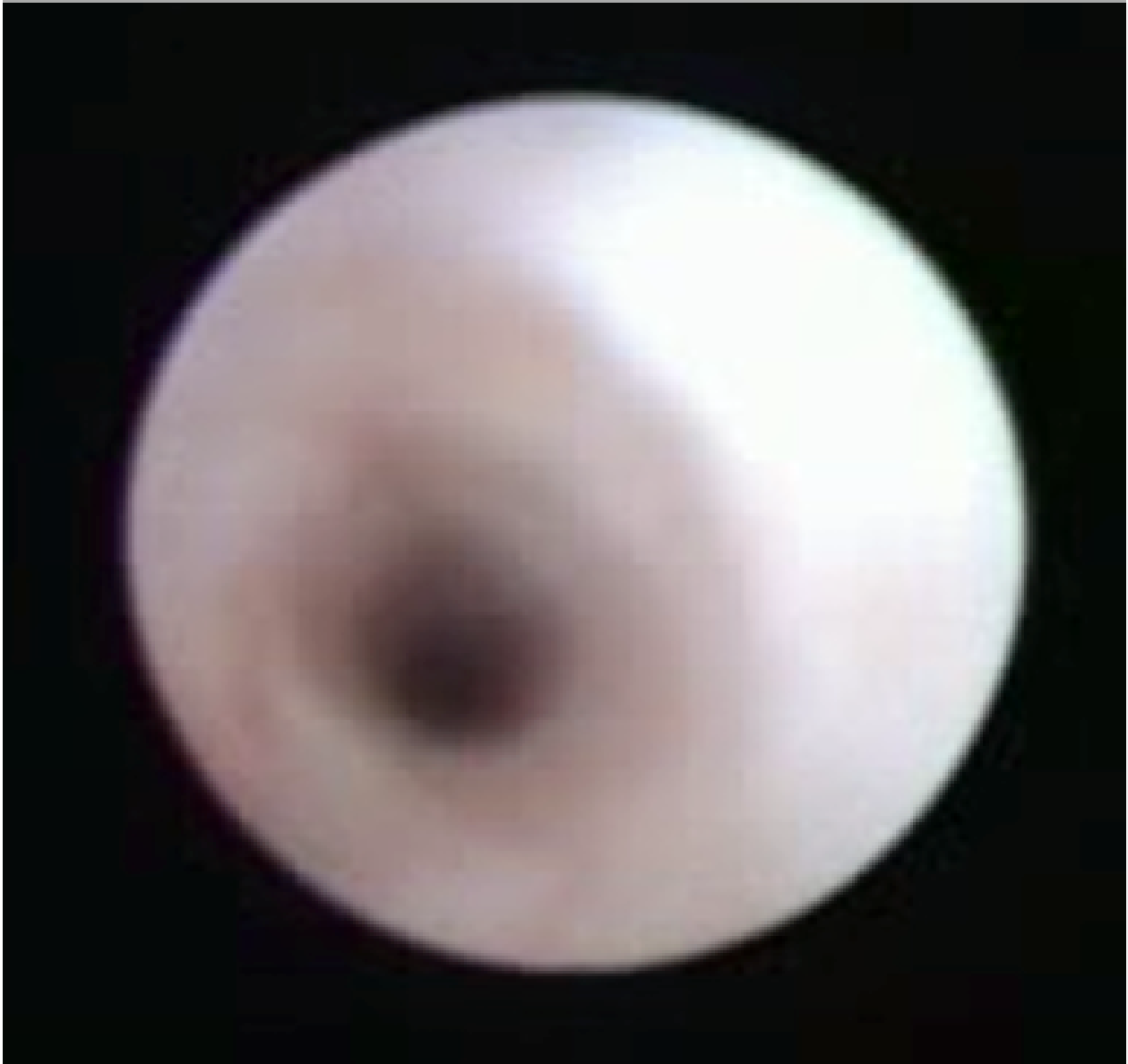

HED_26417_RAI Figure 2b.png

Table 1

Risk Factors for Salivary Gland Dysfunction

RAI dosage > 100 mCi for xerostomia

RAI dosage > 150 mCi for sialadenitis

Use of thyroid hormone withdrawal rather than recombinant TSH for preparation for RAI treatment

Age > 45 years

Shorter intervals between exposures

Medications that induce xerostomia

Comorbid diseases: Sjögren's syndrome, IgG4-related disease, etc...

Ig, immunoglobulin; RAI, radioactive iodine.

Recommendation #1	Given the potential for salivary and lacrimal side effects as well as secondary primary malignancy, patients in whom RAI therapy is being considered should receive pretreatment education regarding the prevalence and nature of these complications. Xerostomia, sialadenitis, dry eyes, epiphora, nasal symptoms and, in rare instances, secondary primary malignancy should be discussed.	Strong recommendation, moderate-quality evidence
Recommendation #2	Physicians should be aware that secondary primary malignancies can be associated, rarely, with the use of RAI and relates to RAI activity and patient age. Given this small but possible risk of a secondary malignancy, including of the salivary glands, kidneys and bone marrow, judicious, evidence-based use of RAI is warranted. In addition, these risks should be considered when determining optimal follow-up.	Weak recommendation, low-quality evidence
Recommendation #3a	Given the association between administered activity of RAI, particularly greater than 100 mCi, and the frequency and severity of side effects, the minimum effective, individualized RAI activity should be utilized. Thyroid remnant ablation with 30mCi of RAI has significantly less risk of inducing complications. Additionally, in thyroid cancer patients whose tumors are considered iodine-refractory, unless efforts at redifferentiation are attempted, RAI use should be avoided.	Strong recommendation, moderate-quality evidence
Recommendation #3b	The use of recombinant TSH rather than thyroid hormone withdrawal to prepare for RAI therapy appears to reduce both the risk of salivary and lacrimal gland complications. This should be considered when determining the optimal protocol for patient RAI preparation.	Weak recommendation, low-quality evidence
Recommendation #3c	Other factors such as age, interval between RAI treatments, factors relating to salivary gland uptake, preexisting salivary gland disease, and xerostomic medication impact the risk of RAI related complications. These should be considered when determining the risk-benefit calculation of RAI treatment for individual patients.	Strong recommendation, low-quality evidence
Recommendation #4a	The use of lemon candies/juice and massage as RAI protectants should be considered. The exact optimal time to start, frequency, duration, and particular sialagogue and method of massage to use remains unclear.	Weak recommendation, moderate-quality evidence
Recommendation #4b	There is insufficient data to recommend the use of other interventions, including the use of amifostine, vitamin E, selenium, or vitamin C as RAI protectants.	Weak recommendation, low-quality evidence
Recommendation #5	In patients experiencing symptoms after RAI exposure timely referral, to an otolaryngologist for salivary gland and an ophthalmologist for nasolacrimal gland dysfunction, is recommended.	Strong recommendation, low-quality evidence
Recommendation #6	Sialendoscopy should be considered in patients with RAI induced salivary gland sialadenitis that has not responded to conservative or medical management or that is recurrent or chronic in nature.	Strong recommendation, low-quality evidence

