

LETTER TO THE EDITOR

Unusual clinical behavior of a very late retinoblastoma relapse in a patient with a germline RB mutation

To the Editor:

Retinoblastoma is the most common pediatric intraocular malignancy with survival rates exceeding 95% utilizing therapies, including systemic chemotherapy, intra-arterial chemotherapy, and local therapies (e.g., focal laser), and in advanced cases, eye enucleation.^{1,2} High-risk features for extra-ocular spread include tumor invasion of the postlaminar optic nerve, choroid, anterior segment or sclera with relapses occurring typically within 2 years of diagnosis.^{1,3,4}

We report a patient with bilateral intraocular retinoblastoma who suffered a systemic relapse after a long-term remission (Figure S2). At the age of 2 months, he was diagnosed with group B (International Intraocular Retinoblastoma Classification [IIRC]) bilateral retinoblastoma harboring a germline intronic *RB1* mutation (Table S1). He was treated on the Children's Oncology Group (COG) ARET0331 protocol with six cycles of systemic carboplatin, vincristine, and focal laser therapy. Due to disease progression, his right eye was enucleated at the age of 12 months. Based on the lack of high-risk histopathology, no additional therapy was administered.

After 8 years of remission, he presented with vague wrist pain and was found to have minimal soft tissue swelling of the wrist. His complete blood count (CBC) and lactate dehydrogenase (LDH) levels were normal. He was evaluated by rheumatology, diagnosed with idiopathic arthritis and started on naproxen therapy with pain relief.

Three months later, he developed worsening leg pain. His physical exam demonstrated a 2 cm left axillary lymph node. His hemoglobin was 10.9 g/dl, platelets 136,000/mm³ and LDH >6000 U/L (undiluted). His bone marrow demonstrated diffuse tumor infiltration by metastatic retinoblastoma confirmed by immunophenotyping and synaptophysin staining. Cytogenetics demonstrated an abnormal karyotype including gains of chromosome 1q, 2p, 6p, and 13q32-34. Positron emission tomography-computed tomography (PET/CT) demonstrated diffuse bony disease with liver and axillary lymph node metastases (Figure 1B). Brain/orbits magnetic resonance imaging (MRI) was negative for central nervous system (CNS) involvement.

He began treatment following the COG ARET0321 protocol for metastatic retinoblastoma with the intention to ultimately proceed to stem cell transplant. The cycle was complicated by tumor lysis syndrome and acute renal failure requiring hemodialysis. His LDH normalized to 275 U/L after peaking at 22,331 U/L (Figure 1A). Tumor restaging demonstrated no evidence of bone marrow disease and near resolution of his metastatic disease on PET scan (Figure 1C). Following the third chemotherapy cycle, there continued to be no residual tumor.

Stem cell transplantation was postponed due to the development of cisplatin-induced thrombotic microangiopathy (TMA).

Eight months following his initial relapse, he developed left eye deviation with a right cerebellar mass found on MRI imaging (Figure 1D) (confirmed to be retinoblastoma following a gross total resection) with spinal metastasis. There continued to be no metastatic disease outside the CNS.

He received craniospinal proton radiation therapy (40 Gy) with daily carboplatin and weekly vincristine, which were ultimately discontinued due to worsening TMA. Palliative therapy was started, and he expired 4 weeks later due to progressive disease. At autopsy, there was no evidence of disease outside the CNS.

Over the past 25 years, four patients at our institution developed metastatic retinoblastoma within 2 years of diagnosis (Table S2). An observational study reported that 402 patients with low-risk features did not develop metastatic disease,⁹ which makes this case unusual as he had low-risk disease at diagnosis.

The marked LDH level in our patient (Figure S1A) reflected the rapid proliferation of the tumor, which likely contributed to its chemosensitivity, resultant tumor lysis syndrome, and acute renal failure.

To characterize the genomic landscape and tumor progression, targeted sequencing was performed on the eye (September 2009), bone marrow (February 2018), and brain (October 2018) (Table S1). The normal deoxyribonucleic acid (DNA) from the eye tissue revealed a germline pathogenic variant in the *RB1* gene, and in all three tumors, biallelic inactivation of *RB1*, acquired by somatic inactivation of the remaining allele through copy-neutral loss of heterozygosity (LOH). A set of high-confidence somatic mutations and copy number changes were present in each of the three tumor samples (Figure 1A, Table S1). Similar to many pediatric neoplasms including retinoblastomas,¹¹⁻¹³ the overall somatic mutation burden in these tumors were low and all the mutations were nonrecurrent with unknown functional impact. Copy number analysis of the primary cancer, biopsied in 2009, demonstrated copy neutral LOH of 13q and losses on 3q. Two metastatic samples, biopsied in 2018, shared these events in the primary cancer, with additional gains on chromosomes 1q, 2p, 6p, 12, and 15. The brain biopsy showed further gains of chromosome 19 and copy loss on 17p (Figure 1A). This is consistent with prior reports of several highly recurrent copy number alterations in retinoblastoma.^{12,13}

One theory to explain tumor dormancy posits that cancer cells may acquire the ability to manipulate the tumor microenvironment and evade the immune system, metastasizing to sanctuary tissues,

A Copy number landscape showing chromosomal changes from initial tumor to different stages of relapse



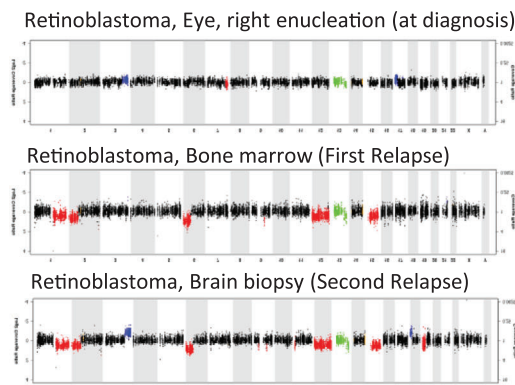

PET/CT imaging at first relapse (B) and following 1 cycle of retrieval chemotherapy (C). MRI Brain and Orbit at second relapse (D)

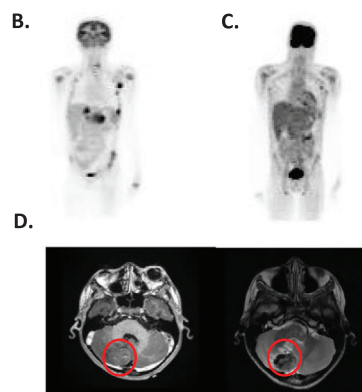

FIGURE 1 (A) Copy number assessment was performed by targeted exome sequencing of matched tumor and normal samples with chromosomal changes at the different stages of relapse compared to the initial tumor. The most notable copy number aberration was uniparental disomy (UPD) of chromosome 13. Germline RB1 mutation in combination with UPD 13 resulted in biallelic inactivation of RB1. On array CGH, there was aneuploidy with additional chromosomal alterations during disease progression. (B) Abnormal fluorodeoxyglucose (FDG) uptake on positron emission tomography-computed tomography (PET/CT) scan demonstrating diffuse bony involvement and uptake in liver, left axillary, and infraclavicular regions. (C) After one cycle of chemotherapy, no abnormal FDG uptake except for minimal left axillary uptake. (D) 3 × 3.2 × 2.5 cm mass lesion in the posteromedial aspect of the right cerebellar hemisphere with associated edema and mass effect

and enter a state of cellular senescence where they are metabolically active, but do not proliferate until stimulated to “reawaken” and divide.^{14–17}

Of the mutations found (Table S1), *CYP21A2*, *CD276*, *FANCD2* are associated with PolyPhen scores predicting for pathogenicity and have been previously reported in tumor migration, invasion, and cell cycle control,^{18–26} possibly playing a role in this patient’s tumor dormancy.

The low burden of somatic mutations supports the notion that tumorigenesis/evasion may be related to another mechanism; however, the observed mutations and their role in tumor dormancy should be further investigated.

ACKNOWLEDGMENTS

Derby for Kids and the Children’s Hospital of Michigan Foundation supported this study. Jeffrey W. Taub is supported by the Ring Screw Textron Endowed Chair. Participating Investigators: James I. Geller, M.D. (Cincinnati Children’s Hospital Medical Center) cared for the patient clinically; Sandeep Sood, M.D. (Division of Neurosurgery, Children’s Hospital of Michigan) cared for the patient clinically.

CONFLICT OF INTEREST

The authors declare that there is no conflict of interest.

Yogindra Persaud¹

Marjilla Seddiq¹

Yi-Mi Wu²

Dan R. Robinson²

Janet Poulik^{3,4}

Deniz Altinok^{5,6}

John D. Roarty⁷

Rajen Mody⁸

Jeffrey W. Taub^{1,5,9}

¹ Division of Hematology/Oncology, Children’s Hospital of Michigan, Detroit, Michigan, USA

² Department of Pathology and Clinical Laboratories, University of Michigan, Ann Arbor, Michigan, USA

³ Division of Pathology, Children’s Hospital of Michigan, Detroit, Michigan, USA

⁴ Department of Pathology, Wayne State University School of Medicine, Detroit, Michigan, USA

⁵ Department of Pediatrics, Wayne State University School of Medicine, Detroit, Michigan, USA

⁶ Department of Radiology, Wayne State University School of Medicine, Detroit, Michigan, USA

⁷ Division of Ophthalmology, Children’s Hospital of Michigan, Detroit, Michigan, USA

⁸ Department of Pediatric Hematology/Oncology, University of Michigan, Ann Arbor, MI, USA

⁹ Department of Pediatrics, Central Michigan University, Mt. Pleasant, Michigan, USA

Correspondence

Jeffrey W. Taub, Division of Pediatric Hematology Oncology, Children’s Hospital of Michigan, 3901 Beaubien St, Detroit, MI 48201, USA.

Email: jtaub@med.wayne.edu

Funding information

Derby for Kids; Children's Hospital of Michigan Foundation; Ring
Screw Texttron Endowed Chair

ORCID

Yogindra Persaud  <https://orcid.org/0000-0001-8266-9434>

Rajen Mody  <https://orcid.org/0000-0001-5574-1779>

Jeffrey W. Taub  <https://orcid.org/0000-0003-2228-3235>

REFERENCES

- Shields CL, Shields JA. Diagnosis and management of retinoblastoma. *Cancer Control*. 2004;11(5):317-327.
- Hu H, Zhang W, Wang Y, et al. Characterization, treatment and prognosis of retinoblastoma with central nervous system metastasis. *BMC Ophthalmol*. 2018;18:107.
- Chantada GL, Dunkel IJ, Antoneli CB, et al. Risk factors for extraocular relapse following enucleation after failure of chemoreduction in retinoblastoma. *Pediatr Blood Cancer*. 2007;49(3):256-260.
- Cicinelli MV, Kaliki S. Orbital relapse of retinoblastoma in patients with high-risk histopathology features. *Ther Adv Ophthalmol*. 2019;11:2515841419844080.
- Kaliki S, Srinivasan V, Gupta A, Mishra DK, Naik MN. Clinical features predictive of high-risk retinoblastoma in 403 Asian Indian patients. *Ophthalmology*. 2015;122(6):1165-1172.
- Honavar SG, Singh AD, Shields CL, et al. Postenucleation adjuvant therapy in high-risk retinoblastoma. *Arch Ophthalmol*. 2002;120(7):923-931.
- Kopelman JE, McLean IW, Rosenberg SH. Multivariate analysis of risk factors for metastasis in retinoblastoma treated by enucleation. *Ophthalmology*. 1987;94(4):371-377.
- Chávez-Barrios P, Eagle RC, Krailo M, et al. Study of unilateral retinoblastoma with and without histopathologic high-risk features and the role of adjuvant chemotherapy: a Children's Oncology Group Study. *J Clin Oncol*. 2019;37(31):2883-2891.
- Kaliki S, Shields CL, Rojanaporn D, et al. High-risk retinoblastoma based on international classification of retinoblastoma: analysis of 519 enucleated eyes. *Ophthalmology*. 2013;120(5):997-1003.
- Chantada GL, de Dávila MT, Fandiño A, et al. Retinoblastoma with low risk for extraocular relapse. *Ophthalmic Genet*. 1999;20(3):133-140.
- Mody RJ, Wu YM, Lonigro RJ, et al. Integrative clinical sequencing in the management of refractory or relapsed cancer in youth. *JAMA*. 2015;314(9):913-925.
- Afshar AR, Pekmezci M, Bloomer MM, et al. Next-generation sequencing of retinoblastoma identifies pathogenic alterations beyond RB1 inactivation that correlate with aggressive histopathologic features. *Ophthalmology*. 2020;127(6):804-813.
- Kooi IE, Mol BM, Massink MP, et al. Somatic genomic alterations in retinoblastoma beyond RB1 are rare and limited to copy number changes. *Sci Rep*. 2016;6:25264.
- Alimirah F, Pulido T, Valdovinos A, et al. Cellular senescence promotes skin carcinogenesis through p38MAPK and p44/42MAPK signaling. *Cancer Res*. 2020;80(17):3606-3619.
- Demaria M, O'Leary MN, Chang J, et al. Cellular senescence promotes adverse effects of chemotherapy and cancer relapse. *Cancer Discov*. 2017;7(2):165-176.
- Neophytou CM, Kyriakou TC, Papageorgis P. Mechanisms of metastatic tumor dormancy and implications for cancer therapy. *Int J Mol Sci*. 2019;20(24):6158.
- Aguirre-Ghiso JA. Models, mechanisms and clinical evidence for cancer dormancy. *Nat Rev Cancer*. 2007;7(11):834-846.
- Tamamori-Adachi M, Koga A, Susa T, et al. DNA damage response induced by etoposide promotes steroidogenesis via GADD45A in cultured adrenal cells. *Sci Rep*. 2018;8:9636.
- Kitawaki Y, Nakamura Y, Kubota-Nakayama F, et al. Tumor microenvironment in functional adrenocortical adenomas: immune cell infiltration in cortisol-producing adrenocortical adenoma. *Hum Pathol*. 2018;77:88-97.
- Paez D, Labonte MJ, Bohanes P, et al. Cancer dormancy: a model of early dissemination and late cancer recurrence. *Clin Cancer Res*. 2011;18(3):645-653.
- Endo H, Inoue M. Dormancy in cancer. *Cancer Sci*. 2019;110:474-480.
- Bulavin DV, Fornace AJ. p38 MAP kinase's emerging role as a tumor suppressor. *Adv Cancer Res*. 2004;92:95-118.
- Picarda E, Ohaegbulam KC, Zang X. Molecular pathways: targeting B7-H3 (CD276) for human cancer immunotherapy. *Clin Cancer Res*. 2016;22(14):3425-3431.
- Xu S, Zhao F, Liang Z, et al. Expression of FANCD2 is associated with prognosis in patients with nasopharyngeal carcinoma. *Int J Clin Exp Pathol*. 2019;12(9):3465-3473.
- Komatsu H, Masuda T, Iguchi T, et al. Clinical significance of FANCD2 gene expression and its association with tumor progression in hepatocellular carcinoma. *Anticancer Res*. 2017;37(3):1083-1090.
- Guo Y, Rehati A, Wu Z, Zhang W, Zhuang P, He F. A novel function of CYP21A2 in regulating cell migration and invasion via Wnt signaling. *Gen Physiol Biophys*. 2020;39(4):373-381.

SUPPORTING INFORMATION

Additional supporting information may be found online in the Supporting Information section at the end of the article.