DR. ALBINO ECCHER (Orcid ID : 0000-0002-9992-5550)
DR. ILARIA GIROLAMI (Orcid ID : 0000-0003-3537-4929)
PROFESSOR GIANCARLO TRONCONE (Orcid ID : 0000-0003-1630-5805)
DR. LIRON PANTANOWITZ (Orcid ID : 0000-0001-8182-5503)

Article type : Review Article

Diagnostic Mesothelioma Biomarkers in Effusion Cytology

Running title: Effusion cytology mesothelioma markers

Albino Eccher[1], Ilaria Girolami[2], Ersilia Lucenteforte[3], Giancarlo Troncone[4], Aldo Scarpa[1], Liron Pantanowitz[5]

[1]Department of Pathology and Diagnostics, University and Hospital Trust of Verona, Verona, Italy

[2]Division of Pathology, Central Hospital Bolzano, Bolzano, Italy

[3]Department of Clinical and Experimental Medicine, University of Pisa, Pisa, Italy

[4]Department of Public Health, University of Naples Federico II, Naples, Italy

[5]Department of Pathology & Clinical Labs, University of Michigan, Ann Arbor, MI, USA

Address correspondence and reprint requests to: Albino Eccher, Department of Diagnostics and Public Health, University and Hospital Trust of Verona, P.le Stefani n. 1; 37126, Verona, Italy. Phone: +390458122161, Fax: +390458122011, e-mail: albino.eccher@aovr.veneto.it

Funding: none.

Conflict of interest: none.

Points for Table of contents

Effusion cytology is often the only available specimen for diagnosis of malignant pleura mesothelioma (MPM), but the cytological features of MPM are not always straightforward as reactive mesothelial cells can have an atypical appearance that overlaps with MPM. There are many biomarkers currently available to aid in the diagnosis of mesothelioma, but since none of these markers is to be relied upon alone, they are best utilized in combination to increase their diagnostic yield.

Abstract

Malignant mesothelioma is a rare malignancy with a bad prognosis whose development is related to asbestos fiber exposure. An increasing role of genetic predisposition has recently been recognized. Pleural biopsy is the gold standard for diagnosis, in which the identification of pleural invasion by atypical mesothelial cell is a major criterion. Pleural effusion is usually the first sign of disease and as such a cytological specimen is often the only or initial specimen available for diagnosis. Given that reactive mesothelial cells may show marked atypia the diagnosis of mesothelioma on cytomorphology alone is very challenging. Cell block preparation is accordingly encouraged as it permits immunohistochemical staining. Traditional markers of mesothelioma such as glucose transporter 1 (GLUT1) and insulin-like growth factor 2 mRNA-binding protein 3 (IMP3) are informative, but difficult to interpret when reactive proliferations aberrantly stain positive. BRCA1 Associated Protein 1 (BAP1) nuclear staining loss is highly specific for mesothelioma, but sensitivity is low in sarcomatoid tumors. Cyclin-dependent kinase inhibitor 2A (CDKN2A)/p16 homozygous deletion, assessed by fluorescence in situ hybridization, is more specific for mesothelioma with better sensitivity, even in the sarcomatoid variant. The surrogate marker methylthioadenosine phosphorylase (MTAP) has been found to demonstrate excellent diagnostic correlation with p16. The aim of this article is to provide an essential appraisal of the literature regarding the diagnostic value of many of these emerging biomarkers for malignant mesothelioma in effusion cytology.

Keywords

Biomarker, cytology, immunohistochemistry, mesothelioma, mesothelium, pleural effusion

Counts: 25 pages, 6619 words (including title page, abstract, main text, references, table and legends), 1 table, 2 figures

Introduction

Malignant mesothelioma arises from the serosal surfaces of the pleural, peritoneal and pericardial cavities.[1] Oncogenesis is related to exposure to asbestos fibers. However, more recently genetic predisposition to mesothelioma has been shown to also play a role.[2,3] Malignant pleural mesothelioma (MPM) is the most frequent mesothelioma encountered and it portends a poor prognosis, with an overall survival of less than 18 months.[1,4] Although considered a rare cancer, the incidence of MPM is increasing and in some European countries a peak is expected in this decade, taking into account the long latency between asbestos exposure and malignancy development. A definitive diagnosis of MPM is usually reached with a tissue biopsy or on surgical resection specimens. However, pleural effusion (PE) is often the first sign of malignancy. Afflicted patients are usually elderly or unfit to tolerate invasive procedures such as thoracoscopic surgery to obtain a diagnostic biopsy. A cytological examination of PF, on the other hand, is far less invasive and can be readily performed.[4,5] In fact, cytology samples are often the only available material to establish a diagnosis. However, the cytological features of MPM are not always straightforward as reactive mesothelial cells can have an atypical appearance that overlaps with MPM. Moreover, the cytologic appearance of MPM in effusions can sometimes be deceptively bland (representative examples of reactive mesothelium and mesothelioma are shown in Figure 1). Not surprisingly, the cytological diagnosis of mesothelioma in pleural effusion material was previously believed to be unreliable, where the published diagnostic sensitivity ranged from 30% to 75%.[6] Today, the availability of immunocytochemistry (ICC) with newer biomarkers has greatly enhanced the diagnostic yield of cytology. Some of these emerging markers are currently recommended in the International Mesothelioma Interest Group guidelines to establish mesothelial lineage and diagnose malignancy.[7,8]

The aim of this review is to summarize the published evidence concerning diagnostic biomarkers to discriminate pleural mesothelioma from reactive benign mesothelium in PE cytology specimens. Given that systematic and formal quantitative analysis of diagnostic performance of single biomarker would require additional and targeted work, this is to be considered a state-of-the-art review in a recognized framework of review methodology.[9] An essential summary of literature evidence on the diagnostic biomarkers is provided in Table 1.

General considerations regarding effusion cytology specimens

Cytological material derived from a PE is often the only available specimen to establish a diagnosis in patients with suspected mesothelioma. Hence, adequate sampling and specimen processing is of paramount importance.[10] The conventional belief that the greater the volume of effusion fluid sent to the laboratory, the higher the likelihood of having a positive cytological diagnosis, has not been firmly supported in the literature.[11] Nevertheless, the availability of large amounts of material can allow for the production of cell blocks with higher cellularity, thereby enabling ICC to be performed, as well as preservation of material for future investigation or biobanking. Mesothelioma guidelines recommend that cell block preparation should be performed whenever possible.[4] Cytology material prepared from effusions is also suitable for molecular studies and accordingly is being increasingly used for the determination of prognostic and predictive markers including those utilized (e.g. CDKN2A/p16) in MPM.[12,13]

Immunohistochemical distinction of mesothelioma from metastatic carcinoma

Given that rarity of mesothelioma, lung carcinoma involving the pleura, which is much more frequent, needs to always be excluded in a patient manifesting with a malignant pleural effusion. The epithelioid subtype of mesothelioma is most likely to mimic carcinoma, which is also the variant most frequently encountered in cytology specimens as it sheds mesothelial malignant cells in the pleural fluid, unlike sarcomatoid mesothelioma which is less prone to this phenomenon. Apart from infrequent subtypes such as mesothelioma with abundant signet ring cells that could aberrantly express markers more typical for an adenocarcinoma,[14,15] several immunohistochemical (IHC) markers are now widely and reliably used to separate mesothelioma from carcinoma or other discohesive malignancies.[14] Current guidelines recommend the use of an IHC panel comprising two mesothelial lineage markers and two epithelial (non-mesothelial) markers.[16] Typical mesothelial lineage markers include calretinin, CK5/6, WT-1 and podoplanin (D2-40), while historical markers of epithelial differentiation include BerEP4, TAG72 (B72.3) and MOC-31.[17] These markers should always be evaluated as part of a panel in combination with other markers. Calretinin and CK5/6 are not entirely specific for mesothelium, and perform best when lung adenocarcinoma is the only entity in the differential diagnosis. Careful consideration should apply to employing D2-40 in settings where there may be a metastasis from a tumor that is also known to express this marker, such as salivary gland neoplasms or squamous cell carcinoma. Given the potential for overlapping staining of

WT-1 with serous ovarian carcinoma the use of this marker may be problematic when routinely working up peritoneal, but not pleural, effusions. A newer marker of mesothelial origin is heart development protein with EGF-like domains 1 (HEG1), which has been shown in recent studies to exhibit higher sensitivity and specificity than calretinin, D2-40 and WT-1 for mesothelial lineage, with 100% specificity for epithelioid mesothelioma and 64–78% sensitivity for sarcomatoid mesothelioma.[18] However, there is currently limited commercial availability of HEG1.[17] While BerEP4 and MOC-31 are highly specific (90-100%) for epithelial lineage and sensitive (85-100%) for adenocarcinoma, they lack sensitivity in carcinomas with sarcomatoid differentiation. Claudin-4 is a relatively newer marker,[17] with increasing consensus that it may be the best epithelial marker for diagnostic use,[19–23] demonstrating up to 92–100% sensitivity and 94–100% specificity for epithelial cells.[22,23]

Soluble biomarkers in effusions

Soluble biomarkers have been extensively investigated for the diagnosis of mesothelioma in high risk groups, such as asbestos exposed populations. The most important soluble markers researched include mesothelin/soluble mesothelin-related peptides (SMRP), fibulin-3 and osteopontin. These markers are usually assessed using an enzyme-linked immunosorbent assay (ELISA) or chemiluminescent immunoassay (CLEIA) that can be performed on serum, plasma or serous effusion samples. Most research was focused on blood samples to develop a rapid diagnostic tool. However, cytology samples collected at the time of thoracentesis for cytological examination could potentially also be used.

Mesothelin is a 40 kDa glycoprotein attached to the cell surface of neoplastic cells in mesothelioma and other cancers. The gene *mesothelin* (*MSLN*) produces a precursor protein that generates both soluble mesothelin (SMRP and C-ERC/mesothelin) and the cytokine megakaryocyte potentiating factor (MPF; also known as N-ERC/mesothelin).[24] Soluble mesothelin is considered one of the most promising markers, and thus far is the only Food and Drug Administration (FDA)-approved biomarker for malignant mesothelioma.[25,26] Cui et al. in 2014 reported mesothelin measurements in pleural effusions from 11 studies showing a pooled sensitivity of 0.79 (0.75-0.83) and specificity of 0.85 (0.83-0.87) and, when compared with serum measurement concluded that this soluble marker is equally effective for the diagnosis of MPM.[27] In another review, however,

Gao et al. reported that mesothelin had unsatisfactory diagnostic performance with poor sensitivity (0.69, CI 0.64- 0.72) albeit high specificity (0.90, CI 0.85-0.94) for MPM.[28]

Additional soluble biomarkers that have been investigated are fibulin-3 and osteopontin, both being extracellular glycoproteins involved in mesothelioma cell migration and proliferation.[29,30] Fibulin-3 is reported to be unsatisfactory for diagnostic use,[24] but this was based largely on studies using plasma or serum specimens. Ren et al. reported a pooled sensitivity of 0.73 (0.54-0.86) and specificity of 0.80 (0.60-0.91) for fibulin-3 in pleural effusions, but these data are derived from only a small number of studies.[31] Studies evaluating the diagnostic role of osteopontin has thus far dealt only with blood levels.[32]

Finally, methods such as detection of cell-free DNA in body fluids and circulating tumor cells (CTCs) are increasingly studied.[33] Antigens are detected in CTCs and appears to be able to reveal presence of malignant cells, but with most of applications to early discover of metastasis.[34] Next generation sequencing (NGS) appears to be the most promising technique to detect molecular alterations diagnostic of malignancy, with potential future application also to MPM.[33]

General immunohistochemical markers for mesothelioma

Several IHC markers have been investigated to discriminate between mesothelioma and atypical reactive mesothelium. They include epithelial membrane antigen (EMA), p53, desmin, glucose transporter-1 (GLUT1) and insulin-like grow factor II mRNA-binding protein 3 (IMP3). As reported by Churg et al.,[35] these markers work well “in a statistical sense” because while a significantly greater proportion of mesotheliomas stain positively with these markers (the reverse applies to desmin), a larger quota of benign mesothelial lesions also stain “wrong” with these markers, thus reducing their diagnostic utility.[35]

In a meta-analysis of 24 studies including 969 mesothelioma patients and 1080 patients with reactive mesothelial cells, Zhong et al. showed that GLUT1 has a pooled sensitivity and specificity of 0.73 (0.62-0.81) and 0.95 (0.91-0.98), respectively.[36] These authors concluded that the diagnostic performance of GLUT1 is high both in histology and cytology specimens, with high diagnostic odds ratio and high positive likelihood ratio, but low negative likelihood ratio not low enough to exclude a diagnosis. This implies that GLUT1 is useful and informative only when positive, as the absence of staining does not exclude

malignancy.[24] IMP3 is reported to have a higher specificity and sensitivity, ranging from 37% to 94%.[24] However, the number of studies evaluating this marker is lower, especially those regarding stain performance in cytology material.[37,38] Nonetheless, IMP3 is not affected by high background staining as occurs with GLUT1. Using the aforementioned markers in combination can improve their diagnostic yield.[39] Employing such panels of IHC stains is usually easier to perform and assess when one marker has nuclear staining and others show membranous/cytoplasmatic positivity, or they are visualized with different detection systems. Moreover, GLUT1 is available both as monoclonal and polyclonal antibody, while the most commonly used IMP3 clone in cytological specimen is clone 69.1; furthermore, in comparison with GLUT1, IMP3 has the advantage not to stain red blood cells, thus being perceived as "cleaner".

BRCA-associated protein 1 (BAP1)

BAP1 is a tumor suppressor gene located at chromosome 3p21.1 that encodes a nuclear deubiquitinating enzyme that regulates several cellular functions such as chromatin remodeling, cellular differentiation, DNA damage response, growth suppression and apoptosis. Germline mutations of BAP1 cause a reduced level of the active protein, leading to the accumulation of genetic mutations and ultimately malignancy.[40,41] Carriers of these germline mutations are more prone to several types of cancer, most commonly uveal melanoma, and BAP1 loss detected with IHC has been shown to be concordant with a genetic mutation.[42] BAP1 loss has emerged in recent years as a virtually 100% specific marker of malignancy in mesothelial proliferations.[17,43] However, BAP1 is also somewhat insensitive, with studies showing 50-65% sensitivity in pleural mesotheliomas, with higher percentages in the epithelioid subtype, intermediate results in biphasic tumors, and a very low diagnostic yield in sarcomatoid mesotheliomas. Recent systematic reviews confirm the high specificity of this marker. Wang et al. in 2017 reported a pooled specificity of 0.96 (0.89-0.99) and sensitivity of 0.58 (0.50-0.65),[44] compared to the review by Mlika et al. who reported a specificity and sensitivity of 0.957 (0.939-0.971) and 0.547 (0.512-0.716), respectively.[45]

BAP1 loss (i.e. negative nuclear immunoreactivity) is highly specific not only in the differential diagnosis between mesothelioma and reactive atypical mesothelium, but also with metastatic malignancy involving serous cavities. Of note, other malignancies such as renal cell carcinoma and melanoma can also have BAP1 loss. In a recent review by

Chapel et al.,[17] there is a preponderance of evidence indicating that BAP1 loss is highly specific for mesothelioma and that it can be accurately assessed in cell block preparations. However, some studies have reported not so high specificity of this marker in cytology specimens,[46] and further data are needed on sensitivity in various subtypes of mesothelioma. Indeed, most of evidence points towards a high specificity of BAP1 for the diagnosis of malignant mesothelioma both against reactive atypical mesothelial cells and against metastatic malignancy, but some contradictory results are reported, and sensitivity appears to depend greatly to mesothelioma subtype.[43] The far most used clone is clone C4 by Cell Marque, and it has been noted that alcohol fixative tend to leach antigen, while formalin fixation is more reliable.[43] BAP1 is ideally considered lost when tumor nuclear staining is absent in the presence of a positive internal control, which may not always be present in scant cytology samples (representative example of BAP loss is shown in Figure 2). Cytoplasmic-only staining may be seen in a subset of cases, but is still considered BAP1 loss for diagnostic purposes.[17,43] To improve diagnostic yield, it is recommended that BAP1 be used in combination with other markers.[43,47–49] To that end, a 117-gene expression panel, based on Nanostring technology, able to differentiate epithelioid MPM from mesothelial reactive hyperplasia in pleural tissues better than BAP and p16 has been proposed.[47]

Enhancer of Zeste Homolog 2 (EZH2)

EZH2 is a component of a nuclear repressive complex that plays a central role in the epigenetic suppression of gene expression through polymethylation of specific histone residues. Overexpression of EZH2 is reported in several malignancies, and a link with a loss of the BAP1 gene suggests a role in mesothelioma development and progression.[50] EZH2 staining is nuclear which allows it to be easily used in combination with other membranous/cytoplasmic markers. The first two reports of EZH2 involved tissue specimens and showed a sensitivity of 45% with 100% specificity if used alone to discriminate malignant mesothelioma from reactive atypical mesothelium,[51] and a sensitivity of 90% with 100% specificity when used in combination with BAP1 loss.[52] More recent data evaluating its application on cell blocks revealed a sensitivity of 45% with 100% specificity for EZH2 alone, while a combination of EZH2 with other markers (BAP1, MTAP or p16 FISH) increased sensitivity to 77.5%, reaching 87.5% when three markers were used.[53] However, the degree of EZH2 overexpression appears not to be uniform among mesothelioma cases and showed expression in up to 30% of reactive cases.[53]

EZH2 should perhaps be considered a marker of malignancy and not specifically of mesothelioma, given its overexpression in other metastatic effusions.[54–56] Hence, EZH2 is to be used only to support the diagnosis of mesothelioma when a mesothelial lineage has already been established.[17]

5-hydroxymethylcytosine (5-hmC)

5-hmC is a modified nucleotide produced from 5-methylcytosine by a DNA hydroxylase as the first step of DNA demethylation. The role of 5-hmC in the tumorigenesis of mesothelioma is a relatively recent discovery. Its diagnostic use for pleural mesothelioma has only been reported in histological specimens.[57] Staining interpretation is similar to that of BAP1, with loss of nuclear staining being described in more than 50% of nuclei in the presence of an internal control.[57] Studies on cytology specimens are anticipated.

FISH for p16 homozygous deletion

CDKN2A/p16 is a cell cycle suppressor gene located at chromosome 9p21 within a cluster of genes. The down-regulation or loss of CDKN2A/p16 expression is thought to result in enhanced or aberrant proliferation. Homozygous deletion occurs commonly in all MPM subtypes: sarcomatoid (67–100%), biphasic (69–95%) and epithelioid (48–70%).[58] Detection of homozygous deletion (HD) is more accurate by fluorescence in situ hybridization (FISH) than IHC and can be performed accurately on both cytology and histological specimens.[59–62] When identified in biphasic MPM, the HD of CDKN2A/p16 is present in both components.[63] CDKN2A/p16 HD is considered to be as highly specific as BAP1 loss for malignancy in mesothelial proliferations. Unfortunately, it has the same unsatisfactory sensitivity (0.48-0.88) for the diagnosis of mesothelioma, which is slightly higher (up to 0.80-1.00) for sarcomatoid mesothelioma.[17,61,64]

In contrast to BAP1 loss, HD of CDKN2A/p16 is common in other cancers thereby rendering this marker ineffective on its own to separate MPM from metastatic carcinomas.[16] The only published systematic study on the diagnostic performance of CDKN2A/p16 dates back to 2012.[65] Since then, more recent literature points towards high specificity for this marker, with highly variable sensitivity.[43] As reported by Churg et al. in a recent review,[43] several studies evaluating the performance of this ancillary test in cytology material all confirmed high specificity and variable sensitivity.[47,66,67] An unequivocal cut-off for HD definition has not been established.[68] Studies to date have used cut-offs of

percentage of nuclei showing HD ranging from 10% to 15%.[66,69] This is in line with intrinsic technical issue of so-called "truncation artifact", the rate of spurious apparent HD due to large size of mesothelial cells, and consequently a number of at least 5 or 100 mesothelial cells is to be assessed in the sample. This is easier in histological specimen, but can be more challenging in cytological specimen with background inflammatory cells and cellular debris, requiring careful selection and pathologist's expertise in reading FISH.[43] CDKN2A/p16 HD by FISH is used mostly as a second-line test to confirm the diagnosis of MPM.[4,8,17] Both loss of CDKN2A/p16 protein expression by IHC and HD by FISH also appear to be associated with an adverse prognosis in MPM.[70]

Methylthioadenosine phosphorylase (MTAP)

There has been much interest in identifying an IHC surrogate for CDKN2A/p16 HD detection via FISH which would be more readily available, less expensive and easier to perform. Given that the cluster of genes involved in locus 9p21 deletion also incorporates the *methylthioadenosine phosphorylase* (MTAP) gene, the product of this gene has been extensively investigated as a surrogate of p16 HD with FISH. MTAP evaluation by IHC has shown high concordance with FISH studies and appears to carry a similar diagnostic profile, with high specificity and variable sensitivity (0.45-0.65).[17] Most MTAP studies employed cases involving cell blocks,[71–74] which differs from studies on BAP1 and p16 IHC where there was a preponderance of histology samples. More than one clone is available and this marker is reported to work better with formalin fixation rather than alcohol fixation, as other IHC markers.[43] Some authors recommend using MTAP by IHC as an adjunctive marker to be performed in cases of retained BAP1 expression, thus reserving FISH analysis only for more challenging cases.[17,43]

Potential role of miRNAs

MicroRNAs are short, non-coding RNAs of approximately 22 nucleotides that act as post-transcriptional regulators in physiological and pathological processes, including cancer. A differential expression of miRNAs in cancer tissues of different origins has been described, confirming their role in multiple aspects of cancer pathogenesis, ranging from tumor establishment to progression, metastasis and resistance to therapies. Hence, they have a potential role as important diagnostic and prognostic biomarkers.[75–77] Most studies have investigated miRNAs in cell lines, histological samples or blood specimens,[76] and only a few studies have explored the diagnostic potential of miRNAs in pleural effusions.[78–80]

Micolucci et al.[81] report that a panel of circulating miRNAs (miR126-3p, miR-103a-3p, and miR-625-3p) and a panel of tissue miRNAs (miR-16-5p, miR-126-3p, miR-143-3p, miR-145-5p, miR-192-5p, miR-193a-3p, miR-200b-3p, miR-203a-3p, and miR-652-3p) were deregulated in MPM, thus constituting a potential signature with diagnostic value. Cappellesso et al. found that the miRNAs miR-19a, miR-19b, miR-21, and miR-126 were deregulated in cytology specimens of 29 mesotheliomas in comparison with 24 reactive atypical mesothelial cases, and that single miRNAs showed an area under the curve (AUC) ranging from 0.68-0.79, concluding that these miRNAs could be used as diagnostic markers of MPM, especially given that their sensitivity and specificity was greater than 0.80.[78] Birnie et al. found another pool of miRNAs (miR-210, miR-143, miR-200c and miR-139-5p) to be useful in the diagnosis of MPM, but their control group was comprised of both lung adenocarcinoma and benign disease.[80]

A search for informative miRNAs requires extensive investigation of publicly available microarray data sets. An agreement on the best pool of miRNAs for the identification of MPM is still lacking.[75] Moreover, it has hard to draw conclusions because many of these studies are highly heterogenous with respet to specimen studied, study design and inclusion of different control cases (e.g. non-MPM cancer patients versus healthy subjects versus asbestos-related non-cancer disease patients), thus leading to potential misinterpretation of results and preclusion of a systematic meta-analysis of the findings.[75,82] It is foreseeable, however, that in the near future even more studies with better design and focused on PE material will be performed, given that miRNAs are highly persistent and well preserved in cytology specimens.[82–84] It is also possible to retrieve miRNAs from cytology samples even 10 years after slide preparation and to isolate miRNAs from the exosome in the acellular component of a PE. For such tests to be successful, it is of great importance to assure optimal handling of the cytology material from collection, to slide or cell block preparation, and storage for future potential analysis.[82,85]

Conclusion

Serous effusion cytology samples are often the first and unique material available to diagnose mesothelioma. Rendering a diagnosis of MPM on cytomorphological grounds alone is very challenging, especially when reactive atypical mesothelial cells are present. The production of cell blocks is now encouraged by several guidelines in the diagnostic

work-up of MPM cases, as it allows for easier performance of biomarker assessment and specimen storage. Several ICC and IHC markers are now available to help differentiate malignant versus reactive atypical mesothelium. Some of these biomarkers (e.g. BAP1 and p16 homozygous deletion with FISH) are accepted by international guidelines to be incorporated within routine diagnostic panels. Importantly, all of these markers have been shown to be reliable in cell block preparations. However, while newer biomarkers such as BAP1, p16 and MTAP all have a diagnostic profile of high specificity, they still harbor unsatisfactory sensitivity, particularly for some mesothelioma subtypes. Historical biomarkers of malignancy in mesothelial proliferations such as GLUT1 and IMP3 are still used, but are informative only when positive. All these markers are available for clinical use, with slightly different proposed diagnostic workflows, while other markers such as EZH2 and 5-hmC are still to be extensively investigated before entering routine use. Systematic appraisal of the literature regarding the diagnostic performance of MPM for many of these biomarkers are still sparse and heterogeneous, comprised mostly of studies dealing with histological samples, and fail to perform subgroup analysis. Pleural effusion specimens also offer the possibility to detect soluble biomarkers of mesothelioma, with mesothelin/SMRP being the most extensively studied. Consideration should be given to storing effusion samples for future analysis with new potential biomarkers such as specific miRNAs. However, the best miRNA panel has yet to be fully established. Finally, it appears there are many biomarkers currently available to aid in the diagnosis of mesothelioma, but since none of these markers is to be relied upon alone, they are best utilized in combination to increase their diagnostic yield.

References

1. Robinson BW, Musk AW, Lake RA. Malignant mesothelioma. *Lancet*. 2005;366(9483):397-408. doi:10.1016/S0140-6736(05)67025-0
2. Cheung M, Talarchek J, Schindeler K, et al. Further evidence for germline BAP1 mutations predisposing to melanoma and malignant mesothelioma. *Cancer Genet*. 2013;206(5):206-210. doi:10.1016/j.cancergen.2013.05.018
3. Cadby G, Mukherjee S, Musk AW (Bill), et al. A genome-wide association study for malignant mesothelioma risk. *Lung Cancer*. 2013;82(1):1-8. doi:10.1016/j.lungcan.2013.04.018

4. Scherpereel A, Opitz I, Berghmans T, et al. ERS/ESTS/EACTS/ESTRO guidelines for the management of malignant pleural mesothelioma. *Eur Respir J*. 2020;55(6). doi:10.1183/13993003.00953-2019
5. Woolhouse I, Bishop L, Darlison L, et al. British Thoracic Society Guideline for the investigation and management of malignant pleural mesothelioma. *Thorax*. 2018;73(Suppl 1):i1-i30. doi:10.1136/thoraxjnl-2017-211321
6. Henderson DW, Reid G, Kao SC, van Zandwijk N, Klebe S. Challenges and controversies in the diagnosis of mesothelioma: Part 1. Cytology-only diagnosis, biopsies, immunohistochemistry, discrimination between mesothelioma and reactive mesothelial hyperplasia, and biomarkers. *J Clin Pathol*. 2013;66(10):847-853. doi:10.1136/jclinpath-2012-201303
7. Husain AN, Colby T, Ordonez N, et al. Guidelines for Pathologic Diagnosis of Malignant Mesothelioma: 2012 Update of the Consensus Statement from the International Mesothelioma Interest Group. *Arch Pathol Lab Med*. 2013;137(5):647-667. doi:10.5858/arpa.2012-0214-OA
8. Churg A, Nabeshima K, Ali G, Bruno R, Fernandez-Cuesta L, Galateau-Salle F. Highlights of the 14th international mesothelioma interest group meeting: Pathologic separation of benign from malignant mesothelial proliferations and histologic/molecular analysis of malignant mesothelioma subtypes. *Lung Cancer*. 2018;124:95-101. doi:10.1016/j.lungcan.2018.07.041
9. Grant MJ, Booth A. A typology of reviews: an analysis of 14 review types and associated methodologies. *Heal Inf Libr J*. 2009;26(2):91-108. doi:10.1111/j.1471-1842.2009.00848.x
10. Rooper LM, Ali SZ, Olson MT. A minimum fluid volume of 75 mL is needed to ensure adequacy in a pleural effusion: A retrospective analysis of 2540 cases. *Cancer Cytopathol*. 2014;122(9):657-665. doi:10.1002/cncy.21452
11. Porcel JM. Diagnosis and characterization of malignant effusions through pleural fluid cytological examination. *Curr Opin Pulm Med*. 2019;25(4):362-368. doi:10.1097/MCP.0000000000000593
12. Siddiqui MT. Serous cavity fluids: Momentum, molecules, markers… and more! *Cancer Cytopathol*. 2020;128(6):381-383. doi:10.1002/cncy.22255
13. Siddiqui MT, Schmitt F, Churg A. Proceedings of the American Society of Cytopathology companion session at the 2019 United States and Canadian Academy of Pathology Annual meeting, part 2: effusion cytology with focus on

theranostics and diagnosis of malignant mesothelioma. *J Am Soc Cytopathol*. 2019;8(6):352-361. doi:10.1016/j.jasc.2019.07.005

14. Monaco S, Mehrad M, Dacic S. Recent Advances in the Diagnosis of Malignant Mesothelioma. *Adv Anat Pathol*. 2018;25(1):24-30. doi:10.1097/PAP.0000000000000180
15. Nottegar A, Tabbò F, Luchini C, et al. Pulmonary Adenocarcinoma With Enteric Differentiation. *Appl Immunohistochem Mol Morphol*. Published online October 2016:1. doi:10.1097/PAI.0000000000000440
16. Husain, AN, Colby, T V., Ordóñez, NG, et al. Guidelines for Pathologic Diagnosis of Malignant Mesothelioma 2017 Update of the Consensus Statement From the International Mesothelioma Interest Group. *Arch Pathol Lab Med*. 2018;142(1):89-108. doi:10.5858/arpa.2017-0124-RA
17. Chapel DB, Schulte JJ, Husain AN, Krausz T. Application of immunohistochemistry in diagnosis and management of malignant mesothelioma. *Transl Lung Cancer Res*. 2020;9(S1):S3-S27. doi:10.21037/tlcr.2019.11.29
18. Tsuji S, Washimi K, Kageyama T, et al. HEG1 is a novel mucin-like membrane protein that serves as a diagnostic and therapeutic target for malignant mesothelioma. *Sci Rep*. 2017;7(1):45768. doi:10.1038/srep45768
19. Vojtek M, Walsh MD, Papadimos DJ, Shield PW. Claudin-4 immunohistochemistry is a useful pan-carcinoma marker for serous effusion specimens. *Cytopathology*. 2019;30(6):614-619. doi:10.1111/cyt.12765
20. Oda T, Ogata S, Kawaguchi S, et al. Immunocytochemical utility of claudin-4 versus those of Ber-EP4 and MOC-31 in effusion cytology. *Diagn Cytopathol*. 2016;44(6):499-504. doi:10.1002/dc.23476
21. Jo VY, Cibas ES, Pinkus GS. Claudin-4 immunohistochemistry is highly effective in distinguishing adenocarcinoma from malignant mesothelioma in effusion cytology. *Cancer Cytopathol*. 2014;122(4):299-306. doi:10.1002/cncy.21392
22. Chaouche-Mazouni S, Scherpereel A, Zaamoum R, et al. Claudin 3, 4, and 15 expression in solid tumors of lung adenocarcinoma versus malignant pleural mesothelioma. *Ann Diagn Pathol*. 2015;19(4):193-197. doi:10.1016/j.anndiagpath.2015.03.007
23. Facchetti F, Lonardi S, Gentili F, et al. Claudin 4 identifies a wide spectrum of epithelial neoplasms and represents a very useful marker for carcinoma versus mesothelioma diagnosis in pleural and peritoneal biopsies and effusions. *Virchows*

Arch. 2007;451(3):669-680. doi:10.1007/s00428-007-0448-x

24. Bruno R, Alì G, Fontanini G. Molecular markers and new diagnostic methods to differentiate malignant from benign mesothelial pleural proliferations: a literature review. *J Thorac Dis*. 2018;10(Suppl 2):S342-S352. doi:10.21037/jtd.2017.10.88
25. Creaney J, Sneddon S, Dick IM, et al. Comparison of the diagnostic accuracy of the MSLN gene products, mesothelin and megakaryocyte potentiating factor, as biomarkers for mesothelioma in pleural effusions and serum. *Dis Markers*. 2013;35(2):119-127. doi:10.1155/2013/874212
26. Creaney J, Dick IM, Meniawy TM, et al. Comparison of fibulin-3 and mesothelin as markers in malignant mesothelioma. *Thorax*. 2014;69(10):895-902. doi:10.1136/thoraxjnl-2014-205205
27. Cui A, Jin X-G, Zhai K, Tong Z-H, Shi H-Z. Diagnostic values of soluble mesothelin-related peptides for malignant pleural mesothelioma: updated meta-analysis. *BMJ Open*. 2014;4(2):e004145. doi:10.1136/bmjopen-2013-004145
28. Gao R, Wang F, Wang Z, et al. Diagnostic value of soluble mesothelin-related peptides in pleural effusion for malignant pleural mesothelioma: An updated meta-analysis. *Medicine (Baltimore)*. 2019;98(14):e14979. doi:10.1097/MD.0000000000014979
29. Pei D, Li Y, Liu X, et al. Diagnostic and prognostic utilities of humoral fibulin-3 in malignant pleural mesothelioma: Evidence from a meta-analysis. *Oncotarget*. 2017;8(8):13030-13038. doi:10.18632/oncotarget.14712
30. Ohashi R, Tajima K, Takahashi F, et al. Osteopontin modulates malignant pleural mesothelioma cell functions in vitro. *Anticancer Res*. 2009;29(6):2205-2214. http://www.ncbi.nlm.nih.gov/pubmed/19528482
31. Ren R, Yin P, Zhang Y, et al. Diagnostic value of fibulin-3 for malignant pleural mesothelioma: A systematic review and meta-analysis. *Oncotarget*. 2016;7(51):84851-84859. doi:10.18632/oncotarget.12707
32. Lin H, Shen Y-C, Long H-Y, et al. Performance of osteopontin in the diagnosis of malignant pleural mesothelioma: a meta-analysis. *Int J Clin Exp Med*. 2014;7(5):1289-1296. http://www.pubmedcentral.nih.gov/articlerender.fcgi?artid=PMC4073746
33. Pinto D, Schmitt F. Current applications of molecular testing on body cavity fluids. *Diagn Cytopathol*. Published online March 2020. doi:10.1002/dc.24410
34. Kuwata T, Yoneda K, Mori M, et al. Detection of Circulating Tumor Cells (CTCs) in

Malignant Pleural Mesothelioma (MPM) with the “Universal” CTC-Chip and An Anti-Podoplanin Antibody NZ-1.2. *Cells*. 2020;9(4):888. doi:10.3390/cells9040888

35. Churg A, Sheffield BS, Galateau-Salle F. New Markers for Separating Benign From Malignant Mesothelial Proliferations: Are We There Yet? *Arch Pathol Lab Med*. 2016;140(4):318-321. doi:10.5858/arpa.2015-0240-SA
36. Zhong S-C, Ao X-J, Yu S-H. Diagnostic value of GLUT-1 in distinguishing malignant mesothelioma from reactive mesothelial cells: a meta-analysis. *Biomarkers*. 2020;25(2):157-163. doi:10.1080/1354750X.2020.1714735
37. Ikeda K, Tate G, Suzuki T, Kitamura T, Mitsuya T. IMP3/L523S, a novel immunocytochemical marker that distinguishes benign and malignant cells: the expression profiles of IMP3/L523S in effusion cytology. *Hum Pathol*. 2010;41(5):745-750. doi:10.1016/j.humpath.2009.04.030
38. Hanley KZ, Facik MS, Bourne PA, et al. Utility of anti-L523S antibody in the diagnosis of benign and malignant serous effusions. *Cancer*. 2008;114(1):49-56. doi:10.1002/cncr.23254
39. Kuperman M, Florence RR, Pantanowitz L, Visintainer PF, Cibas ES, Otis CN. Distinguishing benign from malignant mesothelial cells in effusions by Glut-1, EMA, and Desmin expression: an evidence-based approach. *Diagn Cytopathol*. 2013;41(2):131-140. doi:10.1002/dc.21800
40. Yu H, Pak H, Hammond-Martel I, et al. Tumor suppressor and deubiquitinase BAP1 promotes DNA double-strand break repair. *Proc Natl Acad Sci*. 2014;111(1):285-290. doi:10.1073/pnas.1309085110
41. Ismail IH, Davidson R, Gagné J-P, Xu ZZ, Poirier GG, Hendzel MJ. Germline mutations in BAP1 impair its function in DNA double-strand break repair. *Cancer Res*. 2014;74(16):4282-4294. doi:10.1158/0008-5472.CAN-13-3109
42. Righi L, Duregon E, Vatrano S, et al. BRCA1-Associated Protein 1 (BAP1) Immunohistochemical Expression as a Diagnostic Tool in Malignant Pleural Mesothelioma Classification: A Large Retrospective Study. *J Thorac Oncol Off Publ Int Assoc Study Lung Cancer*. 2016;11(11):2006-2017. doi:10.1016/j.jtho.2016.06.020
43. Churg A, Naso JR. The Separation of Benign and Malignant Mesothelial Proliferations: New Markers and How to Use Them. *Am J Surg Pathol*. Published online August 2020. doi:10.1097/PAS.0000000000001565
44. Wang L-M, Shi Z-W, Wang J-L, et al. Diagnostic accuracy of BRCA1-associated

protein 1 in malignant mesothelioma: a meta-analysis. *Oncotarget*. 2017;8(40):68863-68872. doi:10.18632/oncotarget.20317

45. Mlika M, Zorgati M, BenKhelil M, Mezni F El. About the diagnostic value of BAP-1 antibody in malignant pleural mesothelioma: a meta-analysis. *J Immunoass Immunochem*. 2019;40(3):269-282. doi:10.1080/15321819.2019.1574814
46. Cozzi I, Oprescu FA, Rullo E, Ascoli V. Loss of BRCA1-associated protein 1 (BAP1) expression is useful in diagnostic cytopathology of malignant mesothelioma in effusions. *Diagn Cytopathol*. 2018;46(1):9-14. doi:10.1002/dc.23837
47. Bruno R, Alì G, Poma AM, et al. Differential Diagnosis of Malignant Pleural Mesothelioma on Cytology. *J Mol Diagnostics*. 2020;22(4):457-466. doi:10.1016/j.jmoldx.2019.12.009
48. Chevrier M, Monaco SE, Jerome JA, Galateau-Salle F, Churg A, Dacic S. Testing for BAP1 loss and CDKN2A/p16 homozygous deletion improves the accurate diagnosis of mesothelial proliferations in effusion cytology. *Cancer Cytopathol*. Published online July 17, 2020:cncy.22326. doi:10.1002/cncy.22326
49. Walts AE, Hiroshima K, McGregor SM, Wu D, Husain AN, Marchevsky AM. BAP1 Immunostain and CDKN2A (p16) FISH Analysis: Clinical Applicability for the Diagnosis of Malignant Mesothelioma in Effusions. *Diagn Cytopathol*. 2016;44(7):599-606. doi:10.1002/dc.23491
50. LaFave LM, Béguelin W, Koche R, et al. Loss of BAP1 function leads to EZH2-dependent transformation. *Nat Med*. 2015;21(11):1344-1349. doi:10.1038/nm.3947
51. Yoshimura M, Kinoshita Y, Hamasaki M, et al. Highly expressed EZH2 in combination with BAP1 and MTAP loss, as detected by immunohistochemistry, is useful for differentiating malignant pleural mesothelioma from reactive mesothelial hyperplasia. *Lung Cancer*. 2019;130:187-193. doi:10.1016/j.lungcan.2019.02.004
52. Shinozaki-Ushiku A, Ushiku T, Morita S, Anraku M, Nakajima J, Fukayama M. Diagnostic utility of BAP1 and EZH2 expression in malignant mesothelioma. *Histopathology*. 2017;70(5):722-733. doi:10.1111/his.13123
53. Yoshimura M, Hamasaki M, Kinoshita Y, et al. Utility of highly expressed EZH2 in pleural effusion cytology for the diagnosis of mesothelioma. *Pathol Int*. Published online July 29, 2020:pin.12990. doi:10.1111/pin.12990
54. Jiang H, Gupta R, Somma J. EZH2, a unique marker of malignancy in effusion cytology. *Diagn Cytopathol*. 2014;42(2):111-116. doi:10.1002/dc.22999
55. Sadullahoglu C, Nart D, Veral A. The importance of EZH2 and MOC-31 expression

in the differential diagnosis of benign and malignant effusions. *Diagn Cytopathol*. 2017;45(2):118-124. doi:10.1002/dc.23653

56. Ang PP, Tan GC, Karim N, Wong YP. Diagnostic Value of the EZH2 Immunomarker in Malignant Effusion Cytology. *Acta Cytol*. 2020;64(3):248-255. doi:10.1159/000501406
57. Chapel DB, Husain AN, Krausz T. Immunohistochemical evaluation of nuclear 5-hydroxymethylcytosine (5-hmC) accurately distinguishes malignant pleural mesothelioma from benign mesothelial proliferations. *Mod Pathol an Off J United States Can Acad Pathol Inc*. 2019;32(3):376-386. doi:10.1038/s41379-018-0159-7
58. Louw A, Badiei A, Creaney J, Chai MS, Lee YCG. Advances in pathological diagnosis of mesothelioma: what pulmonologists should know. *Curr Opin Pulm Med*. 2019;25(4):354-361. doi:10.1097/MCP.0000000000000578
59. Chiosea S, Krasinskas A, Cagle PT, Mitchell KA, Zander DS, Dacic S. Diagnostic importance of 9p21 homozygous deletion in malignant mesotheliomas. *Mod Pathol*. 2008;21(6):742-747. doi:10.1038/modpathol.2008.45
60. Illei PB, Ladanyi M, Rusch VW, Zakowski MF. The use of CDKN2A deletion as a diagnostic marker for malignant mesothelioma in body cavity effusions. *Cancer*. 2003;99(1):51-56. doi:10.1002/cncr.10923
61. Hwang HC, Sheffield BS, Rodriguez S, et al. Utility of BAP1 Immunohistochemistry and p16 (CDKN2A) FISH in the Diagnosis of Malignant Mesothelioma in Effusion Cytology Specimens. *Am J Surg Pathol*. 2016;40(1):120-126. doi:10.1097/PAS.0000000000000529
62. Hiroshima K, Wu D, Hasegawa M, et al. Cytologic Differential Diagnosis of Malignant Mesothelioma and Reactive Mesothelial Cells With FISH Analysis of p16. *Diagn Cytopathol*. 2016;44(7):591-598. doi:10.1002/dc.23490
63. Wu D, Hiroshima K, Yusa T, et al. Usefulness of p16/CDKN2A fluorescence in situ hybridization and BAP1 immunohistochemistry for the diagnosis of biphasic mesothelioma. *Ann Diagn Pathol*. 2017;26:31-37. doi:10.1016/j.anndiagpath.2016.10.010
64. Wu D, Hiroshima K, Matsumoto S, et al. Diagnostic Usefulness of p16/CDKN2A FISH in Distinguishing Between Sarcomatoid Mesothelioma and Fibrous Pleuritis. *Am J Clin Pathol*. 2013;139(1):39-46. doi:10.1309/AJCPT94JVWIHBKRD
65. Wan C, Shen Y-C, Liu M-Q, et al. Diagnostic Value of Fluorescence in Situ Hybridization Assay in Malignant Mesothelioma: A Meta-analysis. *Asian Pacific J*

Cancer Prev. 2012;13(9):4745-4749. doi:10.7314/APJCP.2012.13.9.4745

66. Matsumoto S, Hamasaki M, Kinoshita Y, Kamei T, Kawahara K, Nabeshima K. Morphological difference between pleural mesothelioma cells in effusion smears with either BAP1 loss or 9p21 homozygous deletion and reactive mesothelial cells without the gene alterations. *Pathol Int*. 2019;69(11):637-645. doi:10.1111/pin.12862
67. Kinoshita Y, Hamasaki M, Matsumoto S, et al. Genomic-based ancillary assays offer improved diagnostic yield of effusion cytology with potential challenges in malignant pleural mesothelioma. *Pathol Int*. Published online June 2020. doi:10.1111/pin.12973
68. Kulduk G, Ekinci Ö, Toker G, et al. The importance of FISH signal cut-off values for 9p21 deletion in malignant pleural mesothelioma: Is it underestimated? *Pathol Res Pract*. 2019;215(6):152377. doi:10.1016/j.prp.2019.03.006
69. Hiroshima K, Wu D, Hasegawa M, et al. Cytologic Differential Diagnosis of Malignant Mesothelioma and Reactive Mesothelial Cells With FISH Analysis of p16. *Diagn Cytopathol*. 2016;44(7):591-598. doi:10.1002/dc.23490
70. Dacic S, Kothmaier H, Land S, et al. Prognostic significance of p16/cdkn2a loss in pleural malignant mesotheliomas. *Virchows Arch*. 2008;453(6):627-635. doi:10.1007/s00428-008-0689-3
71. Berg KB, Churg AM, Cheung S, Dacic S. Usefulness of methylthioadenosine phosphorylase and BRCA-associated protein 1 immunohistochemistry in the diagnosis of malignant mesothelioma in effusion cytology specimens. *Cancer Cytopathol*. 2020;128(2):126-132. doi:10.1002/cncy.22221
72. Hiroshima K, Wu D, Hamakawa S, et al. HEG1, BAP1, and MTAP are useful in cytologic diagnosis of malignant mesothelioma with effusion. *Diagn Cytopathol*. Published online May 2020. doi:10.1002/dc.24475
73. Hamasaki M, Kinoshita Y, Yoshimura M, et al. Cytoplasmic MTAP expression loss detected by immunohistochemistry correlates with 9p21 homozygous deletion detected by FISH in pleural effusion cytology of mesothelioma. *Histopathology*. 2019;75(1):153-155. doi:10.1111/his.13872
74. Kinoshita Y, Hamasaki M, Yoshimura M, et al. A combination of MTAP and BAP1 immunohistochemistry is effective for distinguishing sarcomatoid mesothelioma from fibrous pleuritis. *Lung Cancer*. 2018;125:198-204. doi:10.1016/j.lungcan.2018.09.019
75. Lo Russo G, Tessari A, Capece M, et al. MicroRNAs for the Diagnosis and

Management of Malignant Pleural Mesothelioma: A Literature Review. *Front Oncol*. 2018;8:650. doi:10.3389/fonc.2018.00650

76. Martínez-Rivera V, Negrete-García MC, Ávila-Moreno F, Ortiz-Quintero B. Secreted and Tissue miRNAs as Diagnosis Biomarkers of Malignant Pleural Mesothelioma. *Int J Mol Sci*. 2018;19(2). doi:10.3390/ijms19020595
77. Birnie KA, Prêle CM, Thompson PJ, Badrian B, Mutsaers SE. Targeting microRNA to improve diagnostic and therapeutic approaches for malignant mesothelioma. *Oncotarget*. 2017;8(44):78193-78207. doi:10.18632/oncotarget.20409
78. Cappellesso R, Nicolè L, Caroccia B, et al. Young investigator challenge: MicroRNA-21/MicroRNA-126 profiling as a novel tool for the diagnosis of malignant mesothelioma in pleural effusion cytology. *Cancer Cytopathol*. 2016;124(1):28-37. doi:10.1002/cncy.21646
79. Cappellesso R, Galasso M, Nicolè L, Dabrilli P, Volinia S, Fassina A. miR-130A as a diagnostic marker to differentiate malignant mesothelioma from lung adenocarcinoma in pleural effusion cytology. *Cancer Cytopathol*. 2017;125(8):635-643. doi:10.1002/cncy.21869
80. Birnie KA, Prêle CM, Musk AW (Bill), et al. MicroRNA Signatures in Malignant Pleural Mesothelioma Effusions. *Dis Markers*. 2019;2019:1-9. doi:10.1155/2019/8628612
81. Micolucci L, Akhtar MM, Olivieri F, Rippo MR, Procopio AD. Diagnostic value of microRNAs in asbestos exposure and malignant mesothelioma: systematic review and qualitative meta-analysis. *Oncotarget*. 2016;7(36):58606-58637. doi:10.18632/oncotarget.9686
82. Nicolè L, Cappello F, Cappellesso R, VandenBussche CJ, Fassina A. MicroRNA profiling in serous cavity specimens: Diagnostic challenges and new opportunities. *Cancer Cytopathol*. 2019;127(8):493-500. doi:10.1002/cncy.22143
83. Rossi ED, Bizzarro T, Martini M, et al. The evaluation of miRNAs on thyroid FNAC: the promising role of miR-375 in follicular neoplasms. *Endocrine*. 2016;54(3):723-732. doi:10.1007/s12020-016-0866-0
84. Benjamin H, Schnitzer-Perlman T, Shtabsky A, et al. Analytical validity of a microRNA-based assay for diagnosing indeterminate thyroid FNA smears from routinely prepared cytology slides. *Cancer Cytopathol*. 2016;124(10):711-721. doi:10.1002/cncy.21731
85. Tanca A, Pisanu S, Biosa G, et al. Application of 2D-DIGE to formalin-fixed diseased

tissue samples from hospital repositories: Results from four case studies. *PROTEOMICS - Clin Appl*. 2013;7(3-4):252-263. doi:10.1002/prca.201200054

Figure legends

Figure 1. Direct smear showing a sheet of benign mesothelial cells (Papanicolaou stain, magnification x400) (A). Pleural effusion showing reactive mesothelial cells including a multinucleated cell (Papanicolaou stain, magnification x400) (B). ThinPrep of pleural effusion showing malignant mesothelial cells with a chronic inflammatory background (Papanicolaou stain, magnification x400) (C). Cell block of a pleural effusion showing several large clusters of atypical mesothelial cells (H&E stain, magnification x100) (D).

Figure 2. Cell block showing BAP1 loss in mesothelioma cell clusters (BAP1 immunohistochemical stain, magnification x200) (A). Cell block showing MTAP loss in mesothelioma cell cluster (MTAP immunohistochemical stain, magnification x600) (B).

Figure 3. FISH testing of a cytology sample with malignant mesothelioma with p16 deletion shows deletion of the 9p21 locus. Dual-color FISH analysis was performed using a SpectrumGreen-labeled chromosome 9 centromeric (CEP 9) probe and a *p16* (*CDKN2A*) SpectrumOrange-labeled probe (Abbott Molecular, Des Plaines, IL). Nuclei were counterstained with 4′,6-diamidino-2-phenylindole (DAPI)/antifade (Vysis, Downers Grove, IL). Homozygous deletion can be seen in most of the tumor cell nuclei defined by loss of both *p16* gene signals and at least 1 signal for the CEP 9 probe. (Image courtesy of Dr. Juan Xing).

Table 1. Systematic evidence on diagnostic performance of malignant pleural mesothelioma markers.

Marker	Reported sensitivity and specificity in systematic reviews		Notes and references
	Sensitivity	Specificity	
Soluble			
Mesothelin/SMRP	0.79 (0.75-0.83) [ref. 27] 0.69 (0.64- 0.72) [ref. 28]	0.85 (0.83-0.87) [ref. 27] 0.90 (0.85-0.94) [ref. 28]	Different cut-offs of the studies included, no subgroup analysis for different MPM subtypes
Fibulin-3	0.73 (0.54-0.86) [ref. 31]	0.80 (0.60-0.91) [ref. 31]	Diagnostic performance is usually studied in differential against both lung cancer and reactive atypical mesothelium
IHC and FISH			
GLUT1	0.83 (0.71-0.90) [ref. 36]	0.90 (0.79-0.96) [ref. 36]	Marker of malignancy, not of MPM Informative only when positive Stains also red blood cells
IMP3	No systematic review; reported values ranging 37-94%		Oncofetal protein used as marker of malignancy, not of MPM Few studies dealing with cytology [ref. 37, 38]

BAP1	0.58 (0.50-0.65) [ref. 44] 0.547 (0.512-0.716) [ref. 45]	0.96 (0.89-0.99) [ref. 44] 0.957 (0.939-0.971) [ref. 45]	The sensitivity is reported to be higher in epithelioid mesothelioma and very low (0-0.22) in sarcomatoid mesothelioma; some carcinomas and melanoma could show BAP1 loss too. Reliable to assess in cytology specimen, particularly cell block
p16 HD	0.72 (0.67-0.76) [ref. 65]	1.00 (0.94-1.00) [ref. 65]	Review available not up-to-date; most of recent studies point towards a very high specificity but still overall unsatisfactory sensitivity, even though p16 HD has shown the highest sensitivity for sarcomatoid mesothelioma. High specificity has to be considered to apply to MPM diagnosis only when mesothelial lineage of atypical cells has been established Reliable to assess in cytology specimen, particularly cell block Still some heterogeneity in the cut-off for establish HD (10-20% of nuclei)

		Less available and more expensive as an IHC marker; to be used in a diagnostic panel if BAP1 nuclear staining retained
MTAP	No systematic reviews	IHC surrogate of p16 HD Similar diagnostic performance profile Recent studies show high correlation with p16 HD and reliability of assessment in cytological specimens
BAP1+p16 or MTAP	No systematic reviews	The specificity is virtually 100% The sensitivity is increased, but still suboptimal
miRNAs	No systematic reviews; highly heterogeneous studies	A panel of circulating and tissue miRNAs constitutes a diagnostic signature of MPM [ref. 81] Most of studies deal with circulating or tissue miRNAs, only three with pleural effusion cytology [ref. 78-80] Large amount of data, but highly heterogenous studies in terms of study design, type of control patients, specimens, quantification methods, pool of miRNAs

	explored; hence still unclear value of these biomarkers [ref. 75, 82]

FISH, florescence in situ hybridization; HD, homozygous deletion; IHC, immunohistochemistry; MPM, malignant pleural mesothelioma

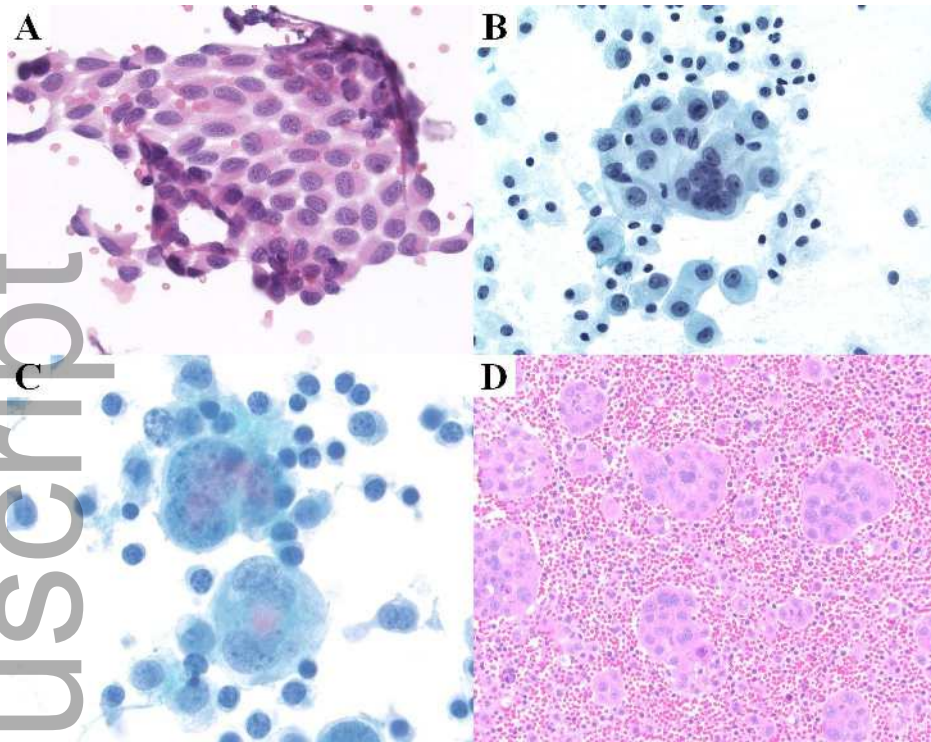

cncy_22398_f1.tif

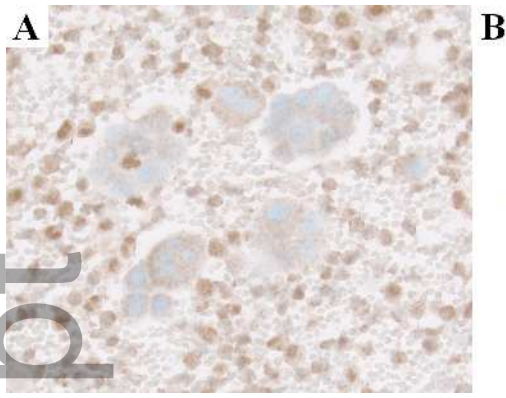

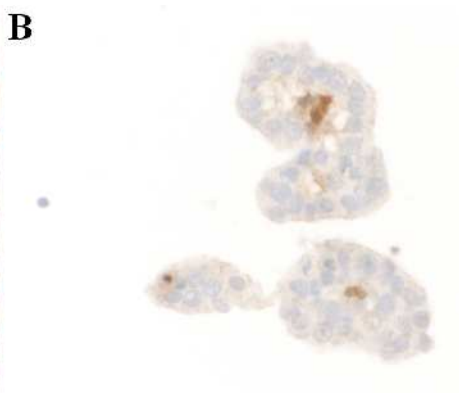

cncy_22398_f2.tif

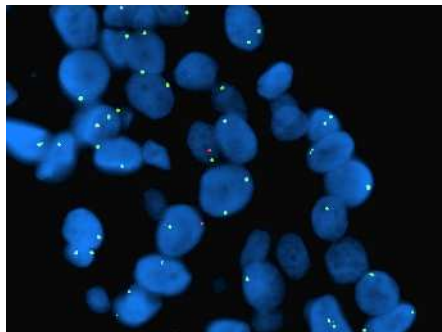

cncy_22398_f3.tif