



# Noninvasive quantification of cerebrovascular pressure changes using 4D Flow MRI

David Marlevi<sup>1</sup>  | Jonas Schollenberger<sup>2</sup>  | Maria Aristova<sup>3</sup> | Edward Ferdian<sup>4</sup> | Yue Ma<sup>3,5</sup> | Alistair A. Young<sup>4,6</sup> | Elazer R. Edelman<sup>1</sup> | Susanne Schnell<sup>3,7</sup> | C. Alberto Figueroa<sup>2</sup> | David A. Nordsletten<sup>2,6</sup>

<sup>1</sup>Institute for Medical Engineering and Science, Massachusetts Institute of Technology, Cambridge, MA, USA

<sup>2</sup>Department of Surgery and Biomedical Engineering, University of Michigan, Ann Arbor, MI, USA

<sup>3</sup>Department of Radiology, Northwestern University, Chicago, IL, USA

<sup>4</sup>Department of Anatomy and Medical Imaging, University of Auckland, Auckland, New Zealand

<sup>5</sup>Department of Radiology, Shengjing Hospital of China Medical University, Shenyang, China

<sup>6</sup>School of Biomedical Engineering and Imaging Sciences, The Rayne Institute, King's College London, London, UK

<sup>7</sup>Department of Medical Physics, Institute of Physics, University of Greifswald, Greifswald, Germany

## Correspondence

David Marlevi, Institute for Medical Engineering and Science, Massachusetts Institute of Technology, 77 Massachusetts Avenue, Cambridge, MA 02139, USA.  
Email: marlevi@mit.edu

## Funding information

London Medical Imaging and AI Centre for Value-Based Healthcare; NIH, Ruth L. Kirschstein National Research Service Award, Grant/Award Number: F30 HL140910; NIH, Northwestern - Medical Science Training Program, Grant/Award Number: T32 GM815229; NIH, Grant/Award Number: R01 49039; Knut och Alice Wallenbergs Stiftelse, Grant/Award Number: Scholarship for postdoctoral studies at Massachusetts Institute of Technology and Broad Institute; Wellcome/ EPSRC Centre for Medical Engineering, Grant/Award Number: WT203148/Z/16/Z; University of Michigan Rackham Predoctoral Fellowship; Engineering and Physical Sciences Research Council, Grant/Award Number: EP/N011554/1 and EP/R003866/1

**Purpose:** Hemodynamic alterations are indicative of cerebrovascular disease. However, the narrow and tortuous cerebrovasculature complicates image-based assessment, especially when quantifying relative pressure. Here, we present a systematic evaluation of image-based cerebrovascular relative pressure mapping, investigating the accuracy of the routinely used reduced Bernoulli (RB), the extended unsteady Bernoulli (UB), and the full-field virtual work-energy relative pressure ( $\nu$  WERP) method.

**Methods:** Patient-specific *in silico* models were used to generate synthetic cerebrovascular 4D Flow MRI, with RB, UB, and  $\nu$ WERP performance quantified as a function of spatiotemporal sampling and image noise. Cerebrovascular relative pressures were also derived in 4D Flow MRI from healthy volunteers ( $n = 8$ ), acquired at two spatial resolutions ( $dx = 1.1$  and  $0.8$  mm).

**Results:** The *in silico* analysis indicate that accurate relative pressure estimations are inherently coupled to spatial sampling: at  $dx = 1.0$  mm high errors are reported for all methods; at  $dx = 0.5$  mm  $\nu$ WERP recovers relative pressures at a mean error of  $0.02 \pm 0.25$  mmHg, while errors remain higher for RB and UB (mean error of  $-2.18 \pm 1.91$  and  $-2.18 \pm 1.87$  mmHg, respectively). The dependence on spatial sampling is also indicated *in vivo*, albeit with higher correlative dependence between resolutions using  $\nu$ WERP ( $k = 0.64$ ,  $R^2 = 0.81$  for  $dx = 1.1$  vs.  $0.8$  mm) than with RB or UB ( $k = 0.04$ ,  $R^2 = 0.03$ , and  $k = 0.07$ ,  $R^2 = 0.07$ , respectively).

**Conclusion:** Image-based full-field methods such as  $\nu$ WERP enable cerebrovascular relative pressure mapping; however, accuracy is directly dependent on utilized spatial resolution.

## KEYWORDS

4D Flow MRI, cerebrovascular, hemodynamics, patient-specific modeling, relative pressure

## 1 | INTRODUCTION

The onset and manifestation of cerebrovascular disease directly impacts regional hemodynamics. Alterations in pressure through sections of the cerebrovasculature have been highlighted as indicative for a number of pathological scenarios: the risk for recurrent stroke in intracranial atherosclerosis,<sup>1,2</sup> the development of arteriovenous malformations and cerebral aneurysms,<sup>3-5</sup> and the manifestation of neurodegenerative disorders.<sup>6,7</sup> The cerebrovasculature is, however, characterized by a complex network of narrow, tortuous, and bifurcating vessels, giving rise to intricate hemodynamic behavior.<sup>3,8,9</sup> Given the difference in vasculature and local hemodynamics, it is unclear how well traditional image-based techniques used to assess relative pressure in other cardiovascular domains translate into the cerebrovascular space. A systematic evaluation of techniques for the assessment of cerebrovascular relative pressure is thus still warranted, where a validated and accurate technique could have direct impact in a number of areas of cerebrovascular diagnostics.

In other cardiovascular domains, catheter-based measurement of intravascular pressure is standard-of-care,<sup>10,11</sup> although widespread use is limited due to its invasive nature.<sup>12,13</sup> Doppler echocardiography is a noninvasive alternative, where relative pressure is routinely derived using a reduced-form of the Bernoulli (RB) principle.<sup>14</sup> Discrepancies against ground truth data<sup>15-18</sup> have led to higher-order Bernoulli descriptors.<sup>19,20</sup> However, inherent method assumptions make the extensions of RB to complex flow difficult to predict.<sup>15,17</sup> For the cerebrovasculature, catheter-based pressure assessments do not yet have regulatory approval, and have only been performed during intervention in a strict research setting.<sup>21,22</sup> Furthermore, reduced-form Bernoulli-based estimates have been derived in regional sections using transcranial Doppler.<sup>23</sup> The application of higher-order estimation methods has, however, rarely been attempted, and the complex anatomy of the cerebrovasculature might render hemodynamic patterns driven by intricate flow and flow gradients, where full-field imaging is required to accurately assess such behavior.

Time-resolved four-dimensional phase-contrast magnetic resonance imaging (4D Flow MRI) enables full-field flow quantification through multidirectional velocity encoding.<sup>24,25</sup> Several studies have highlighted the applicability of 4D Flow MRI for cerebrovascular assessment,<sup>26,27</sup> including mapping non-diseased flow characteristics,<sup>28,29</sup> identifying flow features in cerebrovascular atherosclerosis,<sup>9,18</sup> evaluating arteriovenous malformations,<sup>30-32</sup> or assessing

hemodynamic changes in neurodegenerative disorders.<sup>33,34</sup> When it comes to using 4D Flow MRI to map relative pressure in the cerebrovasculature, a few examples exist largely building on methods used in other cardiovascular domains. Vali et al<sup>18</sup> used RB to estimate relative pressures over atherosclerotic intracranial vessels, still acknowledging possible estimation bias. Rivera-Rivera et al<sup>4</sup> used an iterative approach to extract relative pressure fields through the dural sinus directly from the Navier-Stokes equations, and Zhang et al<sup>35</sup> solved a pressure Poisson equation (PPE) in intracranial aneurysmal geometries with additional weighting introduced to compensate for erroneous velocity divergence. However, with methods recovering 3D relative pressure fields being dependent on accurately estimated flow gradients and flow domain definitions,<sup>36,37</sup> and with decreasing accuracy indicated for PPE-like methods when applied on stenotic *in silico* flows,<sup>36,38</sup> the accuracy and applicability of these techniques into narrower cerebrovascular sections remains unknown. To overcome some of the limitations associated with these alternative full-field techniques, we recently presented the virtual work-energy relative pressure ( $\nu$ WERP)<sup>17</sup> method, theoretically allowing for arbitrary probing of relative pressure through complex, arbitrary flow domains. Yet, the method has never been evaluated in the cerebrovasculature. As cerebrovascular hemodynamics present with unique anatomy and flow (being in many instances distinctly different from the settings for which many of the aforementioned estimation methods were designed) such explicit examination is necessary.

The aim of this study is to systematically evaluate the ability to use 4D Flow MRI together with techniques commonly employed in other cardiovascular domains to quantify changes in cerebrovascular pressure. To represent different approaches with varying underlying assumptions and clinical usage, three methods were assessed: the routinely used reduced Bernoulli (RB) approach, the extended unsteady Bernoulli (UB) approach, and the more recent  $\nu$ WERP method—proposed to overcome limitations of other alternative full-field methods. To provide a comprehensive basis for the analysis, we utilize dedicated patient-specific *in silico* models of the arterial cerebrovasculature, calibrated using MRI data. These models are then used to assess estimation accuracy as a function of spatiotemporal image sampling and noise. Second, to evaluate clinical feasibility and to assess spatial dependencies *in vivo*, 4D Flow MRI from a volunteer cohort was analyzed using the same three methods. In summary, the study clarifies possibilities and challenges in image-based cerebrovascular relative pressure mapping, and

highlights the potential of full-field imaging in providing accurate assessment of cerebrovascular behavior.

## 2 | METHOD

### 2.1 | Review of flow-based relative pressure estimators

For any isothermal, viscous, incompressible, Newtonian fluid, the relationship between fluid velocity,  $\mathbf{v}$ , and pressure,  $p$ , can be described by the Navier-Stokes equations as

$$\rho \frac{\partial}{\partial t} \mathbf{v} + \rho \mathbf{v} \cdot \nabla \mathbf{v} - \mu \nabla^2 \mathbf{v} + \nabla p = 0, \quad (1)$$

$$\nabla \cdot \mathbf{v} = 0, \quad (2)$$

with  $\rho$  and  $\mu$  being the fluid density and dynamic viscosity, respectively. The task of any relative pressure estimator is then to isolate the pressure gradient in Equation (1), expressing it as a function of velocity (making it applicable for flow-based medical imaging). Assuming negligible transient and viscous effects, Equation (1) can be simplified to the RB formula, eg,

$$\Delta p = \frac{1}{2} \rho (v_o^2 - v_i^2). \quad (3)$$

Here,  $\Delta p$  represents the difference in pressure (or relative pressure) between two points,  $\mathbf{q}_i$  and  $\mathbf{q}_o$ , with  $v_i$  and  $v_o$  being fluid velocity at each point. Importantly, in instances of 3D flow, velocities are projected into the direction,  $\mathbf{n}$ , of interrogation, reducing the 3D flow back into an assumed unidirectional equivalent. The simplicity of the RB formula, makes it an attractive approach despite some theoretical limitations.

In cases of more dominant transient flow, the so-called UB formulation<sup>39</sup> provides a simple extension. Returning to Equation (1), but still assuming negligible viscous impact, relative pressure can be expressed as

$$\Delta p = \rho \int_0^1 \left( \mathbf{v} \cdot \nabla \mathbf{v} + \frac{\partial}{\partial t} \mathbf{v} \right) \Big|_{\mathbf{x}=\mathbf{p}(s)} \cdot \frac{\partial \mathbf{p}}{\partial s} ds. \quad (4)$$

In this case,  $\Delta p$  between  $\mathbf{q}_i$  and  $\mathbf{q}_o$  is computed by integrating over an arbitrary integration line  $\mathbf{p}(s)$  (where  $s$  is a spatial parameterization such that  $\mathbf{p}(0) = \mathbf{q}_i$  and  $\mathbf{p}(1) = \mathbf{q}_o$ ). This is sometimes denoted a *full Euler* form of the UB approach,<sup>19</sup> incorporating temporal and spatial derivatives in the computation of  $\Delta p$ .

The above is *not* the commonly deployed form of UB, where clinical usage—often through the form of Doppler echocardiography—limits applicability of Equation (4). Instead, by assuming the integration line follows a

*physiological streamline*, the expression can be simplified to the common UB form, eg,

$$\Delta p = \frac{1}{2} \rho (v_o^2 - v_i^2) + \rho \int_0^1 \frac{\partial \mathbf{v}}{\partial t} \cdot \frac{\partial \mathbf{p}}{\partial s} ds. \quad (5)$$

Notice here how the advective term takes on an RB form (cf. Equation 3), whereas the transient temporal flow derivative remains to be evaluated along the integration line.

An alternative approach is the virtual vWERP technique, enabling incorporation of complete fluid flow fields to estimate pressure.<sup>17,40,41</sup> vWERP originates from Equation (1), from which a virtual work-energy form can be achieved by multiplying with an auxiliary virtual field  $\mathbf{w}$ , and evaluating the resulting expression over the entire fluid domain  $\Omega$  (with boundaries  $\Gamma$  and normal  $\mathbf{n}$ ). With details provided in Ref. [17], relative pressure can then be expressed as

$$\Delta p = -\frac{1}{Q} \left( \frac{\partial K_e}{\partial t} + A_e + V_e \right), \quad (6)$$

$$\text{with } K_e = \rho \int_{\Omega} \mathbf{v} \cdot \mathbf{w} d\Omega, \quad A_e = \rho \int_{\Omega} (\mathbf{v} \cdot \nabla \mathbf{v}) \cdot \mathbf{w} d\Omega, \\ V_e = \mu \int_{\Omega} \nabla \mathbf{v} : \nabla \mathbf{w} d\Omega, \quad Q = \int_{\Gamma_i} \mathbf{w} \cdot \mathbf{n} d\Gamma.$$

Each term above represents different *virtual* energy component within a global work-energy balance:  $K_e$  the *virtual* kinetic energy,  $A_e$  the *virtual* advective energy rate,  $V_e$  the rate of *virtual* viscous energy dissipation, and  $Q$  the *virtual* flow of  $\mathbf{w}$  through the inlet plane  $\Gamma_i$ . Note that  $\Delta p$  is the change in pressure between  $\Gamma_i$  and  $\Gamma_o$ . Importantly, all terms in Equation (6) can be directly derived from an acquired 3D velocity field  $\mathbf{v}$ . The only additional component needed is the numerical creation of  $\mathbf{w}$ , which can be any arbitrary solenoidal field where  $\mathbf{w} = 0$  on domain boundaries (excluding  $\Gamma_i$  and  $\Gamma_o$ ).<sup>17</sup>

### 2.2 | In silico validation of cerebrovascular relative pressure estimates

To systematically evaluate the performance of the estimation techniques in a cerebrovascular setting, a set of in silico tests were performed. Anatomically accurate computational fluid dynamics (CFD) models tailored to patient data were used to provide realistic flow and pressure fields.<sup>42</sup>

#### 2.2.1 | Model creation and numerical setup

Using a combination of time-of-flight (TOF) MRI, 2D phase-contrast (PC) MRI, and MRI arterial spin labeling (ASL),<sup>42</sup> patient-specific models of the large intracranial

arteries were generated, going from the aortic root to the entry section of the circle of Willis (CoW) (see Figure 1). A pulsatile flow waveform, derived from PC-MRI, was prescribed at the inlet of the aortic root. 3-element Windkessel lumped-parameter models were connected to each model outlet (descending aorta, right and left subclavian arteries, external carotid arteries (ECA), middle cerebral arteries (MCA), anterior cerebral arteries (ACA), posterior cerebral arteries (PCA), and superior cerebellar arteries (SCA)), capturing resistances and compliances of the distal vasculature. The Windkessel model parameters at the intracranial outlets were specified using a calibration strategy based on brain tissue perfusion measurements from ASL.<sup>43</sup> The remaining Windkessel model parameters were calibrated using local PC-MRI measurements. CFD modeling and analysis were performed using the validated open-source framework CRIMSON.<sup>44</sup> 3D models were meshed using tetrahedral elements. The incompressible Navier-Stokes equations solved iteratively for velocity and pressure using a stabilized finite-element formulation. Simulations were run for 5 cardiac cycles to ensure periodicity and data were extracted for the very last cycle. A detailed description of the modeling steps, including model validation, can be found elsewhere.<sup>43</sup>

Models were generated for three subjects:

- *Subject 1* presented with a severe stenosis in the right proximal internal carotid artery (ICA, 70%-99% based on duplex ultrasound, velocity criteria) and a complete CoW.
- *Subject 2* presented with bilateral carotid stenosis (80%-90% in the right proximal ICA and 60% in the left proximal ICA based on computed tomography angiography (CTA) and the European Carotid Surgery Trial (ECST) criteria).

The CoW was incomplete with the right P1 segment and distal right vertebral artery hypoplasia.

- *Subject 3* presented without evidence of cerebrovascular disease and an incomplete CoW (right and left posterior communicating artery hypoplasia).

## 2.2.2 | Spatiotemporal analysis of cerebrovascular relative pressure estimates

To generate synthetic flow images, CFD output was sampled onto a uniform voxelized grid. To evaluate spatiotemporal dependence in relative pressure estimates, images for Subject 1 were generated over a range of spatiotemporal samplings, including  $dx = 1, 0.75, 0.5,$  and  $0.25$  mm isotropic, and  $dt = 80, 40,$  and  $20$  ms, respectively (see Figure 2). These levels were purposely selected to cover clinical image ranges, as well as including resolutions beyond current clinical practice.

For each model, relative pressure was estimated over four sections: *Left/Right ICA*, representing a section going from the cranial end of the cervical ICA, to the mid-section of the petrous ICA (being a non-bifurcated section including a close-to  $90^\circ$  bend, see section A-B (right) and D-E (left) in Figure 2); and *Left/Right ICA-MCA*, representing a section starting from the outlet plane of the ICA, and ending at the mid-way of the horizontal segment (M1) of the MCA (including the tortuous bends of the cavernous ICA, as well as the MCA-ACA bifurcation, see section B-C (right) and E-F (left) in Figure 2).

For all sections and samplings, relative pressures were estimated using RB, UB, and vWERP. For RB, peak velocities were extracted from the inlet and outlet plane, whereas UB was evaluated along the centerline of the vessel. Ground truth relative pressure was provided by the CFD pressure field, sampled onto an identical image grid.



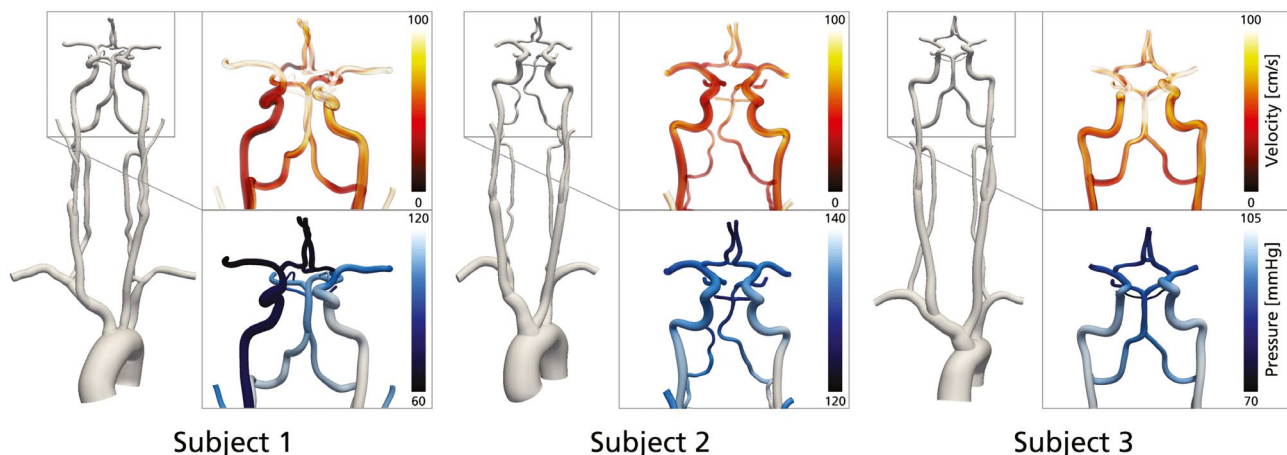

**FIGURE 1** Velocity (top row) and pressure fields (bottom row) from the three patient-specific in silico models. Models are shown front-facing, rendered around peak systole. The magnified inserts highlight the cranial-most sections used for cerebrovascular relative pressure analysis. Note that the color ranges fade into white at the upper end, with surface opacity added for visibility



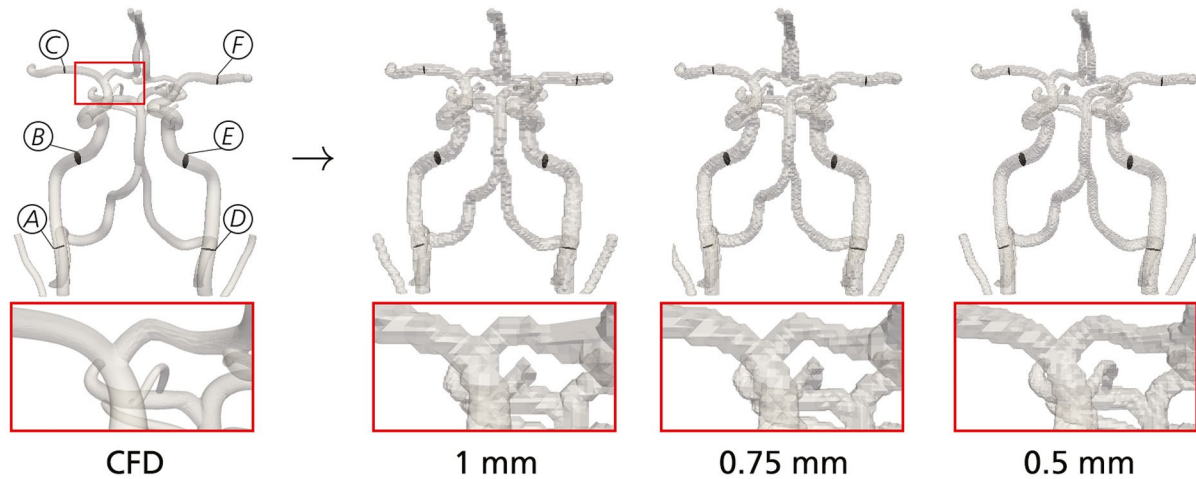

**FIGURE 2** Generation of in silico image data from the patient-specific CFD simulations. From left to right: the CFD model, with planes isolating the vascular segments of interest highlighted (A through F); the generated voxelized model at 1, 0.75, and 0.5 mm, respectively, showing how the anatomy gets resolved at increasing detail. The inserts in red shows a magnification of the bifurcation of the right ICA into the MCA and the right anterior cerebral artery

### 2.2.3 | Intersubject validation and noise sensitivity analysis

To evaluate accuracy over different models, an intersubject validation test was performed. Data from Subjects 1 to 3 were included, sampled using  $dx = 1.0$  and  $0.5$  mm, and  $dt = 40$  ms (with spatiotemporal levels chosen after analysis in Section 2.2.2). ICA and ICA-MCA planes for Subjects 2 and 3 were created analog to Subject 1.

To additionally assess the effect of random image fluctuations, synthetic image noise was added to the generated data. By assigning a synthetic velocity encoding of  $v_{enc} = 140$  cm/s, and knowing that  $v_{enc}$  relates to velocity standard deviation  $\sigma$  and signal-to-noise-ratio (SNR) as

$$\sigma = \frac{\sqrt{2v_{enc}}}{\pi \cdot SNR}, \quad (7)$$

$\sigma$  could be derived for three different noise scenarios: low-noise (SNR = 30), mid-noise (SNR = 20), and high-noise (SNR = 10). Noise was distributed over all voxels and all frames using a truncated Gaussian distribution (truncation at  $[-2\sigma, 2\sigma]$ ). For each image set, 25 different noise fields were generated, for which relative pressures were assessed using RB, UB, and vWERP, respectively.

## 2.3 | In vivo feasibility study of cerebrovascular relative pressure estimates

To showcase clinical applicability, and to infer possible correlations between resolutions in a clinical setting, in vivo 4D Flow MRI was collected and analyzed in a separate cohort. A

study cohort consisting of 8 healthy volunteers (2 women,  $55 \pm 18$  years) with no known history of cerebrovascular disease were selected. The acquisitions were performed as part of an institutional review board (IRB) approved study including informed consent, with data collected in retrospective fashion.

### 2.3.1 | Imaging protocol

The MRI acquisition was performed using a 3T scanner (Siemens Magnetom Skyra, Erlangen, Germany) equipped with a 20-channel head/neck coil, with supportive cushions used to fixate the subjects' head within the scanner. Acquisition started with a 3D time-of-flight (TOF) MRA sequence (TR = 21 ms; TE = 3.6 ms; flip angle =  $18^\circ$ ; acquired resolution  $dx = 0.25 \times 0.25 \times 0.5$  mm with scanner reconstruction to  $dx = 0.25 \times 0.25 \times 0.5$  mm; approximate scan time = 5:30 minutes), centering the field-of-view around the CoW and including the proximal parts of the bilateral intracranial ICAs and bifurcations into MCAs and ACAs. 4D Flow MRI was acquired using a prospectively ECG-gated  $k-t$  GRAPPA accelerated dual-venic sequence (high-venic (130 cm/s) used for anti-aliasing correction of the low-venic (45 cm/s) equivalent).<sup>45</sup> Data were corrected for concomitant gradients fields, eddy currents, and noise.<sup>45-47</sup> To evaluate dependence on spatial resolution, scans were performed at two different resolutions:  $dx = 1.1$  mm ( $dt = 95$  ms; TR = 6.80 ms; TE = 3.97 ms; flip angle =  $15^\circ$ ; inversion time = 150 ms; approximate scan time = 15:35 minutes with an acceleration factor = 2) and  $0.8$  mm ( $dt = 104$  ms; TR = 7.40 ms; TE = 4.37 ms; flip angle =  $15^\circ$ ; inversion time = 150 ms; approximate scan time = 12:35 minutes with an acceleration factor = 5) isotropic, respectively. (representative examples are given in Figure 3).



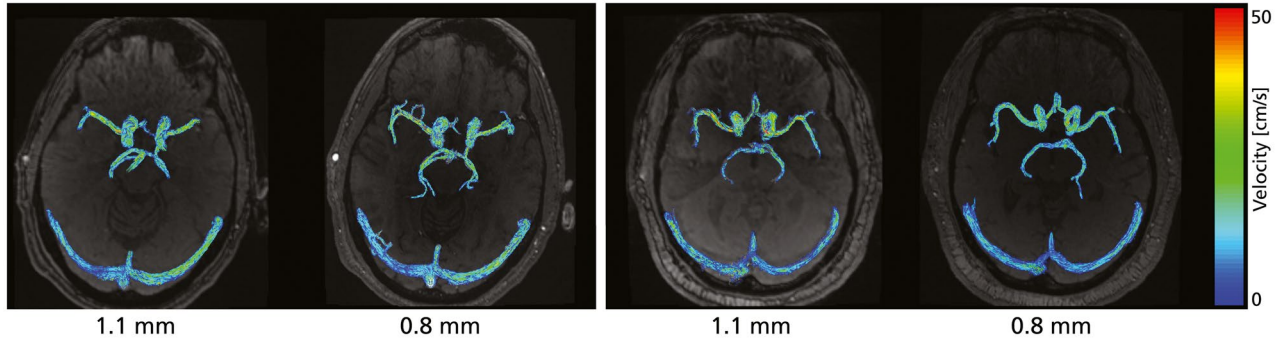

**FIGURE 3** Representative 4D Flow MRI from two volunteer subjects, shown both at  $dx = 1.1$  and  $0.8$  mm, respectively. Note how varying number of side-branches are detected during segmentation in the different datasets (velocity range given as  $[0-0.5]$  m/s)

### 2.3.2 | Image processing and relative pressure estimation

Vessel segmentation, and identification of centerlines and cross-sectional cut planes were generated using a previously published analysis framework (utilizing threshold segmentation of the 3D TOF MRA data, and rigid co-registration of the 4D Flow MRI data).<sup>18,48</sup>

To assess relative pressures, ICA-MCA sections comparable to those defined for the in silico models were manually identified. This was achieved by identifying anatomical landmarks, defining an inlet plane at the transition between the petrous and the cavernous section of the ICA, and defining an outlet plane at the mid-way of M1-segment of the MCA. From these landmarks, the closest-most cross-sectional plane from the centerline procedure was selected as the plane-of-interest. Identified planes were visually co-aligned at the different image resolutions to ensure comparable output. Due to the limited field-of-view, ICA-sections comparable to those in Section 2.2 could not be extracted. Relative pressure was estimated using RB, UB, and  $\nu$ WERP.

## 2.4 | Statistical analysis

For the in silico analysis, estimation of mean similarity between output and ground truth was calculated by the normalized Fréchet distance,  $d_f$ , given as

$$d_f = \frac{\inf_{\Delta p, \Delta p_e} \max_{t \in [t_0, t_n]} \|\Delta p(t) - \Delta p_e(t)\|}{\inf_{\Delta p} \max_{t \in [t_0, t_n]} \|\Delta p(t)\|}. \quad (8)$$

Here,  $\Delta p$  is the true relative relative pressure given by the CFD solution, and  $\Delta p_e$  is the corresponding estimated output.  $d_f$  thus measures the *average distance* between  $\Delta p$  and  $\Delta p_e$  over the entire temporal cycle  $T$ , with the metric normalized by the distance between  $\Delta p$  and a reference null-estimate. As such,  $d_f$  is unbounded from 0% (representing a perfect 1:1 match between  $\Delta p_e$  and  $\Delta p$ ) to above 100% (representing a scenario where  $\Delta p_e$  generates larger errors than an effective null-estimate of

$\Delta p_e = 0$ ). In all instances,  $\Delta p_e$  and  $\Delta p$  were linearly upsampled to the highest temporal sampling (10 ms), with reference  $\Delta p$  given by the solution at that highest sampling.

Errors in maximum relative pressure were evaluated as

$$\epsilon(\Delta P_{max}) = \left( \frac{|\Delta p_e(t_m) - \Delta p(t_m)|}{|\Delta p(t_m)|} \right), \quad (9)$$

where  $t_m$  is the time at maximum relative pressure of the true estimate  $\Delta p$ .

For both the in silico and in vivo evaluation, linear regression analysis was performed between predicted and true pressure drop, along with a Bland-Altman assessment. Complete data analysis was performed in MATLAB R2016a (MathWorks, Natick, MA).

## 3 | RESULTS

### 3.1 | In silico validation of cerebrovascular relative pressure estimates

#### 3.1.1 | Spatiotemporal analysis

Output data for the relative pressure estimation through all evaluated vascular sections in Subject 1 are provided in Table 1, showing  $d_f$  and  $\epsilon_{max}$  for RB, UB, and  $\nu$ WERP, respectively. Example output of relative pressure over two selected sections (right ICA, and right ICA-MCA) are provided in Supplementary Information Figure S1.

For all estimation approaches, errors decrease with increasing spatiotemporal sampling. At the coarsest resolution ( $dx = 1$  mm,  $dt = 80$  ms),  $d_f = 79.2, 65.0,$  and  $45.0\%$  for RB, UB, and  $\nu$ WERP, respectively, whereas at the highest resolution ( $dx = 0.25$  mm,  $dt = 10$  ms),  $d_f = 56.8, 39.8,$  and  $10.1\%$ . Consequently, increasing sampling from lowest to highest renders a decrease in error by a factor of 1.4, 1.6, and 4.5 for RB, UB, and  $\nu$ WERP respectively.  $\nu$ WERP exhibited highest accuracy, with  $d_f < 12.2\%$  for all samplings of  $dx \leq 0.75$  mm

**TABLE 1** Numerical data for the estimation of relative pressure through the cerebrovascular sections of Subject 1, given for RB (first from left), UB (second from left), and vWERP (third from left), respectively. Results are presented for the normalized Fréchet distance  $d_f$  (top rows), and for the maximum relative error  $\epsilon_{\max}$  (bottom rows), with data shown as a function of spatial and temporal image sampling. Note that results are given as a mean average over all four evaluated cerebrovascular sections (right and left ICA, and right and left ICA-MCA, as per Section 2.2

RB					UB					vWERP							
$d_f$					$d_f$					$d_f$							
$dx$	$dt$	80 ms	40 ms	20 ms	10 ms	$dx$	$dt$	80 ms	40 ms	20 ms	10 ms	$dx$	$dt$	80 ms	40 ms	20 ms	10 ms
1 mm		79.2	68.6	67.5	82.3	1 mm		65.0	65.3	63.8	79.2	1 mm		45.0	28.0	24.7	21.6
0.75 mm		77.2	65.9	64.5	63.8	0.75 mm		65.0	61.9	60.6	59.9	0.75 mm		31.9	12.2	11.3	8.5
0.5 mm		76.7	68.9	70.0	70.7	0.5 mm		69.5	71.5	69.5	67.9	0.5 mm		31.4	10.7	10.4	5.8
0.25 mm		73.3	59.0	58.2	56.8	0.25 mm		59.4	49.5	46.3	39.8	0.25 mm		30.8	9.8	10.5	10.1
$\epsilon_{\max}$					$\epsilon_{\max}$					$\epsilon_{\max}$							
$dx$	$dt$	80 ms	40 ms	20 ms	10 ms	$dx$	$dt$	80 ms	40 ms	20 ms	10 ms	$dx$	$dt$	80 ms	40 ms	20 ms	10 ms
1 mm		75.2	70.4	69.4	75.7	1 mm		61.4	58.6	51.4	44.9	1 mm		26.8	23.4	19.5	18.1
0.75 mm		74.9	68.6	71.1	71.4	0.75 mm		61.3	58.7	53.6	54.7	0.75 mm		7.8	9.1	10.5	8.2
0.5 mm		76.1	67.1	67.1	67.3	0.5 mm		62.2	55.2	48.4	49.5	0.5 mm		5.4	4.1	6.6	4.4
0.25 mm		63.4	60.8	63.1	63.5	0.25 mm		54.5	52.6	47.4	48.1	0.25 mm		3.8	3.6	4.8	2.5

2.2



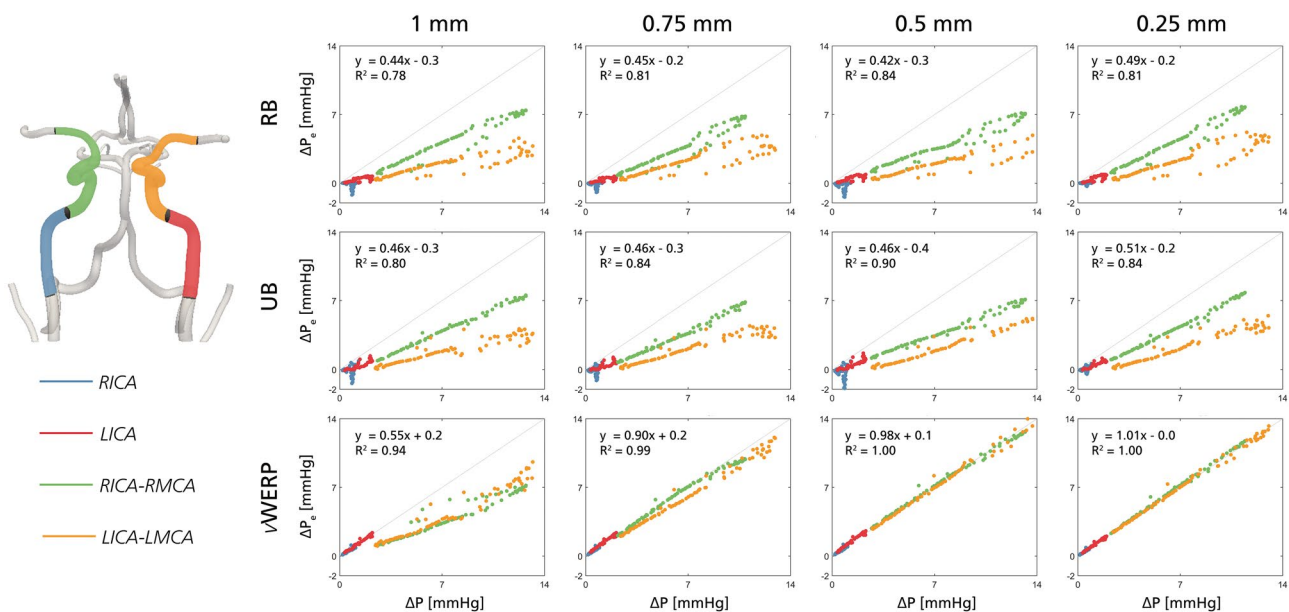

**FIGURE 4** Linear regression plots for the spatiotemporal convergence analysis, assessing relative pressures through selected cerebrovascular sections of Subject 1. To highlight differences between vascular sections, each section is given as a separate color (RICA in blue; LICA in red; RICA-RMCA in green; LICA-LMCA in yellow), where each data point represents an estimated relative pressure at a specific discrete time point. Results are shown for incremental refinements in spatial sampling ( $dx = 1$ -0.25 mm), however, pooled for all variations in temporal sampling ( $dt = 80$ -20 ms). Results are separated from top to bottom by using RB, UB, and vWERP, respectively

and  $dt \leq 40$  ms. In contrast, both RB and UB report consistently higher errors even at fine sampling, with  $d_f$  and  $\epsilon_{\max} > 50\%$  over almost all evaluated resolutions.

With respect to spatiotemporal tendencies, vWERP exhibited no strong favoring of spatial or temporal refinement over the entire evaluated range: a twofold increase in spatial sampling (1 to 0.5, or 0.5 to 0.25 mm) rendered an average decrease in  $d_f$  by 20%, whereas a twofold increase in temporal sampling (80 to 40, or 40 to 20 ms) renders an average decrease in  $d_f$  by 28%. However, for all data at which  $dt \leq 40$  ms, a stronger dependency on spatial resolution is evident (twofold temporal vs. twofold spatial increase rendering a decrease in  $d_f$  by 12 vs. 21%, respectively). For RB and UB,

only marginal improvements are observed with increasing spatiotemporal resolution, notably when using the highest sampling (for which  $d_f = 56.8\%$  and  $39.8\%$  for RB and UB, respectively).

Linear regression plots are given in Figure 4. At  $dx = 1$  mm systematic underestimation bias is evident in all three methods (linear regression slope  $k = 0.44$ ,  $0.46$ , and  $0.55$  for RB, UB, and vWERP, respectively). As spatial sampling increases, slopes are increased, however, accurate estimates are only achieved using vWERP: at  $dx = 0.25$  mm,  $k = 0.49$ ,  $0.51$ , and  $1.01$  for RB, UB, and vWERP. Different trends also seem evident for different vascular sections. The RICA-RMCA and LICA-LMCA sections (green and yellow in Figure 4) exhibit

different regression slopes for RB and UB over all spatial ranges (RICA-RMCA having on average  $k = 0.64$  and  $0.66$  for RB and UB, vs. LICA-LMCA having on average  $k = 0.34$  and  $0.40$ ), and the relationship between resolutions also vary as a function of assessed vascular section. For  $\nu$ WERP, the same separation is not visible at higher resolution, however at  $dx = 1$  mm, the non-bifurcated ICA sections (blue and red in Figure 4) have distinctly different regression slopes compared to the ICA-MCAs ( $k = 1.04$  for RICA/LICA vs.  $k = 0.65$  for RICA-RMCA/LICA-LMCA). Still, the relationship between resolutions varies as a function of assessed vascular section.

### 3.1.2 | Intersubject validation and noise sensitivity

For the intersubject validation and noise sensitivity analysis,  $d_f$  and  $\epsilon_{max}$  are given in Table 2, shown for increasing SNR.

Overall, the addition of noise does not significantly impact the accuracy in estimated relative pressure: between a high- and low-noise configuration (SNR = 10 vs. 30),  $d_f$  and  $\epsilon_{max}$  changes by <7% over all evaluated estimation methods, respectively (see Table 2). This behavior is also visually apparent in Figure 5, showing example output of relative pressures in Subject 3. Furthermore, the dependency on spatial resolution observed in Section 3.1.1 seem to be maintained even with the inclusion of image noise. As presented for a high-noise configuration (SNR = 10) in Figure 3, all methods exhibit underestimation bias at  $dx = 1$  mm (linear regression slope of  $k = 0.42, 0.43,$  and  $0.55$  for RB, UB, and  $\nu$ WERP, respectively, at SNR = 10). At  $dx = 0.5$  mm, the

underestimation persists for RB and UB, however diminishes for  $\nu$ WERP ( $k = 0.96$  at SNR = 10).

### 3.2 | In vivo assessment of cerebrovascular relative pressure estimates

In vivo relative pressure traces through the LICA-LMCA section of a selection of study subjects are provided Figure 7. Bland-Altman plots comparing output at  $dx = 1.1$  and  $0.8$  mm for all eight subjects are provided in Figure 8. Linear regression plots of the same data is also given in Supplementary Information Figure S2.

For  $\nu$ WERP, estimates are within the range of 0-7 mm Hg (see Figure 5), with peak relative pressures at  $2.9 \pm 1.7$  mm Hg at  $dx = 1.1$  mm, and  $3.8 \pm 1.8$  mm Hg at  $dx = 0.8$  mm. No differences are observed between right and left ICA-MCA (peak relative pressure in right vs. left-hand ICA-MCA being  $3.3 \pm 1.8$  vs.  $4.3 \pm 1.8$  mm Hg at  $dx = 0.8$  mm). Estimates are consistently lower at  $dx = 1.1$  mm with an average shift of around 0.9 mm Hg.

For RB and UB, lower peak relative pressures are observed (for RB:  $1.3 \pm 1.3$  mm Hg at  $dx = 1.1$  mm, vs.  $1.3 \pm 1.3$  mm Hg at  $dx = 0.8$  mm; for UB:  $1.5 \pm 1.3$  mm Hg at  $dx = 1.1$  mm, vs.  $1.5 \pm 1.2$  mm Hg at  $dx = 0.8$  mm), however, again with no distinct difference between right and left-hand side ICA-MCA. Furthermore, no specific bias is observed between the two resolutions (mean average shift of  $m = -0.2$  between  $dx = 1.1$  vs.  $0.8$  mm), although, no correlation is observed between the two resolutions ( $k < 0.1$  for both RB and UB, see Supplementary Information Figure S2).

**TABLE 2** Noise sensitivity analysis, performed over all in silico subjects. Results are presented in the top rows for the normalized Fréchet distance  $d_f$ , estimating the mean similarity between estimated and true relative pressure, and in the bottom rows for the maximum relative error  $\epsilon_{max}$ . Furthermore, results are provided separately for  $dx = 1.0$  vs.  $0.5$  mm

		RB		UB		$\nu$ WERP	
		$d_f$		$d_f$		$d_f$	
SNR	$dx$	1.0 mm	0.5 mm	1.0 mm	0.5 mm	1.0 mm	0.5 mm
30		$75.2 \pm 5.8$	$76.7 \pm 4.6$	$67.2 \pm 5.8$	$68.3 \pm 4.6$	$25.4 \pm 3.1$	$8.1 \pm 0.9$
20		$74.4 \pm 9.0$	$76.3 \pm 6.7$	$66.6 \pm 8.9$	$68.3 \pm 6.9$	$25.2 \pm 4.8$	$8.1 \pm 1.3$
10		$71.8 \pm 15.4$	$73.4 \pm 15.8$	$66.3 \pm 17.2$	$66.8 \pm 15.9$	$25.0 \pm 7.7$	$8.6 \pm 2.9$
		$\epsilon_{max}$		$\epsilon_{max}$		$\epsilon_{max}$	
SNR	$dx$	1.0 mm	0.5 mm	1.0 mm	0.5 mm	1.0 mm	0.5 mm
30		$77.7 \pm 5.4$	$74.4 \pm 3.9$	$58.3 \pm 5.7$	$65.4 \pm 4.1$	$27.2 \pm 4.1$	$4.7 \pm 1.4$
20		$77.4 \pm 6.5$	$74.2 \pm 5.5$	$66.4 \pm 6.7$	$65.2 \pm 5.8$	$27.6 \pm 6.1$	$4.6 \pm 2.1$
10		$76.4 \pm 12.8$	$74.1 \pm 10.7$	$65.2 \pm 13.3$	$65.0 \pm 11.1$	$28.1 \pm 11.5$	$4.8 \pm 3.9$

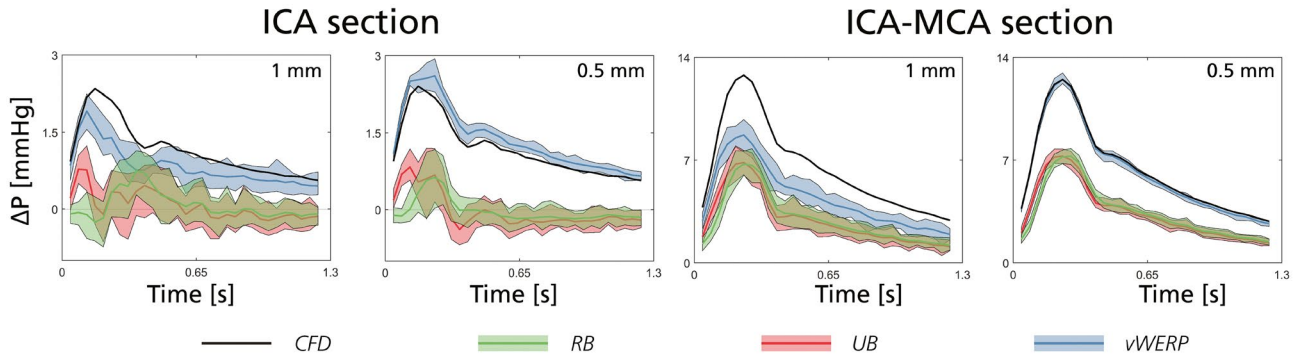

**FIGURE 5** Relative pressure traces through Subject 3, shown for the left ICA (left) and LICA-LMCA (right) section, respectively, at a high-noise configuration (SNR = 10). For both sections, results are shown for  $dx = 1$  mm and 0.5 mm. In each graph, data are shown for reference CFD (black), RB (green), UB (red), and vWERP (blue), with the shaded areas showing the extent over all evaluated noise tests ( $n = 25$ )



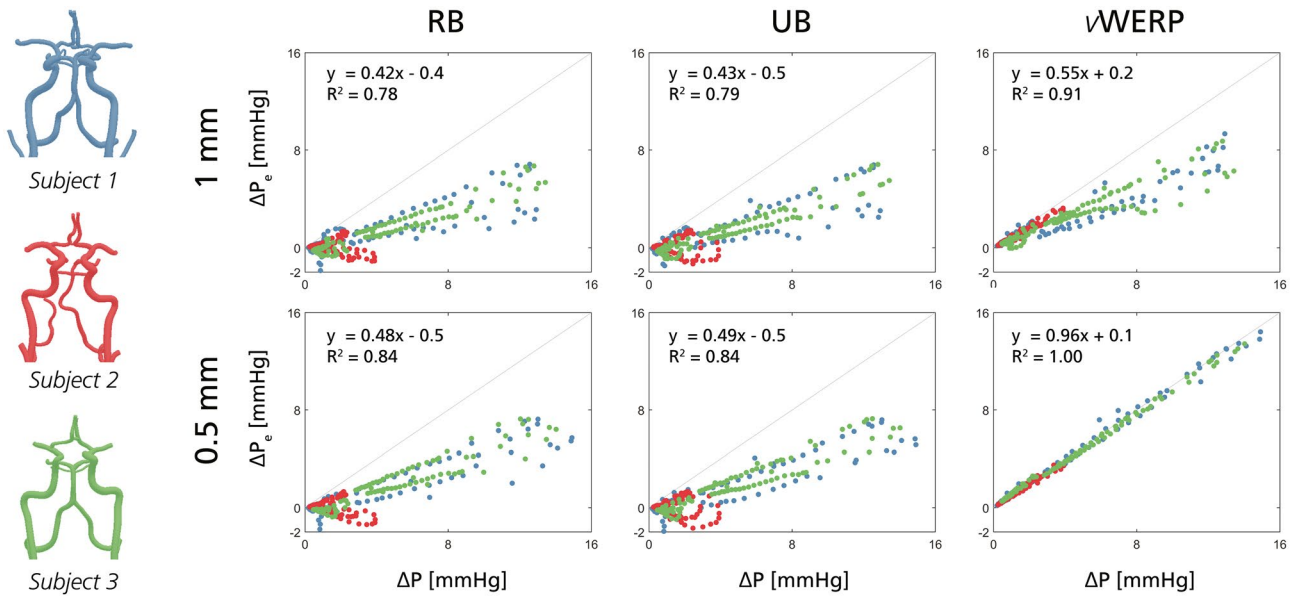

**FIGURE 6** Linear regression plots for the intersubject validation study, shown for the high-noise configuration (SNR = 10). Results are shown for RB, UB, and vWERP, with estimates evaluated at  $dx = 1.0$  (top row) and 0.5 mm (bottom row), respectively. Furthermore, data from each subject are given a specific color (Subject 1 in blue, Subject 2 in red, and Subject 3 in green)



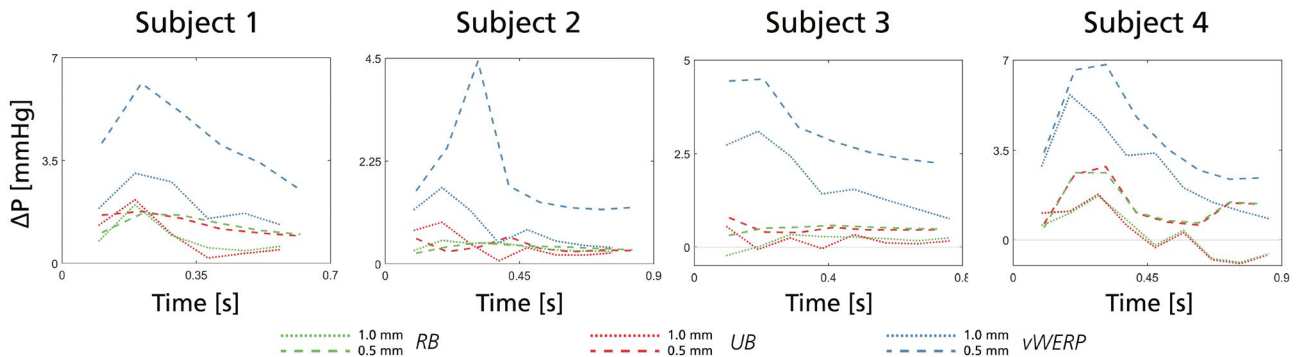

**FIGURE 7** Traces of relative pressure through the LICA-LMCA section of four subjects, shown for RB (green), UB (red), and vWERP (blue), respectively. For each method, estimates are provided at  $dx = 1.1$  mm (dotted) and  $dx = 0.8$  mm (dashed), respectively



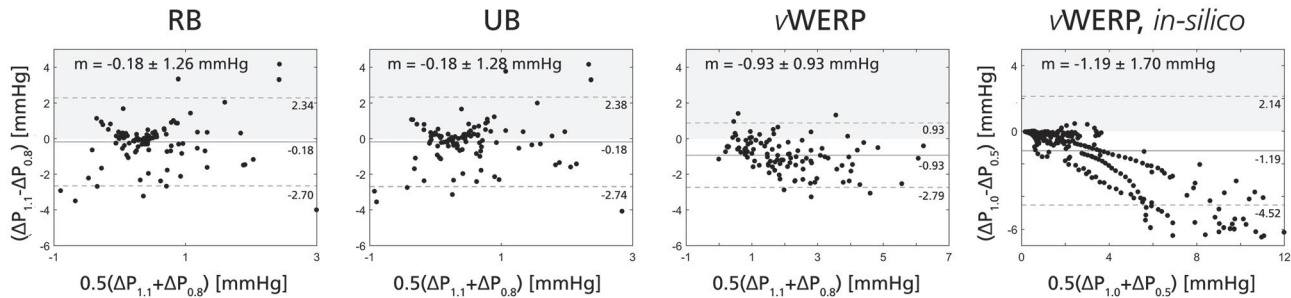

**FIGURE 8** Bland-Altman plots comparing relative pressure estimates for all eight subjects, obtained at  $dx = 1.1$  vs.  $0.8$  mm using RB, UB, and vWERP, respectively. For reference, vWERP results at  $dx = 1.0$  vs.  $0.5$  mm from the in silico tests (Section 3.1) are shown at the far right

For reference, Bland-Altman data for the vWERP estimates at  $dx = 1.0$  vs.  $0.5$  mm for the in silico datasets (from the tests in Section 3.1.2) is also provided in Figure 8.

## 4 | DISCUSSION

In this study, we evaluated the use of 4D Flow MRI to quantify cerebrovascular relative pressure. Using patient-specific in silico models, we showed that accurate estimates can be achieved, but that they depend on both utilized image resolution and estimation approach: at  $dx < 0.75$  mm vWERP recovers relative pressures at high accuracy, whereas a persistent underestimation bias seem to prevail for the Bernoulli-based techniques regardless of resolution. This behavior is also indicated in vivo, underlining the implications of our findings. Our study thus illustrates the potential benefits and challenges of using 4D Flow MRI to quantify cerebrovascular relative pressure.

### 4.1 | Quantification and validation of image-based cerebrovascular relative pressure mapping

#### 4.1.1 | Full-field vWERP estimation

From the in silico analysis, vWERP—a method originating from a full-field fluid mechanical description, and avoiding having any major assumptions imposed on the imaged flow—proved to be the most effective in accurately probing relative pressure. Still, results underline how accuracy is directly dependent on sufficient spatiotemporal sampling.

Systematic underestimation seemed evident at  $dx = 1$  mm, whereas accuracy improved distinctly for  $dx \leq 0.75$  mm: relative errors being consistently kept  $<10\%$ , absolute errors being  $<0.5$  mm Hg, and a virtual 1:1 correlation recovered between true and estimated data at  $dx \leq 0.5$  mm. Importantly, at  $dx \leq 0.5$  mm, accurate estimates were achieved through all sections, in all subjects, and over all noise-levels, highlighting general applicability of the method. Mild dependency was also

observed with respect to temporal sampling, however these effects were only minor for  $dt \leq 40$  ms. As such, our observations indicate that spatial features drive cerebrovascular relative pressure, including spatial flow paths and flow gradients, and that emphasis should be given to spatial sampling when attempting to quantify cerebrovascular relative pressures.

Interestingly, this spatial dependency seems most pronounced in the ICA-MCA sections, where the narrower and more tortuous anatomy (as compared to the straighter ICA sections) makes the relative pressure estimates more dependent on accurate spatial sampling. As such, if probing predominantly larger cerebrovascular vessels (the cervical ICA, the dural sinuses) lower resolution could suffice, still, increased spatial sampling should be prioritized if permitted.

#### 4.1.2 | Reduced-field Bernoulli-based estimates

In comparison, both Bernoulli-based methods reported higher errors throughout the in silico tests. Output data also indicate inherent obstacles associated with Bernoulli-based estimations, with only minor improvements observed with increasing spatiotemporal sampling, and pronounced errors reported over all noise levels. Importantly, data also show how the relationship between Bernoulli-based estimates and ground truth data varies as a function of probed vascular section (Figure 4), evaluated subject (Figure 5), and between different resolution levels. This highlights how RB or UB errors cannot simply be compensated for by a systematic correction shift, but that it has to be tailored for each single subject and vessel section evaluated, respectively. To appreciate these observed deviations, it is imperative to understand the fundamental model assumptions of both RB and UB:

As outlined in Section 2.1, RB is based on a number of assumptions that might not hold true in the cerebrovasculature. First, transient and viscous effects are assumed negligible, meaning that the method is not optimized to capture temporal variations in relative pressure. Second, RB assumes unidirectional flow, where complex

3D motion is reduced to the peak velocity estimates of Equation (3). While this might hold true in instances of fast flowing blood ejected through narrow sections, the same might not be said throughout the tortuous cerebrovasculature, and estimation bias is frequently reported even under idealized flow settings.<sup>15,16,18</sup> Our findings thus corroborate difficulties associated with RB, and highlight challenges associated with using the approach in the cerebrovasculature.

UB comes with fewer assumptions, however, still reduces evaluation to an integration line  $\mathbf{p}(s)$  as per Equation (5). As outlined in Section 2.1, this only holds true when  $\mathbf{p}(s)$  follows a *physiological streamline*,<sup>49</sup> and if instead using a user-defined integration line (eg, the vessel centerline) the conversion from Equation (4) to Equation (5) is no longer valid. In fact, if reverting back to the full Euler form provided in Equation (4)—where method output is no longer dependent on the choice of integration path—distinct improvement in method accuracy is observed (see Supplementary Information S2), highlighting that it is indeed the choice of integration line that obstructs UB accuracy. Nevertheless, reported errors for the full Euler UB approach are still comparably larger than those reported using  $\nu$ WERP highlighting that viscous effects—overlooked in any of the UB formulations—play a noticeable role in the development of relative pressure in the brain.

## 4.2 | In vivo feasibility and clinical contextualization

In Section 3.2, cerebrovascular relative pressures were derived in an *in vivo* cohort. Although ground truth pressure measurements were unavailable, the trends observed *in silico* were also mirrored *in vivo*. First, Bernoulli-based estimates report no specific bias, although also no observable correlation between different spatial resolutions (see Supplementary Information Figure S2, with  $k < 0.1$  and  $R^2 < 0.1$ , for both RB and UB comparing  $dx = 1.1$  vs.  $0.8$  mm), indicating inherent difficulties in reliably extracting cerebrovascular relative pressure. Second,  $\nu$ WERP generates more physiological observable features (systolic peaks in relative pressure seen over multiple subjects in Figure 7), while still highlighting dependency on spatial resolution. In fact,  $\nu$ WERP output behaves in a very similar manner as observed in the corresponding *in silico* data (both in Figure 8 and Supplementary Information Figure S2), underlining the plausibility of these findings.

Comparing *in silico* and *in vivo* further, estimated relative pressure *in vivo* ranges up to 7 mmHg, whereas corresponding *in silico* data spans almost 15 mmHg. Direct comparison between the two datasets is challenging, with the two originating from different cohorts with different underlying

anatomies, disease, and even acquisition settings. Still, these observed discrepancies could occur for a number of reasons. First, even though *in vivo* vascular sections were selected to mimic those chosen *in silico*, the field-of-view of the *in vivo* scan did occasionally not include the petrous section of the ICA. In these cases, a more caudal plane was selected, resulting in a shorter vascular domain and possibly lower relative pressures. Second, the *in vivo* cohort consisted of exclusively healthy volunteers, whereas the *in silico* models included moderate-to-severe stenoses on caudal sections of the ICA; features known to generate increased pressure changes. Lastly, the *in silico* data represent an idealization of the *in vivo* equivalent, where acquisition inaccuracies might influence the *in vivo* data to an extent not covered by the simulated data. Likewise, it should be noted that neither of the *in vivo* resolutions were within what was noted to be sufficient spatial sampling (ie,  $dx < 0.75$  mm), and with previous studies indicating how acquiring 4D Flow MRI in vessels with  $\leq 3$  voxels in diameter can cause a shift in flow accuracy,<sup>30</sup> true *in vivo* relative pressure might in fact be above those reported at  $dx = 0.8$  mm. Future direct comparison between CFD-generated data and 4D Flow MRI from the very same patient could help clarify possible discrepancies noted above.

It is worth contrasting observed findings to previously published data on cerebrovascular relative pressure. Using invasive catheterization, both Han et al<sup>21</sup> and Miao et al<sup>22</sup> evaluated pressure changes over larger cerebrovascular arteries before and after interventional stenting, reporting post-procedural values of around 11-13 mmHg; similar to those reported in our non-stenosed data. For image-based assessments, Vali et al<sup>18</sup> quantified pressure changes over stenosed cerebrovascular sections using 4D Flow MRI, with reported magnitudes of up to 5 mmHg. However, pressure estimates were extracted over highly regional sections using a Bernoulli-based approach at  $dx \geq 0.8$  mm. The deviations observed in our study suggests that using RB and UB might have influenced these results. When it comes to alternative methods based on full-field data, Rivera-Rivera et al<sup>4</sup> extracted relative pressures directly from the Navier-Stokes equations using 4D Flow MRI data, reporting much milder pressure changes, however, doing so in the dural sinus where significantly lower flow velocities prevail. Similarly, Zhang et al<sup>35</sup> reported lower relative pressure magnitudes in aneurysmal geometries using a error-weighted PPE approach, however, acknowledged that the extension of their approach into narrower segments is limited due to the need for central difference gradient estimators. Still, assessment similar to that performed in this study (mapping spatiotemporal dependence and noise sensitivity in a cerebrovascular setting) remains to be performed for these alternative full-field techniques.

A variety of computational studies have also been performed, assessing pressure changes over diseased cerebrovascular section. Schirmer et al<sup>50</sup> used CFD-modeling to

assess stenosed ICA and MCA sections, indicating peak pressure drops of 27 mm Hg for stenosis above 75%, with higher magnitudes reported at higher constriction.<sup>51</sup> For non-stenosed anatomies, Reymond et al<sup>52</sup> evaluated pressure changes throughout the cardiovascular system, indicating that pronounced pressure changes are observed at the transition from ICA-MCA, with magnitudes similar to those indicated in our study (10-15 mm Hg). Similarly, Blanco et al<sup>53</sup> used lumped parameter modeling to describe pressure drops in the initial arterial section of the cerebrovasculature, reporting pressure drops of 18 mm Hg in normotensive patients, again similar to those found in our *in silico* data. However, an in-depth analysis of the differences between simulated and acquired data would require further study beyond the scope of this paper.

### 4.3 | Limitations

Validations in this study were performed exclusively *in silico*, with *in vivo* data used to infer similar mechanisms. Thus, important experimental *in vitro* or clinical *in vivo* validation against invasive catheterization thus remains to be performed. However, while dedicated patient-specific *in vitro* setups are emerging,<sup>54</sup> such testing requires infrastructure not currently available within the scope of this paper. Continuing, acquiring invasive pressure data in conjunction with *in vitro* or *in vivo* 4D Flow MRI comes with its own unique challenges (co-registration, catheter-induced flow disturbances), especially in the cerebrovasculature. With *v*WERP successfully validated in narrow adolescent aortas,<sup>17</sup> and with alternative approaches showing limited performance in representative reference data,<sup>18,36</sup> the derived *v*WERP behavior still bears potential for improved cerebrovascular relative pressure mapping, and the purpose of this work should instead be to highlight innate dependencies on spatiotemporal resolution when probing for cerebrovascular relative pressure—present even under idealized *in silico* settings. Nevertheless, experimental validation represents an important extension of our current work, and should be the focus of subsequent studies.

Though sampled onto an image-equivalent grid, the *in silico* data represent an idealized version of an *in vivo* scan. Nevertheless, the noise sensitivity analysis highlights the robustness of *v*WERP, in part coming from its integrative nature. Still, for clinical translation care should be taken to correct for possible spurious data points or flow field errors.

Last, even though 4D Flow MRI sequences are part of most contemporary scanners, its acquisition is not considered routine, limiting the applicability of our findings. However, as our study indicates, the complex 3D nature of cerebrovascular flow might be an incentive for including full-field imaging, in order to accurately probe hemodynamic change.

Furthermore, even though the required spatial resolution derived *in silico* ( $dx < 0.75$  mm) is at the limit of what can today be achieved using routine scanners, continuous developments keeps pushing the envelope of achievable resolutions (a very recent study on intracranial 4D Flow MRI reported acquisitions at  $dx = 0.5$  mm using a combination of pseudospiral Cartesian undersampling and compressed sensing reconstruction<sup>55</sup>). Contemporary developments in the field of machine learning also promises super-resolution abilities for 4D Flow MRI data,<sup>56</sup> showing promise for high-resolution full-field flow imaging.

### 4.4 | Clinical outlook

For cerebrovascular disease, diagnostic practice is still mainly driven by anatomical assessment of symptomatic patients, using aneurysmal size or stenosis degree to stratify risk.<sup>57,58</sup> Several studies have however highlighted how the inclusion of flow and pressure could improve assessment,<sup>1,59</sup> and with the cerebrovasculature characterized by complex flow<sup>3,8,9</sup> distributing through an intricate vascular network, full-field flow imaging has the potential to provide invaluable insights into apparent disease state. When combined with an approach such as *v*WERP, clinically established biomarkers of relative pressure could now also be applied in a more complex cerebrovascular setting.

Even though the narrow cerebrovasculature puts certain demands on spatiotemporal sampling, the current study outlines requirements with which accurate assessments can be achieved. Furthermore, with *v*WERP acting directly on imaged full-field data, it serves as a viable tool bringing cerebrovascular relative pressure estimates closer to clinical reality.

## 5 | CONCLUSION

We presented a systematic evaluation of image-based relative pressure mapping in the cerebrovasculature, showing how accurate estimates can be achieved using 4D Flow MRI. Our data highlight that output is directly dependent on utilized image resolution ( $dx < 0.75$  mm indicated through the CoW *in silico*) and estimation approach (accurate estimates achieved using the full-field *v*WERP method, while consistent underestimation bias seem evident with comparable Bernoulli-based techniques). Results are also corroborated by similar findings indicated in a feasibility *in vivo* analysis. With continued clinical validation, and with technical advancements pushing high-resolution scans into clinical practice, 4D Flow MRI in combination with *v*WERP thus has definite potential to provide added diagnostic value in a clinical cerebrovascular setting.

## ACKNOWLEDGEMENTS

D.M. holds a Knut and Alice Wallenberg Foundation scholarship for postdoctoral studies at Massachusetts Institute of Technology. J.S. is supported by a University of Michigan Rackham Predoctoral Fellowship. M.A. was supported by a Ruth L. Kirschstein National Research Service Award (NIH F30 HL140910) and the Northwestern - Medical Science Training Program (NIH T32 GM815229). E.R.E. was funded in part by NIH R01 49039. A.A.Y. acknowledges core funding from the Wellcome/EPSRC Centre for Medical Engineering (WT203148/Z/16/Z) and the London Medical Imaging and AI Centre for Value-Based Healthcare. D.N. would like to acknowledge funding from Engineering and Physical Sciences Research Council (EP/N011554/1 and EP/R003866/1).

## ORCID

David Marlevi  <https://orcid.org/0000-0003-1002-2070>

Jonas Schollenberger  <http://orcid.org/0000-0002-9245-3984>

## REFERENCES

- Leng X, Wong KS, Liebeskind DS. Evaluating intracranial atherosclerosis rather than intracranial stenosis. *Stroke*. 2014;45:645-651.
- Liebeskind DS, Kosinski AS, Lynn MJ, et al. Noninvasive fractional flow on mra predicts stroke risk of intracranial stenosis. *J Neuroimaging*. 2015;25:87-91.
- Penn DL, Komotar RJ, Connolly ES. Hemodynamic mechanisms underlying cerebral aneurysm pathogenesis. *J Clin Neurosci*. 2011;18:1435-1438.
- Rivera-Rivera LA, Johnson KM, Turski PA, Wieben O. Pressure mapping and hemodynamic assessment of intracranial dural sinuses and dural arteriovenous fistulas with 4D flow MRI. *Am J Neuroradiol*. 2018;39:485-487.
- Li Y, Ahmed R, Rivera-Rivera LA, Stadler JA III, Turski P, Aagaard-Kienitz B. Serial quantitative and qualitative measurements of flow in vein of galen malformations using 4-Dimensional flow magnetic resonance imaging [phase contrast vastly undersampled isotropic projection]. *World Neurosurg*. 2019;126:405-412.
- Thorin-Trescases N, de Montgolfier O, Pinçon A, et al. Impact of pulse pressure on cerebrovascular events leading to age-related cognitive decline. *Am J Physiol Heart Circulatory Physiol*. 2018;314:H1214-H1224.
- deMontgolfier O, Pinçon A, Pouliot P, et al. High systolic blood pressure induces cerebral microvascular endothelial dysfunction, neurovascular unit damage, and cognitive decline in mice. *Hypertension*. 2019;73:217-228.
- Hurn PD, Traystman RJ. *Overview of Cerebrovascular Hemodynamics*. San Diego, CA: Academic Press; 1997.
- Wu C, Schnell S, Vakil P, et al. In vivo assessment of the impact of regional intracranial atherosclerotic lesions on brain arterial 3D hemodynamics. *Am J Neuroradiol*. 2017;38:515-522.
- Smith SC, Feldman TE, Hirshfeld JW, et al. Guideline update for percutaneous coronary intervention: a report of the american college of cardiology/american heart association task force on practice guidelines (ACC/AHA/SCAI writing committee to update the 2001 guidelines for percutaneous coronary intervention). *J Am College Cardiol*. 2006;47:e1-e121.
- Nishimura RA, Otto CM, Bonow RO, et al. AHA/ACC focused update of the 2014 AHA/ACC guideline for the management of patients with valvular heart disease: a report of the American College of Cardiology/American Heart Association task force on clinical practice guidelines. *J Am College Cardiol*. 2017;70:252-289.
- Wyman RM, Safian RD, Portway V, Skillman JJ, McKAY RG, Baim DS. Current complications of diagnostic and therapeutic cardiac catheterization. *J Am College Cardiol*. 1988;12:1400-1406.
- Vitiello R, McCrindle BW, Nykanen D, Freedom RM, Benson LN. Complications associated with pediatric cardiac catheterization. *J Am College Cardiol*. 1998;32:1433-1440.
- Stamm RB, Martin RP. Quantification of pressure gradients across stenotic valves by Doppler ultrasound. *J Am College Cardiol*. 1983;2:707-718.
- Garcia D, Dumesnil JG, Durand L-G, Kadem L, Pibarot P. Discrepancies between catheter and Doppler estimates of valve effective orifice area can be predicted from the pressure recovery phenomenon: practical implications with regard to quantification of aortic stenosis severity. *J Am College Cardiol*. 2003;41:435-442.
- Feldman T, Guerrero M. Invasive hemodynamic versus Doppler echocardiographic assessment of aortic stenosis severity. *Catheter Cardiovasc Interv*. 2016;87:498-499.
- Marlevi D, Ruijsink B, Balmus M, et al. Estimation of cardiovascular relative pressure using virtual work-energy. *Sci Rep*. 2019;9:1375.
- Vali A, Aristova M, Vakil P, et al. Semi-automated analysis of 4D flow MRI to assess the hemodynamic impact of intracranial atherosclerotic disease. *Magn Reson Med*. 2019;82:749-762.
- Yotti R, Bermejo J, Antoranz JC, et al. Noninvasive assessment of ejection intraventricular pressure gradients. *J Am College Cardiol*. 2004;43:1654-1662.
- Firstenberg MS, Vandervoort PM, Greenberg NL, et al. Noninvasive estimation of transmitral pressure drop across the normal mitral valve in humans: importance of convective and inertial forces during left ventricular filling. *J Am College Cardiol*. 2000;36:1942-1949.
- Han Y-F, Liu W-H, Chen X-L, et al. Severity assessment of intracranial large artery stenosis by pressure gradient measurements: a feasibility study. *Catheterization Cardiovasc Interventions*. 2016;88:255-261.
- Miao Z, Liebeskind DS, Lo W, et al. Fractional flow assessment for the evaluation of intracranial atherosclerosis: a feasibility study. *Inter Neurol*. 2016;5:65-75.
- Kirsch JD, Mathur M, Johnson MH, Gowthaman G, Scutt LM. Advances in transcranial Doppler US: imaging ahead. *Radiographics*. 2013;33:E1-E14.
- Markl M, Frydrychowicz A, Kozerke S, Hope M, Wieben O. 4D flow MRI. *J Magn Reson Imaging*. 2012;36:1015-1036.
- Stankovic Z, Allen BD, Garcia J, Jarvis KB, Markl M. 4D flow imaging with MRI. *Cardiovasc Diagnosis Therapy*. 2014;4:173.
- Morgan A G, Thrippleton M J, Wardlaw J M, Marshall I . 4D flow MRI for non-invasive measurement of blood flow in the brain: a systematic review. *J Cerebral Blood Flow Metabolism*. 2020;0271678X20952014.
- Youn SW, Lee J. From 2d to 4d phase-contrast mri in the neurovascular system: Will it be a quantum jump or a fancy decoration? *J Magn Reson Imaging*. 2020. <https://doi.org/10.1002/jmri.27430>
- Liu J, Koskas L, Faraji F, et al. Highly accelerated intracranial 4D flow MRI: evaluation of healthy volunteers and patients

- with intracranial aneurysms. *Magn Reson Mater Phys Biol Med*. 2018;31:295-307.
29. Hope M, Purcell D, Hope T, et al. Complete intracranial arterial and venous blood flow evaluation with 4D flow MR imaging. *Am J Neuroradiol*. 2009;30:362-366.
  30. Aristova M, Vali A, Ansari SA, et al. Standardized evaluation of cerebral arteriovenous malformations using flow distribution network graphs and dual-venic 4D Flow MRI. *J Magn Reson Imaging*. 2019;50:1718-1730.
  31. Wu C, Ansari S, Honarmand A, et al. Evaluation of 4D vascular flow and tissue perfusion in cerebral arteriovenous malformations: influence of Spetzler-Martin grade, clinical presentation, and AVM risk factors. *Am J Neuroradiol*. 2015;36:1142-1149.
  32. Hope TA, Hope MD, Purcell DD, et al. Evaluation of intracranial stenoses and aneurysms with accelerated 4D flow. *Magn Reson Imaging*. 2010;28:41-46.
  33. Rivera-Rivera LA, Turski P, Johnson KM, et al. 4D flow MRI for intracranial hemodynamics assessment in Alzheimer's disease. *J Cerebral Blood Flow Metabolism*. 2016;36:1718-1730.
  34. Miller KB, Howery AJ, Rivera-Rivera LA, et al. Age-related reductions in cerebrovascular reactivity using 4d flow mri. *Front Aging Neurosci*. 2019;11:281.
  35. Zhang J, Brindise MC, Rothenberger S, et al. 4d flow MRI pressure estimation using velocity measurement-error-based weighted least-squares. *IEEE Trans Med Imaging*. 2019;39:1668-1680.
  36. Bertoglio C, Núñez R, Galarce F, Nordsletten D, Osses A. Relative pressure estimation from velocity measurements in blood flows: State-of-the-art and new approaches. *Int J Numer Methods Biomed Eng*. 2018;34:e2925
  37. Donati F, Nordsletten D A, Smith N P, Lamata P. Pressure mapping from flow imaging: enhancing computation of the viscous term through velocity reconstruction in near-wall regions. In *2014 36th Annual International Conference of the IEEE Engineering in Medicine and Biology Society*. IEEE, pp. 5097-5100.
  38. Švihlová H, Hron J, Málek J, Rajagopal K, Rajagopal K. Determination of pressure data from velocity data with a view toward its application in cardiovascular mechanics. Part 1. Theoretical considerations. *Inter J Eng Sci*. 2016;105:108-127.
  39. Firstenberg MS, Smedira NG, Greenberg NL, et al. Relationship between early diastolic intraventricular pressure gradients, an index of elastic recoil, and improvements in systolic and diastolic function. *Circulation*. 2001;104:1-330.
  40. Marlevi D, Ha H, Dillon-Murphy D, et al. Non-invasive estimation of relative pressure in turbulent flow using virtual work-energy. *Med Image Anal*. 2020a;60:101627
  41. Marlevi D, Balmus M, Hessenthaler A, et al. Non-invasive estimation of relative pressure for intracardiac flows using virtual work-energy. *Med Image Anal*. 2020b;101948.
  42. Schollenberger J, Figueroa CA, Nielsen J-F, Hernandez-Garcia L. Practical considerations for territorial perfusion mapping in the cerebral circulation using super-selective pseudo-continuous arterial spin labeling. *Magn Reson Med*. 2020;83:492-504.
  43. Schollenberger J, Osborne NH, Hernandez-Garcia L, Figueroa CA. A combined computational fluid dynamics and MRI arterial spin labeling modeling strategy to quantify patient-specific cerebral hemodynamics in cerebrovascular occlusive disease. *bioRxiv*. 2021.
  44. Arthurs CJ, Khlebnikov R, Melville A. CRIMSON: an open-source software framework for cardiovascular integrated modelling and simulation. *bioRxiv*. 2020.
  45. Schnell S, Ansari SA, Wu C, et al. Accelerated dual-venic 4D flow MRI for neurovascular applications. *J Magn Reson Imaging*. 2017;46:102-114.
  46. Walker PG, Cranney GB, Scheidegger MB, Waseleski G, Pohost GM, Yoganathan AP. Semiautomated method for noise reduction and background phase error correction in MR phase velocity data. *J Magn Reson Imaging*. 1993;3:521-530.
  47. Bernstein MA, Zhou XJ, Polzin JA, et al. Concomitant gradient terms in phase contrast MR: analysis and correction. *Magn Reson Med*. 1998;39:300-308.
  48. Schrauben E, Wählin A, Ambarki K, et al. Fast 4D flow MRI intracranial segmentation and quantification in tortuous arteries. *J Magn Reson Imaging*. 2015;42:1458-1464.
  49. Segletes SB, Walters WP. A note on the application of the extended Bernoulli equation. *Inter J Impact Eng*. 2002;27:561-576.
  50. Schirmer CM, Malek AM. Prediction of complex flow patterns in intracranial atherosclerotic disease using computational fluid dynamics. *Neurosurgery*. 2007;61:842-852.
  51. Leng X, Scalzo F, Ip HL, et al. Computational fluid dynamics modeling of symptomatic intracranial atherosclerosis may predict risk of stroke recurrence. *PLoS One*. 2014;9:e97531
  52. Reymond P, Perren F, Lazeyras F, Stergiopulos N. Patient-specific mean pressure drop in the systemic arterial tree, a comparison between 1-D and 3-D models. *J Biomech*. 2012;45:2499-2505.
  53. Blanco PJ, Müller LO, Spence JD. Blood pressure gradients in cerebral arteries: a clue to pathogenesis of cerebral small vessel disease. *Stroke Vasc Neurol*. 2017;2:108-117.
  54. Ruedinger KL, Medero R, Roldán-Alzate A. Fabrication of low-cost patient-specific vascular models for particle image velocimetry. *Cardiovasc Eng Technol*. 2019;10:500-507.
  55. Gottwald L, Töger J, Bloch KM, et al. High spatiotemporal resolution 4D flow MRI of intracranial aneurysms at 7T in 10 minutes. *Am J Neuroradiol*. 2020;41:1201-1208.
  56. Ferdian E, Suinesiaputra A, Dubowitz DJ, et al. 4DFlowNet: super-resolution 4D Flow MRI using deep learning and computational fluid dynamics. *Front Phys*. 2020;8:138.
  57. Samuels OB, Joseph GJ, Lynn MJ, Smith HA, Chimowitz MI. A standardized method for measuring intracranial arterial stenosis. *Am J Neuroradiol*. 2000;21:643-646.
  58. Orz Y, Kobayashi S, Osawa M, Tanaka Y. Aneurysm size: a prognostic factor for rupture. *Br J Neurosurg*. 1997;11:144-149.
  59. Liebeskind DS, Feldmann E. Fractional flow in cerebrovascular disorders. *Inter Neurol*. 2012;1:87-99.

## SUPPORTING INFORMATION

Additional supporting information may be found online in the Supporting Information section.

**FIGURE S1** Estimated relative pressures through the right ICA (left) and the right ICA-MCA section (right) in Subject 1. For both sections, results are shown for  $dx = 1$  and  $0.5$  mm, with  $dt = 40$  ms in both instances. In each graph, relative pressure estimates are given for RB (green dashed), UB (red dashed),  $\mathbf{V}$ WERP (blue dashed), and true estimate given by voxelized equivalents of the CFD pressure field generated at the identical spatiotemporal sampling (black solid)

**FIGURE S2** Linear regression plots, comparing relative pressure estimates obtained at  $dx = 1.1$  vs.  $0.8$  mm using RB,

UB, and  $\mathbf{V}$ WERP, respectively. For reference,  $\mathbf{V}$ WERP results at  $dx = 1.0$  vs.  $0.5$  mm from the in silico tests (Section 3.1) are shown at the far right

**FIGURE S3** Results from both the in silico (spatiotemporal analysis from Section 2.2.2, shown for  $dx = 1.0$  and  $0.5$  mm, cf. Figure 4) and in vivo analysis (linear regression and Bland-Altman plot for  $dx = 1.1$  vs.  $0.8$  mm, cf. Figure 8), utilizing a full Euler UB expression, including  $\nabla\mathbf{v}$  in the expression of the advective term

**How to cite this article:** Marlevi D, Schollenberger J, Aristova M, et al. Noninvasive quantification of cerebrovascular pressure changes using 4D Flow MRI. *Magn Reson Med.* 2021;86:3096–3110. <https://doi.org/10.1002/mrm.28928>