Duan Deng-Hui (Orcid ID: 0000-0003-2547-7246) Yuan Qiao (Orcid ID: 0000-0002-9303-8133) Wang Hom-Lay (Orcid ID: 0000-0003-4238-1799)

Title: A Three-in-One Alveolar Process Reconstruction Protocol For Maxillary Molar Sites With Severe Residual Bone Height Deficiency: A Proof-of-Concept Pilot Study Running title: Sinus floor elevation through an intrasocket window

Authors:

Deng-Hui Duan, DDS; Department of Oral and Maxillofacial Surgery, Peking University School and Hospital of Stomatology, No. 22, Zhongguancun South Avenue, HaiDian District, Beijing, 100081, P.R. China.

En-Bo Wang, DDS; Department of Oral and Maxillofacial Surgery, Peking University School and Hospital of Stomatology, No. 22, Zhongguancun South Avenue, HaiDian District, Beijing, 100081, P.R. China.

Jian-Yun Zhang, DDS; Department of Oral and Maxillofacial Pathology, Peking University School and Hospital of Stomatology, No. 22, Zhongguancun South Avenue, HaiDian District, Beijing, 100081, P.R. China.

Qiao Yuan, DDS; Department of Periodontics, Peking University School and Hospital of Stomatology, No. 22, Zhongguancun South Avenue, HaiDian District, Beijing,

100081, P.R. China.

This article is protected by copyright. All rights reserved.

This is the author manuscript accepted for publication and has undergone full peer review but has not been through the copyediting, typesetting, pagination and proofreading process, which may lead to differences between this version and the Version of Record. Please cite this article as doi: 10.1111/cid.13096

Hom-Lay Wang, DDS, PhD; Department of Periodontics and Oral Medicine, School of Dentistry, University of Michigan, Ann Arbor, MI, 48109, USA.

Corresponding Author:

En-Bo Wang, DDS; Department of Oral and Maxillofacial Surgery, Peking University School and Hospital of Stomatology, No. 22, Zhongguancun South Avenue, HaiDian District, Beijing, 100081, P.R. China. E-mail: ebwang-hlg@163.com

Author contributions: DHD contributed to the surgical conception and design; data acquisition, analysis, and interpretation; and drafting of the manuscript. EBW contributed to the surgical conception and design, interpretation of important intellectual content, and final approval. JYZ contributed to biopsy treatment and analysis. QY contributed to the periodontal evaluation. HLW contributed to the critical revision of the manuscript and final approval.

Funding information: There is no funding support on this study.

Acknowledgements: The authors would like to thank Dr. Z. Liu for her help with the statistical analysis.

Conflicts of Interest: All authors do not have any financial interests, either directly or indirectly, in the products or information listed in the paper.

Ethics Statement: Ethical approval was obtained from the ethics committee of

Peking University School and Hospital of Stomatology.

Data Availability Statement: The data sets used and/or analyzed during the current study are available from the corresponding author on reasonable request

Clinical trial register name: Minimally invasive reconstruction of alveolar ridge with severe defect of extraction socket in maxillary molar area. http://www.chictr.org.cn/edit.aspx?pid=136686&htm=4

Clinical trial registration number: ChiCTR2100053254

Abstract

Background: Implant placement in maxillary molar sites with severe height deficiency often requires multiple surgeries, which was time-consuming, invasive, and subject to serious postoperative complications.

Purpose: To introduce and assess a three-in-one technique (extraction, alveolar ridge preservation (ARP), and sinus elevation) for augmenting deficiency maxillary molar alveolar ridges.

Material and methods: Fourteen patients with severe posterior maxillary ridge height deficiency underwent extraction, sinus elevation via an intrasocket window and ARP using sticky bone and then covered with acellular dermal matrix (ADM). Primary closure was intentionally not obtained. Cone-beam computed tomography and periapical radiography were used to measure dimensional ridge changes over time.

Bone biopsies were taken at implant placement 7–21 months after surgery, which proceeded without additional grafting. Peri-implant soft tissue was assessed after 8–12 months of functional loading.

Results: Maxillary molar sites (13 first molars, 1 second molar) with a mean sinus floor height of 1.73 \pm 0.86 mm and mean buccal plate thickness of 1.62 mm \pm 1.15 mm were elevated and grafted. Immediately after surgery, the mean sinus floor height was 14.03 \pm 1.97 mm and the alveolar thickness at virtual implant platform level was 12.99 \pm 1.88 mm. After 5–9 months healing, those measurements decreased by 2.45 \pm 1.73 mm (p = .000) and 3.88 \pm 3.95 mm (p = .006), respectively. Healed ridges were composed of 18.74 \pm 4.34% mean vital bone and 19.08 \pm 9.10% mean residual graft. After 8–12 months of functional loading, the peri-implant tissue appeared healthy, and there was a mean marginal bone loss of 0.12 \pm 0.11 mm.

Conclusions: For maxillary first molar sites with severe sinus floor height deficiency, this minimally invasive three-in-one treatment allows for uncomplicated implant placement and short-term functional stability.

What is known:

Implant placement in severely damaged maxillary molar sites often requires substantial ridge augmentation performed over multiple surgeries.

What this study adds:

Simultaneous extraction, alveolar ridge preservation, and crestal approach through socket sinus elevation with open healing may streamline the therapeutic process and

may be a valid alternative to orthodox staged therapies for ridge development at severely compromised maxillary molar sites

KEYWORDS: sinus floor augmentation, alveolar process, bone regeneration, conebeam computed tomography, tooth extraction

1. INTRODUCTION

Vertical deficiency in the posterior maxilla results from sinus pneumatization and resorption of the alveolar crest (1-3), which contribute to 12–30% and 70–88% of height loss, respectively (4, 5). Alveolar ridge preservation (ARP) of posterior extraction sockets effectively promotes tissue regeneration and maintains bone dimensions (1, 3, 6, 7). Although ARP-treated sockets demonstrate a significantly greater post-extraction bone height than non-grafted sockets (7.30 mm versus 4.83 mm, respectively), 16.7–57.1% of ARP-treated maxillary molar sites require additional sinus augmentation (1). Lateral window sinus elevation has been the conventional treatment of choice for implant site development of severely damaged ridges (8, 9). However, the lateral window approach may be time-consuming, invasive, and subject to serious postoperative complications (6, 10, 11).

Biological additives such as platelet-rich fibrin (PRF) have been proposed as an adjunctive for ARP (12, 13). For example, L-PRF was found to accelerate neoangiogenesis (14, 15), stimulate the local environment for differentiation and proliferation of surrounding cells (16), and even accelerate new bone formation within the socket (17). When a bone graft combined with PRF (so called sticky bone) is thought to help graft handling properties by making it easy to stick around the defect, as well as to promote vascularization and soft tissue healings (17).

This proof-of-concept study proposes a single-step, minimally invasive "three-inone" treatment regimen combining maxillary molar extraction, intrasocket sinus elevation, and alveolar ridge preservation (ARP) using sticky bone for severely compromised sites, to avoid the need for further bone augmentation. The sinus-lifted socket is grafted using deproteinized bovine bone mineral (DBBM) mixed with platelet rich-fibrin (PRF) covered with acellular dermal matrix that is left exposed. The shortterm clinical, radiographic, and histologic outcomes of this protocol are presented here.

2. MATERIAL AND METHODS

This observational proof-of-concept study was prospectively performed in accordance with the 1975 Declaration of Helsinki and its revision in 2013. The study protocol was approved by the Institutional Review Board of Peking University School and Hospital of Stomatology, Beijing, China (approval number: PKUSSIRB-202054030) and registered in the Chinese Clinical Trial Registry (register number: ChiCTR2000034630). The STROBE guidelines were followed. The protocol of this study was summarized in Figure 1.

2.1 Study population

From August 2019 to July 2020, sixteen patients with one non-retainable but nonsuppurating first or second maxillary molar treatment planned for extraction and delayed implant placement were recruited from the Department of Oral and Maxillofacial Surgery at the Peking University School and Hospital of Stomatology. The inclusion exclusion criteria included (1) age \geq 19 years; (2) a first or second maxillary molar planned for extraction and implant placement; (3) severe bone height deficiency (< 4 mm) caused by sinus hyperpneumatization, severe periodontitis, and/or periapical lesions; and (4) a healthy status of all other teeth. Exclusion criteria included (1) medical contraindication for oral surgery; (2) sinusitis; (3) ongoing immunosuppressant, corticosteroid, or bisphosphonate therapy; and (4) smoking > 10 cigarettes per day.

2.2 Treatment procedures

2.2.1 Preparation of the mixed bone graft

Before surgery, four tubes of venous blood were collected from each patient according to the standard protocol (18). After centrifugation, the resulting PRF clots were cut into small pieces using scissors and then mixed with DBBM (Bio-Oss, 1.0-2.0mm, Geistlich AG, Wolhusen, Switzerland) at a ratio of four membranes per 0.75–1.00 g DBBM.

2.2.2 Surgical procedures and follow-up

An antibiotic (amoxicillin 1 g or, in the case of penicillin allergy, erythromycin 600 mg) was administered to each patient 30 minutes preoperatively. All surgical procedures

were performed by one experienced oral surgeon (DHD) under local anesthesia. First, an intrasulcular, papilla-maintaining incision was made around the tooth to be extracted and extended to the adjacent teeth. The tooth was extracted atraumatically, and pathological tissue within the socket was removed. To maximize access, miniature buccal and palatal flaps were elevated and fixed via sutures to adjacent mucosa. A piezosurgery unit with hydraulic pressure (Ultra-surgery Inc, Guilin, China) was used to prepare a precise bone window through which the bluish sinus membrane could be visualized while preserving the interradicular septae. The sinus membrane was detached and lifted from the sinus floor using hand instruments (Urban sinus lift instruments, Hu-Friedy, Chicago, IL, USA). A collagen membrane (Bio-Gide, Geistlich AG, Wolhusen, Switzerland) was patched over any membrane perforation. The sticky bone (mixed DBBM-PRF graft) was inserted into the socket and gently compacted to raise the sinus membrane. Acellular dermal matrix (ADM) was laid over the graft (Heal-All Oral Biofilm, Zhenghai Bio-tech, Yantai, China). 4-0 absorbable sutures (Vicryl Rapide, Ethicon, Somerville, MA, USA) (Figure 2 A-F) were used to secure the socket without primary closure. The postoperative regimen included antibiotics (amoxicillin 1 g BID, or, in the case of penicillin allergy, erythromycin 600 mg BID) for 5 days, oral rinsing (0.2% chlorhexidine 15 ml TID) for 1 week and analgesics (ibuprofen 600 mg) as needed. After 1-2 weeks, sutures were removed. After 7-21 months, implants were placed flush with the alveolar crest according the manufacturer's instructions (Straumman, Basel, Switzerland). A bone biopsy sample was collected with a trephine

8

at the time of implantation. All implants were restored with single screw-retained zirconia crowns 1–2 months after implant placement (Figure 2 G–L).

2.3 Radiographic evaluation

Cone beam computed tomography (CBCT) scans were acquired (3DX Accuitomo, Morita, Kyoto, Japan) prior to (T0), 1–14 days after (T1), and 5–9 months (T2) after three-in-one surgery and exported as DICOM-format files. To determine morphological changes to the alveolar bone during healing, volumetric imaging software (Mimics 15.0, Materialise, Leuven, Belgium) was used. A protocol previously reported by our group was used (19). Briefly, the presurgical set of DICOM data was transferred into the Mimics software, and a 4.8 × 10 mm columnar implant mock-up was placed in the digital space in a restoratively driven position with the platform at the level of the root furcation. This three-dimensional model of the ideally placed implant and adjacent anatomy was saved and superimposed on postsurgical CBCT scan data for comparison (Figure 3 A–F). The virtual implant mock-up and superimposing was performed by one calibrated examiner (DHD). Alveolar ridge parameters were measured as illustrated in Figure 3 G–J.

1. Socket bone plate height (SBPH), which was the distance from the alveolar crest to the virtual implant platform on the buccal and palatal sides as seen the on coronal view (Figure 3 G a). A measurement was given a negative value if the virtual platform was coronal to the crest and a positive value if the virtual platform was apical to the

9

crest. Measured at T0.

 Socket bone plate thickness (SBPT), which was the distance from the lateral aspect of the virtual implant to the respective buccal or palatal plate at the level of the virtual implant platform as seen the on coronal view (Figure 3 G b). Measured at TO.
 Sinus floor height (SFH), which was the distance from the alveolar crest to the sinus floor at five sites (mesial, distal, central, buccal, and palatal) as seen on the coronal (Figure 3 G c, I c) and sagittal views (Figure 3 H c, J c). The combined mean value of SFH was used in data analysis. Measured at T0, T1, T2.

4. Virtual implant protrusion height (VIPH), which was the distance from the apex of the virtual implant to the sinus floor at five sites (mesial, distal, central, buccal, and palatal) as seen on the coronal (Figure 3 G d,I d) and sagittal views (Figure 3 H d,J d). A measurement was given a negative value if the virtual implant apex was coronal to the sinus floor and a positive value if the virtual implant apex was apical to the sinus floor. The combined mean value of VIPH was used in data analysis. Measured at T0, T1, T2.

5. Crestal bone height (CBH), which was the distance from the virtual implant platform to the coronal most extent of the pristine bone or bone graft at five sites (mesial, distal, central, buccal, and palatal) as seen on the coronal (Figure 3 G,I) and sagittal views (Figure 3 H,J). A measurement was given a negative value if the virtual implant platform was coronal to the height of the graft or bone and a positive value if the virtual implant platform was apical to the height of the graft or bone. The combined mean 6. Alveolar ridge width (ARW), which was the postoperative buccopalatal ridge dimension at 0 mm, 2 mm, 4 mm, and 10 mm apical to the virtual implant platform on the coronal view (Figure 3 I). Please note that the 10 mm mark corresponds to the level of the virtual implant apex. Measured at T1 and T2.

Standardized periapical radiographs were performed using the long-cone paralleling technique at the following timepoints: implant placement (T3), prothesis placement (T4) and 8–12 months following restoration (T5). The marginal bone level (MBL), which was the distance between the implant platform of a bone-level implant or the smooth/rough interface of a tissue-level implant to the first bone-to-implant contact point, was measured mesially and distally using ImageJ software (Java, National Institutes of Health, Bethesda, MD, USA), and the mean of these measurements was calculated. The measurement was calibrated with the known distance of the thread pitch to avoid radiographic distortion. Measured at T3 and T5.

2.4 Clinical measurements

Clinical measurements were recorded at six sites around each implant 8–12 months after functional loading using a CP15 periodontal probe (Hu-Friedy, Chicago, IL, USA) and included the plaque index (PI) (20), bleeding on probing (BOP), probing depth (PD), mucosal recession (MR), clinical attachment level (CAL), and width of 11

keratinized tissue (KT).

2.5 Histomorphometric assessments

All biopsy samples were fixed in 4% paraformaldehyde solution for 2 days. Serial sections were stained using hematoxylin and eosin. One slide from the central of paraffin-embedded block was used for histological analyses. Histologic slides were observed under a light microscope (BX51, Olympus, Tokyo, Japan) and digitally scanned. The scanned images were analyzed histomorphometrically using ImageJ software (Java, National Institutes of Health, Bethesda, MD, USA). The percentage of vital bone, residual graft, and non-hard tissue were identified and calculated in each sample core.

2.6 Data calibration

The radiographic, clinical and histomorphometric data measurements were performed twice within one hour by one investigator (DHD, QY and DHD, respectively) and mean values were calculated. Intra-examiner repeatability was assessed using intra-class correlation coefficients of 10 pairs of randomly selected recordings(21). The coefficients of intra-examiner repeatability for socket bone plate thickness, MBL, PD and vital bone (%) were at least 0.95.

2.7 Statistical evaluation

Data were exported into SPSS (version 22.0, IBM, Armonk, NY, USA) for statistical analysis. Results of the descriptive analyses were expressed as the mean ± standard 12

deviation and range. Since our data met the criteria for normal distribution, parametric tests (paired t-test) were applied to test the equality of alveolar ridge dimension at T0, T1 and T2. For all tests, a p value < 0.05 was considered significant.

3. RESULTS

A total of 16 subjects with a mean age of 42.21 ± 9.94 years (range: 24–57 years) were recruited. Two subjects did not return for implant placement after three-in-one surgery. Data analysis was performed on the 14 patients (7 males, 7 females) who completed implant placement (13 first maxillary molar sites and 1 second maxillary molar site). During three-in-one surgery, membrane perforation occurred in 42.86% of sites (cases 2,4,5,7,8,11). All patients had no signs of bone graft infection or sinusitis except for one (Case 2, representing 7.14% of sites) who had nasal discharge up to 10 days post-extraction. A mean 11.6 \pm 4.2 months after three-in-one surgery, ten 4.8 mm x 10 mm implants and four 4.8 mm x 8 mm implants were placed; additional bone augmentation was not needed. Detailed subject characteristics are presented in Table 1.

The dimensional ridge changes with respect to the virtual implant are summarized in Table 1, 2, Table 3 and Figure 4. At baseline (T0), the mean SFH was 1.73 ± 0.86 mm; mean VIPH was 4.35 ± 1.99 mm; mean SBPT was 1.62 ± 1.15 mm buccally and 0.95 ± 1.23 mm palatally with mean CBH of 0.23 ± 2.02 mm; and mean SBPH was 0.90 ± 2.29 mm buccally and 1.62 ± 1.15 mm palatally. Nine patients (representing 13 64.3%) had buccal or palatal crests positioned apical to the virtual implant platform (negative SBPH values). Immediately after three-in-one surgery (T1), the mean SFH was 14.03 ±1.97 mm, mean CBH was 3.21 ± 1.47 mm and mean VIPH was -1.11 ± 2.35 mm. All these vertical parameters were significantly higher than those at T0. After 5–9 months, from T1 to T2, the mean SFH decreased significantly by 2.45 ± 1.73 mm (p =.00) and the mean CBH decreased by 1.71 ± 2.02 mm with significance (p =.01). The VIPH did not change significantly between T1 and T2 (p =.06). Immediately after three-in-one surgery, the ARW was 12.99 ± 1.88mm, 14.36 ± 1.29 mm, 15.37 ± 1.71 mm, and 6.99 ± 3.91 mm at 0 mm, 2 mm, 4 mm, and 10 mm apical to the virtual implant platform, respectively. After 5–9 months, from T1 to T2, significant decreases in ARW occurred at 0 mm (by 3.88 ± 3.95 mm, p = .006), 2 mm (by 2.81 ± 3.86 mm, p = .028), and 4 mm (by 1.53 ± 2.05 mm, p = .025). No significant change in the ARW occurred at the implant apex, i.e., the 10-mm mark (p = .252).

After 8–12 months (mean 10.38 \pm 1.38 months) of functional loading, the periimplant tissue health of nine patients was evaluated (Figure 2 M–O and Table 4). Stable marginal bone levels were present, with a marginal bone loss of 0.12 \pm 0.11 mm from T3 to T5. Mean PI was 0.71 \pm 0.76, mean BOP was 30.95 \pm 36.55%, mean PD was 2.48 \pm 0.59 mm, mean CAL was 0.36 \pm 0.44, and mean KT was 3.86 \pm 2.12 mm.

Biopsies from eight patients were available for histological analyses. Newly formed bone was observed in close contact with residual DBBM particles. The mean values of vital bone, residual graft, and non-hard tissue were $18.74 \pm 4.34\%$ (range: 13.29-29.18%), $19.08 \pm 9.10\%$ (range: 3.33-32.35%), and $62.20 \pm 9.48\%$ (range: 49.27-79.57%), respectively (Figure 5 and Table 4).

4. **DISCUSSION**

Our report may be the first to document maxillary molar extraction with immediate sinus elevation through an intrasocket window and alveolar ridge preservation performed without primary coverage in cases with severe height deficiency (mean SFH of 1.73 ± 0.86 mm, 64.3% patients with buccal and/or palatal plate height defects). This three-in-one approach produced a post-healing mean sinus floor height of 11.70 ± 1.91 mm and generated $18.74 \pm 4.34\%$ of vital bone, allowing for prosthetically driven implant positioning and circumventing additional ridge augmentation. Hard tissue stability around implants was present in the short term (MBL of $0.12 \pm .011$ mm after loading). The regimen proposed here may be a valid alternative to orthodox staged therapies for ridge development at severely compromised maxillary molar sites.

To increase bone height after maxillary molar extraction, several transcrestal sinus elevation modalities have been proposed, such as the crestal core technique in which osteotome-mobilized residual ridge bone is positioned apically, tenting the sinus membrane up, and the created space is filled with bone substitute (22-25). As the crestal core can potentially puncture the sinus membrane and be resorbed, a second sinus augmentation may be needed, so that technique is best suited for sites with ¹⁵

moderate residual bone heights (4–5 mm) (22, 23, 25). The difference between the crestal core elevation technique proposed by Kolerman et al (25) and ours is the crestal core elevation technique may potentially perforate the sinus membrane during the procedure and caused the placed grafts being resorbed. If this occurs, then a second sinus augmentation is often needed, therefore, the crestal core elevation technique for sites with moderate residual bone heights (4–5 mm) to avoid any potential membrane perforation. However, our proposed "Three-in-One Alveolar Process Reconstruction" can be applied in cases with minimal residual bone heights (around 2 mm) with minimal chance of causing membrane perforation. By using intrasocket approach with a piezotome instrument that operated in a controlled manner to avoid membrane perforation while achieving an adequate amount of elevation (5.46 mm), that is, the difference of VIPH between T0 and T1.

Sinus membrane perforation is the most frequent intraoperative complication of maxillary lateral sinus augmentation, occurring in 7–44% of cases (26, 27). It is strongly linked to postoperative complications, such as sinusitis, edema, bleeding, loss of bone graft material, and implant failure (28, 29). In this study, perforated membranes occurred in 42.86% that was higher than the average rate of 19.5% in lateral approach (30) or 3.8% in transcrestal approach(31). The reason for this high percentage of membrane perforation is probably due to the learning curve. However, no signs of sinusitis or bone graft infection were observed during healing except in one case (representing 7.14%) of nasal discharge persisting for 10 days. This low 16

post-perforation complication rate may be attributed to three factors. First, we repaired any perforation with collagen membrane, a predictable sinus membrane perforation treatment (32, 33). Second, sockets were treated with PRF, which slowly releases growth factors—e.g., bone morphogenetic protein, platelet-derived growth factor, insulin-like growth factor, and vascular endothelial growth factor-that promote soft tissue healing, encourage angiogenesis, inflammation, modulate stimulate differentiation and proliferation of surrounding cells and control infection (14, 15, 34-36). PRF may accelerate the transformation of the blood clot overlying the bone graft into provisional connective tissue, better securing the graft in the socket and impeding early exfoliation. Third, using an intrasocket rather than lateral window limited the area of sinus manipulation and preserved membrane elasticity, which restricts graft scattering and provides a more stable environment for healing.

Leaving a membrane covered after ARP may prevent premature loss of the barrier and graft exfoliation(19). Approximately 1.53 mm of vertical and 2.87mm of horizontal ridge resorption were observed after ARP in damaged molar sockets where primary wound closure was obtained by coronally advanced flap (37). However, obtaining primary closure involves extensive flap elevation and/or releasing incisions, which increases intra- and post-operative complications (38). To reduce surgical trauma, we opted for an open healing approach and chose ADM matrix with relatively long degradation time to delay the exposure of bone graft (39). Reductions in vertical (mean CBH decreased by 1.71 ± 2.02 mm) and horizontal (mean ARW decreased by 1.71 ± 2.02 mm)

2.81 ± 3.86 mm) dimensions occurred in this study. These dimensional changes were in line with those in molar ARP sites with primary healing approach (37), but more than the approximately 1–1.2 mm of vertical and 2–2.5 mm of horizontal ridge resorption observed by two studies performing molar ARP with exposed dense polytetrafluoroethylene (d-PTFE) membrane(40, 41). D-PTFE membrane maintains barrier function longer than ADM does, however, by adding platelet-rich fibrin as we did may enhance graft handling capacity, enhance angiogenesis (14, 15) and promote soft tissue healing and socket healing (16), therefore, protecting graft integrity. Nonetheless, study has shown there was no difference between d-PTFE and ADM when it was used for ARP(42).

Although vital bone is considered a key factor for bone-to-implant contact, there is no consensus regarding the threshold value of vital bone needed for integration or long-term success. Tissue regeneration in ARP depends on preexisting socket bone; the defect morphology greatly affects healing (43-45). A healed intact molar socket grafted without primary wound closure may be composed of 26.1% new bone (46), whereas a healed damaged molar socket grafted similarly may be composed of only 11.3–18.5% new bone, which aligns with our observation (18.74% mean vital bone) (44, 47). However, implants placed in sites with less new bone (11.3 \pm 7.4%) can demonstrate stable implant bone levels after one year (47). In this study, all implants survived and functioned well with stable marginal bone levels after at least 6 months of loading.

Although the proposed "Three-in-One Alveolar Process Reconstruction" can achieve favorable clinical outcomes while saving time, but the major limitation of this approach is "technique-sensitive", hence clinicians with minimal experience should not attempt this approach until they gained more experience. In addition, the following clinical conditions: presence of sinus membrane peroration (either previous or during the procedure), and residual infection cannot be completely eradicated are the potential contraindications for this proposed technique.

Other than its proof-of-concept nature, this study has some major limitations. First, the three-in-one protocol introduced here is technique-sensitive. Sinus elevation through an intrasocket window is a delicate operation, as limited visualization and irregular sinus floor morphology can complicate matters. Second, the sample size is limited. Third, extensive time difference in periods T1 (1-14 days) and T2 (5-9 months), short time of evaluation after implant placement and the difference of time between the biopsies samples in histomorphometric evaluation (7 to 21months), due to the COVID-19 pandemic, making it difficult to determine the optimal timing for implantation and to document this protocol's treatment-course-shortening advantage.

8. CONCLUSIONS

For maxillary first molar sites with severe height deficiency, a minimally invasive threein-one treatment regimen may achieve sufficient hard tissue to preclude further grafting and permit stable implant bone and function in the short term. Long-term randomized controlled clinical trials with large samples are required to confirm its safety and efficacy.

REFERENCES

1. Cha JK, Song YW. Alveolar ridge preservation in the posterior maxilla reduces vertical dimensional change: A randomized controlled clinical trial. Clinical oral implants research. 2019;30(6):515-23.

2. Sharan A, Madjar D. Maxillary sinus pneumatization following extractions: a radiographic study. The International journal of oral & maxillofacial implants. 2008;23(1):48-56.

3. Levi I, Halperin-Sternfeld M, Horwitz J, Zigdon-Giladi H, Machtei EE. Dimensional changes of the maxillary sinus following tooth extraction in the posterior maxilla with and without socket preservation. Clinical implant dentistry and related research. 2017;19(5):952-8.

4. Hameed S, Bakhshalian N, Alwazan E, Wallace SS, Zadeh HH. Maxillary Sinus Floor and Alveolar Crest Alterations Following Extraction of Single Maxillary Molars: A Retrospective CBCT Analysis. The International journal of periodontics & restorative dentistry. 2019;39(4):545-51.

5. Cavalcanti MC, Guirado TE, Sapata VM, Costa C, Pannuti CM, Jung RE, et al. Maxillary sinus floor pneumatization and alveolar ridge resorption after tooth loss: a cross-sectional study. Brazilian oral research. 2018;32:e64.

6. Lee HW, Lin WS, Morton D. A retrospective study of complications associated with 100 consecutive maxillary sinus augmentations via the lateral window approach. The International journal of oral & maxillofacial implants. 2013;28(3):860-8.

7. Lee JS, Cha JK, Kim CS. Alveolar ridge regeneration of damaged extraction sockets using deproteinized porcine versus bovine bone minerals: A randomized clinical trial. Clinical implant dentistry and related research. 2018;20(5):729-37.

8. Ahn NL, Park HS. Differences in distances between maxillary posterior root apices and the sinus floor according to skeletal pattern. American journal of orthodontics and dentofacial orthopedics : official publication of the American Association of Orthodontists, its constituent societies, and the American Board of Orthodontics. 2017;152(6):811-9.

9. Costa F, Emanuelli E, Robiony M, Zerman N, Polini F, Politi M. Endoscopic surgical treatment of chronic maxillary sinusitis of dental origin. Journal of oral and maxillofacial surgery : official journal of the American Association of Oral and Maxillofacial Surgeons. 2007;65(2):223-8.

10. Nickenig HJ, Wichmann M, Zoller JE, Eitner S. 3-D based minimally invasive onestage lateral sinus elevation - a prospective randomized clinical pilot study with blinded assessment of postoperative visible facial soft tissue volume changes. Journal of cranio-maxillo-facial surgery : official publication of the European Association for Cranio-Maxillo-Facial Surgery. 2014;42(6):890-5.

11. Scarano A, Lorusso F, Arcangelo M, D'Arcangelo C, Celletti R, de Oliveira PS. Lateral Sinus Floor Elevation Performed with Trapezoidal and Modified Triangular Flap

Designs: A Randomized Pilot Study of Post-Operative Pain Using Thermal Infrared Imaging. International journal of environmental research and public health. 2018;15(6). 12. Castro AB, Meschi N, Temmerman A, Pinto N, Lambrechts P, Teughels W, et al. Regenerative potential of leucocyte- and platelet-rich fibrin. Part B: sinus floor elevation, alveolar ridge preservation and implant therapy. A systematic review. Journal of clinical periodontology. 2017;44(2):225-34.

13. Strauss FJ, Stähli A, Gruber R. The use of platelet-rich fibrin to enhance the outcomes of implant therapy: A systematic review. Clinical oral implants research. 2018;29 Suppl 18(Suppl Suppl 18):6-19.

14. Ratajczak J, Vangansewinkel T, Gervois P, Merckx G, Hilkens P, Quirynen M, et al. Angiogenic Properties of 'Leukocyte- and Platelet-Rich Fibrin'. Scientific reports. 2018;8(1):14632.

15. Blatt S, Thiem DGE, Pabst A, Al-Nawas B, Kämmerer PW. Does Platelet-Rich Fibrin Enhance the Early Angiogenetic Potential of Different Bone Substitute Materials? An In Vitro and In Vivo Analysis. Biomedicines. 2021;9(1).

16. Dohan Ehrenfest DM, Doglioli P, de Peppo GM, Del Corso M, Charrier JB. Choukroun's platelet-rich fibrin (PRF) stimulates in vitro proliferation and differentiation of human oral bone mesenchymal stem cell in a dose-dependent way. Archives of oral biology. 2010;55(3):185-94.

17. Castro AB, Van Dessel J, Temmerman A, Jacobs R, Quirynen M. Effect of different platelet-rich fibrin matrices for ridge preservation in multiple tooth extractions: A split-mouth randomized controlled clinical trial. Journal of clinical periodontology. 2021.

18. Temmerman A, Vandessel J, Castro A, Jacobs R, Teughels W, Pinto N, et al. The use of leucocyte and platelet-rich fibrin in socket management and ridge preservation: a split-mouth, randomized, controlled clinical trial. Journal of clinical periodontology. 2016;43(11):990-9.

19. Deng-Hui Duan E-BW, Yi Zhang, Hom-Lay Wang. Alveolar Ridge Preservation in Severely Damaged Molar Socket Using a Polylactic Acid Membrane Without Primary Wound Closure: A Case Series. Int J Oral Maxillofac Implants 2021(36):XXX–XXX.

20. Loe H. The Gingival Index, the Plaque Index and the Retention Index Systems. Journal of periodontology. 1967;38(6):Suppl:610-6.

21. Shrout PE, Fleiss JL. Intraclass correlations: uses in assessing rater reliability. Psychol Bull. 1979;86(2):420-8.

22. Block MS. Sinus augmentation at the time of molar tooth removal: modification of Jensen technique. Journal of oral and maxillofacial surgery : official journal of the American Association of Oral and Maxillofacial Surgeons. 2015;73(6):1078-83.

23. Fugazzotto PA. Sinus floor augmentation at the time of maxillary molar extraction: technique and report of preliminary results. The International journal of oral & maxillofacial implants. 1999;14(4):536-42.

24. Fugazzotto PA, De PS. Sinus floor augmentation at the time of maxillary molar extraction: success and failure rates of 137 implants in function for up to 3 years.

Journal of periodontology. 2002;73(1):39-44.

25. Kolerman R, Moses O, Artzi Z, Barnea E, Tal H. Maxillary sinus augmentation by the crestal core elevation technique. Journal of periodontology. 2011;82(1):41-51.

26. Khoury F. Augmentation of the sinus floor with mandibular bone block and simultaneous implantation: a 6-year clinical investigation. The International journal of oral & maxillofacial implants. 1999;14(4):557-64.

27. Schwartz-Arad D, Herzberg R, Dolev E. The prevalence of surgical complications of the sinus graft procedure and their impact on implant survival. Journal of periodontology. 2004;75(4):511-6.

28. de Almeida Ferreira CE, Martinelli CB, Novaes AB, Jr., Pignaton TB, Guignone CC, Gonçalves de Almeida AL, et al. Effect of Maxillary Sinus Membrane Perforation on Implant Survival Rate: A Retrospective Study. The International journal of oral & maxillofacial implants. 2017;32(2):401-7.

29. Nolan PJ, Freeman K, Kraut RA. Correlation between Schneiderian membrane perforation and sinus lift graft outcome: a retrospective evaluation of 359 augmented sinus. Journal of oral and maxillofacial surgery : official journal of the American Association of Oral and Maxillofacial Surgeons. 2014;72(1):47-52.

30. Pjetursson BE, Tan WC, Zwahlen M, Lang NP. A systematic review of the success of sinus floor elevation and survival of implants inserted in combination with sinus floor elevation. Journal of clinical periodontology. 2008;35(8 Suppl):216-40.

31. Tan WC, Lang NP, Zwahlen M, Pjetursson BE. A systematic review of the success of sinus floor elevation and survival of implants inserted in combination with sinus floor elevation. Part II: transalveolar technique. Journal of clinical periodontology. 2008;35(8 Suppl):241-54.

32. Hernández-Alfaro F, Torradeflot MM, Marti C. Prevalence and management of Schneiderian membrane perforations during sinus-lift procedures. Clinical oral implants research. 2008;19(1):91-8.

33. Becker ST, Terheyden H, Steinriede A, Behrens E, Springer I, Wiltfang J. Prospective observation of 41 perforations of the Schneiderian membrane during sinus floor elevation. Clinical oral implants research. 2008;19(12):1285-9.

34. Choukroun J, Diss A, Simonpieri A, Girard MO, Schoeffler C, Dohan SL, et al. Platelet-rich fibrin (PRF): a second-generation platelet concentrate. Part IV: clinical effects on tissue healing. Oral surgery, oral medicine, oral pathology, oral radiology, and endodontics. 2006;101(3):e56-60.

35. Dohan DM, Choukroun J, Diss A, Dohan SL, Dohan AJ, Mouhyi J, et al. Plateletrich fibrin (PRF): a second-generation platelet concentrate. Part II: platelet-related biologic features. Oral surgery, oral medicine, oral pathology, oral radiology, and endodontics. 2006;101(3):e45-50.

36. Geisinger ML, Nasseh P, Galviz G, Jo KY, Pikos AM. Adjunctive Use of Platelet Concentrates for Hard- and Soft-Tissue Grafting. Compendium of continuing education in dentistry (Jamesburg, NJ : 1995). 2021;42(5):212-7; quiz 8.

37. Pang C, Ding Y, Hu K, Zhou H, Qin R, Hou R. Influence of preservation of the alveolar ridge on delayed implants after extraction of teeth with different defects in the buccal bone. Br J Oral Maxillofac Surg. 2016;54(2):176-80.

38. Engler-Hamm D, Cheung WS, Yen A, Stark PC, Griffin T. Ridge preservation using a composite bone graft and a bioabsorbable membrane with and without primary wound closure: a comparative clinical trial. Journal of periodontology. 2011;82(3):377-87.

39. Kim YS, Na YC, Yoon HS, Huh WH, Kim JM. Short-term changes of human acellular dermal matrix (Megaderm) in a mouse model. Arch Craniofac Surg. 2019;20(1):10-6.

40. Sun DJ, Lim HC, Lee DW. Alveolar ridge preservation using an open membrane approach for sockets with bone deficiency: A randomized controlled clinical trial. Clinical implant dentistry and related research. 2019;21(1):175-82.

41. Walker CJ, Prihoda TJ, Mealey BL, Lasho DJ, Noujeim M, Huynh-Ba G. Evaluation of Healing at Molar Extraction Sites With and Without Ridge Preservation: A Randomized Controlled Clinical Trial. Journal of periodontology. 2017;88(3):241-9.

42. Fotek PD, Neiva RF, Wang HL. Comparison of dermal matrix and polytetrafluoroethylene membrane for socket bone augmentation: a clinical and histologic study. Journal of periodontology. 2009;80(5):776-85.

43. Tien HK, Lee WH, Kim CS, Choi SH, Gruber R, Lee JS. Alveolar ridge regeneration in two-wall-damaged extraction sockets of an in vivo experimental model. Clinical oral implants research. 2021;32(8):971-9.

44. Koo TH, Song YW, Cha JK, Jung UW, Kim CS, Lee JS. Histologic analysis following grafting of damaged extraction sockets using deproteinized bovine or porcine bone mineral: A randomized clinical trial. Clinical oral implants research. 2020;31(1):93-102.

45. Kim CS, Choi SH, Chai JK, Cho KS, Moon IS, Wikesjö UM, et al. Periodontal repair in surgically created intrabony defects in dogs: influence of the number of bone walls on healing response. Journal of periodontology. 2004;75(2):229-35.

46. Heberer S, Al-Chawaf B, Jablonski C, Nelson JJ, Lage H, Nelson K. Healing of ungrafted and grafted extraction sockets after 12 weeks: a prospective clinical study. The International journal of oral & maxillofacial implants. 2011;26(2):385-92.

47. Lim HC, Shin HS, Cho IW, Koo KT, Park JC. Ridge preservation in molar extraction sites with an open-healing approach: A randomized controlled clinical trial. Journal of clinical periodontology. 2019;46(11):1144-54.

script				
anus	TABLE	1. Demog	graphic ar	
	Case number	Age (years)	Tooth number	SFH (mm)
	1	M, 47	26	1.93
	2	F, 57	16	3.14
	3	M, 30	26	2.54
ut	4	M, 40	16	3.16
	5	F, 52	16	1.84
$\langle $	-			
	6	F, 52	16	1.15
	7	M, 48	26	1.51

8

M, 38

16

1.45

-

ABLE 1. Demographic and radiographic characteristics of included cases

VIPH

(mm)

1.73

5.13

6.41

4.32

6.46

6.13

2.48

6.97

SBPT (mm)

Palatal

0.00

0.00

2.53

2.13

0.97

0.00

0.00

1.99

Buccal

0.00

3.01

2.23

2.79

2.19

2.35

0.00

2.47

SBPH (mm)*

Palatal

-3.93

-0.62

2.60

2.47

0.67

-3.00

-3.57

2.13

Buccal

-1.54

1.54

3.01

3.12

1.49

2.28

-5.41

1.56

9	F, 24	16	0.00	2.72	2.02	0.00	2.25	-0.59
10	M, 44	16	0.77	3.42	1.44	0.00	1.37	-3.32
11	F, 30	26	2.24	5.99	2.76	0.00	2.78	-1.60
12	F, 52	26	1.42	1.28	0.00	0.00	-0.67	-1.06
13	F, 43	26	1.44	5.63	1.43	2.28	1.20	1.91
14	M, 34	27	1.58	2.25	0.00	3.35	-0.36	1.65

SFH: sinus floor height at the level of the virtual implant platform; VIPH: virtual implant protrusion height; SBPT: socket bone plate thickness at the level of the virtual implant platform; SBPH: socket bone plate height with respect to the virtual implant platform. * A negative value means that the height of the plate is apical to the level of the virtual implant platform, i.e., a virtual dehiscence is present.

Dimension T0 T1 T2 P P P (T0-T1) (T1-T2) (T0-T1) (T1-T2) (T0-T2) MPH* 4.35 ± 1.99 -1.11 ± 2.35 -0.20 ± 2.89 0.00 0.06 0.00 (range) (1.28-6.97) (-5.67-2.41) (-5.19-3.36) - - - CBH** 0.90 ± 2.29# 3.21 ± 1.47 1.49 ± 1.85 0.00 0.01 0.00 (range) (-5.41-3.12)# (0.93-5.7) (-2.00-4.23) - - - SFH 1.73 ± 0.86 14.03 ± 1.97 11.70 ± 1.91 .000 0.00 0.00 (range) (0-3.16) (9.68-17.10) (8.61-15.01) - - -							
VIPH* 4.35 ± 1.99 -1.11 ± 2.35 -0.20 ± 2.89 0.00 0.06 0.00 (range)($1.28-6.97$)($-5.67-2.41$)($-5.19-3.36$) -0.20 ± 2.89 0.00 0.06 0.00 CBH** 0.90 ± 2.29 # 3.21 ± 1.47 1.49 ± 1.85 0.00 0.01 0.00 (range)($-5.41-3.12$)#($0.93-5.7$)($-2.00-4.23$) 0.00 0.00 0.00 SFH 1.73 ± 0.86 14.03 ± 1.97 11.70 ± 1.91 $.000$ 0.00 0.00	Dimension	то	T1	T2	Р	Р	Р
VIPH* 4.35 ± 1.99 -1.11 ± 2.35 -0.20 ± 2.89 0.00 0.06 0.00 (range)($1.28-6.97$)($-5.67-2.41$)($-5.19-3.36$) -0.20 ± 2.89 0.00 0.06 0.00 CBH** 0.90 ± 2.29 # 3.21 ± 1.47 1.49 ± 1.85 0.00 0.01 0.00 (range)($-5.41-3.12$)#($0.93-5.7$)($-2.00-4.23$) 0.00 0.00 0.00 SFH 1.73 ± 0.86 14.03 ± 1.97 11.70 ± 1.91 $.000$ 0.00 0.00							
VIPH* 4.35 ± 1.99 -1.11 ± 2.35 -0.20 ± 2.89 0.00 0.06 0.00 (range)($1.28-6.97$)($-5.67-2.41$)($-5.19-3.36$) -0.20 ± 2.89 0.00 0.06 0.00 CBH** 0.90 ± 2.29 # 3.21 ± 1.47 1.49 ± 1.85 0.00 0.01 0.00 (range)($-5.41-3.12$)#($0.93-5.7$)($-2.00-4.23$) 0.00 0.00 0.00 SFH 1.73 ± 0.86 14.03 ± 1.97 11.70 ± 1.91 $.000$ 0.00 0.00					(TO T1)	(74 70)	(TO TO)
(range) (1.28-6.97) (-5.67-2.41) (-5.19-3.36) CBH** 0.90 ± 2.29# 3.21 ± 1.47 1.49 ± 1.85 0.00 0.01 0.00 (range) (-5.41-3.12)# (0.93-5.7) (-2.00-4.23) 0.00 0.00 0.00 SFH 1.73 ± 0.86 14.03 ± 1.97 11.70 ± 1.91 0.00 0.00 0.00					(10-11)	(11-12)	(10-12)
(range) (1.28-6.97) (-5.67-2.41) (-5.19-3.36) CBH** 0.90 ± 2.29# 3.21 ± 1.47 1.49 ± 1.85 0.00 0.01 0.00 (range) (-5.41-3.12)# (0.93-5.7) (-2.00-4.23) 0.00 0.00 0.00 SFH 1.73 ± 0.86 14.03 ± 1.97 11.70 ± 1.91 0.00 0.00 0.00							
CBH** 0.90 ± 2.29# 3.21 ± 1.47 1.49 ± 1.85 0.00 0.01 0.00 (range) (-5.41-3.12)# (0.93-5.7) (-2.00-4.23) -	VIPH*	4.35 ± 1.99	-1.11 ± 2.35	-0.20 ± 2.89	0.00	0.06	0.00
CBH** 0.90 ± 2.29# 3.21 ± 1.47 1.49 ± 1.85 0.00 0.01 0.00 (range) (-5.41-3.12)# (0.93-5.7) (-2.00-4.23) -							
CBH** 0.90 ± 2.29# 3.21 ± 1.47 1.49 ± 1.85 0.00 0.01 0.00 (range) (-5.41-3.12)# (0.93-5.7) (-2.00-4.23) -	(100000)	(1.09.6.07)	(5 67 0 41)	(= 10, 2, 26)			
(range) (-5.41-3.12)# (0.93-5.7) (-2.00-4.23) SFH 1.73 ± 0.86 14.03 ± 1.97 11.70 ± 1.91 .000 0.00	(range)	(1.20-0.97)	(-5.07–2.41)	(-5.19–3.30)			
(range) (-5.41-3.12)# (0.93-5.7) (-2.00-4.23) SFH 1.73 ± 0.86 14.03 ± 1.97 11.70 ± 1.91 .000 0.00							
SFH 1.73 ± 0.86 14.03 ±1.97 11.70 ±1.91 .000 0.00 0.00	CBH**	0.90 ± 2.29#	3.21 ± 1.47	1.49 ± 1.85	0.00	0.01	0.00
SFH 1.73 ± 0.86 14.03 ±1.97 11.70 ±1.91 .000 0.00 0.00							
SFH 1.73 ± 0.86 14.03 ±1.97 11.70 ±1.91 .000 0.00 0.00	(*** *** ***)			(2.00, 4.02)			
	(range)	(-5.41–3.12)#	(0.93-5.7)	(-2.00–4.23)			
(range) (0–3.16) (9.68–17.10) (8.61–15.01)	SFH	1.73 ± 0.86	14.03 ± 1.97	11.70 ± 1.91	.000	0.00	0.00
(range) (0-3.16) (9.68-17.10) (8.61-15.01)							
(range) $(0-3.16)$ $(9.68-17.10)$ $(8.61-15.01)$	(*** *** *	(0, 2, 40)	(0.00, 17,10)	(0, 0, 1, 4, 5, 0, 4)			
	(range)	(0-3.16)	(9.68–17.10)	(8.01-15.01)			

TABLE 2. Vertical changes of the reconstructed alveolar ridge contour	analyzed by Paired t- test (mm)	

VIPH: virtual implant protrusion height; CBH, crestal bone height at the level of the virtual implant platform; SFH: sinus floor height from the alveolar crest to the sinus floor.

* A negative value means that the sinus floor is apical to the virtual implant apex.
** A negative value means that the bone height is apical to the level of the virtual implant platform, i.e., a virtual dehiscence is present.

The combined mean value of buccal and palatal socket bone plate height was used as CBH at T0.

TABLE 3. Horizontal changes of the reconstructed alveolar ridge contour analyzed by Paired-t test (mm)

Dimension	T1	T2	T1-T2 difference	Р
Aveolar ridge thickness at				
0 mm apical to the	12.99 ± 1.88	9.09 ± 4.99	3.88 ± 3.95	.006
virtual implant platform (range)	(9.11–17.01)	(0.00–16.83)	(0.18–12.89)	
2 mm apical to the	14.36 ± 1.29	11.50 ± 4.22	2.81 ± 3.86	.028
virtual implant platform (range)	(12.21–17.09)	(2.37–17.39)	(-0.3–12.55)	
4 mm apical to the	15.37 ± 1.71	13.93 ± 3.06	1.53 ± 2.05	.025
virtual implant	(13.04–18.25)	(7.25–18.29)	(-0.04-7.51)	

platform (range)

At the virtual implant	6.99 ± 3.91	5.60 ± 5.30	1.29 ± 3.70	.252
apex (range)	(0.00–15.08)	(0.00-14.13)	(-5.22–6.73)	

TABLE 4. Histomorphologic bone analysis measured at the time of implant

placement and clinical parameters measured after 8-12 months of functional loading

	Vital	Residual	Non-	BOP	PD	MR	CAL	KT	MBL#
	bone	graft (%)	hard	(%)	(mm)	(mm)	(mm)	(mm)	(mm)
	(%)		tissue						
			(%)						
	10 7 1	10.00	00.00	00.05	0.40	0.47	0.00	0.00	0.40
Mean	18.74	19.08	62.20	30.95	2.48	2.17	0.36	3.86	0.12
SD	4.34	9.10	9.48	36.55	0.59	0.75	0.44	2.12	0.11
Minimum	13.29	3.33	49.27	0.00	1.77	0.67	0.00	2.00	0.00
Maximum	29.18	32.35	79.57	100.00	3.33	3.17	1.17	7.00	0.30

Marginal bone loss from implant placement to final follow-up

1 month	6.9 months	4.7 months	1.4 months	10.4 months	
T0 Screening (n=16) • Preoperative CBCT	T1 Three-in-one surgery (n=16) • Post-operative CBCT	T2 CBCT examination (n=14)	(n=14)	T4 Final prosthesis (n=14) • Periapical radiography	T5 Final follow-up (n=9) • Periapical radiography • Clinical measurements

Figure 1. Flowchart of patient enrollment, allocation, and analyses.

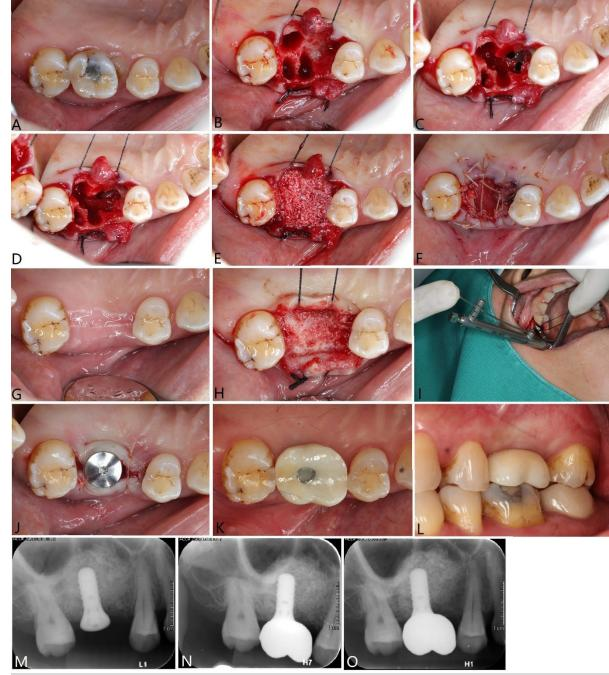

FIGURE 2. The three-in-one treatment regimen and follow up (Case 5). (A) This right maxillary first molar has external resorption from the impacted second premolar. (B) The buccal and palatal gingival flaps were fixed to adjacent tissue to improve surgical access. (C) A sinus membrane perforation occurred during sinus elevation through an intrasocket window. (D) The perforation was sealed with a collagen membrane. (E) The elevated space and socket were filled with deproteinized bovine bone mineral mixed with pieces of platelet-rich fibrin. (F) The bone graft was overlaid with acellular dermal matrix. The site was sutured without primary wound closure. (G–J) An implant was placed with primary stability 8 months after three-in-one surgery. (K, L) The occlusal and lateral view of the final prosthesis, respectively. Periapical radiographs

taken at T3 (M), T4 (N), and T5 (O) showed a stable marginal bone level.

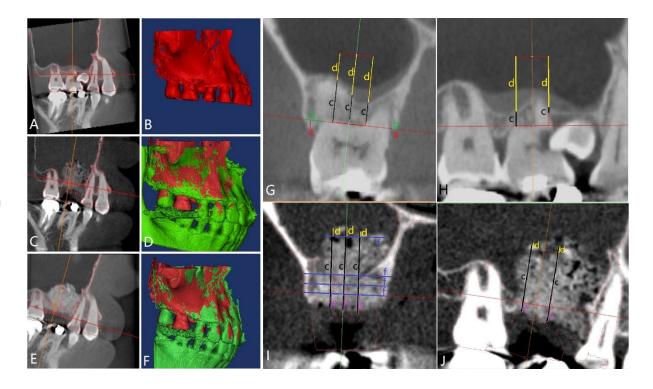

FIGURE 3. Description of CBCT registration and alveolar ridge measurements (A-J) (Case 5). (A and B) Images of a virtually placed implant and the maxilla on a preextraction CBCT scan were created and exported as an STL file. (C and D) Images of the virtual implant and maxilla were superimposed onto T1 CBCT data. (E and F) Images of the virtual implant and upper jaw were superimposed onto T2 CBCT data. Pre-operative (T0) and post-operative (T1) alveolar ridge parameters were measured with respect to the virtual implant on the coronal (G, I) and sagittal (H, J) sections: socket bone plate height above the virtual implant platform (a); socket bone plate thickness (b); sinus floor height (c); implant protrusion height (d); crestal bone height above the virtual implant platform (a) and p. 2, 4 and 10 mm below the virtual platform.

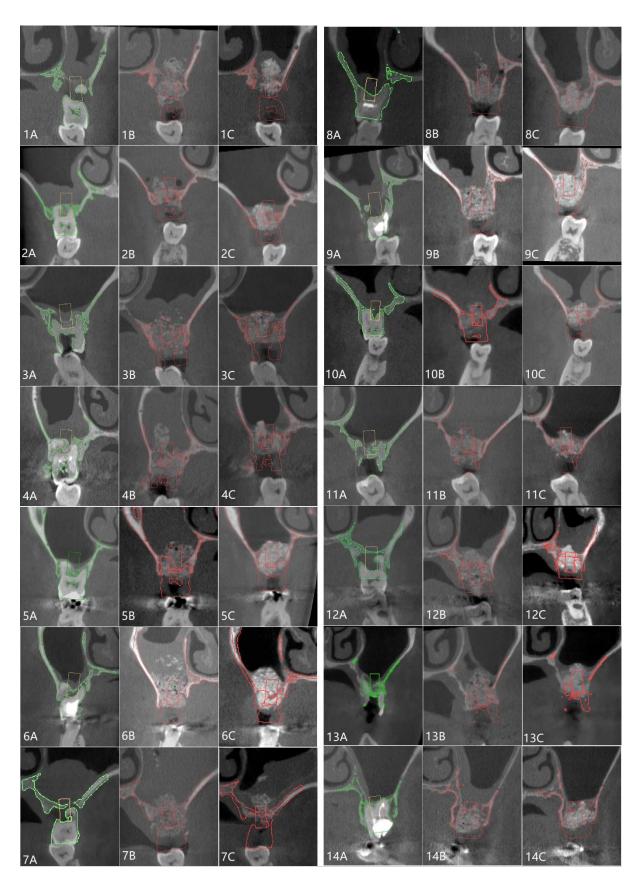

FIGURE 4. Alveolar ridge morphology at T0 (A), T1 (B), and T2 (C) in 14 cases.

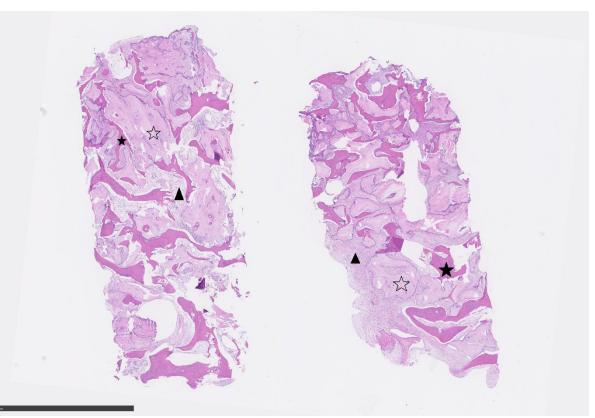

FIGURE 5. Representative histological image (hematoxylin and eosin stain) of a bone core biopsy (Case 5). Residual graft (hollow pentagram) was surrounded by newly formed bone (solid pentagram) and soft tissue (solid triangle). The bone core fractured when it was taken out of the trephine; the left image is the apical portion of the core, the right image is the coronal portion.